ORIGINAL RESEARCH

Acute abdomen in children due to different presentations of complicated Meckel's diverticulum: a case series

Hisham A. Almetaher^{*} and Mohammed Awad Mansour

Abstract

Background: Meckel's diverticulum (MD) is the commonest congenital abnormality of the gastrointestinal tract that occurs in 2% of general population. It remains asymptomatic, but it may lead to life-threatening complications. These complications may be misdiagnosed with other gastrointestinal disorders like acute appendicitis, making its diagnosis challenging among pediatricians and pediatric surgeons. In this study, we reported five cases with different presentations of complicated MD in children.

Results: Five patients with different presentations of MD were reported during the period from January 2016 to January 2020. Patients' demographics, clinical presentations, investigations, operative data, and postoperative outcome were recorded and analyzed.

Conclusions: The present study highlights different presentations of MD. Surgical interference is the main key of treatment of symptomatic MD either by wedge resection of a small base diverticulum or by resection anastomosis of the small intestine in wide base and inflamed diverticulum.

Keywords: Meckel's diverticulum, Children, Case series, Acute abdomen

Background

Meckel's diverticulum (MD) is the commonest congenital abnormality of the gastrointestinal tract that occurs in around 2% of general population with 2:1 male predominance [1]. It represents incomplete involution of the intestinal end of the vitelline duct which connects the primitive gut to the yolk sac during the 5th to 8th week of gestation [2, 3]. It possesses all three layers of the small intestine, and histologically, it contains heterotopic gastric, colonic, and pancreatic mucosa in about 20–50% of cases [4]. It is located on the antimesenteric border of the ileum and becomes complicated in 2% of patients along their lives, typically before the age of 2 years [5]. These complications include gastrointestinal bleeding, acute inflammation, Littre's hernia, intestinal obstruction, and perforation [1, 6, 7]. The clinical

* Correspondence: hishamalmohamady@yahoo.com

pictures of these complications are non-specific and may be misdiagnosed with other gastrointestinal disorders like acute appendicitis, making its diagnosis challenging; that's why pediatricians and pediatric surgeons should be oriented by its presentations and complications [8]. In this study, we reported five cases with various presentations of MD in children.

Methods

We reviewed the record of pediatric emergency laparotomy with a final diagnosis of MD or complicated MD based on the final discharge summary—during the period from January 2016 to January 2020 at our institution and affiliated hospitals. Five records were retrieved with different presentations of MD. Special charts were designed to retrieve the following data from files: patients' demographics, clinical presentations, investigations, operative data, and postoperative outcome.

© The Author(s). 2020 **Open Access** This article is licensed under a Creative Commons Attribution 4.0 International License, which permits use, sharing, adaptation, distribution and reproduction in any medium or format, as long as you give appropriate credit to the original author(s) and the source, provide a link to the Creative Commons licence, and indicate if changes were made. The images or other third party material in this article are included in the article's Creative Commons licence, unless indicated otherwise in a credit line to the material. If material is not included in the article's Creative Commons licence and your intended use is not permitted by statutory regulation or exceeds the permitted use, you will need to obtain permission directly from the copyright holder. To view a copy of this licence, visit http://creativecommons.org/licenses/by/4.0/.







General Surgery Department, Faculty of Medicine, Tanta University, Tanta, Egypt

Case 1

A 5-year-old male child was admitted to the emergency hospital with acute lower abdominal pain of 4 days duration and repeated bilious vomiting. The temperature was 38.7 °C, and the pulse rate was 110 beats/min. Clinical examination revealed tenderness and rebound tenderness in the lower abdomen. Abdominal ultrasound was not reliable except for minimal free fluid in the pelvis. Exploration was done through lower infra-umbilical midline incision. The appendix was found normally looking. Exploration of the distal ilium revealed inflamed MD (Fig. 1). Wedge resection of the inflamed MD was performed. The patient had a good postoperative recovery and discharged from the hospital on the 5th postoperative day.

Case 2

A 3-year-old male child was admitted to the emergency department with lower abdominal pain of 3 days duration, repeated bilious vomiting, and abdominal distention. Vital signs were within normal range. Abdominal examination revealed abdominal distention with tenderness all over the abdomen and hyperaudible peristalsis in the lower abdomen. Plain x-ray in erect position revealed multiple air fluid levels. Abdominal ultrasound showed distended bowel loops with to and fro movements. Diagnosis of small intestinal obstruction was established. During laparotomy, a distended small intestinal loop obstructed by a fibrous band extending from MD to the umbilicus was found (Fig. 2). Excision of the fibrous band to release obstruction and wedge resection of the MD was done. The postoperative period was uneventful. The patient was discharged in the 5th postoperative day. Followup in the outpatient clinic extended for 6 months with favorable outcome.

Case 3

A 7-year-old boy presented with abdominal pain, repeated bilious vomiting of 4 days duration, and absolute constipation of 2 days duration. The temperature and blood pressure were normal. The pulse rate was 105/ min. Clinical examination revealed abdominal distention with hyperaudible peristalsis and empty per-rectal examination. Laboratory investigation revealed dehydration, hypokalemia, and leukocytosis. The case was diagnosed as small bowel obstruction, and this was confirmed by abdominal erect plain x-ray and abdominal ultrasonography. Initial resuscitation was conducted with intravenous fluid to correct dehydration and hypokalemia. Abdominal exploration revealed entrapment of proximal ileal loop into a recess formed by adhesion of the tip of giant MD to the cecum (Fig. 3). The proximal small intestinal loops were dilated but fortunately not ischemic. The hugely dilated small intestinal loops proximal to the obstruction was resected together with MD and the continuity of the bowel was restored with end-to-end anastomosis. Thepatient has an uneventful recovery after the surgery and was discharged on the 5th postoperative day with no recorded complications in the follow-up period which extended to 6 months.

Case 4

A 4-month-old male infant presented with continuous crying and bilious vomiting of 1 day duration. On clinical examination, the abdomen was distended with right inguinal irreducible swelling. The temperature was normal. Laboratory investigation revealed anemia, hypokalemia, and leukocytosis. Abdominal and inguinoscrotal ultrasonography revealed intestinal obstruction due to incarcerated right congenital inguinal hernia. Exploration was done through transverse incision on the lower abdominal crease. The hernia was dissected and the contents were delivered. A strangulated loop of the small intestine including MD was found (Fig. 4). Resection of the strangulated intestine and MD was done, with endto-end intestinal anastomosis. The hernia sac was closed. The patient was discharged on the 7th postoperative day. Follow-up was done for 6 months with no recurrence of hernia.

Case 5

A 7-day-old male neonate presented with continuous bilious vomiting, abdominal distention, and constipation of 2 days duration. On examination, the patient had abdominal distention with hernia of umbilical cord stump which showed black coloration. The laboratory investigation revealed elevated serum bilirubin, leukocytosis, anemia, and thrombocytopenia. Abdominal ultrasonography was done and revealed incarcerated umbilical hernia. Preoperative resuscitation was done with

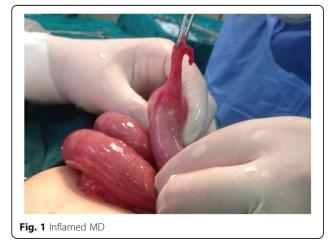

Page 2 of 6

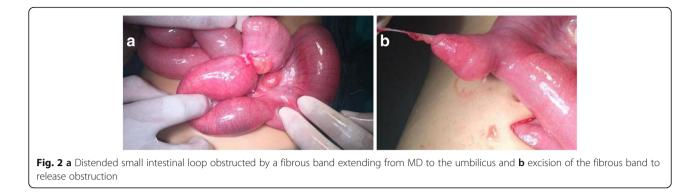

intravenous fluid, nasogastric decompression, and intravenous third-generation cephalosporin. Exploration of hernia sac was done which revealed entrapment of the ischemic small intestinal loop into the hernia sac with perforated MD (Fig. 5). Dissection of the intestine from the sac was done followed by resection of the perforated MD and end-to-end anastomosis. The patient was delayed in discharged (12 days) for management of jaundice and sepsis. Follow-up of the patient extended for 2 months. The surgical site was complicated by infection and was treated with daily dressings and oral antibiotics.

Discussion

Meckel's diverticulum usually appear as a pouch that originates from the antimesentric border of distal ileum at variable lengths from the ileocecal junction [9]. Its length ranged from 1 to 6 cm. It results from the persistence of omphalomesentric duct which usually fails to obliterate by the 5th week of gestation [10]. It is considered as a true diverticulum comprising all intestinal layers, and it usually possesses ectopic gastric, duodenal, colonic, pancreatic, and endometrial tissues in 30-50% of cases. The diverticulum has its blood supply from the omphalomesenteric artery which is derived from the ileal branch of the superior mesenteric artery [11]. MD has different presentations, and about 60% of symptomatic MD occurs in children. The most common presentation in children is gastrointestinal bleeding (40%) followed by different types of small intestinal obstruction (30%) and finally acute diverticulitis (20%) [12]. The remaining 10% of symptomatic MD occurs in infants younger than 1 year, and it presents with intestinal perforation [12]. The reported symptomatic MD in neonates is 20% of all pediatric cases and usually due to bowel obstruction. A perforated MD in neonates is very rare, and there are only seven reported cases in the English literature till 2008 [13-19]. The most common cause of neonatal MD perforation is necrotizing enterocolitis [20]. The less common causes include Hirschprung's disease, meconium ileus with cystic fibrosis, intestinal atresia, and volvulus neonatorum. In this study, we reported one case with perforated MD in neonate

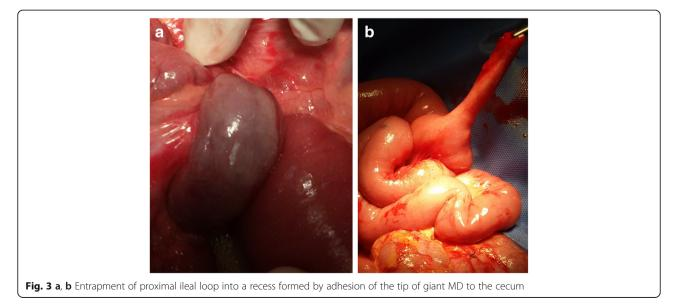

due to its incarceration in the hernia of umbilical cord.

Diagnosis of complications of Meckel's diverticulum is challenging. Although different imaging modalities like abdominal ultrasonography, abdominal CT scan, gastrointestinal contrast studies, and angiography can rarely diagnose this condition, Tc-99 m pertechnetate scan has a well-established high sensitivity in its diagnosis [21].

Prophylactic resection of asymptomatic MD is not recommended in children. Many reports advocate that normal looking MD that is discovered during surgery should not be resected unless if there is gross pathology suggestive the existence of ectopic tissue, giant diverticulum > 4 cm length, and narrow base < 2 cm wide. There are several approaches for dealing with complicated MD; a wedge or V-shaped resection was done for narrowbase diverticulum and resection anastomosis of a limited segment of small intestine in an inflamed or ulcerated diverticulum [22]. In the current study, both techniques were used according to these criteria.

Diverticulitis represents 20% of the symptomatic MD, and it is more common in adults than children [23]. The clinical manifestation is similar to the manifestation of

a

acute appendicitis and should be considered in patients complaining of right lower abdominal pain. If the appendix is normally looking during operation and the manifestation was not explained, the distal ileum should be delivered and explored for MD. The acute inflammation may be due to stasis and bacterial overgrowth which occurs due to obstruction of the lumen by fecolith, foreign body, or parasites [24]. Acute diverticulitis may be due to peptic ulceration of ileal ectopic gastric mucosa. It may be also due to torsion of the diverticulum and ischemia [25]. Untreated acute diverticulitis may lead to perforation and acute peritonitis. This condition should be managed surgically either by open or laparoscopic approach with resection of the inflamed MD at its base and closure perpendicular to the axis of the intestine. In the current study, the patient was presented by acute abdominal pain and repeated vomiting, but the preoperative investigation was not conclusive for the diagnosis. Exploration was done through infraumbilical midline incision and resection of the inflamed diverticulum was done.

Intestinal obstruction is the second common presentation in children. Intestinal obstruction due to MD can be presented by different mechanisms like (a) volvulus of the distal ileum due to fibrous band; (b) intussusception in which the diverticulum is a nidus to allow the invagination of the loop of the intestine into another one leading to ileoileal and ileocolic intussusception; (c) Littre's hernia in which the diverticulum incarcerate into inguinal or femoral hernia; (d) mesodiverticular band in which the distal ileum is entrapped beneath the blood supply of the diverticulum; (e) band extending between the diverticulum and the base of the mesentery of the ileum and cecum, forming a loop in which a part of ileum entrapped causing obstruction; (f) other causes include Meckel's diverticulum lithiasis, stricture secondary to chronic diverticulitis, carcinoid tumors, and gall stone ileus [8, 26-30]. Whatever the cause of obstruction, the patient presents with clinical picture of small intestinal obstruction like acute abdominal pain, repeated bilious



h

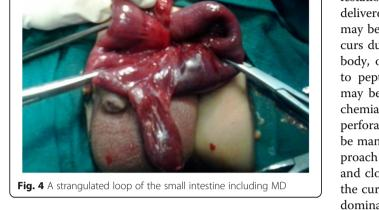

vomiting, abdominal distention, and constipation. Plain x-ray on the abdomen, abdominal ultrasonography, and may be abdominal CT are needed for the accurate diagnosis. Hence, intestinal obstruction should be treated as an emergency warranting immediate abdominal exploration either open or laparoscopic after good preoperative resuscitation [31, 32]. In this study, we presented three cases with different mechanisms of intestinal obstruction. The first case was a male child presented with volvulus of the ileal loop over a fibrous band extended from MD to the umbilicus. The second case was a male infant presented with incarcerated inguinal hernia entrapped a MD with ischemia. The third case was male child presented with Gordian knot due to entrapment of proximal ileal loop into another loop formed by adhesion of the tip of giant MD to the cecum. Exploration was done in all patients with limited resection of the MD or small intestinal resection.

Conclusions

The present study highlights different presentations of MD. Preoperative diagnosis of complications of MD is difficult, and it demands a high degree of suspicion. In most cases, it is an intraoperative surprise despite the availability of recent advanced imaging studies. Surgical interference is the main key of treatment of symptomatic MD either by wedge resection of a small base diverticulum or by resection anastomosis of the intestine in wide base and inflamed diverticulum.

Abbreviation

MD: Meckel's diverticulum

Acknowledgments

Not applicable.

Authors' contributions

All authors have read and participated in the work design and analysis of data and approved the final version of the manuscript.

Authors' information

Not applicable.

Funding

This study had no funding from any resource.

Availability of data and materials

The datasets used and/or analyzed during the current study are available from the corresponding author on reasonable request.

Ethics approval and consent to participate

This a retrospective study. A research ethical approval was not applicable; however, approval for the data collection and analysis for the purpose of the study was obtained from the scientific committee of the Department of General Surgery, Faculty of Medicine, Tanta University, Egypt.

Consent for publication

Informed consents were signed by all parents for surgery and data use in scientific purpose only at the time of management in Tanta University. All the private data of patients such as name, address and phone number or even identity photos will not appear in the research. The consents are in the patients' medical records.

Competing interests

All authors have no conflicts of interest or financial ties to disclose. Content have not published elsewhere, and the paper not being submitted elsewhere.

Received: 13 July 2020 Accepted: 20 October 2020 Published online: 30 November 2020

References

- Mackey WC, Dineen P. A fifty year experience with Meckel's diverticulum. Surg Gynecol Obstet. 1983;156(1):56–64.
- Akbulut S, Yagmur Y. Giant Meckel's diverticulum: an exceptional cause of intestinal obstruction. World J Gastrointest Surg. 2014;6(3):47–50.
- St-Vil D, Brandt ML, Panic S, Bensoussan AL, Blanchard H. Meckel's diverticulum in children: a 20-year review. J Pediatr Surg. 1991;26(11):1289– 92.
- Dumper J, Mackenzie S, Mitchell P, Sutherland F, Quan ML, Mew D. Complications of Meckel's diverticula in adults. Can J Surg. 2006;49(5):353–7.
- Huang CC, Lai MW, Hwang FM, Yeh YC, Chen SY, Kong MS, et al. Diverse presentations in pediatric Meckel's diverticulum: a review of 100 cases. Pediatr Neonatol. 2014;55(5):369–75.
- Rattan KN, Singh J, Dalal P, Rattan A. Meckel's diverticulum in children: our 12-year experience. Afr J Paediatr Surg. 2016;13(4):170–4.
- Sagar J, Kumar V, Shah DK. Meckel's diverticulum: a systematic review. J R Soc Med. 2006;99(10):501–5.
- Yahchouchy EK, Marano AF, Etienne JC, Fingerhut AL. Meckel's diverticulum. J Am Coll Surg. 2001;192(5):658–62.
- Moore KL, Persaud TVN. Clinically oriented embryology. In: W.B, editor. The developing human. Philadelphia: Saunders Company; 1993. p. 255–6.
- Soltero MJ, Bill AH. The natural history of Meckel's diverticulum and its relation to incidental removal. A study of 202 cases of diseased Meckel's diverticulum found in King County, Washington, over a fifteen year period. Am J Surg. 1976;132(2):168–73.
- Elsayes KM, Menias CO, Harvin HJ, Francis IR. Imaging manifestations of Meckel's diverticulum. AJR Am J Roentgenol. 2007;189(1):81–8.
- 12. Meguid M, Canty T, Eraklis AJ. Complications of Meckel's diverticulum in infants. Surg Gynecol Obstet. 1974;139(4):541–4.
- Gandy J, Byrne P, Lees G. Neonatal Meckel's diverticular inflammation with perforation. J Pediatr Surg. 1997;32(5):750–1.
- 14. Kumar P, Ojha P, Singh UK. Spontaneous perforation of Meckel's diverticulum in a neonate. Indian Pediatr. 1998;35(9):906–8.
- Oyachi N, Takano K, Hasuda N, Arai H, Koshizuka K, Matsumoto M. Perforation of Meckel's diverticulum manifesting as aseptic peritonitis in a neonate: report of a case. Surg Today. 2007;37(10):881–3.
- Yeh JT, Lai HS, Duh YC. Perforated Meckel's diverticulum in a neonate. J Formos Med Assoc. 1996;95(8):644–5.
- Ford EG, Woolley MM. Tracheoesophageal fistula associated with perforated Meckel's diverticulum. J Pediatr Surg. 1992;27(9):1223–4.
- Zahraa J, Abu-Ekteish F, Al Bassam AR, Nosir AA. Perforated Meckel's diverticulum in a neonate mimicking necrotizing enterocolitis. Pediatr Emerg Care. 2003;19(6):418–9.
- Chang YT, Lin JY, Huang YS. Spontaneous perforation of Meckel's diverticulum without peritonitis in a newborn: report of a case. Surg Today. 2006;36(12):1114–7.
- Bell MJ. Perforation of the gastrointestinal tract and peritonitis in the neonate. Surg Gynecol Obstet. 1985;160(1):20–6.
- Levy AD, Hobbs CM. From the archives of the AFIP. Meckel diverticulum: radiologic features with pathologic correlation. Radiographics. 2004;24(2): 565–87.
- Sharma RK, Jain VK. Emergency surgery for Meckel's diverticulum. World J Emerg Surg. 2008;3:27.
- Evers BM. Small Intestine. In: Townsend CM, editor. Sabiston Textbook of Surgery. 17th ed. Philadelphia: Elsevier; 2004. p. 1366–8.
- Chirdan LB, Yusufu LM, Ameh EA, Shehu SM. Meckel's diverticulitis due to Taenia saginata: case report. East Afr Med J. 2001;78(2):107–8.
- Bennett GL, Birnbaum BA, Balthazar EJ. CT of Meckel's diverticulitis in 11 patients. AJR Am J Roentgenol. 2004;182(3):625–9.
- Zani A, Eaton S, Rees CM, Pierro A. Incidentally detected Meckel diverticulum: to resect or not to resect? Ann Surg. 2008;247(2):276–81.
- 27. Mendelson KG, Bailey BM, Balint TD, Pofahl WE. Meckel's diverticulum: review and surgical management. Curr Surg. 2001;58(5):455–7.

- Tomikawa M, Taomoto J, Saku M, Takeshita M, Yoshida K, Sugimachi K. A loop formation of Meckel's diverticulum: a case with obstruction of the ileum. Ulus Travma Acil Cerrahi Derg. 2003;9(2):134–6.
- Sy ED, Shan YS, Tsai HM, Lin CH. Meckel's diverticulum associated with ileal volvulus in a neonate. Pediatr Surg Int. 2002;18(5-6):529–31.
- Neidlinger NA, Madan AK, Wright MJ. Meckel's diverticulum causing cecal volvulus. Am Surg. 2001;67(1):41–3.
- Smart N, Immanuel A, Mercer-Jones M. Laparoscopic repair of a Littre's hernia with porcine dermal collagen implant (Permacol). Hernia. 2007;11(4): 373–6.
- 32. Vasquez JCLS, Coimbra R, Hoyt DB. Small bowel obstruction caused by a Meckel's diverticulum enterolith. Internet J Surg. 2002;3:2.

Publisher's Note

Springer Nature remains neutral with regard to jurisdictional claims in published maps and institutional affiliations.

Submit your manuscript to a SpringerOpen[™] journal and benefit from:

- ► Convenient online submission
- ► Rigorous peer review
- ► Open access: articles freely available online
- ► High visibility within the field
- ► Retaining the copyright to your article

Submit your next manuscript at ► springeropen.com