LETTER TO THE EDITOR

Open Access

Troubleshooting the cause to post-operative pain following gastric fundoplication



Karthik Srinivas¹ and R. Sripriya^{1,2*}

To the editor,

A 45-year-old female patient was taken up for gastric fundoplication. An epidural catheter was inserted at T 10-11 interspace, and general anesthesia was administered. The intraoperative period was uneventful. A 14-Fr nasogastric tube which was inserted after intubation was left in situ after the procedure. Post-operative day 0 and day 1 went uneventful. The patient was pain-free with an epidural top-up of 8 ml of 0.125% bupivacaine hydrochloride 6th hourly and intravenous paracetamol 1 gm, 8th hourly. The nasogastric tube was removed by the surgeons at 5:00 pm on POD 1. By 5:00 am the next day, the patient complained of abdominal pain despite receiving round-the-clock epidural top-ups which became intolerable by 8:00 am and the acute pain services were alerted. The pain did not subside even with a supplemental epidural top up of 10 ml of 0.25% bupivacaine hydrochloride and parenteral analgesics. To rule out any migration of the epidural catheter, we went ahead to fluoroscopically confirm the position of the epidural catheter using contrast (3 ml of Iohexol 240 mg/ml) through the catheter (Hermanides et al. 2012). The Fluoroscopic study revealed a tram-track spread of contrast with spillage of the same through the intervertebral foramen confirming the catheter to be in the epidural space (Fig. 1A). Incidentally, massive gastric distension was observed although clinically a severely distended abdomen was not evident (Fig. 1A). The patient had immediate relief after reinsertion of a nasogastric tube and deflation of the stomach (Fig. 1B).

"Gas-bloat" can occur due to the obstruction of gas blowing into the esophagus following Nissen's fundoplication either due to surgically altered physiology of the gastroesophageal junction or surgical injury of the vagus nerve (Richter 2013). "Gas-bloat" syndrome was not considered in this patient as it was the second post-operative day, and the abdominal distention was also not clinically evident. The distension, if not treated timely, can even result in gastric necrosis (Salinas et al. 2014). The clinical situation further emphasizes that the severe visceral pain resulting from distension of a hollow viscera cannot be effectively mitigated with epidural analgesia. Clinching the diagnosis is the key for providing a simple treatment for a severe discomfort caused by gastric distension.

The authors certify that they have obtained appropriate patient consent to report the images and other clinical information to be reported in the journal. The patient understands that name and initials will not be published and due efforts will be made to conceal identity, but anonymity cannot be guaranteed.

*Correspondence: docsripriya@gmail.com

² Department of Anaesthesiology, 9 All India Institute of Medical Sciences, Mangalagiri, Andhra Pradesh 522502, India

Full list of author information is available at the end of the article



© The Author(s) 2022. **Open Access** This article is licensed under a Creative Commons Attribution 4.0 International License, which permits use, sharing, adaptation, distribution and reproduction in any medium or format, as long as you give appropriate credit to the original author(s) and the source, provide a link to the Creative Commons licence, and indicate if changes were made. The images or other third party material in this article are included in the article's Creative Commons licence, unless indicated otherwise in a credit line to the material. If material is not included in the article's Creative Commons licence and your intended use is not permitted by statutory regulation or exceeds the permitted use, you will need to obtain permission directly from the copyright holder. To view a copy of this licence, visit http://creativecommons.org/licenses/by/4.0/.

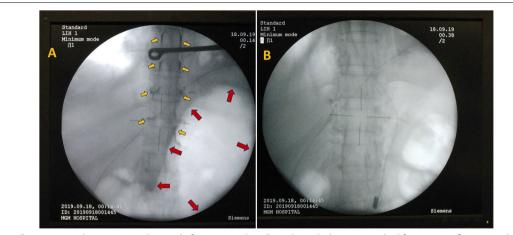

Fig. 1 A The yellow arrows indicate tram-track spread of contrast with spillage through the intervertebral foramen confirming epidural placement of the catheter. The red arrows indicate the massively distended stomach. In panel **B**, the stomach is seen deflated after insertion of the nasogastric tube

Acknowledgements

Nil.

Authors' contributions

SK: Literature search, manuscript preparation, Guarantor. RS: Concepts, design, literature search, manuscript preparation, manuscript editing, manuscript review, guarantor. Both authors read and approved the final manuscript.

Funding

Nil.

Availability of data and materials NA.

Declarations

Ethics approval and consent to participate NA.

Consent for publication

Patient consent to report the images and other clinical information to be reported in the journal has been obtained. The patient understands that name and initials will not be published and due efforts will be made to conceal identity, but anonymity cannot be guaranteed.

Competing interests

The authors have no competing interests to declare.

Author details

¹Department of Anaesthesiology, Mahatma Gandhi Medical College and Research Institute, Sri Balaji Vidyapeeth University, Pillaiyarkuppam, Puducherry 607402, India. ²Department of Anaesthesiology, 9 All India Institute of Medical Sciences, Mangalagiri, Andhra Pradesh 522502, India.

Received: 13 August 2021 Accepted: 19 March 2022 Published online: 01 April 2022

References

Hermanides J, Hollmann MW, Stevens MF, Lirk P (2012) Failed epidural: causes and management. Br J Anaesth 109:144–154

Richter JE (2013) Gastroesophageal reflux disease treatment: side effects and complications of fundoplication. Clin Gastroenterol Hepatol 11:465–471 Salinas J, Georgiev T, González-Sánchez JA, López-Ruiz E, Rodríguez-Montes JA (2014) Gastric necrosis: a late complication of Nissen fundoplication.

World J Gastrointest Surg 6:183–186

Publisher's Note

Springer Nature remains neutral with regard to jurisdictional claims in published maps and institutional affiliations.

Submit your manuscript to a SpringerOpen[®] journal and benefit from:

- Convenient online submission
- ► Rigorous peer review
- Open access: articles freely available online
- High visibility within the field
- Retaining the copyright to your article

Submit your next manuscript at > springeropen.com