Journal of the Egyptian Society of Parasitology, Vol.52, No.1, April 2022 J. Egypt. Soc. Parasitol. (JESP), 52(1), 2022: 107 - 116 (Online: 2090-2549)

EFFECT OF LACTOBACILLUS ACIDOPHILUS ON TRICHINELLA SPIRALIS MUSCLE LARVAE IN EXPERIMENTALLY INFECTED MICE COMPARED TO ITS EFFECT WHEN COMBINED WITH ALBENDAZOLE AND/OR NITAZOXANIDE

By NARDEEN ZAKKA BOCKTOR^{1*}, MOHAMED EL-SAIED², and NAGLAA F. A. IMAM¹

Department of Medical Parasitology, Faculty of Medicine¹, and Department of Pathology, Faculty of Veterinary Medicine, Cairo University^{1,2} (*Correspondence: nzbocktor@kasralainy.edu.eg ORCID ID: https://orcid.org/0000-0002-4194-8338)

Abstract

This study evaluated the therapeutic and synergistic effects of Lactobacillus acidophilus (L. acidophilus), a probiotic, and nitazoxanide (NTZ) as compared to the used, albendazole (ABZ), as single therapy and in combination. ABZ/L. acidophilus-treated group showed the highest reduction of encysted larvae (92.5%) as compared to control and to ABZ-treated mice. Also, NTZ treatment showed a significant decrease in larval counts compared to control (40.95%), which was comparable to that produced by L. acidophilus single therapy. But, combined NTZ with L. acidophilus caused a significantly higher reduction of larvae (56.62%) highlighted synergistic abilities of both. Histopathological examination showed marked decrease in larval counts and inflammatory reactions in ABZ/L. acidophilus-treated group. Combined L. acidophilus with other therapeutics caused increased eosinophilia degeneration and larval replacement. Key words: Trichinella spiralis larvae, Lactobacillus acidophilus, Nitazoxanide, Albendazole.

Introduction

Trichinellosis is a zoonotic nematode parasitic disease caused mainly by Trichinella spiralis represents a worldwide threat, despite intensive control efforts (Pozio, 2018), as a zoonotic foodborne parasitosis (Wang et al, 2020). In Egypt and other Arab Countries, human trichinellosis was rare, and stems mainly from religious practices and food habits (Youssef and Uga, 2014). Sylvatic trichinellosis is prevalent in the Mediterranean regions, and, domestic trichinellosis was reported in Egypt in slaughtered pigs (Morsy et al, 2000), and naturally infected rats (Morsy et al, 1989), rodents collected from and around abattoirs in Alexandria with a rate of 13.3% (Loutfy et al, 1999) and diaphragms of 2 stray dogs killed during a governmental anti-rabies campaign in Cairo (Mikhail et al, 1994).

Signs, symptoms, severity and duration of trichinellosis varied. Nausea, diarrhea, vomiting, fatigue, fever, and abdominal discomfort are often the first symptoms Headaches, fevers, chills, cough, swelling of the face and eyes, aching joints and muscle pains, itchy skin, diarrhea, or constipation may follow the first symptoms. If infection is heavy, patients may experience difficulty coordinating movements, and have heart and breathing problems. In severe cases, death can occur. For mild to moderate infections, most symptoms subside within a few months. Fatigue, weakness, muscle pain, and diarrhea may last for month. When a human or animal eats meat with infective Trichinella larvae, the acid in stomach dissolves the hard covering of the cyst around the larvae and releases the worms, which pass into the small intestine and, in 1-2 days, become mature. After mating, adult females lay eggs. Eggs develop into immature worms, travel via the arteries, and are transported to muscles, in the muscles, the worms curl into a ball and encyst; where they form intact capsules by the 30th day of infection (Othman et al, 2016). During muscular phase, larvae induced an inflammation responsible for the associating myositis (Bruschi and Chiumiento, 2011), and elicited a robust immunological and allergic response (Bucková et al, 2015).

Some of these infected myocytes develop into nurse cells that nourish the larval stage and shelter it from the immunological reactions of the host (Ock *et al*, 2013). To reach this target, the parasite induces new vascular formations (angiogenesis) around collagenous capsule (Park *et al*, 2015).

Albendazole (ABZ) is currently a preferred therapeutic agent for treatment of infection with *T. spiralis*. It is a benzimidazole derivative that works against intestinal and systemic parasite on a broad scale (Horton, 2002; Casulli *et al*, 2006). However, its effectiveness is hampered by its lower activity against encapsulated larvae, limited water solubility, the increase in developing resistance and being contraindicated in children and pregnant women (Yadav and Temjenmongla, 2012).

On considering the available drugs, their side effects and possible resistance development, a shortage in the addition of new drugs is obvious, mostly due to weak funding (Soliman *et al*, 2016). Repositioning already approved drugs, as an alternative, seems a more feasible approach (Panic *et al*, 2014).

Nitazoxanide (NTZ) is a broad-spectrum thiazolide compound that was initially used as an antiprotozoal and antibacterial agent (Gilles and Hoffman, 2002), but it was frequently explored for its antiviral and antihelminthic potentials (Hemphill *et al*, 2006). NTZ proved effectiveness against some zoonotic nematodes as *Ascaris, Ancylostoma, Enterobius* and *Strongyloides* (Fonseca-Salamanca *et al*, 2003), with a higher efficacy against *T. spiralis* muscle larvae than adults (Ashour *et al*, 2016).

Probiotics are living microorganisms that have beneficial effects on human health (Hill *et al*, 2014) with proven safety and approved efficacy criteria (Gibson and Fuller, 2000). Probiotic bacteria anti-parasitic properties increasingly approached during years (El Temsahy *et al*, 2015). Probiotics have lowered the parasite burden and the related pathological alterations in experimental trichinellosis through the stimulation of local and systemic immune reactions (Bautista-Garfias *et al*, 1999, 2001; Martínez-Gómez *et al*, 2009, 2011; El Temsahy *et al*, 2015; Dvorožňáková *et al*, 2016). Probiotics induce a non-specific stimulation of the immune system (Costamagna, 2005) with activation of various mediators as interleukin-2, interfferon-gamma and nitric oxide production (Kato *et al*, 1999). Bacterial products as lactic acid, acetic acid, and others played vital role against parasites (Buckova *et al*, 2018).

This study aimed to assess the effects of ABZ, NTZ and a probiotic, *Lactobacillus acidophilus* (*L. acidophilus*) on *Trichinella spiralis* encapsulated muscle larvae, in experimentally infected mice, given alone or combined with *Lactobacillus* (ABZ/*L. acidophilus*) and (NTZ /*L. acidophilus*) by parasitic burden and histopathological changes in treated mice.

Materials and Methods

Experimental animals: A total of seventy laboratory-bred male Swiss albino mice, 8week old and weighing approximately 22gm were used. They were obtained from and maintained at Theodore Bilharz Research Institute (TBRI) animal house in Giza Governorate. All animal handling and experi-mental procedures were conducted according to the national and institutional guidelines and ethics for the care and use of laboratory animals. They were kept under 12hrs light/ dark regime and adjusted temperature and humidity conditions. They received standard pelleted diet and water ad libitum, and dweelt in well-ventilated, regularly cleaned customized housing-boxes.

Trichinella spiralis: *T. spiralis* isolate was maintained by serial passages in laboratory mice, with released from muscles by pepsin-hydrochloric acid (HCL) artificial digestion. After 12hrs fasting, each mouse was infected orally with 250 larvae in 250µl saline administered using an especially adapted tuberculin syringe with a blunt, ball-tipped, curved needle (Wassom *et al*, 1984).

Drugs: Albendazole (Alzental) suspension as 20mg/ml (EIPICO) was administered *per os* in a dose of 50mg/kg/day for 3 consecutive days; 35th day post-infection (Fahmy and Diab, 2021). Nitazoxanide (Nanazoxid) as 100mg/5ml suspension, product of Medizen, Utopia Pharmaceuticals, Egypt, was given at a daily oral dose of 50mg/kg for 14 consecutive days (Ashour *et al*, 2016). Probiotic bacteria; *Lactobacillus acidophilus* (*L. acidophilus*) Natrol LLC, United States were administered orally at a dosage of 10^9 CFU/ ml/100µl daily for 5 consecutive days (Bucková *et al*, 2018).

Experimental design: Seventy clean laboratory bred male mice were divided into seven groups of 10 mice each and were infected with 250 T. spiralis larvae orally. They were G1: Negative control group (neither-infected nor treated); G2: Positive control (infected with T. spiralis larvae, non-treated); G3: ABZ-treated with 50 mg/kg/day for 3 consecutive days; G4: NTZ-treated with nitazoxanide 50mg/kg/day for 14 consecutive days; G5: L. acidophilus-treated with L. acidophilus 10⁹ CFU/ml/100µl daily for 5 consecutive days; G6: ABZ/L. acidophilus-treated with albendazole 50mg/kg/ day for 3 consecutive days + L. acidophilus 10^9 CFU/ ml/100µl daily for 5 consecutive days; G7: NTZ/L. acidophilus-treated with nitazoxanide 50mg/ kg/day for 14 consecutive days + L. acidophilus 10^9 CFU/ml/ 100µl daily for 5 consecutive days. Treatment started on 35^{th} day P.I. and sacrificed on the 50^{th} day.

Isolation of T. spiralis muscle larvae: After scarification, each mouse was dissected and muscle mass was digested with a mixture of 1% pepsin & 1% HCL in 1000ml distilled water and incubated at 37°C (Martinez-Gomez et al, 2009). Incubation was maintained for 2hrs with stirring on an electric stirrer. Digested mixture was strained through a sieve (50mesh/inch) to separate any coarse particles and re-strained using a sieve (200-mesh/inch) to collect larvae, which were washed with phosphate-buffered saline (PBS). This step was repeated to remove any acid residues, and then 200ml of PBS was added to re-suspend to collect larvae in a conical flask. After settling, the supernatant was discarded and larvae/ml in sediment was counted by conventional light microscope, using a hemocytometer (Denham, 1965).

Histopathological studies: Skeletal muscle samples were fixed in 10% neutral bufferedformalin and processed for paraffin embedding, sectioning at 5um thickness and stained with Hematoxylin and Eosin (H&E). Ten low power microscopic fields (10x) were examined and scored for larval number as follows; score 1 = < 5larvae/field, score 2 = 5-10larvae/field and score 3 =>10larvae/ field. Inflammatory reaction intensity was scored as mild = 1, moderate = 2 and intense reaction = 3 (Othman *et al*, 2016).

Statistical methods: Data were coded and analyzed using the Statistical Package for the Social Sciences (SPSS) version 28 (IBM Corp., Armonk, NY, USA), as mean and standard deviation. Comparisons between groups were done using ANOVA with multiple comparisons post hoc test for normally distributed quantitative variables while non-parametric Kruskal-Wallis test and Mann-Whitney test were used for abnormally distributed quantitative variables (Chan, 2003). Pvalues less than 0.05 were considered statistically significant.

Results

Trichinella larvae in muscles: All treated groups showed a significant reduction in *T. spiralis* muscle larvae load as compared to the infected non-treated control ones (P <0.001) The NTZ and *L. acidophilus*-treated groups showed a significant decrease in muscle larvae numbers compared to infected control group (P <0.001). ABZ alone displayed a high significant in number of larvae as compared to either drug alone (P <0.001).

ABZ /L. acidophilus combination showed marked decrease in parasitic load (P <0.001) with highest reduction of muscle larvae (92.5%) followed by ABZ (78.26%), NTZ/ L. acidophilus combination (56.62%) and then NTZ and L. acidophilus alone (40.95%) and (40.76%) respectively.

Histopathological results: Skeletal muscle in positive control showed many encysted larvae diffusely embedded in muscles sarcoplasm, with intense inflammatory reactions in form of lymphocytes, plasma cells and histiocytes infiltrating infected muscle fibers and pericapsular area of encysted larvae.

ABZ-treated group showed decreased encysted larvae numbers with degeneration and thinning of collagen capsule and decreased lymphocytic cellular infiltration. ABZ/ *L. acidophilus*-treated group showed a marked improvement with reduction in encysted larvae numbers, and destruction of collagen capsule, internal structure of larvae, and calcification of some degenerated parts. Fibrosis with chronic cellular infiltrates was in few skeletal muscles as a form of muscular healing, replacing degenerated and necrosis cyst. In NTZ-treated mice, mild inflammatory cellular infiltrates were around intact collagen capsule with degeneration of encysted larvae. Capsule thinning was in NTZ/*L*. *acidophilus*-treated ones with fragmentation of encysted larvae and pericapsular lymphocytic cellular infiltration. Viable larvae with moderate inflammatory reaction was in *L*. *acidophilus*-treated mice.

Score of encysted larval number and inflammatory intensity significantly decreased in all groups as compared to control. Reduction was more in ABZ/*L. acidophilus*-treated mice with improvement degree in ABZ treated mice and NTZ/*L. acidophilus*-treated as compared to NTZ &/or *L. acidophilus* alone. Details were given in table (1) and figures (1, 2, 3 & 4)

able 1. Weath, standard deviation & reduction 76 of 1. spiralls encysted muscle larvae in positive control and treated groups								
	Encysted larvae	Positive	ABZ	ABZ &	NTZ	NTZ &	<i>L</i> .	<i>p</i> -value
	load in muscles	control		L. acidophilus		L. acidophilus	acidophilus	
	Mean	10720.00	2330.00*	800.00*	6330.00*	4650.00*	6350.00*	< 0.001
	SD	858.68	371.33	235.70	434.74	568.14	419.66	
	Reduction		78.26%	92.5%	40.95%	56.62%	40.76%	
ADZ = Albert desete NTZ = Nite even ide *Similar and the sector of the sector								

Table 1: Mean, standard deviation & reduction % of *T. spiralis* encysted muscle larvae in positive control and treated groups.

ABZ= Albendazole, NTZ= Nitazoxanide, *Significance at P < 0.05 compared to positive control

Discussion

None of the available classic treatments for human infection with *Trichinella* can be looked upon as a fully effective therapy (Patra and Sarkar, 2014). Benzimidazoles, especially ABZ and mebendazole were considered more effective if administered early in infection as they are lethal to adult worms and non-settled larvae but they have lower potency against encapsulated larvae in man (Pozio *et al*, 2001; Gottstein *et al*, 2009).

On the other hand, vaccine development is a costly, tedious process, slowed by the parasite's complicated antigenicity (Yang *et al*, 2010). With no effective management for late larval stages, emerged the demand to investigate effective alternatives (Bautista-Garfias *et al*, 2002).

In the present study, combination of *L. acidophilus* with drugs resulted in an interestingly significant decrease in encysted larval load in muscles that was highest with the ABZ/*L. acidophilus* combination (92.5%) & with NTZ/*L. acidophilus* (56.62%) compared with control group. It also showed a significant difference compared to the observed decrease with single drug administration of either ABZ (78.26%) or NTZ (40.95%) therapy. On the same accord, a similar study by Fathy *et al.* (2021), documented that combined probiotics with ivermectin for treatment of *Trichinella* in mice resulted in an 88.1% reduction in larval load compared to probiotics (38.2%), and ivermectin (79.6%) separately. This suggested that *L. acidophilus* use was beneficial in drug combinations therapies. In addition, this effect of oral bacterial intake on distant tissue larval stages indicates an immune response modulation.

In agreement, recent studies as to the regulation of host immune response as a promising approach to control *T. spiralis* infection in man (Wang *et al*, 2020). Actually, during the last decade, probiotics were studied as a non-chemical therapeutic for the treatment of various intestinal and extra-intestinal pathogens. They have a direct beneficial effect on the intestinal environment. Other studies pointed to their immune modulation abilities and the possible potency of some of their secreted active molecules that can alter the parasites' pathogenicity (Travers *et al*, 2011). Probiotics immunomodulatory effects were not limited to the intestinal zone but extend to affect distant organs (Frederich *et al*, 2017). *Lactobacilli* are reported to promote T-cell proliferation in muscle phase of *T. spiralis* infection (Dvorožňáková *et al*, 2016). Moreover, probiotics have a stimulatory effect on polymorphonuclear leukocytes (PMNL) respiratory burst activity and can increase phagocytosis. But, this may be maintained for only 2 to 3 weeks after parasitic infection (Dvorožňáková *et al*, 2019).

In the current study, *L. acidophilus* was administered orally for 5 days starting on the 35^{th} day P.I, to study its effect on encysted larvae in muscle tissue. On scarification, a significant decrease in larval load compared to control group was observed (40.76%); though it was not as high as in the mentioned combinations. This agreed with Bautista-Garfias *et al.* (1999) who recorded that *Lactobacillus casei* induced larval load reduction starting from 46.6% and also Fathy *et al.* (2021) who found a comparable reduction of 38%.

On the contrary, oral administration of L. acidophilus was reported by El Temsahy et al. (2015) to produce a 60% decrease in larval load on the 28th day of infection. Also, Farrag et al. (2021) reported a 73.5% larval reduction on oral administration of L. acidophilus. However, both studies administrated the treatment a week before infection, thus assessing L. acidophilus effect as a prophylactic rather than a therapeutic agent. Their higher effect may be attributed to affecting adult worms' survival or fertility, and destroying newborn larvae, rather than a direct action on the encysted larval stage.

In the current study, NTZ against *T. spi*ralis caused decrease in muscle larvae load (40.95%) compared to control group. In the same context, Ashour *et al.* (2016) and Hassan *et al.* (2021) reported encysted larval count decrease after the NTZ therapy with a reduction 76.7% and 73.7% respectively. Results were reported against other nematode larvae like *Toxocara canis in vivo* with reduction 61.2% (Delgado *et al*, 2008), even cestodal larvae like hydatid protoscolices showed reduced motility *in vitro* (Soliman *et al*, 2016). But, neither Fonseca-Salamanca *et al*. (2003), nor Speich *et al*. (2012) reported NTZ activity against pre-adult stages of *T. spiralis in vitro*, or on *Trichuris trichura* in children.

In the present study, anthelminthic activity of NTZ (40.95% reduction) was exceeded by that of ABZ (78.26%) as compared to controls. However, Reuter *et al.* (2006) reported a faster effect of NTZ on multilocular hydatid cysts. Deep tissue larvae need high drug bioavailability which is limited by poor absorption of benzimidazoles (Petri, 2011). Also, NTZ administration needed a repeated dosing, through a long period of time, to give an effective anthelminthic threshold in blood (Hu *et al*, 2013; Ashour *et al*, 2016). Thus, in the current study, NTZ was administered for two weeks.

In the present study, NTZ showed a significantly higher efficacy when combined with probiotics compared to single administration, 56.62% versus 40.95% reduction respectively. This agreed with the NTZ synergistic activity in combination with other anthelminthic drugs like ABZ, pyrantel[®] (Somvanshi *et al*, 2014) and ivermectin[®] (Hassan *et al*, 2021).

The present histopathological treated mice showed a significant decrease in encysted larvae and inflammatory reactions compared to control. ABZ/*L. acidophilus* treated mice showed the least number of muscle larvae with minimal inflammatory cellular infiltrates. This agreed with Fahmy and Diab (2021), who reported that lymphocytic and fibroblastic cellular infiltrations were signs of improvement and elimination of degenerated encysted larvae, by albendazole/mefloquine group. *Lactobacillus* has a marked effect on the vitality of larvae, and contribute to their demise, especially by hydrogen peroxide reduction in larval load (Buckova *et* al, 2018).

Also, NTZ-treated group showed larval fragmentation with a significant decrease in their numbers and moderate inflammation compared to control group. Lower inflammatory reactions and larval counts were seen with NTZ/L. acidophilus treated group with thinning of the cyst capsule and eosinophilic material deposition. This agreed with Ashour et al. (2016) and Hassan et al (2021) reported similar NTZ results with encysted larvae (late infection). The latter also acknowledged a better reduction in larvae, inflamemation and infiltration of destroyed capsule using NTZ-drug combination with ivermectin. This also advocated that NTZ synergistic effect with other anthelminthic drugs.

In the current study, marked degenerative changes; larval obliteration and intracapsular eosinophilic amorphous material deposition were more noticed on using drug combinations rather than single therapy. This might indicate a synergistic potency of probioticsdrug combinations reported as histopathological changes rather than a parasitic load decrease (unviable encysted larvae). Fathy et al. (2021) found that probiotics caused fair histopathological improvement, but, including them in a combined therapy lead to a significantly higher decrease of larvae and inflammatory reactions, with recognizable replacement of larvae with homogenous degenerative material.

Conclusion

Generally, trichinosis is serious zoonotic infectious parasite particularly in pigs rearing countries

L. acidophilus significantly improved the albendazole treatment of *T. spiralis* encysted larvae. Also, *L. acidophilus* and NTZ combination showed synergistic effect in treating encysted larvae. *L. acidophilus* has anthelminthic action particularly when combined with albendazole

References

Ashour, DS, Abou Rayia, DM, Saad, AE, El-Bakary, RH, 2016: Nitazoxanide anthelmintic activity against the enteral and parenteral phases of trichinellosis in experimentally infected rats. Exp. Parasitol. 170:28-35.

Bautista-Garfias, CR, Fernandez, AR, Posadas Beltran, A, Ixta Rodriguez, O, 2002: Establishment of *Trichinella spiralis* in BALB/c mice treated with *Lactobacillus casei* administered intraperitoneally and orally. Tec. Pecu. Mex. 40:165-68.

Bautista-Garfias, CR, Ixta, O, Orduña, M, Martínez, F, Aguilar, B, *et al*, 1999: Enhancement of resistance in mice treated with *Lactobacillus casei*: Effect on *Trichinella spiralis* infection. Vet. Parasitol. 80, 3:251-60.

Bautista-Garfias, CR, Ixta-Rodríguez, O, Martínez-Gómez, F, Lopez, MG, Aguilar-Figueroa, B R, 2001: Effect of viable or dead *Lactobacillus casei* organisms administered orally to mice on resistance against *Trichinella spiralis* infection. Parasite. 8, 2:226-228.

Bruschi, F and Chiumiento, L, 2011: *Trichinella* inflammatory myopathy: Host or parasite strategy? Parasit. Vect. 4:42.

Bucková, B, Dvorožňáková, E, Hurníková, Z, Lauková, A, 2015: Administration of bacteriocin-producing and probiotic bacterial strains attenuate the outcome of mouse *Trichinella spiralis* infections. Folia 59, 4:241-6.

Buckova, B, Hurnikova, Z, Laukova, A, Revajova, V, Dvoroznakova, E, 2018: The antiparasitic effect of probiotic bacteria via limiting the fecundity of *T. spiralis* female adults. Helminthologia 55, 2:102-111.

Casulli, A, Gomez, MA, Gallinella, B, Turchetto, L, Pozio, E, 2006: 2-Hydroxypropyl-β-cyclodextrin improves the effectiveness of albendazole against encapsulated larvae of *Trichinella spiralis* in a murine model. J. Antimicrob. Chemoth. 58: 886-90.

CDC, **2020**: Parasites - Trichinellosis (also known as Trichinosis) Trichinellosis FAQs

Chan, YH, 2003: Biostatistics102: quantitative data - parametric and non-parametric tests. Singapore Med. J. 44, 8:391-6.

Costamagna, SR, 2005: Effect of oral administration of probiotic agents on *T. spiralis*-infected mice. Maio-ago. 34, 2:129-35.

Delgado, OM, Fernandez, G, Silva, S, Ramirez, O, Romero, J, *et al*, 2008: Preliminary evidence of nitazoxanide activity on *Toxocara canis* in a mouse model. Int. J. Antimicrob. Agents 31:e182-4.

Denham, DA, 1965: Studies with methyridine

and *Trichinella spiralis*. I. Effect upon the intestinal phase in mice. Exp. Parasitol. 17:e10-4.

Dvorožňáková, E, Bucková, B, Hurníková, Z, Revajová, V, Lauková, A, 2016: Effect of probiotic bacteria on phagocytosis and respiratory burst activity of blood polymorphonuclear leukocytes (PMNL) in mice infected with *Trichinella spiralis*. Vet. Parasitol. 231:69-76.

Dvorožňáková, E, Vargová, M, Lauková, A, 2019: *Ex vivo* proliferation of T and B cells from mice modulated by probiotic strains and *Trichinella spiralis* infection. Slovenský Veterinársky Časopis. 44, 1:58-61.

El Temsahy, MM, Ibrahim, IR, Mossallam, S F, Mahrous, H, Bary, AA, *et al*, 2015: Evaluation of newly isolated probiotics in the protection against experimental intestinal trichinellosis. Vet. Parasitol. 214, 3/4:303-14.

Fahmy, AM, Diab, TM, 2021: Therapeutic efficacy of albendazole and mefloquine alone or in combination against early and late stages of *Trichinella spiralis* infection in mice. Helminthologia 58, 2:179-87.

Farrag, HM, Huseein, EA, Abd El-Rady, NM, Mostafa, FA, Mohamed, SS, *et al*, 2021: The protective effect of *Lactobacillus acidophilus* on experimental animals challenged with *Trichinella spiralis*; new insights on their feasibility as prophylaxis in *Trichinella spiralis* endemic area. Ann. Parasitol. 67, 2:195-202.

Fathy, ZE, Kamal, NM, Elkholy, WA, Ibrahim, SM, 2021: Muscular myogenin expression in probiotics and ivermectin treated trichinellosis murine model. AUJV 3, 1:1-16.

Fonseca-Salamanca, F, Martinez-Grueiro, M M, Martinez-Fernandez, AR, 2003: Nematocidal activity of nitazoxanide in laboratory models. Parasitol. Res. 91, 4:321-324.

Friedrich, A, Paz, M, Leoni, J, González Maglio, D, 2017: Message in a bottle: dialog between intestine and skin modulated by probiotics. IJMS 18, 6:1067-9.

Gibson, GR, Fuller, R, 2000: Aspects of *in vitro* and *in vivo* research approaches directed toward identifying probiotics and prebiotics for human use. J. Nutr. 130, 2:391S-5.

Gilles, HM, Hoffman, PS, 2002: Treatment of intestinal parasitic infections: a review of nitazoxanide. Trends Parasitol. 18:95-97.

Gottstein, B, Pozio, E, Nöckler, K, 2009: Epidemiology, diagnosis, treatment, and control of trichinellosis. Clin. Microbiol. Rev. 22, 1: 127-45.

Hassan, MM, El-Rahman, A, Mostafa, E, El-Hamed, A, Fakhry, E, *et al* 2021: The impact of nitazoxanide loaded on solid lipid nanoparticles on experimental trichinellosis. ZUMJ 27, 6:1074-84.

Hemphill, A, Mueller, J, Esposito, M, 2006: Nitazoxanide, a broad-spectrum thiazolide antiinfective agent for the treatment of gastro-intestinal infections. Exp. Opin. Pharmacother. 7: e953-64.

Hill, C, Guarner, F, Reid, G, Gibson, GR, Merenstein, DJ, *et al*, 2014: Expert consensus document: International scientific association for probiotics and prebiotics consensus statement on the scope and appropriate use of the term probiotic. Nat. Rev. Gastroenterol. Hepatol. 11:506-14.

Horton, J, 2002: Albendazole: a broad spectrum anthelminthic for treatment of individuals & populations. Cur. Op. Infect. Dis. 15: 599-608.

Hu, Y, Ellis, BL, Yiu, YY, Miller, MM, Urban, JF, *et al*, 2013: An extensive comparison of the effect of the anthelminthic classes on diverse nematodes. PLoS One 8:e70702.

Kato, I, Tanaka, K, Yokokura, T, 1999: Lactic acid bacterium potently induces the production of interleukin-12 and interferon- γ by mouse splenocytes. Int. J. Immunopharmacol. 21, 2: 121-31.

Loutfy, NF, Awad, OM, El-Masry, AG, Kandil, GM, 1999: Study on rodents infestation in Alexandria and prevalence of *Trichinella spiralis* infection among them. J. Egypt. Soc. Parasitol 29, 3:897-909.

Martínez-Gómez, F, Santiago-Rosales, R, Bautista-Garfias, CR, 2009: Effect of *Lactobacillus casei* Shirota strain intraperitoneal administration in CD1 mice on the establishment of *Trichinella spiralis* adult worms and on IgA anti-*T. spiralis* production. Vet. Parasitol. 162: 171-5.

Martnez-Gómez, F, Fuentes-Castro, BE, Bautista-Garfias, CR, 2011: The intraperitoneal inoculation of *Lactobacillus casei* in mice induces total protection against *Trichinella spiralis* infection at low challenge doses Parasitol. Res. 109:1609-17.

Mikhail, EM, Mansour, NS, Awadalla, HN, 1994: Identification of *Trichinella* isolates from naturally infected stray dogs in Egypt. J. Parasitol. 80, 1:151-4.

Morsy, TA, Ibrahim, BB, Haridy, FM, Rifaat, MMA, 2000: *Trichinella* encysted larvae in slaughtered pigs in Cairo (1995-1999). J. Egypt. Soc. Parasitol. 30, 3:753-60.

Morsy, TA, Makarem, SS, Aboul Seoud, SF, Ambroise-Thomas, P, 1989: Comparison of three immuno-diagnostic tests in detection of trichinosis in naturally infected rats. J. Egypt. Soc. Parasitol. 19, 2:465-70.

Ock, MS, Cha, HJ, Choi, YH, 2013: Verifiable hypotheses for thymosin β 4-dependent and - independent angiogenic induction of *Trichinella spiralis*-triggered nurse cell formation. Int. J. Mol. 14, 12:23492-8.

Othman, AA, Abou, DM, Ashour, DS, Saied, EM, Zineldeen, DH, *et al*, 2016: Atorvastatin and metformin administration modulates experimental *Trichinella spiralis* infection. Parasitol. Int. 65, 2:105-12.

Panic, G, Duthaler, U, Speich, B, Keiser, J, 2014: Repurposing drugs for the treatment and control of helminth infections. Int. J. Parasitol.: Drugs Drug Resist. 4, 3:185-200.

Park, MK, Cho, MK, Kang, SA, Kim, BY, Yu, HS, 2015: The induction of the collagen capsule synthesis by *Trichinella spiralis* is closely related to protease-activated receptor 2. Vet. Parasitol. 230:56-61.

Patra, G, Sarkar, S, 2014: Nurse cell Biology of *Trichinella spirals*. Int. J. Adv. Res. Technol. 3, 4:133-8.

Petri, WA 2011: In: Brunton, LL, Chabner, B A, Knollmann, BC. (Eds.), Goodman and Gilman's the Pharmacological Basis of Therapeutics, 12th ed. McGraw-Hill, New York.

Pozio, E, 2018: *Trichinella* and other foodborne nematodes. In: Ortega, Y, Sterling, C, (eds.) Foodborne Parasites: Food Microbiology and Food Safety. Springer

Pozio, E, Sacchini, D, Sacchi, L, Tamburrini, A, Alberici, F, 2001: Failure of mebendazole in the treatment of humans with *Trichinella spiralis* infection at the stage of encapsulating larvae. Clin. Infect. Dis. 32:e638-42.

Reuter, S, Manfras, B, Merkle, M, Harter, G, Kern, P, 2006: In vitro activities of itraconazole, methiazole, and nitazoxanide versus *Echinococcus multilocularis* larvae. Antimicrob. Agents Chemother. 50:e2966-e2970.

Soliman, AA, Aufy, SM, Moussa, HM, Saber, MM, Zaki, MM, *et al*, 2016: A broad spectrum antiparasitic effect of nitazoxanide: an important advancement. Kasr Al Ainy Med. J. 22, 2:56-9.

Somvanshi, VS, Ellis, BL, Hu, Y, Aroian, RV, 2014: Nitazoxanide: nematicidal mode of action and drug combination studies. Mol. Biochem. Parasitol. 193, 1:1-8.

Speich, B, Ame, SM, Ali, SM, Alles, R, Hattendorf, J, *et al*, 2012: Efficacy and safety of nitazoxanide, albendazole, and nitazoxanide-albendazole against *Trichuris trichiura* infection: a randomized controlled trial. PLOS Negl. Trop. Dis. 6, 6:e1685.

Travers, MA, Florent, I, Kohl, L, Grellier, P, 2011: Probiotics for the control of parasites: An overview. J. Parasitol. Res. 1:1-11.

Wang, D, Gong, QL, Huang, HB, Yang, WT, Shi, CW, et al, 2020: Protection against *Trichi*nella spiralis in BALB/c mice via oral administration of recombinant *Lactobacillus planta*rum expressing murine interleukin-4. Vet. Parasitol. 280:109068.

Wassom, DL, Wakelin, D, Brooks, BO, Krco, CJ, David, CS, 1984: Genetic control of immunity to *Trichinella spiralis* infections of mice: Hypothesis to explain the role of H-2 genes in primary and challenge infections. Immunology 51, 4:625-31.

Yadav, AK, Temjenmongla, 2012: Efficacy of *Lasia spinosa* leaf extract in treating mice infected with *Trichinella spiralis*. Parasitol. Res. 110, 1:493-8.

Yang, Y, Zhang, Z, Yang, J, Chen, X, Cui, S, *et al*, 2010: Oral vaccination with Ts87 DNA vaccine delivered by attenuated *Salmonella typ-himurium* elicits a protective immune response against *Trichinella spiralis* larval challenge. Vaccine 28, 15:2735-42.

Youssef, AI, Uga, S, 2014: Review of Parasitic Zoonoses in Egypt. Trop. Med. Hlth. 42, 1:3/14.

Explanation of figures

Fig.1: Comparison of *T. spiralis* muscle larvae load in positive control and treated groups. *significant compared to positive control group. Fig.2: Skeletal muscle H&E-stained sections: (A) Negative control group showed normal skeletal muscles fibers, (B) Infected untreated (positive control) group showed numerous *T. spiralis* encysted larvae embedded in skeletal muscle with intense inflammatory cellular infiltration (asterisk), each encyst larva consisted of a nurse cell (1), with thick collagen capsule (2) and intersected muscle larvae inside (3), (C) ABZ-treated group showing pericapsular histo-lymphocytic cellular infiltration (black arrow) with degenerated capsule of encysted larva (red arrow) in-between necrosed muscles, (D) ABZ/*L.acidophilus*-treated group showed thinning of cyst collagen capsule (arrow) containing eosinophilic amorphous debris with calcification of some parts (asterisk), (E) NTZ-treated group showed fragmentation of group showed hin walled cyst containing eosinophilic degraded larva (arrow) with minimal cellular infiltrates, (F) NTZ/ *L.acidophilus*-treated group showed thin walled cyst containing eosinophilic degraded larva (arrow) with minimal cellular infiltrates, (G) Viable larva (arrow) with moderate inflammator, cells infiltration (asterisk) in group treated with *L. acidophilus*.

Fig.3: Lesion score of encysted larvae numbers in different groups (M±SD). *Significant at p-value<0.05.compared to positive control group

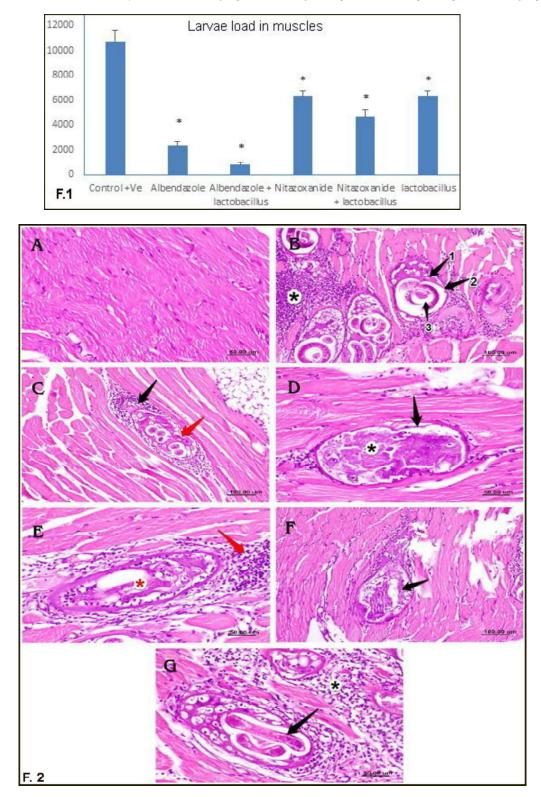

Fig.4: Lesion score of inflammatory reaction in different groups (M±SD). *Significant p-value<0.05, compared to positive control group.

