#### Scientific Journal of October 6 University

ISSN (Print): 2314-8640 ISSN (Electronic): 2356-8119

Published by October 6 University © All Rights Reserved

Available online at: http://sjou.journals.ekb.eg

**Original Article** 

Citation: Raslan and Hassan, (2017). Ameliorative Effects of *Curcuma longa* on Methotrexate and Meloxicam-induced Hepatoxicity and Nephrotoxity in Rats. Sci. J. of Oct. 6 Univ.4(1), 20-26.

**Copyright:** © 2016 Hussein et al. This is an open-access article distributed under the terms of the Creative Commons Attribution License, which permits unrestricted use, distribution, and reproduction in any medium, provided the original author and source are credited.

# Ameliorative effects of *Curcuma longa* on methotrexate and meloxicam-induced hepatoxicity and nephrotoxity in rats

## Raslan, Y.A. and Wedad A. Hassan

Department of Pharmacology, National Organization for Drug Control and Research, NODCAR, Egypt, Cairo, P.O. Box 29.

Received: 15-05-2017/ Revised: 24-06-2017 / Accepted: 10-07-2017

#### Abstract

Methotrexate is widely used as chemotherapeutic agent in the treatment of malignancies and inflammatory diseases. Meloxicam is an analgesic and antipyretic drug. This study was carried out to determine if *Curcuma longa* has an ameliorative effect against Methotrexate and Meloxicam-induced toxicity in different organs in rats. Sprague-Dawley rats weighing 170±20gm were divided into six groups. Methotrexate and Meloxicam significantly increased serum AST, ALT, urea, and creatinine, liver & kidney body weight ratio as well as malondehyde and significant decrease in glutathione and superoxide dismutase when compared with control group. Administration of curcumin one hour before Methotrexate and Meloxicam significantly improved all the parameters mentioned before. The histopathological alterations confirmed the biochemical results. The data revealed that curcumin administration improved the liver and kidney histopathological lesions in rats treated with Methotrexate and Meloxicam. This study concluded that curcumin has a partial protective effect against the toxicity of Methotrexate and Meloxicam.

Key Words: Methotrexate, Meloxicam, Curcuma longa, Hepatorenal Toxicity, ROS.

#### Introduction

Methotrexate (MTX), a folic acid antagonist, is widely used as a cytotoxic chemotherapeutic agent in the treatment of various malignancies such as acute lymphoblastic leukaemia as well as in the treatment of various inflammatory diseases (Uzar et al., 2006). MTX has many serious adverse effects, such as myelosuppression, hepatic, renal and pulmonary disorders (Al-Quteimat et al., 2014 and Burukoglu et al., 2014). It is considered by many rheumatologists to be the most important and useful for DMARD disease modifying anti-rheumatic drug) and is often a component of the primary therapeutic protocol (Amy and Wasserman, 2011 and Dipiro et al., 2008). Methotrexate does have adverse effects and its toxicity includes gastrointestinal, hematologic, pulmonary, and hepatic (Chris et al., 2009).

Meloxicam (Mel), a new non-steroidal antiinflammatory drug (NSAID) is an analgesic and antipyretic drug. It is commonly used for the relief of headaches and other minor aches and pains and is a major ingredient in numerous cold and fluremedies. Acute overdoses of Mel can cause potentially fatal liver damage kidney failure. It is a COX-2 (cyclo-oxygenase) inhibitor at its lowest therapeutic dose and is an anti-inflammatory by inhibiting prostanoid synthesis in inflammatory cells (Fleischmann et al., 2002). Mel is reported to be after as it produce significantly lower incidence of gastrointestinal adverse effects as compared to diclofenac sodium (Hawkey et al., 1998). It is metabolized to four biologically inactive main metabolites, which are exerted in both urine and faces.

Curcumin is the active constituent of *Curcuma longa*. It is widely used as a food coloring and flavoring agent and has wide range of pharmacological activities and therapeutic effects which include anti-inflammatory, antioxidative and antiangiogenic properties (Sharma et al., 2005) Curcumin administration has been shown to be having hepatoprotective activity in hepatotoxicity caused by CCl<sub>4</sub>, trichloroethylene, thioacetamide, endotoxin and ethanol (Rukkumani et al., 2004 and Shapiro et al., 2006). Curcumin has also shown to have anti-microbial activity and to protective in adverse diseases such as atherosclerosis, Ischemia

reperfusion injury, cystic fibrosis and diabetes mellitus (Vetriselvan et al., 2012). One of the major mechanism underlying Curcuma Longa diseasemodifying effects is its pleiotropic anti-oxidant activity. It scavenges and prevents formation of reactive oxygen species (ROS) and reactive nitrogen species (RNS). In addition curcumin effects on cellular enzymes such as cyclooxygenase, glutathione-S-transferase and catalase include a potent antioxidant capacity at neutral and acidic PH that inhibits several cell signaling pathways. Also inhibits nuclear binding of hepatic nuclear factor kappa B in the rat model and inducing apoptosis in tumor cells (Anto at al., 2000 and Pillai et al., 2004). It has been reported that curcumin caused the apoptosis of tumor cells through various pathways (Mishra et al., 2005).

**Aim of the work:** The present study aimed at evaluating that if meloxicam will increase the toxicity of methotrexate and the possible biochemical, antioxidant and histopathological protective effects of *Curcumin* against the hepatorenal toxicity of MTX and meloxicam in rats

#### **MATERIAL & METHODS:**

#### **Animals:**

Male adult Sprague-Dawely rats of (170±20gm body weight) were obtained from the animal house of the National Organization for Drug Control and Research (NODCAR), Egypt. Animals were maintained on a cages with free accesses to food and tab water. All animals were treated daily at fixed time as described in the experimental groups. Rats were randomly divided into groups of eight rats each.

### The used dosages:

- Methotrexate 2.5 mg/kg, orally according to **Jeffrey et al. (2010)**, Meloxicam 10mg/kg, orally according to **Koc et al., (2005)**, *Curcuma longa* (Sigma) 100 mg/kg, p.o. according to **Singh et al., (2012)**.

## The experimental groups:

1) +ve control, received tween-80 vehicle 1 ml/kg /day x 7 days, 2) Received curcumin \00mg /kg, x 7 days, 3) Received MTX (2.5 mg/kg) x 7 days, 4) Received Mel (10 mg/kg) X 7days, 5) Received MTX (2.5 mg/kg) X 7days and Mel (10 mg/kg), 6) Received curcumin (100mg/kg) 1 h before MTX (2.5 mg/kg) and Mel (10 mg/kg) X 7days. Twenty four hours after the last treatment the animals were re-weighed and anesthetized using phenobarbital. Blood sample was collected from the retero-orbital plexus for biochemical assay. The animals were sacrificed; liver and kidney were removed, washed thoroughly with ice-cold saline (0.9% sodium chloride) and weighed. Finally, they were divided into 2 parts, one preserved in 10% formalin solution for the histological assessments and the other part was preserved in- 80°C refrigerator for detection of reactive oxygen species.

#### 1- Liver and kidney Body weight Ratio:

Each animal body weight was recorded before sacrificing, and then its liver and kidney were removed and weighed then calculated according to the equation:

Organ weight / Body weight X 100

#### 2-Biochemical assays:

ALT and AST in serum was determined colourimetrically by the method described by Reitman and Frankel, (1957). Urea in serum was determined colourimetrically by the method described by Patton and Crouch, (1977). Creatinine in serum was determined colourimetrically by the method described by Husdan et al., (1968). Determination of MDA in liver and kidney tissues was carried out according to the method of Buege et al., (1978), with a slight modification in the incubation period according to the method of Deniz et al., (1997). GSH in liver and kidney tissues was determined according to the modified method of Beutler et al., (1963). SOD in liver and kidney tissues was measured according to the pyrogallol method of Markuland and Markuland, (1974).

#### **3- Histopathological Examination:**

Liver and kidney samples were removed rinsed in 10% formaline, dehydrated, cleared, impregnated, blocked and embedded in paraffin according to the standard histological techniques. Six micrometer-thick sections were cut through the liver (n=5). Sections were stained with hematoxyline and eosine for light microscopic examination (Broun, 1969).

#### 4- Statistical analysis:

The results were expressed as mean±SE. Data were statistically analyzed using Neman-Kelus test to evaluate the comparisons between means at P<0.05 (Raslan, 2007).

#### **Results:**

Oral administration of MTX and its combination with Mel lead to significantly increase the liver and kidney body weight ratio when compared with control one (Table 1). The AST, ALT, urea and creatinine were significantly increased when compared with control one (Table 2). The ROS and antioxidant were also affected by MTX and its combination with Mel lead to significantly increase of MDA and significantly decrease of GSH and SOD in liver and kidney, when compared to the control group (Table 3). On the other hand, administration of Curcuma longa 1 hour before MTX or the combination decrease the liver and kidney body weight ratio, decrease the levels of all the parameters measured AST, ALT, urea, creatinine and improve the levels of MDA, GSH and SOD in liver and kidney when compared to

MTX or its combination with Mel (Tables, 1,2,3). The histological changes showed that Fig. (1): (A) -ve control. (B) curcumine showing normal histological structure of the central vein (cv)and surrounding hepatocytes (h). Administraion of MTX and Mel (C) Liver showing cholangitis with sever inflammation in central vein. and (D) rat receiving Cur+MTX+MLX showing focal hepatic necrosis associated with inflammatory cells infiltration. Fig. (2): showing -ve Control kidney (A) and (B) rat receiving curcumin showing normal glomerulus (g), Administration of MTX and Mel (C) showing hypertrophy(h), vaculation of glomerular tuft (vgt) and extravasated RBCs and (D) rat receiving Cur+MTX+MLX showing interstitial nephritis (In).

**Table (1):** Effect of Curcumin on the combination of MTX and mel-induced toxicity in rats.

Groups		Organ weight / Body weight X 100		
	Liver	Kidney		
Control	3.47±0.10	0.75±0.05		
Curcumin	3.44±0.09	$0.74\pm0.05$		
MTX	4.60±0.17 <sup>a</sup>	0.92±0.02 <sup>a</sup>		
% of change	32.56%	22.6		
Mel	4.23±0.22 <sup>a</sup>	$0.80\pm0.02^{a}$		
% of change	21.9%	6.7%		
MTX+Mel	5.05±0.24 <sup>a</sup>	1.10±0.05 <sup>a</sup>		
% of change	45.5%	46.6%		
Cur+MTX+Mel	4.37±0.16 <sup>ac</sup>	0.96±0.03 <sup>ac</sup>		
% of change	25.9%	28%		

a:Significant with control and curcumin at p<0.05. b:Significant with MTX at p<0.05

c: Significant with Mel at p<0.05

d: Significant with MTX+Mel at p<0.05

#### **Discussion:**

MTX administration for 7 consequtive days lead to significantly increased the organ/body weight ratio of liver and kidney. This findings agree with Raslan et al., (2007) and Raslan et al., (2010), who mentioned that the antitumor drug cisplatin and cyclophosphamide increase the liver and kidney body weight ratio. Also, significantly increased the AST & ALT and histopathological findings supported this conclusion. This findings agree with Verdi et al., (2010). Moreover, ceatinine and urea are increased due to MTX 15 mg/kg/ week and this findings agree with Seideman et al., 1993; Walker et al., 2000; Sener et al., (2006b) and Uraz et al., (2008). The results of the studies indicate that MTX causes oxidative stress damage by increasing the level of MDA in the liver and kidney and decreases the enzyme activities of SOD and GSH capacity this findings are agree with several reports demonstrating that MTX induces oxidative stress in tissues as demonstrated by increasing MDA levels and decreasing SOD and GSH levels in the liver and kidney (Jahovic et al., 2003; Cetinkaya et al.,

2006 and Cetin et al., (20008). Administration of Mel alone significantly increases the liver and kidney body weight ratio. The increased AST and ALT in this study are agree with Inal et al., (2014) who mention that liver injury usually ranges from mild elevations of liver enzymes to occasionally severe hepatic failure on using NSAIDs (Mel). The kidney function (urea, & creatinine) with no changes. This finding is agree with (Bevis et al., 1996) who mention that there is no changes in serum creatinine, serum urea or serum potassium in patients receive 15mg/kg Mel for consecutive 28 days. In this study there is a slightly increase in the MDA and slightly decrease of GSH and SOD but not significant. This findings are agree with (Villegas et al., 2000) who found that MDA, GSH and SOD are unaffected by meloxicam (3.75-30 mg/kg). and these results are in accordance with histopathology results.

In this work, administration of MTX and Mel together lead to significant changes in liver-kidney functions, significantly increase MDA and decrease of GSH and SOD. These changes are more or less like effects of the MTX alone, means that the toxicity of the combination is due to MTX dosage. These finding is agree with (Hubner et al., 1997 and Xie et al., 2003) who mention that the combination of Mel with MTX did not lead to increased MTX toxicity. Curcumin given 1 hr before the combination of MTX and Mel application provided significant decrease of liver and kidney functions. Also, significantly decrease MDA and increase of GSH and SOD. These result are similar to the finding of Rayes-Gordillo et al., (2007) and Sadzuka et al., (2012) that curcumin protect against hepatotoxic and nephrotoxic drugs (CCl4 and Doxorubsin). The histopathological alteration of liver and kidney showing amelioration when curcumin administered befor the combination of MTX and Mel.

We concluded that, MTX and Mel lead to hepatotoxic and nephrotoxic if administered alone, and in its combination. Meloxicam did not increase the toxicity of MTX. Curcumin was diminish oxidative stress induced by both MTX or Mel and its combination via protecting cells against free-radical damage and providing a partial protection against MTX- Mel induced hepatotoxicity and nephrotoxicity. We recommended that patients with rheumatoid arthritis and receive MTX alone or with Mel must check their liver- kidney functions and advised to take antioxidants supplementation like curcumin.

#### **Acknowledgment**

We thank Professor Dr. Adel B. Kholoussy, Department of pathology, Faculty of veterinary Medicine, Cairo University, for his kind help in performing histopathological results.

Table (2): Effect of Curcumin on the combination of MTX and mel-induced toxicity in rats.

	Liver	Function	Kidney Function		
Groups	AST	ALT	Urea	Creatinine	
Control	51.0±2.4	42.5±2.1	27.5±2.4	0.32±0.02	
Curcumin	52.0±3.3	41.50±2.9	28.5±2.6	0.31±0.02	
MTX	91.50±4.2 <sup>ae</sup>	75.0±3.6 <sup>ae</sup>	48.75±3.1 <sup>ace</sup>	0.57±0.03 <sup>ac</sup>	
% of change	79.4%	76.4%	77.2%	78.1%	
Mel	85.33±3.9 <sup>ad</sup>	69.50±4.8 <sup>ade</sup>	36.1±2.7 <sup>abd</sup>	0.38±0.05 <sup>bc</sup>	
% of change	67.3%	63.5%	31.2%	18.75%	
MTX+Mel	98.0±3.3 <sup>ace</sup>	81.0±4.6 <sup>ace</sup>	50.1±2.7 <sup>ace</sup>	0.58±0.04 <sup>ad</sup>	
% of change	92.0%	90.5%	82.1%	81.3%	
Cur+MTX+Mel	80.83±4.2 <sup>abd</sup>	60.50±3.7 <sup>abcd</sup>	38.5±1.8 <sup>abd</sup>	0.47±0.03 <sup>abcd</sup>	
% of change	58.5%	42.4%	38.9%	46.9%	

a:Significant with control and curcumin at p<0.05.

b:Significant with MTX at p<0.05; c: Significant with Mel at p<0.05

Table (3): Effect of Curcumin on the combination of MTX and mel-induced toxicity in rats.

Groups	Liver			Kidney		
_	MDA	GSH	SOD	MDA	GSH	SOD
	(nmol/g wet tissue)	(μg/g wet tissue)	(μg/g wet tissue)	(nmol/g wet tissue)	(μg/g wet tissue)	(μg/g wet tissue)
Control	35.0±2.4	17.5±0.8	59.0±1.8	29.0±1.7	11.2±0.5	75.0±1.8
Curcumin	37.0±2.5	16.8±0.73	57.5±1.9	30.5±1.7	11.5±0.6	74.0±1.9
MTX	58.2±2.5 ace	8.8±0.6 ace	39.5±1.8 <sup>ace</sup>	50.5±1.9 ace	6.5±0.3 <sup>ace</sup>	42.0±1.7 <sup>abde</sup>
% of change	55.3%	49.7%	33.1%	74%	44.6%	44%
Mel	40.5±2.0 <sup>bd</sup>	14.5±0.6 <sup>acde</sup>	56.0±1.4 <sup>bde</sup>	32.5±1.6 <sup>bde</sup>	10.5±0.5 <sup>bd</sup>	67.5±1.5 <sup>abde</sup>
% of change	15.7%	17.1%	5.1%	15.5%	6.25%	10%
MTX+Mel	59.0±2.4 <sup>ace</sup>	9.0±0.5 <sup>ace</sup>	42.5±1.8 <sup>abde</sup>	51.3.3±2.3 <sup>ace</sup>	$7.2\pm0.5^{ace}$	44.0±1.5 <sup>ace</sup>
% of change	59.5%	48.5%	27.9%	76.8%	38.4%	41.3%
Cur+MTX+Mel	43.3±1.9 <sup>bd</sup>	13.0±0.6 <sup>abcd</sup>	51.0±1.9 <sup>abcd</sup>	40.2±2.8 <sup>abde</sup>	10.2±0.4 <sup>bd</sup>	61.7±2.1 <sup>abcd</sup>
% of change	23.7%	25.7%	13.5%	48.8%	8.9%	17.8%

a:Significant with control and curcumin at p<0.05.

b:Significant with MTX at p<0.05; c: Significant with Mel at p<0.05

d: Significant with MTX+Mel at p<0.05; e: Significant with Cur+MTX+Mel at p<0.05

d: Significant with MTX+Mel at p<0.05; e: Significant with Cur+MTX+Mel at p<0.05

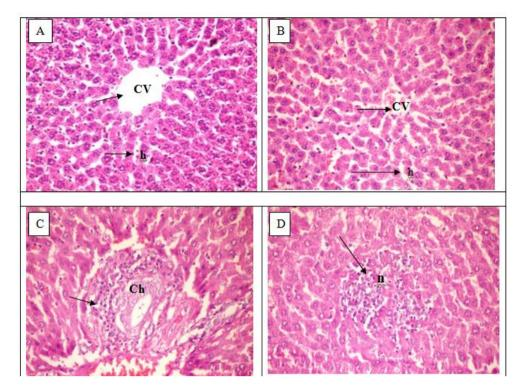

Fig.(1): Liver of rat (A) –ve control, (B) curcumine showing normal histological structure of the central vein (cv)and surrounding hepatocytes (h), rat receiving MTX and MLX. (C) showing cholangitis(ch) with sever inflammation in central vein (arrow), and (D) rat receiving Cur+MTX+MLX showing focal hepatic necrosis (n)associated with inflammatory cells infiltration (arrow) (H&E stain x40).

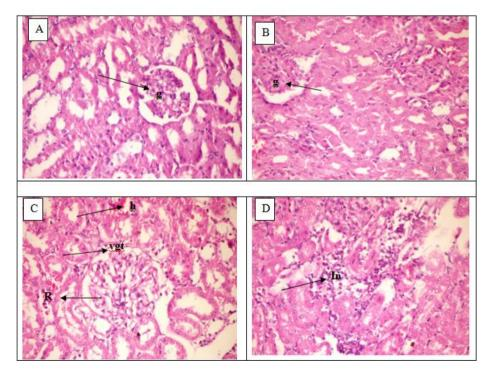

**Fig. (2):** Kidney of rat (A) -ve control kidney and (B) rat receiving curcumin showing normal glomerulus (g), (C) rat receiving MTX and MLX showing hypertrophy(h), vaculation of glomerular tuft (vgt) and extravasated RBCs and (D) rat receiving Cur+MTX+MLX showing interstitial nephritis (In) (H&E stain x40).

#### References

Anderson RJ, Schrier RW (1997). Acute renal failure. In: Schrier, R.W. and G.C.W. Boston, (eds.), Diseases of the Kidney, 6th edition, pp: 1069–113. Little, Brown & Co., Boston, USA.

Al-Quteimat, OM, and Al-Badaineh MA. (2014): Practical issues with high dose methotrexate therapy. Saudi Pharm J. 22(4):385-7

**Amy M. Wasserman.** (2011): Diagnosis and Management of Rheumatoid Arthritis. American Family Physician, 84 (11): 1245–1252

Anto, R., Malieka, T.T. and Karunagaran, D. (2000). L-929 cells harboring ectopically expressed relA resist curcumininduced apoptosis. J. Biol. Chem., 275:15601-15604.

**Beutler, E., Duron, O. and Kelly, BM.** (1963). Improved method for the determination of blood glutathione. J. Lab. Clin. Med., **61:** 882-888.

Bevis, PJR., Birdtan, HA. and Lapham, dG. (1996): An open study to assess the safety and tolerability of meloxicam 15mg in subjects with rheumatic disease and mild adrenal impairment. Brit J. Rheumatol., 35(1):56-60.

**Broun, G.G.** (1969): Praimary of Histopathological Technique, P.99, Meredith Corporation: USA.

Buege, J. A. and Aust, S. D. (1978). Microsomal lipid peroxidation. Methods Enzymol., 12: 302-310.

Burukoglu D, Baycu C, Taplamacioglu F, Sahin E, and Bektur E. (2014): Effects of nonsteroidal anti-inflammatory meloxicam on stomach, kidney, and liver of rats. Toxicol Ind Health. 2014 Jun 23 in press.

Cetin A., Kaynar L., Kocyigit I., Hacioglu S. K., Saraymen R., Ozturk A., Sari I. and Sagdic O. (2008): Role of grape seed extract on Methotrexate induced oxidative stres in rat liver. American Journal of Chinese Medicine, 36: 1–12.

Cetinkaya A., Bulbuloglu E., Kurutas E. and Kantarceken B. (2006): N-acetylcysteine ameliorates methotrexate – induced oxidative liver damage in rats. Med Sci Monit, 12 (8): 274-278

Chris, D., Rachel, O., Jonathan, T., Claire, T., Michael, R. and Guideline Development Group. (2009): Management of rheumatoid arthritis: summary of NICE guidance. British Medical Journal, 338: 710–712.

Deniz, S., Erdincler, Arzu, S., Figen, I., Tanju, B. and Gulden, G. (1997). Lipid peroxidation and oxidant status in experimental animals: effect of aging and hypercholestrolemic diet. Clinica. Clinica. Acta., 265: 77-84.

Dipiro, Joseph T., Robert L., Talbert, Gary C., Yee, Gary R., Matzke, Barbara G., Wells L. and Michael Posey. (2008): Pharmacotherapy: a pathophysiologic approach, 7th Ed. New York: McGraw-Hill.

Fleischmann R, Iqbal I, and Slobodin G. (2002): Meloxicam. Expert Opin Pharmacother. 3:1501–1512. Cited from Mahaprabhu, R., Bhandarkar, A., Babu, G., Jangir, L., Rahangadale, S.P. and Kurkure, N.V. (2011): Ameliorative Effect of *Ocimum Sanctum* on Meloxicam Induced Toxicity in Wistar Rats. Toxicol. Int. 18(2): 130-136.

Hawkey, C., Kahan, A., Steinbruck, K (1998): Gastrointestinal tolerability of meloxicam compared to diclofenac in osteoarthritie patients. International MELISSA Study group. Meloxicam Large-scale International study safety Assessment. Br. J. Rheumato. 37:937-945.

Hubner, G., Sander, O., Degner, FL., Turck, D. and Rau, R. (1997). Lack of pharmacokinetic interaction of meloxicam with methotrexate in patients with rheumatoid arthritis. J. Rheumatol., 24(5): 845-851.

**Husdan, H.; Rapoport, A and Ropert, E. (1968):** Estimation of creatinine by a Daffa reaction. A Colouremetric Method. Clin. Chem., 14:222-228.

Inal, S., Kabay, S., Kasim Cayci, M. Kuru, H.I., Altikat, S., Akkas, G. and Deger, A. (2014). Comparison of the effects of dexketoprofen trometamol, meloxicam and diclofenac sodium on fibular fracture, Kidney and liver: An experimental rat model. Injury, Int. Care Injured, 45:494-500.

Jahovic N., Cevik H., Schirli A.O., Yegen B.C. and Sener Goksel. (2003): Melatonin prevents methotrexate – induced hepatorenal oxidative injury in rats. J Pineal Res, 34 (4): 282-287

Jeffrey R., Curtis M.D., Timothy B., Alina O., Sarah C., Jeffrey D., Greenberg M.D., Arthur K., George R., Vibeke S., Joel M. and Kremer M.D. (2010): Elevated liver enzyme tests among rheumatoid arthritis and psoriatis treated with =methotrexate and/or leflunomide. Ann Rheum Dis., 69 (1): 43-47

Koc, A., Dur, M., Ciralik, H., Akcan, R. and Sogut, S. (2005): Protective agent, erdosteine, against cisplatin-induced hepatic oxidant injury in rat. Mol. Cell. Biochem., 278:79-84.

Markuland, S. and Markuland, G. (1974): Involvement of the superoxide oxide radical in the autoxidation of pyrogallol and convenient assay for superoxide dismutase. Eur. J. Biochem., 47: 469-474.

Mishra, S., Kapoor, N. and Ali, A.M., Pardhasaradhi, B.V., Kumari, A.L., Khar, A. and Misra, K. (2005). Differential apoptotic and redox regulatory activities of curcumin and its derivatives. Free Radic. Biol. Med., 38:1353-1360.

**Patton, C.J. and Crouch, S.R. (1977):** Spectrophotometric and kinetic investigation of the Bertholot reaction for the determination of ammonia. Anal. Chem., 49:464-469.

Pillai, G.R., Srivastava, A.S., Hassanein, T.I., Chauhan, D.P. and Carrier, E. (2004). Induction of apoptosis in human lung cancer cells by curcumin. Cancer Lett. 208: 163-170.

Raslan, Y.A.; OLa, M.A. and Elmosallamy, A.E. (2007): A Study on the possible protective effect of some medicinal plants against the nepherotoxicity of cisplatin on rats. Egypt. J. Med. Sci., 28(2):947-959.

Raslan, Y.A.; Ola, M.A. and Sayeda, A.Y. (2010): The possible protective effect of Vitamin C and Olive oil on cyclophosphamide-induced toxicity in rats. The 3<sup>rd</sup> African Network for Diagnostic Diseases and Drug Innovation, Nairobi, Kenya, 11-14 October 2010. J. Egypt Soc. Toxicol., 43:129-139. Rayes-Gordillo, K., Segovia, J., Shibayama, M., Vergara, P., Moreno, M. and Muriel, P. (2007). Curcumin protects against acute liver damage in the rat by inhibiting NF-kB, proinflammatory cytokines production and oxidative stress. Biochem. Biophys. Acta., 1770:989-996.

**Reitman A. and Frankel S. (1957):** A colourimetric method for determination of serum glutamic oxaloacetic and glutamic pyruvic transaminases. Amer J. Clin. Path, 28 (1): 56-59.

Rukkumani R, Aruna K, Varma PS, Rajasekharan KN, and Menon VP. (2004). Comparative effects of curcumin and an analog of curcumin on alcohol and pufa induced oxidative stress. J. Pharm. Pharmaceut. Sci., 243-251.

Sadzuka, Y., Nagamine, M., Toyooka, T., Ibuki, Y. and Sonobe, T. (2012). Beneficial effects of curcumin on antitumor activity and adverse reactions of doxorubicin. Internat. J. Parmaceut., 432: 42-49.

**Seideman P, Müller-Suur R and Ekman E (1993):** Renal effects of low dose methotrexate in rheumatoid arthritis. J. Rheumatol 20(7):1126-1128]

Sener, G., Demiralp, E.E., Cetiner, M., Ercan, F. and Yegen, B.C. (2006b). B-glucan ameliorates methotrexate-induced oxidative organ injury via its antioxidant and immunomodulatory effects. Eur. J. Pharmacol., 542:170-178.

Shapiro, H., Ashkenazi, M. and Weizman, N. (2006). Curcumin ameliorates acute thioacetamide-induced hepatotoxicity. J. Gastroenterol. Hepatol. 21: 358-366.

Sharma, R.A., Gescher, A.J. and Steward, W.P. (2005). Curcumin: the story so far. Eur. J. Cancer, 41:1955-1968.

Singh, I., Vetriselvan, S., Shankar, J., Gayathiri, S., Hemah, C., Shereenjeet, G. and Yaashini, A. (2012). Hepatoprotective activity of aqueous extract of *Curcuma Longa* in ethanol induced hepatotoxicity in albino wister rats. Internat. J. Phytopharmacol., 3(3):226-233.

**Steel, R.G.D. and Torrie, J.H. (1980):** Principles and procedures of statistics, 2<sup>nd</sup> ed. McGraw-Hill Book Company. New York, USA.

Uraz S., Tahan V., Aygun C., Eren F., Unluguzel G., Yuksel M., Senturk O., Avsar E., Haklar G., Celikel C., Hulagu S. and Tozun N. (2008): Role of ursodeoxycholic acid in prevention of Methotrexate-induced liver toxicity. Dig Dis Sci, 53: 1071–1077

Uzar E., Sahin O., Koyuncuoglu H.R., Uz E., Bas O., Kilbas S., Yilmaz H.R., Yurekli V.A., Kucuker H. and Songur A. (2006): The activity of adenosine deaminase and the level of nitric oxide in spinal cord of methotrexate administered rats. Toxicol, 218: 125-133.

Verdi, N., Parlakpinar, H., Cetin, A., Erdogan, A. and Ozturk, I.C. (2010). Protective effect of B-Carotene on methotrexate-induced 0xidative liver damage. Toxicol. Pathol., 38:592-597.

Vetriselvan S, Shankar J, Gayathiri S, Ishwin S, Hema Devi C, Yaashini A, and Sheerenjet G. (2012). Comparative evaluation of In Vitro antimicrobial and antioxidant activity using standard drug and polyherbal formulation. Internat.J. Phytopharmacol., 3(2): 112-116.

Villegas, I., Martin, MJ., LaCasa, C., Motilva, V. and Alarcon de la Lastra, C. (2000): Effects of meloxicam on oxygen radical generation in rat gastric mucosa. Inflamm. Res., 49 (7): 361-366.

Walker T.M., Rhodes P.C. and Westmoreland C. (2000): The differential cytotoxicity of Methotrexate in rat hepatocyte monolayer and spheroid cultures. Toxicol In Vitro, 14: 475–485. Xie, RL., Li, XH. and Kang, XT. (2003). Methotrexate in conjunction with meloxicam for treating ankylosing spondylitis: a clinical observation of the efficacy and safety. (Articale in Chinese) Di YI Jun Yi Da Xue Xue Bao., 23(5): 460-462.