

Citation: Egypt. Acad. J. Biolog. Sci. (D-Histology and histochemistry) Vol.12(2) pp35-45(2020) DOI: 10.21608/EAJBSD.2021.186478



Egyptian Academic Journal of Biological Sciences D. Histology & Histochemistry ISSN 2090 – 0775 <u>http://eajbsd.journals.ekb.eg</u>



Role of *Retama Raetam* on Gentamicin-Induced Acute Kidney Injury in Experimental Rat Model

Medhat M. Menshawy^{1*} Abdel Razik H. Farrag ², Sayed A. El Toumy ³ and Gamila S. Muhamed ⁴

- 1-Department of Biology, Center of Basic Sciences and College of Pharmaceutical Sciences and Drug Manufacturing, Misr University for Science and Technology, Almotamyez District, 6th October City, Egypt,
- 2-Departments of Pathology, National Research Center, Cairo, Egypt
- **3-** Chemistry of Tannins and Leather Technology, National Research Center, Cairo, Egypt
- **3** Department of Medical Biochemistry, National Research Center, Cairo, Egypt E.Mail: medhatshalla@yahoo.com

ARTICLE INFO

Article History Received:19/6/2021 Accepted:26/7/2021

Keywords: Retama Raetam, gentamicin, renal failure, urea, creatinine histopathology, rats

ABSTRACT

The methanol extract of the seeds of Retama raetam was studied for its preventive and curative effects in gentamicin-induced acute renal failure in rats. Thirty rats were divided into five different groups; each group contains six rats. Group I was served as a control group, Group II, III and IV were administered a daily dose of gentamicin (40 mg/kg body weight s.c) for 13 days. In case of group III, rats were administered with the extract at a dose of 30 mg/kg body weight on the 14th day onwards for 10 days. While, in group IV rats were treated with an oral dose of the extract equivalent to 30 mg/kg b.w. before 2hs of subcutaneous injection of gentamicin for 13 days. Group V rats were given the extract at a dose of 30 mg/kg body weight for 13 days. Serum urea and creatinine levels were measured. Moreover, histopathological as well as morphometrical investigations were performed. In the gentamicin model, the methanol extract of *R*. raetam (30 mg/kg b. wt.) reduced blood urea and serum creatinine effectively in the curative and the preventive treatment. Light microscopic examination of the renal tissues from gentamicin-treated rats revealed severe histopathological and morphometrical changes, whereas specimens obtained from extract-treated rats revealed only mild changes. These findings recommend that the methanol extract of the seeds of *R. raetam* counteract the deleterious effect of gentamicin on renal tubular function and structure.

INTRODUCTION

The kidney is a vital organ required by the body to carry out numerous main functions including the protection of homeostasis, regulation of the extracellular environment, such as detoxification, and secretion of poisonous metabolites and drugs (Ferguson *et al.*, 2008). For that reason, the kidney can be considered the most important target organ for exogenous toxicants. Nephrotoxicity is a kidney-specific aspect in which excretion does not go easily due to toxic chemicals or drugs (Finn and Porter, 2003; Galley, 2000).

Acute kidney injury is the deterioration of the renal function over hours or days, resulting in the accumulation of toxic wastes and the loss of internal homeostasis. It can be caused by numerous etiologies (Dasari, and Tchounwou, 2014, Oh, et al., 2014), and medications are a relatively common cause of kidney injury among these injuries (Rahman, et al., 2012). Drug-induced nephrotoxicity is a renal dysfunction that occurs as a result of direct or indirect exposure to nephrotoxic prescribed drugs, overthe-counter products, diagnostic agents (Rahman, et al., 2012), George, et al., 2012. Drug-induced nephrotoxicity is an extremely common condition and is responsible for variety а of pathological effects on the kidneys (George, et al., 2012). Nephrotoxicity most commonly affects the tubule interstitial compartment and manifests either acute tubular injury or acute interstitial nephritis. There is a growing incidence of drug-induced glomerular disease, including direct cellular injury and immune-mediated injury (Harrill, 2018).

Aminoglycoside antibiotics are universally used for the treatment of gram-negative bacterial severe infections. Even with their beneficial aminoglycosides effects. have significant nephrotoxic side effects (Parlakpinar et al., 2003). The main widely used drug in this category is gentamicin (Reiter et al., 2002). A major complication of gentamicin treatment is nephrotoxicity, accounting for 10-20% of all cases of acute renal failure according to experimental results (Erdem et al., 2000). Also, about 30% of the patients treated with gentamicin for more than 7 days show some signs of nephrotoxicity that noticeably limits its use (Pedraza-Chaverri et al., 2000).

Nephrotoxicity induced by gentamicin is a complex event characterized by an increase in blood urea nitrogen and serum creatinine concentration, and severe proximal renal tubular necrosis followed by deterioration and renal failure (Smetana et al., 1988 and Al-Majed et al., 2002). Although the pathogenesis is still not well understood, the toxicity of gentamicin in the kidney seems to relate to the generation of destructive reactive oxygen species in these cells (Reiter et al., 2002 and Al-Majed et al., 2002). Reactive oxygen species have been occupied in a wide range of biological functions, but they can express both valuable and greatly toxic effects on cellular homeostasis (Mates, 2000). A large body of in vivo and in vitro evidence indicates that reactive oxygen species are important of gentamicin-induced mediators nephrotoxicity (Pedraza-Chaverri et al., 2000, Kopple et al., 2002, Al-Majed et al., 2002 and Abdel-Naim et al., 1999). It has been proposed as a causative agent of cell loss in many different pathological states as well as, in glomerular disease (Smetana et al., 1988), in various models of toxic renal failure (Piotrowski et al., 1996).

There are a number of approaches in the literature to attenuate gentamicin nephrotoxicity including the use of Polyascorbic acid (Swan, et al., 1992), melatonin (Ozbek et al., E. 2000). vitamin superoxide dismutase (Pedraza-Chaverri et al., ginkgo biloba 2000), extract (Maldonado *et al.*, 2003), diallyl disulfide (Pedraza-Chaverrý et al., 2003), taurine (Aysen, et al., 2003), and garlic extract (Perla, et al., 2003).

Retama raetam is an indigenous plant belonging to the Fabaceae and is common in the north Mediterranean and east region (Boulos, 1999; El Bahri et al., 1999 and Mittler et al., 2001). It has been found that Retama raetam possess a significant hypoglycemic effect in both normal and strptozotocin diabetic rats (Maghrani et al., 2003), exhibited a significant diuretic effect in normal rats (Maghrani, et al., 2005 a), and

glycosuria inhibition of renal glucose reabsorption (Maghrani *et al.*, 2005 b).

Therefore, this experimental study was designed to investigate the possible protective and curative effects of *Retama raetam* on Acute kidney injury induced by gentamicin in a rat model.

MATERIALS AND METHODS Chemicals: Garamvcin:

Scientific Name: Gentamicin 80 mg, Type: Ampoules, Producing

Company: Schering/Memphis, **Molecular Formula:** $C_{21}H_{43}N_5O_7$ and **Molecular Weight:** 477.6

Garamycin (Manufactured by Memphis Co. for Pharm. & Chem. Ind. Cairo- A.R.E. under the authority of Schering-Plough Corporation / U.S.A.) as aqueous solution each ml of Garamycin injection contains the gentamicin sulfate, equivalent to 40 mg. Urea estimation kit and creatinine were used for this study.

Extraction and Isolation:

The powder of the dried Retama raetam was defatted with methyl chloride (CH₃Cl) and extracted with methanol-water [CH₃OH: H2O (7:3)] at room temperature. The extract was filtered, evaporated under reduced pressure, and lyophilized (200 g). At the time of use, the extract was suspended in distilled water at the desired concentrations (30 mg/kg b. wt.). The purpose of using this medicinal plant was its high constituent of flavonoids. Methyl alcohol extract was used due to its boiling point being very low, easily evaporated, and low in cost. Methyl extracts are more common in use than ethyl extracts. Methyl alcohol is toxic, but in the present study the dried part of the employed plant was extracted and all methyl alcohol was evaporated. The chemical constituents of *Retama* aqueous alcoholic extract raetam include genistein 8-C-glucoside, orobol 8-C-glucoside, apigenin 8-Corobol, genistein, glucoside and apigenin.

Animals:

In this investigation, 30 healthy Sprague-Dawley adult rats (Experimental Animal House, National Research Centre, Egypt) weighing between 120 and 150 g were used. The animals were housed under standard laboratory conditions (12 h light and 12 h dark) in a room with controlled temperature (25 ± 3 °C) during the experimental period. All experimental procedures were conducted in accordance with the guide to the care and use of laboratory animals. The rats were provided rat chow and water ad libitum.

Experimental Design:

Rats were divided into five groups, six rats each one. Group I was served as control. Group II was injected with Gentamicin for 13 days (40 mg/kg body wt., s.c) (Akria, et al., 1994). Group III was studied as the curative activity of the extract. In this group, rats were treated with the extract (30 mg/kg body wt., orally) from the 14th day onwards, for 10 days. Group IV was studied as the preventive activity of the extract of Retama. This group was treated with extract (30 mg/kg body wt., orally) from the 1st day onwards, along with gentamicin (40 mg/kg body wt., s.c.) daily for 13 days. Group V rats were administered with the extract (30 mg/kg body wt., orally) for 13 days. At the end of work, blood was withdrawn on the 14th day in the 1st, 2nd, 4th and 5th groups and the 3rd group blood was withdrawn on the 24th day to assess renal functions.

Renal Functions:

Blood Urea:

Urea concentration in the blood was estimated by the enzymatic method using a Urease enzyme kit. Absorbance was read from a UV-240 vis spectrophotometer (Shimadzu Corporation, Japan).

Serum Creatinine:

Creatinine level in serum was estimated by the alkaline picrate method, using a creatinine kit. Absorbance was read from a UV-240 vis spectrophotometer (Shimadzu Corporation, Japan).

Histological Examination:

For light microscopic evaluation, portions of each kidney were fixed in a 10% neutral phosphatebuffered formalin solution. Following dehydration in an ascending series of ethanol (70, 80, 96, 100%), tissue samples were cleared in xylene and embedded in paraffin. Tissue sections of 5 µm were stained with hematoxylin & eosin (H & E). Five coded slides from each group were examined. Light microscopy was used to evaluate tubular necrosis which was graded as follows: mild (+): only single-cell slight degenerative necrosis and moderate (++): tubular changes, necrosis at different foci throughout the cortex and severe (+++): extensive marked tubular and necrosis throughout the cortex. **Statistical Analyses:**

The results were expressed in the terms of mean \pm S.E. and the statistical significance of differences between means was estimated by ANOVA using SPSS software for Windows (Version 9.05). Results were considered statistically significant at *P* < 0.05.

RESULTS

Biochemical Results:

Gentamicin administration for thirteen days resulted in a significant elevation in serum creatinine and urea as compared with the control one. On the other hand, elevations in the serum creatinine and blood urea were significantly at P < 0.05 attenuated by the extract of *Retama*. Pre or posttreatments indicate diminution in Gentamicin-induced nephrotoxicity at P < 0.05. The extract of *Retama* treatment alone did not change the renal function tests when compared to control values (Table 1).

Groups Parameters	Creatinine (mg dl–1)	Urea (mg dl–1)
Control	0.56 ± 0.09	44 ± 2.8
Gentamicin alone	$1.37 \pm 0.19^{*}$	$110 \pm 5.6^{*}$
Pre-treatment with Retama + Gentamicin	$0.82 \pm 0.17 **$	$77 \pm 3.0^{**}$
Post treatment with Retama and Gentamicin	0.77 ± 0.18 **	$79 \pm 2.9^{**}$
Retama alone	0.58 ± 0.19	42 ± 1.78

Data are means \pm S.E of six rats for each group.

* Significant difference as compared to controls at P < 0.05

** Significant difference as compared to rats receiving gentamicin alone at P < 0.05.

Acute Toxicity Studies:

The methanol extracts of *Retama* (seeds), when orally administered in the dose range of 30 mg/kg body wt. did not produce any significant changes in the autonomic or behavioral responses, including death during the observation period.

Histopathological Results:

The tissue of the kidney is divided into an outer cortex and an inner medulla. The functional unit of the kidney consists of two major components, the renal corpuscle and the renal tubule. The renal corpuscles lie in the cortex and each is formed of two structures, Bowman's capsule and the glomerulus. Bowman's capsule is doubled-walled formed of the epithelium; the external layer forms the outer limit of the renal corpuscle and is called the parietal layer. The internal layer envelops the glomerulus and is called the visceral layer. The spaces between the two layers of the Bowman's capsule are known as urinary spaces. The glomerulus is a tightly coiled network of anatomizing capillaries.

The renal tubules extend from Bowman's capsules to its junction with a collecting duct and include the proximal convoluted tubule and the distal convoluted tubule. Sections of the proximal and distal convoluted tubules are shown in the cortex. The proximal convoluted tubule is the largest and its lumen is narrow. It is lined with simple cuboidal epithelium. The distal convoluted tubules are lined with simple cuboidal epithelium. The cytoplasm of these cells appears somewhat less acidophilic than in the proximal convoluted tubules, and in cross-sections the nuclei appear numerous as the number of cells is far more than that of the proximal convoluted tubules. The lumina of the distal convoluted tubules are larger than those of the proximal convoluted tubules (Fig. 1.A).

The medulla is formed of a large number of collecting tubules and the ascending and descending limbs of Henle's loops. The collecting tubule is large in size, lined with simple cuboidal epithelium and displays a wide lumen. The loops of Henle are lined with simple squamous epithelium; the nuclei of its cells appear protruded into the lumina of such tubules (Fig. 1.B).

Light microscopy of the kidney sections from rats after daily treatment with subcutaneous doses of gentamicin equivalent to 40 mg/kg body wt. for 13 consecutive days demonstrated severe histological alterations. Hemorrhage, as well as lymphocyte infiltration in the interstitial tissue of the cortex, were demonstrated. The renal corpuscles showed different stages of glomerular degeneration and necrosis. These degenerative changes appeared the form of hypercellularity, in extensive, partial. complete or glomerular degeneration. The renal corpuscles also showed congestion and wide urinary spaces. Some proximal convoluted tubules revealed complete loss of their epithelial lining while others showed partial desquamation or necrosis of their lining cells. The nuclei of these necrotic cells exhibited signs of pyknosis and karyolysis (Figs. 1. C, D).

In Rats of the preventive group that orally given the extract of *Retama* at a dose equivalent to 30 mg/kg body wt. from the 1st day onward, along with gentamicin (40 mg/kg body wt., s.c.) daily for 13 days, microscopic examination of kidney section indicated the appearance of structure nearly to the control one (Fig. 2. A). Few renal and corpuscles and tubules showed mild degeneration (Fig. 2. B).

Histopathological investigation of the kidney forms the curative group that was treated with the extract (30 mg/kg body wt., orally) from the 14th day onward, for 10 days demonstrated that the structure of the kidney appeared more or less like normal (Figs.2.C). Sections of few renal and corpuscles and tubules showed moderate degeneration (Figs.2.D). On the other hand, there were not any microscopical differences between the control and only the extract of Retama. -treated groups (Fig. 2. E).

Morphological Changes In Kidney Tissue:

The morphological changes in the kidney were graded and results were scored. The kidneys of the control group showed normal kidney parenchyma. Gentamicin-treated rats showed more extensive and marked tubular necrosis (+++).In the gentamicin + the extract of Retamatreated rats light tubular changes was observed. In some rats' mild marked tubular necrosis was found (+). In case the curative group gentamicin + the extract of Retama-treated rats' dense tubular changes was observed. In some rats marked tubular necrosis was seen (++). The extract of *Retama* apparently reduced kidney tissue damage. No microscopical differences between the control and only the extract of the Retama-treated group (Table 2).

Table 2: Histological	damage grad	ing in the kidney	of a different	group of rats

Groups	Tubular necrosis grade			
Control	-	-	-	-
Gentamicin alone	-	-	-	+++
Pre-treatment with Retam + GEN	-	+	-	-
Post treatment with retam and GEN	-	-	++	-
Retama alone	-	-	-	-

(+): mild tubular necrosis grade

(++) moderate tubular necrosis grade

(+++): severe tubular necrosis grade

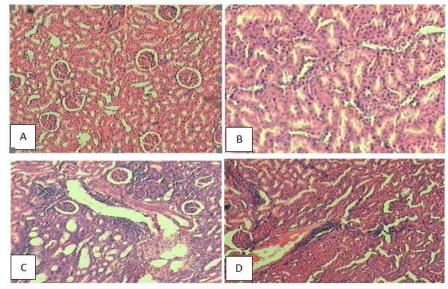

Fig. 1: Sections of kidney of rat shows (A) control group cortex, (B) control group medulla, (C) cortex of gentamicin treated group, and (D) (H & E stain, x100).

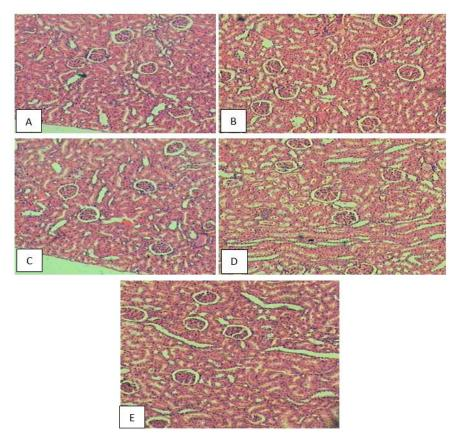

Fig. 2: Sections of kidney show (A, B) cortex from curative group (C, D) cortex from treated group, (E) extract alone (H & E stain, x100).

DISCUSSION

As the clinical use of aminoglycosides may be limited by the progress of nephrotoxicity, it is important to be aware of those hazard factors associated with a greater rate of renal damage. The beginning of decreasing renal function caused by aminoglycosides usually occurs after 1 week's treatment (Walker and Duggin, 1988 and Solgaard *et al.*, 2000).

Due to the treatment with some antioxidants protects the gentamicininduced renal injury, in the present study we focused on the effect of pretreatment with *Retama* + gentamicin and post-treatment with *Retama* and gentamicin on the renal damage and injury induced by gentamicin using both biochemical determinations and the morphology of the kidney using light microscopy.

Results of this study confirmed gentamicin at a dose that of 40 mg/kg/day produces nephrotoxicity as evident by the elevation of serum creatinine and urea. On the other hand, urea begins to rise only after a marked renal parenchymal injury occurs (Erdem et al., 2000). In the present study, an increase in serum Cr and BUN levels induced by creatinine and urea was significantly blocked by Retama. The in reducing success of Retama creatinine and urea concentrations could attributed its be to antioxidant properties because it has been found that ROS may be involved in the impairment of GFR (Pedraza-Chaverri et al., 2000).

General mechanisms that cause nephrotoxicity include changes in glomerular hemodynamics, tubular cell toxicity, inflammation, crystal nephropathy, rhabdomyolysis, and thrombotic microangiopathy (Zager, 1997; Schnellmann and Kelly, 1999; Schetz *et al.*, 2005; Ferguson *et al.*, 2008).

Kidneys can keep a constant filtration rate as well as maintain the

displacement of urine through regulation of blood flow in afferent and efferent arteries for adjustments or maintenance of intraglomerular pressure.

Circulation of prostaglandin is used for the expansion of afferent (Naughton, arteries 2008). Antiprostaglandin drugs such as nonsteroidal anti-inflammatory drugs (NSAIDs) or drugs having antiangiotensin activity for the prevention of blood pressure elevation including angiotensin-converting enzyme inhibitors, angiotensin receptor blockers have been shown to induce nephrotoxicity in the glomerulus (Olyaei et al., 1999; School Werth et al., 2001; Palmer, 2002).

Because renal tubules. especially proximal tubule cells, are exposed to drugs in the process of concentration and reabsorption through the glomerulus, they are influenced greatly by drug toxicity (Perazella, 2005). Cytotoxicity occurs due to the damaged mitochondria in tubules, the disturbed tubular transport system, and the increase in oxidative stress by free generation (Zager, radical 1997; Markowitz and Perazella, 2005). The cytotoxicity-inducing drugs include aminoglycoside antibiotics, antifungal agents such as amphotericin В. antiretroviral drugs such as adefovir, anticancer drugs such as cisplatin and foscarnet (Markowitz et al., 2003; Prezella, 2005; Markowitz and Perazella, 2005).

Nephrotoxic drugs often induce glomerulus, inflammation in the proximal tubules, and surrounding cellular matrix, and then fiberize the kidney tissue. Inflammation that disturbs normal kidney functions and toxicity induces includes glomerulonephritis, acute and chronic interstitial nephritis. Glomerulonephritis has been shown to be closely related to proteinuria (Prezella, 2005). Acute interstitial nephritis, a type of druginduced immune response, is induced by NSAIDs and antibiotic drugs such as rifampicin (Rossert, 2001). Chronic interstitial nephritis occurs frequently by long-term use of calcineurin inhibitors, lithium, some anticancer drugs, or analgesics (Perneger et al., 1994; Fored et al., 2001; Isnard Bagnis, et al., 2004; Rodriguez-Iturbe and Garcia Garcia, 2010). In the case of chronic interstitial nephritis, early detection is especially important because it is difficult to diagnose until most of the functionality of the kidney is destroyed.

These findings correlated well with the renal histological examination which revealed that more extensive and marked tubular necrosis in the gentamicin-treated kidney. Similar changes were also reported by (Kumar et al., 2000) and others (Al-Majed et al., 2002) demonstrating structural changes in renal tissue of gentamicintreated animals and its protection by various agents. Administration of Team reversed kidney damage with especially a marked reduction in tubular damage induced by gentamicin.

Conclusions

Drug-induced nephrotoxicity is closely associated with acute renal iniurv. However. traditional nephrotoxicity assays such as measurement of the concentration of creatinine serum urea and or morphological and histological levels that provide useful information to diagnose nephrotoxicity earlier and more selectively in case of using *Retama* pre-treatment or post-treatment gentamicin

Ethical Approval

All applicable international, national, and institutional guidelines for the care and use of animals were followed. We respected the welfare of animals and excluded situations when animals were in pain.

REFERENCES

Abdel-Naim, A. B. Abdel-Wahab M. H. and Attia, F. F. (1999): Protective effects of vitamin E and probucol against gentamicin-induced nephrotoxicity in rats, *Pharmacological Research*; 40: 183–187.

- Al-Majed, A. A. Mostafa, A. M. Al-Rikabi A. C. and Al-Shabanah, O. A. (2002): Protective effects of oral Arabic gum administration on gentamicininduced nephrotoxicity in rats, *Pharmacological Research*; 46: 445–451.
- Aysen Erdem, Nimet Ünay Gündogan, Alp Usubütün, Kamer Kilinç,. Remzi Erdem, Aysun Kara and Atilla Bozkurt (2000): The protective effect of taurine against gentamicin-induced acute tubular necrosis in rats. *Nephrology Dialysis Transplantation*; 15: 1175-1182
- Dasari, S.; Tchounwou, P.B. (2014): Cisplatin in cancer therapy: Molecular mechanisms of action. *European Journal of Pharmacology*; 740, 364–378.
- Erdem, A. Gundogan, N. U. Usubutun,
 A. Kilinc, K. Erdem, S. R.
 Kara A. and A. Bozkurt (2000): The protective effect of taurine against gentamicin-induced acute tubular necrosis in rats, *Nephrology Dialysis Transplantation*; 15: 1175–1182.
- Ferguson, M. A., Vaidya, V. S. and Bonventre, J. V. (2008) Biomarkers of nephrotoxic acute kidney injury. *Toxicology*; 245, 182-193.
- Finn, W. and Porter, G. (2003): Urinary biomarkers and nephrotoxicity. Clinical Nephrotoxins (2nd ed), pp. 621-655. Kluwer Academic Publishers, Massachusetts.
- Fored, C. M., Ejerblad, E., Lindblad, P., Fryzek, J. P., Dickman, P. W., Signorello, L. B., Lipworth, L., Elinder, C. G., Blot, W. J., McLaughlin, J. K., Zack, M.

M. and Nyrén, O. (2001) Acetaminophen, aspirin, and chronic renal failure. The New England Journal of Medicine; 345, 1801-1808.

- Galley, H. F. (2000) Can acute renal failure be prevented? Journal of the Royal College of Surgeons of Edinburgh; 45, 44-50.
- George, B.; Joy, M.S.; Aleksunes, L.M. (2018): Urinary protein biomarkers of kidney injury in patients receiving cisplatin chemotherapy. *Experimental Biology and Medicine* (Maywood); 243, 272–282.
- Gupta, A. Nigam, D. Shukla G.S. and Agarwal A.K., Profile of reactive oxygen species generation and antioxidative mechanisms in the maturing rat kidney, *Journal of Applied Toxicology*; 19 (1999), pp. 55– 59.
- Harrill, A.H.; Lin, H.; Tobacyk, J.; Seely, J.C. (2018): Mouse population-based evaluation of urinary protein and miRNA biomarker performance associated with cisplatin renal injury. *Experimental Biology* and Medicine (Maywood); 243, 237–247.
- Isnard Bagnis, C., Deray, G., Baumelou, A., Le Quintrec, M. and Vanherweghem, J. L. (2004) Herbs and the kidney. *American Journal of Kidney Diseases*; 44, 1-11.
- Kirtane, A. J., Leder, D. M., Waikar, S. S., Chertow, G. M., Ray, K. K., Pinto, D. S., Karmpaliotis, D., Burger, A. J., Murphy, S. A., Cannon, C. P., Braunwald, E. and Gibson, C. M; TIMI Study Group. (2005): Serum blood urea nitrogen as an independent marker of subsequent mortality among patients with acute coronary syndromes and normal to mildly reduced glomerular

filtration rates. Journal of the American College of Cardiology; 45, 1781-1786.

- Kohli, H. S., Bhaskaran, M. C., Muthukumar, T., Thennarasu, K., Sud, K., Jha, V., Gupta, K. L. and Sakhuja. V. (2000): Treatment-related acute renal failure in the elderly: a hospital-based prospective study. *NephrologyDialysis Transplantation;* 15, 212-217.
- Kopple, J.D. Ding, H. Letoha, A. Ivanyi, B. Qing, D.P. Dux, L. Wang H.Y. and Sonkodi, S. (2002): L-Carnitine ameliorates gentamicin-induced renal injury in rats, *Nephrology Dialysis Transplantation*; 17: 2122–2131.
- Kumar, K.V. Shifow, A.A. Naidu M.U. and Ratnakar, K.S. (2000): A beta blocker with antioxidant property protects against gentamicin-induced nephrotoxicity in rats, *Life Science*; 66: 2603–2611.
- Longoni, B. Migliori, M. Ferretti, A. Origlia, N. Panichi, V. Boggi, U. Filippi, C. Cuttano, M.G. Giovannini L. and Mosca, F. (2002): Melatonin prevents cyclosporine-induced nephrotoxicity in isolated and perfused rat kidney, *Free Radical Research*; 36: 357– 363.
- Maldonado, P. D. Barrera, D. Rivero, I. Mata, R. Medina-Campos, O. N. Hernandez-Pando R. and Pedraza-Chaverri, J. (2003): Antioxidant *S*-allylcysteine prevents gentamicin-induced oxidative stress and renal damage, *Free Radical Biology and Medicine*; 35: 317–324.
- Markowitz, G. S., Fine, P. L., Stack, J. I., Kunis, C. L., Radhakrishnan, J., Palecki, Nagai, J. and Takano, M. (2010): Molecular-targeted approaches to reduce renal accumulation of nephrotoxic

drugs. Expert Opinion on Drug Metabolism & Toxicology; 6, 1125-1138.

- Mates, M. (2000): Effects of antioxidant enzymes in the molecular control of reactive oxygen species toxicology. *Toxicology*; 16: 83–104.
- Naughton, C. A. (2008): *Drug-induced nephrotoxicity*. American Family Physician.; 78, 743-750.
- Oh, G.S.; Kim, H.J.; Shen, A.; Lee, S.B.; Khadka, D.; Pandit, A.; So, H.S. (2014) Cisplatininduced Kidney Dysfunction and Perspectives on Improving Treatment Strategies. *Electrolyte Blood Press;* 12, 55–65.
- Olyaei, A. J., de Mattos, A. M. and Bennett, W. M. (1999): Immunosuppressant-induced nephropathy: pathophysiology, incidence and management. *Drug Safety;* 21, 471-488.
- Ozbek, E. Turkoz, Y. Sahna, E. Ozugurlu, F. Mizrak B. and Ozbek, M. (2000): Melatonin administration prevents the nephrotoxicity induced by gentamicin, *BJU International*; 85: 742–746.
- Palmer, B. F. (2002): Renal dysfunction complicating the treatment of hypertension. *The New England Journal of Medicine*; 347, 1256-1261.
- Parlakpinar, H. Ozer, M. K. Sahna, E. Vardi, N. Cigremis, Y. and Acet, A. (2003): Amikacininduced acute renal injury in rats: protective role of melatonin, *Journal of Pineal Research*; 35: 85–90.
- Pedraza-Chaverri, J. Maldonado, P. D. Mediana-Campos, О. N. Olivares-Corichi. I. M. Granados-Silvestre, M.A. Hernandez-Pando R. and Ibarra-Rubio, M. E. (2000): Garlic ameliorates gentamicin nephrotoxicity: relation to

antioxidant enzymes, *Free Radical Biology and Medicine*; 29: 602–611.

- Pedraza-Chaverry, J. Gonzalez-Orozcoa, A. E. Maldonado, P. D. Barrera, D. Medina-Campos O. N. and Hernandez-Pando, R. (2003): Diallyl disulfide ameliorates gentamicininduced oxidative stress and nephropathy in rats, *European Journal of Pharmacology*; 473: 71–78.
- Perazella, M. A. (2005) Drug-induced nephropathy: an update. *Expert Opinion on Drug Safety*; 4, 689-706.
- Perla D. M, Diana B., Omar N. Medina-Campos, Rogelio Hernández-Pando, María E. Ibarra-Rubio and José Pedraza-Chaverrí (2003): Aged garlic extract attenuates gentamicin induced renal damage and oxidative stress in rats. *Life Sciences*, 73(20):2543-2556.
- Perneger, T. V., Whelton, P. K. and Klag, M. J. (1994) Risk of kidney failure associated with the use of acetaminophen, aspirin, and nonsteroidal antiinflammatory drugs. *The New England Journal of Medicine*; 331, 1675-1679.
- Piotrowski. W. J. T. Pietras. Kurmanowska, Z. Nowak, D. Marczak, J. Marks-Konczalik J. and Mazerant, P. (1996): Effect of paraquat intoxication and ambroxol treatment on hydrogen peroxide production and lipid peroxidation in selected organs of rat, Journal of. Applied Toxicology; 16: 501-507.
- Rached E., Hoffmann, D., Blumbach, K., Weber, K., Dekant, W. and Mally, A. (2008) Evaluation of putative biomarkers of nephrotoxicity after exposure to ochratoxin A in vivo and in vitro. *Toxicological Sciences*; 103, 371-381.

- Rahman, M.; Shad, F.; Smith, M.C. Acute kidney injury: (2012): A guide to diagnosis and management. *American Family Physician*; 86, 631–639.
- Reiter, R. J. Tan, D.. Sainz, R. M., Mayo, J. C. and Lopez, B. S. (2002): Melatonin reducing the toxicity and increasing the efficacy of drugs, *Journal of Pharmacy and Pharmacology*; 5:1299–1321.
- Rodriguez-Iturbe, B. and Garcia Garcia, G. (2010): The role of tubulointerstitial inflammation in the progression of chronic renal failure. *Nephron Clinical Practice*; 116, c81-c88.
- Rossert, J. (2001): Drug-induced acute interstitial nephritis. *Kidney International*; 60, 804-817.
- Sandhya P. and Varalakshmi, P. (1997): Effect of lipoic acid administration on gentamicininduced lipid peroxidation in rats, *Journal of. Applied Toxicology*; 17, pp. 405–408.
- Schetz, M., Dasta, J., Goldstein, S. and Golper, T. (2005): Druginduced acute kidney injury. *Current Opinion in Critical Care*; 11, 555-565.
- Schnellmann, R.G. and Kelly, K.J. (1999): Pathophysiology of nephrotoxic acute renal failure, in atlas of diseases of the kidney vol 1. (R. W. Schrier, Ed.); pp 15.1-15.14. Blackwell Science (Wash DC) Ltd., Oxford.
- Schoolwerth, A. C., Sica, D. A., Ballermann, B. J. and Wilcox,

C. S; Council on the Kidney in Cardiovascular Disease and the Council High for Blood Research Pressure of the American Heart Association. (2001): Renal considerations in angiotensin converting enzyme inhibitor therapy: a statement for healthcare professionals from the Council on the Cardiovascular Kidnev in Disease and the Council for High Blood Pressure Research American of the Heart Association. Circulation; 104, 1985-1991.

- Smetana, S. Khalef, S. Nitsan, Z. Hurwitz, N. Miskin, A. Bar-Khayim Y. and Birk, Y. (1988): Enhanced urinary trypsin inhibitory activity in gentamicin-induced nephrotoxicity in rats, *Clinica Chimica Acta*; 76: 333–342.
- Solgaard, L. Tuxoe, J.I. Mafi, M. Due Olsen S. and Toftgaard Jensen, T. (2000): Nephrotoxicity by dicloxacillin and gentamicin in 163 patients with intertrochanteric hip fractures, *International Orthopaedics*; 24, pp. 155–157.
- Walker R.J. and Duggin, G.G. (1988): Drug nephrotoxicity, Annual Review of Pharmacology and Toxicology; 28, pp. 331–345.
- Zager, R. A. (1997) Pathogenetic mechanisms in nephrotoxic acute renal failure. *Seminars in Nephrology*; 17, 3-14.