

Egypt. Acad. J. Biolog. Sci., 13(1): 113- 135(2021)



Egyptian Academic Journal of Biological Sciences D. Histology & Histochemistry ISSN 2090 – 0775 <u>http://eajbsd.journals.ekb.eg</u>



Possible Short-Term Biological Effects of Kefir: III: Efficacy of Kefir Beverage on The Cell Biological, Histochemical, Histopathological and Biochemical Changes in Kidney of High-Fat Fed STZ- Induced Diabetic Male Wistar Rat.

# Abdel-Baset M. Aref<sup>1,2,\*</sup>, Gülhan Ünlü<sup>3</sup>, Osama M. Ahmed<sup>4</sup>, ,Margit Semmler<sup>5</sup>, and Lobna A. Ali<sup>1</sup>,

1-Cell Biology and Histochemistry Division, Zoology Department, Faculty of Science, South Valley University, Qena, Egypt.

2-Vice President of Institutional Animal Cure and Use Committee of South Valley University in Egypt (IACUC-SVU-Egypt).

3-Department of Animal, Veterinary, and Food Sciences, University of Idaho, USA

4-Physiology Division, Faculty of Science, Beni-Suef University.

5-Diabetes Research Institute, Düsseldorf University, Düsseldorf, Germany E.Mail : <u>Aref322189@yahoo.com -</u> abdelbasset.aref@sci.svu.edu.eg

#### **ARTICLE INFO**

Article History Received:20/4/2021 Accepted:8/6/2021

Keywords:

Diabetes, Kefir,

Histochemistry

Histopathology,

**Biochemistry** 

Rat.

Insulin, Biological

effects, Cell biology,

Physiology, Kidney,

Immunohistochemistry.

#### ABSTRACT

This study was designed to investigate the possible protective role of kefir beverage on kidney structure biologically, histochemical and some biochemical parameters such as cholesterol level, MCP-1, and resistin in high-fat diet-fed streptozotocin-diabetic rats. 60 rats were divided into two experiments by six groups: experiment I included 3 non-diabetic ones and experiment II included three STZinduced diabetes groups. The groups were fed as follows: group 1 received a standard diet and served as control. Group 2 was fed on a standard diet and kefir (0.7 ml/animal/day by gavage). Group 3 received a high-fat diet and kefir (0.7 ml/animal/day by gavage). The diabetic males of groups A, B, and C were fed on the high-fat diet. Group B received besides kefir (0.7 ml/animal/day by gavage), while group C was injected additionally with insulin (0.76 UI/200 mg BW/day). After 5 weeks, animals of all groups were sacrificed. From the cell biological, histochemical, and histopathological conceptions, both kefir and insulin have various effects on cellular activities and different chemical materials contents, such as DNA, RNA, total protein, collagen, polysaccharides, and lipoproteins, in the examined normal and diabetic renal tubule cells of the male rats. Overall, it seems like kefir beverage may, to some extent, completely repair the diabetic pathological side effects such as kidney dysfunction regarding keeping the kidney tissue structurally almost normal with some changes in the histochemical components investigated, also there was an improvement in cholesterol level with a beneficial effect on lowering inflammatory markers. Finally, kefir highly reduces the collagen formation in the renal cells that prevent renal nephron from its function and we propose probably kefir treats kidney failure as a side effect of diabetes, by a mechanism that is opposite to the proposed mechanism, for the formation of this kidney failure induced by diabetes, via us in the present work.

### INTRODUCTION

Diabetes mellitus is important health care for all the aging different populations; approximately one-quarter of people over the age of 65 years have diabetes and one-half of older adults have prediabetes (Boyle *et al.*, 2018).

This percentage is expected to increase speedily in the coming decades. With higher rates of premature death, functional disability, accelerated muscle loss, hypertension, coronary heart disease, and stroke than those without diabetes (Kirkman *et al.*, 2012).

In the meantime, older adults with diabetes are at greater risk than other older adults for several common syndromes such as polypharmacy, cognitive impairment, urinary incontinence, injurious falls, and persistent pain (Institute of Medicine of the National Academies 2018).

Hyperglycemia, increased ketones in the bloodstream, and metabolic acidosis, and it might be caused by several factors, including reduced secretion and action of insulin, and raised levels of anti-insulin hormones (Kitabchi and Nyenwe 2006; Davis and Umpierrez 2007).

The main experimental and clinical studies have focused on the beneficial effects of dairy cultured probiotics (live microorganisms) as coadjutants in the prevention/treatment of this metabolic disorder (Aune et al., 2013).

## MATERIALS AND METHODS 1. Experimental Animals:

White male albino rats (Wistar rat) (*Rattus norvegicus*) from order Rodentia and family Muridae were used in the present study. Experiments were carried out on 60 albino rats, aged 6 weeks, weighing about 220-250 g. The animals were obtained from the ENVIGO Company, USA. IACUC Protocol Number (ORA use only): 2017-17.

We placed the adult animals in Laboratory Animal Research the Facility (LARF) building, University of Idaho, USA, under observation for 1 week before experimentation to adapt the animals to the new conditions to live and to exclude any intercurrent infection. During the experimentation, the animals were marked and housed (2-3) rats in each polypropylene cage with bedding from softwood chips, kept at constant environmental conditions at a temperature of 23  $\pm$  2°C, light /dark cycle (12 hr), and humidity of  $50 \pm 5\%$ with good ventilation. The animals were fed on a standard rodent pellet diet or high-fat diet (Sirrivasan et al., 2004) and allowed to drink ad libitum.

Ingredients Diet	(g/kg)
Powdered NPD	365
Lard	310
Casein	250
Cholesterol	10
Vitamin and mineral mix	60
dl-Methionine	03
Yeast powder	01
Sodium chloride	01

Composition of HFD:

Generally, the protocol followed the general guidelines of animal care. All efforts were made to minimize the number used and their suffering.

## 2. Induction of Diabetes Mellitus:

Diabetes mellitus was experimentally induced in male animals

by streptozotocin, STZ was dissolved in cold 0.01 M citrate buffer, pH 4.5, and always prepared freshly for immediate use within 5 minutes. Rats were fasted for overnight to induce diabetes by intraperitoneal (IP) injection of streptozotocin (STZ) at the dose of 45

#### Efficacy of Kefir Beverage on The Cell Biological, Histochemical, 115 Histopathological and Biochemical Changes in Kidney

mg/kg body weight (Judiono *et al.*, 2011; Suharyo *et al.*, 2012; Giovana *et al.*, 2014). The normal control group was given citrate buffer without STZ. The development of diabetes was confirmed after 48 hours – 7 days of STZ injection. The animals with fasting blood glucose levels of more than 200 mg/dl were considered as diabetic and included in this study. For glucose assay, blood samples were collected from the tail-tip or tail-vein of the rats and measured using a glucometer.

## **3. Animal Grouping:**

Male rats were divided into six groups 10 animals each, 3 non-diabetic, and 3 diabetic rat's groups:

## **Experiment I:**

**Group 1**- Control animals, (negative group) were fed a standard diet plus oral administration of distilled water at a dose of 0.7 ml/animal/day.

**Group 2**- animals were fed a standard diet and received oral administration of kefir (0.7 ml/animal/day).

**Group 3**- Animals received a high-fat diet (HFD) and additionally oral administration of kefir (0.7 ml/animal/day).

# **Experiment II:**

**Group A**- The diabetic group (positive group), was fed HFD and received oral administration of distilled water (0.7 ml/animal/day).

**Group B**- Diabetic animals received HFD plus oral administration of kefir (0.7 ml/animal/day.

**Group C-** The diabetic group, fed HFD, was subcutaneously injected insulin (0.76 UI/200 mg BW/day).

At the end of the experiment, all rats have fasted 4-6 hours, weighed and collected their blood. were anesthetized, and then sacrificed. The kidney was immediately excised, were prepared and fixed in 4% neutral buffered formalin, then transferred to Washington State University, Veterinary School, Pathological lab, Pullman, WA, USA, for complete tissue process, 5 µm sections were stained in specific dyes such as Hematoxylin and eosin stain. Tissues were completed preparation biological, for cell histochemical, immunohistochemical, pathological studies in and the Autoradiographic lab. of Cell Biology and Immunology studies, Faculty of Valley University, Science, South Egypt, under the supervision of Dr. Abdel-baset Aref Mohamed Aref. The kidney sections were stained according to the different examinations and techniques as follows:

# 4-Experimental studies:

# **1-Cell Biological Studies:**

Karyometric studies were applied to the kidney sections stained with Hematoxylin and eosin stain. The volume of cell nuclei was performed using a camera program (LAS ZA). A total number of (200) nuclei were measured/animal. The measurements were carried out according to shape nucleus (rounded nuclei) and the following equation was applied:  $V = 4/3\pi r^3$ .

Where: V= volume of nucleus, r = semi diameter (Lewinski *et al.*, 1984).

# 2-Histochemical Examinations Include:

The kidney sections were stained according to the different histochemical examinations by histochemical techniques as follows

- I. DNA content changes (Feulgen reaction).
- II. RNA materials content changes (toluidine blue technique).
- III. Protein contents changes (bromophenol blue technique).
- IV. Collagen contents changes (Masson' s trichrome method).
- V. Polysaccharides content changes (Periodic acid-Schiff reaction).
- VI. Phospholipid's materials content changes (Sudan Black B technique).

# **3-Histopathological Examination of Kidney Tissue:**

For pathological studies, the kidney sections were stained in specific dyes such as Hematoxylin and eosin stain. All histochemical and

pathological methods were applied according to Carleton *et. al.* (1980).

# 4-Gross Morphology of Kidney Tissue:

The kidney was dissected out and dried on filter paper. The absolute weight of the organ was determined, and its relative weight was calculated. 5-Biochemical examination:

Determination of total cholesterol, MCP-1, and resistin:

Collected blood sera from each group were frozen after the sacrificed process in -80° C, then send to Metabolism Core Laboratory/ Human Physiology Core Laboratory, University of Alabama (USA).

**-Total Cholesterol** was measured using a Sirrus Stanbio Analyzer (Boerne, TX) using a colorimetric reagent (Root *et al.*, 2013).

-MCP-1 was measured in duplicate with two MesoScale Discovery (Rockville, Maryland 20850-3173, USA) Rat MCP-1 kits using chemiluminescence. assays on 2/20/18 & 2/21/19 (Lee *et al.*, 2017).

**-Resistin** run in two Mesoscale Discovery (Rockville, Maryland 20850-3173, USA) Mouse/Rat Resistin kits using chemiluminescence on 2/21/18 & 2/22/18 (Cludts *et al.*,2017).

# 5-Statistical analysis:

Variables with а normal distribution were expressed as mean ± standard deviation. Variables with no normal distribution were expressed as median (25th -75th percentile). One-Way ANOVA test was used for comparing the mean of variables that were normally distributed between groups. Multiple comparisons between different groups were done using the Post hoc Tukey test. For variables that were not normally distributed, Kruskal-Wallis 1-way ANOVA test was used. Data were analyzed by using SPSS (Statistical Package for Social Science) version 24 software. P value < 0.05 was considered significant.

# RESULTS

#### 1-Cell Biological Studies: Cell Biological Changes in Renal Tubules Cells in The Cortex (Karyometric studies): In Experiment I:

# In Experiment I:

In the kidney of male rats of groups 1, group 2, and group 3, the values of mean volume nuclei of renal tubules cells were  $61.5\pm16\mu m$ ,  $100.8\pm23\mu m$ , and  $74.3\pm11$  µm respectively (Fig. 1).

From the quantitative point of view, the daily receiving of kefir and standard food for 35 days increased 63.9% the value of mean volume nuclei of renal tubules cells in kidney of male rat (group 2) versus those of control rat (group 1). While the daily receiving of kefir and high diet food for 35 days decreased 26.3 % the value of mean volume nuclei of renal tubules cells in kidney of male rat (group 3) versus those of rats which daily received kefir and standard diet food for 35 days (group 2).

From a Cell biological point of view, kefir has a stimulatory effect on the cellular activity of the normal renal tubule cells.

# In Experiment II:

The kidney of diabetic male rats (group A) showed value  $54.7\pm12 \mu m$  of the mean volume nuclei of renal tubules cells, while these values, of renal cells of diabetic rats which daily treated with kefir and insulin separately for 35 days (group B and group C) ware  $117.4\pm38 \mu m$  and  $153.7\pm36 \mu m$  respectively (Fig. 1).

From the quantitative point of view, the daily treatment with kefir and insulin separately for 35 days increased 114.6% and 180.9%, respectively, the value of mean volume nuclei of renal tubules cells of group B and group C versus those of (group A). The kidney of male rats which were treated with insulin (group C) showed that the value of mean volume nuclei in renal cells

#### Efficacy of Kefir Beverage on The Cell Biological, Histochemical, 117 Histopathological and Biochemical Changes in Kidney

was higher 30.9% than those of rats treated with kefir (group B).

stimulatory effect on the cellular activity of both the examined normal and diabetic renal tubule cells.

From a Cell biological point of view, both kefir and insulin have a

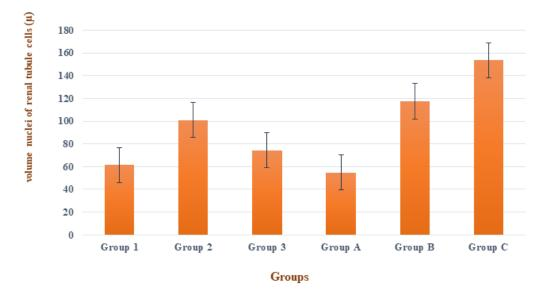

**Fig.1:** Mean Nuclear Volume in the Renal Tubular Cells of the Control and Treated Mice in Experiments I (Groups 1, 2, and 3) and II (Groups A, B, and C).

Group 1: Control animals, (negative group) were fed a standard diet plus oral administration of distilled water.

Group 2: Animals were fed a standard diet and received oral administration of kefir.

Group 3: Animals received a high-fat diet (HFD) and additionally oral administration of kefir.

Group A: Diabetic group (positive group), was fed HFD and received oral administration of distilled water.

Group B: Diabetic animals received HFD plus oral administration of kefir. Group C: Diabetic group, fed HFD, was injected insulin.

#### 2-Histochemical Examinations Include:

# **1-DNA Content Changes (Feulgen reaction):**

**Experiment I:** The kidney of rat in C-N (group 1) showed deeply stained coloration with high DNA content in nucleus and nucleolus of renal cells; while kidney of rat in C-N + Kefir (group 2) and C-HFD+ Kefir (group 3) revealed very deeply stained coloration with very high DNA content (Table 1& Fig. 2). DNA content in group 2 slightly increased than those in group 1, while

there were no changes in comparison between groups 3 and 2.

**Experiment II:**\_The kidney of rats in Diab-HFD (group A), Diab-HFD+Kefir (group B), and Diab-HFD+ Insulin (group C) showed very deeply stained coloration with very high DNA content. DNA content revealed no changes in comparison between the three groups (Table 1& Fig. 2).

From the histochemical concept, kefir does not affect the DNA content of both the normal and diabetic renal tubule cells.

#### Abdel-Baset M. Aref et al.

**Table 1:** The histochemical score of kidneys of rat of groups (1, 2 and 3) in experiment I and groups (A, B and C) in experiment II stained with Feulgen reaction for DNA, toluidine blue for RNA, bromophenol blue for total protein, Mallory trichrome technique for collagen, PAS for polysaccharides and Sudan black B for lipoprotein. Results severity were classified according to number of (+).

	Experiment I			Experiment II			
	Group 1	Group 2	Group 3	Group A	Group B	Group C	
Feulgen reaction for DNA content in kidney							
Red stained coloration	+++	+ + + +	+ + + +	++++	+ + + + +	+ + + + +	
DNA contents	+ + +	+ + + +	+ + + +	++++	+ + + + +	+ + + + +	
Toluidine blue for RNA content in kidney							
Blue stained coloration	+ + +	+++	+ +	++	+ +	+ +	
RNA contents	+ + +	+++	+ +	++	+ +	++	
Bromophenol technique for protein contents in kidney							
Blue stained coloration of	+ + +	+++	++	++	+++	++	
protein content							
Protein distribution inside cells	+++	+++	+ +	++	+++	++	
Masson's trichrome technique for collagen contents in kidney							
Blue stained coloration of dense	+	+	+	++	+	+	
collagen fibers							
Interstitial fibrosis	+	+	+	++	+	+	
Perivascular fibrosis	+	+	+	++	+	+	
PAS for polysaccharides in kidney							
Red stained coloration of	+ +	+ +	+ +	++	+ +	+ +	
glycogen content							
Polysaccharides precipitation	++	++	++	++	++	++	
inside cells							
Sudan Black for phospholipids in kidney							
Black stained coloration	+++	++	+++	++	++++	++	
Lipoproteins contents	+++	++	+++	++	+ + + +	++	

**Group 1**<sub>N</sub>: Control animals, (negative group) were fed standard diet plus oral administration of distilled water **Group 2**: Animals were fed standard diet and received oral administration of kefir

Group 3: Animals received high fat diet (HFD) and additionally oral administration of kefir

Group A: Diabetic group (positive group), was fed HFD and received oral administration of distilled water

Group B: Diabetic animals received HFD plus oral administration of kefir

Group C: Diabetic group, fed HFD, was injected insulin

# **2-RNA Materials Content Changes** (toluidine blue):

Experiment I:\_The kidney of rats in group 1 and group 2 showed deeply stained coloration with high RNA materials content in cytoplasm and nuclei of renal cells, but the kidneys of rats in group 3 showed moderately stained coloration with moderate RNA materials content (Table 1 & Fig. 3). RNA materials content showed no changes in comparison between group 2 and group 1, while RNA in group 3 slightly decreased than those in group 2. Experiment II: The kidney of rats in groups A, B, and C showed moderately stained coloration with moderate RNA materials content. There were no changes in RNA materials content in comparison between the three groups (Table 1 & Fig. 3). From the histochemical concept, kefir does not affect the RNA content of both the normal and diabetic renal tubule cells.

# **3-Protein** Contents Changes (bromophenol blue technique).

**Experiment I:** The kidney of rats in both group 1 and group 2 revealed a deeply stained blue color with high protein contents inside glomeruli and renal tubule cells. While kidney of rat group 3 revealed moderate blue color with moderate protein contents inside glomeruli and renal tubule cells (Table 1 & Figure 4). There were no changes in protein contents between group 2 and group 1, while the protein contents in group 3 slightly decreased than those in group 2.

**Experiment II:** The kidney of rats in group A and group C revealed moderate blue color with moderate protein

118

contents inside glomeruli and renal tubule cells. Moreover, while kidney of the rat in group B revealed a deeply blue color with high protein contents. The protein contents in group B were slightly raised than those in groups A and C (Table 1 & Fig. 4).

Histochemically, Kefir has a slight stimulatory effect on protein synthesis in diabetic renal cells.

# 4-Collagen contents changes (Masson' s trichrome).

**Experiment I:** The kidney of rats in groups 1, 2, and 3 showed faint blue color with few distributions of collagen material contents; perivascular and interstitial fibrosis (Table 1 & Fig. 5). There were no changes in comparison between the three groups.

**Experiment II:** The kidney of rats in group A showed moderate blue color with moderate periglomerular, perivascular and interstitial fibrosis, while the Kidney of the rat in both group B and group C showed faint blue color with few distributions of collagen fibers; perivascular and interstitial fibrosis. The collagen fibrosis contents in both group B and group C were moderately decreased than those in group A (Table 1 & Fig. 5).

Histochemically, both kefir and insulin have a slight inhibitory effect on collagen synthesis in diabetic renal cells.

#### **5-Polysaccharides Content Changes** (Periodic acid-Schiff reagent) (PAS):

**Experiment I:** The kidney of rats in groups 1, 2, and 3 revealed the same moderate red coloration with moderate polysaccharides materials content inside glomeruli and renal tubules cells (Table 1 & Fig. 6). In comparison between the three groups, the amount of polysaccharides content showed no changes.

**Experiment II:** A moderately stained red coloration with moderate polysaccharides content was detected inside glomeruli and renal tubule cells in the kidney of rats in groups A, B, and C. Polysaccharides content showed no changes between the compared groups (Table 1 & Fig. 6).

From the concept of histochemistry, both kefir and insulin do not affect polysaccharides synthesis in both normal and diabetic renal tubule cells.

# 6-Phospholipids Materials Content Changes (Sudan Black B technique):

Experiment I: The kidney of rats in group 1 and group 3 showed deeply black blue coloration with highly lipoproteins materials contained within the cells of the renal tubules, while the kidney of rats in group 2 revealed moderate black blue coloration with moderate lipoproteins materials content Figure (Table 1 & 7). The Phospholipids materials content in group 2 was slightly lowering than those in group 1, while phospholipids materials content in group 3 slightly increased compared with group 2.

**Experiment II:** A moderately black blue coloration with moderate lipoproteins materials content inside glomeruli and renal tubules cells in the kidney of rat in group A and group C, while a very deeply blue-black color with very highly lipoproteins a materials contents observed in the kidney of rat in group B. The Phospholipids materials content in group B highly increased than those in group A and group C (Table 1 & Fig. 7).

From the Histochemical point of view, kefir has a highly stimulatory effect on lipoproteins materials in the diabetic renal cells, in contrast, it has an inhibitory effect in the normal renal cells.

# **3-Histopathological Examination of Kidney Tissue:**

**Experiment I:** Figures (8 & 9) showed the pathological changes that occurred in the kidney in the six rat groups using different magnifications. The kidney of rats in C-N (group 1) and C-N + Kefir (group 2) revealed normal renal corpuscles contained tufts of capillaries and convoluted tubules lined with cuboidal epithelium, also kidney of rat CHFD+ Kefir (group 3) revealed no microscopic alteration in renal tissue. Histopathologically, kefir does not affect the normal pathological features

Experiment II: The kidney of rat in Diab-HFD (group A) revealed vacuolization of renal tubules especially distal convoluted tubules and focal fatty changes in interstitial renal tissue; higher magnification revealed vacuolization of distal convoluted tubules; hyaline casts of renal tubules especially distal convoluted tubules; focal fatty changes in interstitial renal tissue and renal necrotic changes with minimal calcium precipitation. The kidney of rat in Diab-HFD+Kefir (group B) revealed almost normal renal tissue except for few vacuolated renal tubules: also, under the higher magnification revealed almost normal renal tissue except for few vacuolated renal tubules, while kidney of rat in Diab-HFD+ Insulin (group C) revealed mild focal vacuolization of renal tubules; Higher magnification revealed mild vacuolization of the apical portion of lining epithelium of few renal tubules (Figs. 8 & 9).

From the Histopathological point of view, kefir has beneficial efficacy and it is possible to repair the diabetic pathological changes in the renal tubule cells in the male rat.

## 4-Gross Morphology of Kidney Tissue:

The relative weight of kidneys was explained in figure 10 there was non-significance between the normal groups in experiment I according to the P value; while the relative kidney weight in the diabetic groups was in experiment II significantly increased between group C and B but there was non-significance between group B and A.

## 5-Biochemical Examination: Determination of Total Cholesterol, MCP-1, And Resistin:

**-Total Cholesterol (mg/dl):** Results obtained from measurement of the total cholesterol level in the blood serum for the six groups in both experiments at the end of the experiment represented in figure 11 there was non-significance in experiment I according to the P value; however, the results showed a highly significant decrease in diabetic ones which treated with kefir beverage and insulin.

Biochemically, both kefir and insulin have a high inhibitory efficacy in the total cholesterol level in the blood serum of diabetic male rats.

-Serum MCP-1 (pg/ml): Figure 12 showed the mean serum MCP-1 level in the six rat groups; there was nonsignificance in experiment I according to the P value; however, the results showed a highly significant decrease in diabetic ones treated with kefir beverage and insulin compared with the non-treated diabetic one.

Biochemically, both kefir and insulin have a high inhibitory efficacy of the serum MCP-1 of diabetic male rats.

- Serum Resistin (pg/ml);\_The mean serum resistin was non-significant between normal animal groups with less value in experiment I, the data represented in figure 13; while the diabetic ones in the experiment II had high significance changes between the groups.

Biochemically, kefir has high significantly inhibitory efficacy serum resistin of diabetic male rats.

From the biochemical point of view, both kefir and insulin have high significantly inhibitory efficacy in the total cholesterol level, MCP-1, and resistin in the blood serum of diabetic male rats, exceptionally insulin does not affect the serum resistin.

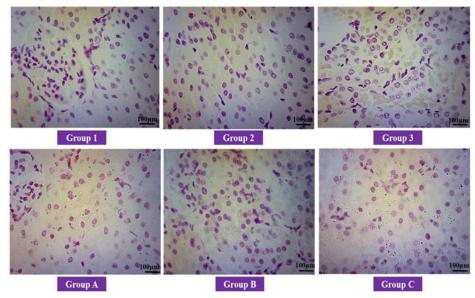

**Fig.2:** Photomicrograph of the kidney (cortex) in the six rat groups in experiment I (groups 1, 2, and 3) and experiment II (groups A, B, and C) stained with Feulgen method to the identification of DNA, bar = 100x.

Group 1: Control animals, (negative group) were fed a standard diet plus oral administration of distilled water.

Group 2: Animals were fed a standard diet and received oral administration of kefir.

Group 3: Animals received a high-fat diet (HFD) and additionally oral administration of kefir.

Group A: Diabetic group (positive group), was fed HFD and received oral administration of distilled water.

Group B: Diabetic animals received HFD plus oral administration of kefir.

Group C: Diabetic group, fed HFD, was injected insulin.

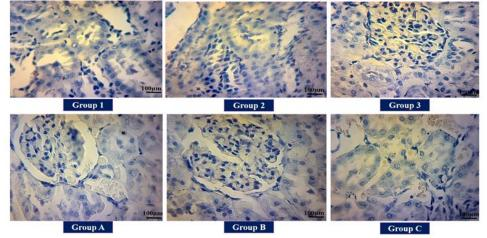

**Fig.3:** Photomicrograph of the kidney (cortex) in the six rat groups in experiment I (groups 1, 2, and 3) and experiment II (groups A, B, and C) stained with Toluidine blue method to the identification of RNA, bar = 100x.

Group 1: Control animals, (negative group) were fed a standard diet plus oral administration of distilled water.

Group 2: Animals were fed a standard diet and received oral administration of kefir.

Group 3: Animals received a high-fat diet (HFD) and additionally oral administration of kefir.

Group A: Diabetic group (positive group), was fed HFD and received oral administration of distilled water.

Group B: Diabetic animals received HFD plus oral administration of kefir.

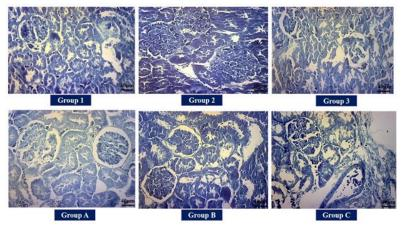

**Fig.4:** Photomicrograph of the kidney (cortex) in the six rat groups in experiment I (group 1, 2, and 3) and experiment II (group A, B, and C) stained with Mercuric bromophenol blue method to the identification of the total protein, bar = 40x.

Group 1: Control animals, (negative group) were fed a standard diet plus oral administration of distilled water.

Group 2: Animals were fed a standard diet and received oral administration of kefir.

Group 3: Animals received a high-fat diet (HFD) and additionally oral administration of kefir.

Group A: Diabetic group (positive group), was fed HFD and received oral administration of distilled water.

Group B: Diabetic animals received HFD plus oral administration of kefir.

Group C: Diabetic group, fed HFD, was injected insulin.

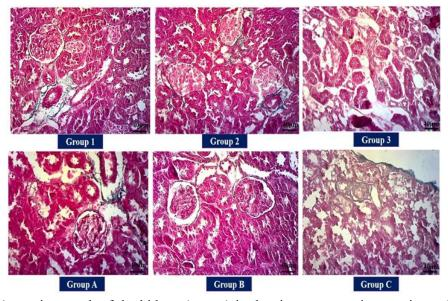

**Fig.5:** Photomicrograph of the kidney (cortex) in the six rat groups in experiment I (groups 1, 2, and 3) and experiment II (groups A, B, and C) stained with Masson trichrome method to the identification of collagen, bar = 40x.

Group 1: Control animals, (negative group) were fed a standard diet plus oral administration of distilled water.

Group 2: Animals were fed a standard diet and received oral administration of kefir.

Group 3: Animals received a high-fat diet (HFD) and additionally oral administration of kefir.

Group A: Diabetic group (positive group), was fed HFD and received oral administration of distilled water.

Group B: Diabetic animals received HFD plus oral administration of kefir.

#### Efficacy of Kefir Beverage on The Cell Biological, Histochemical, 123 Histopathological and Biochemical Changes in Kidney

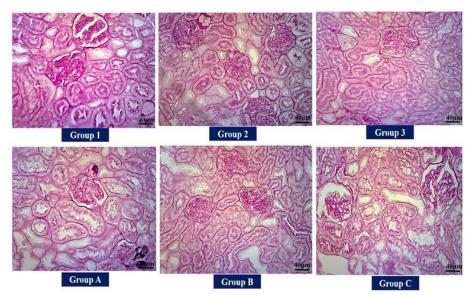

**Fig.6:** The carbohydrates distribution and condenses in the kidney tissue in the different rat groups; PAS, bar=  $50 \mu m$ .

Group 1: Control animals, (negative group) were fed a standard diet plus oral administration of distilled water.

Group 2: Animals were fed a standard diet and received oral administration of kefir.

Group 3: Animals received a high-fat diet (HFD) and additionally oral administration of kefir.

Group A: Diabetic group (positive group), was fed HFD and received oral administration of distilled water.

Group B: Diabetic animals received HFD plus oral administration of kefir.

Group C: Diabetic group, fed HFD, was injected insulin.

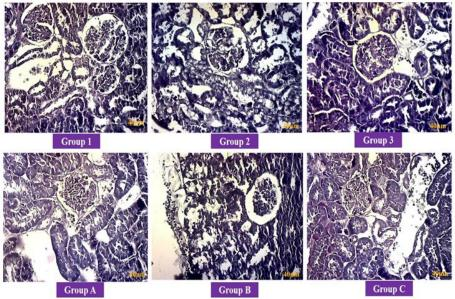

**Fig.7:** Photomicrograph of the kidney (cortex) in the six rat groups stained with Sudan black B method to the identification of lipoproteins, bar = 40x.

Group 1: Control animals, (negative group) were fed a standard diet plus oral administration of distilled water.

Group 2: Animals were fed a standard diet and received oral administration of kefir.

Group 3: Animals received a high-fat diet (HFD) and additionally oral administration of kefir.

Group A: Diabetic group (positive group), was fed HFD and received oral administration of distilled water.

Group B: Diabetic animals received HFD plus oral administration of kefir.

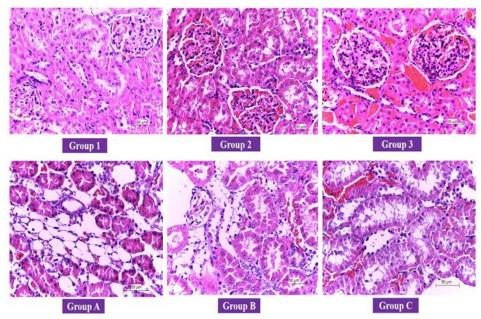

**Fig.8:** Pathological changes in the kidney in the six rat groups, H&E, bar = 50µm. Group 1: Control animals, (negative group) were fed a standard diet plus oral administration of distilled water.

Group 2: Animals were fed a standard diet and received oral administration of kefir. Group 3: Animals received a high-fat diet (HFD) and additionally oral administration of kefir.

Group A: Diabetic group (positive group), was fed HFD and received oral administration of distilled water.

Group B: Diabetic animals received HFD plus oral administration of kefir.

Group C: Diabetic group, fed HFD, was injected insulin

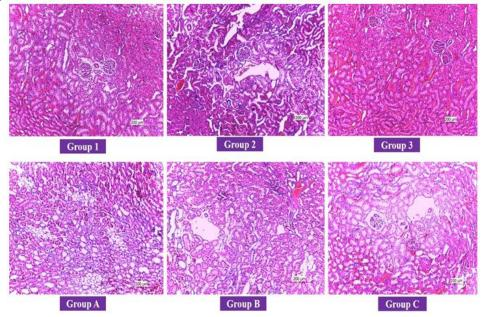

**Fig.9:** Pathological changes in the kidney in the six rat groups, H&E, bar = 200 $\mu$ m. Group 1: Control animals, (negative group) were fed a standard diet plus oral administration of distilled water.

Group 2: Animals were fed a standard diet and received oral administration of kefir. Group 3: Animals received a high-fat diet (HFD) and additionally oral administration of kefir.

Group A: Diabetic group (positive group), was fed HFD and received oral administration of distilled water.

Group B: Diabetic animals received HFD plus oral administration of kefir.

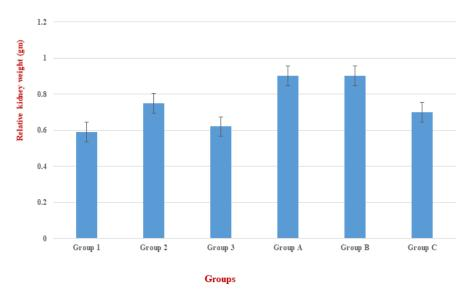

**Fig.10:** The relative weight of the kidney of the two experiments (I and II) groups at the end of the experiment.

Group 1: Control animals, (negative group) were fed a standard diet plus oral administration of distilled water.

Group 2: Animals were fed a standard diet and received oral administration of kefir.

Group 3: Animals received a high-fat diet (HFD) and additionally oral administration of kefir.

Group A: Diabetic group (positive group), was fed HFD and received oral administration of distilled water.

Group B: Diabetic animals received HFD plus oral administration of kefir.

Group C: Diabetic group, fed HFD, was injected insulin.

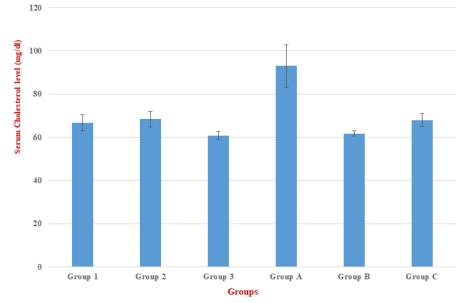

**Fig.11:** The serum cholesterol (mg/dl) of the two experiments (I and II) groups at the end of the experiment.

Group 1: Control animals, (negative group) were fed a standard diet plus oral administration of distilled water.

Group 2: Animals were fed a standard diet and received oral administration of kefir. Group 3: Animals received a high-fat diet (HFD) and additionally oral administration of kefir.

Group A: Diabetic group (positive group), was fed HFD and received oral administration of distilled water.

Group B: Diabetic animals received HFD plus oral administration of kefir.

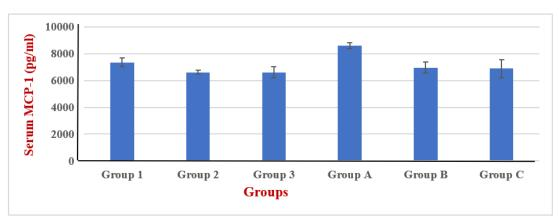

**Fig.12:** Serum MCP-1 (pg/ml) of two experiments (I and II) groups at the end of the experiment.

Group 1: Control animals, (negative group) were fed a standard diet plus oral administration of distilled water.

Group 2: Animals were fed a standard diet and received oral administration of kefir. Group 3: Animals received a high-fat diet (HFD) and additionally oral administration of kefir.

Group A: Diabetic group (positive group), was fed HFD and received oral administration of distilled water.

Group B: Diabetic animals received HFD plus oral administration of kefir. Group C: Diabetic group, fed HFD, was injected insulin.

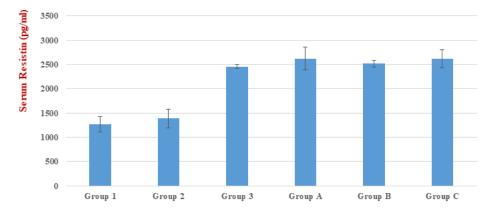



**Fig. 13**: Serum Resistin (pg/ml) of the two experiments (I and II) groups at the end of the experiment.

Group 1: Control animals, (negative group) were fed a standard diet plus oral administration of distilled water.

Group 2: Animals were fed a standard diet and received oral administration of kefir.

Group 3: Animals received a high-fat diet (HFD) and additionally oral administration of kefir.

Group A: Diabetic group (positive group), was fed HFD and received oral administration of distilled water.

Group B: Diabetic animals received HFD plus oral administration of kefir.

### DISCUSSION

The present cell biological data showed both kefir and insulin highly increased the cellular activities of both the examined normal and diabetic renal tubule cells of male rats.

the present histochemical results showed, both kefir and insulin showed slightly histochemical changes in DNA, RNA, and polysaccharides contents, except remarkably changes in both protein and collagen contents in both the examined normal and diabetic renal tubule cells of male rats. Also, kefir highly increased lipoproteins material contents in the diabetic renal cells, in contrast, kefir decreased these substant in the normal renal cells.

Histopathologically, kefir repaired the diabetic pathological changes in the renal tubule cells in the male rats.

From the present biochemical results, both kefir and insulin highly significantly decreased the total cholesterol level, MCP-1, and resistin in the blood serum of diabetic male rats, exceptionally insulin did not change the serum resistin.

Animals with chemically induced diabetes have been used to study either insulin-dependent diabetes mellitus (IDDM) (Wilson et al., 1986; O Brien et al., 1993; Mathe 1995; Ulicna et al., 1996; Rawi et al., 1996; Ohno et al., 1998; Abdel-Moneim et al., 1999) non-insulin-dependent or diabetes mellitus (NIDDM) (Ostenson et al., 1989; Ali et al., 1993; Masiello et al., 1998). Kefir has the efficacy to prevent the loss of body weight of diabetic male rats (Aref et. al., 2020).

"From a biological point of view, the chemistry of cellular structure and function is well established. Therefore, studying the chemical components in their natural locations in the cells and tissues, and tracking the changes that occur to them under abnormal conditions, whether pathological or experimental, is very important, as any change that occurs to these substances is often accompanied by some pathological manifestations" (Aref *et al.*, 2021).

In reviewing the previously published literature, it is obvious that there is little or no amount of research work that concerning the effect of Kefir or HFD, or insulin on the volume of nuclei and histochemical contents such as nucleic acids, proteins, and polysaccharides components in the kidney of both control and HFDdiabetic male rats.

According to these data and reviewing the deficiencies relative to the effect of Kefir and/or insulin on the volume of nuclei and histochemical contents such as nucleic acids, proteins, and polysaccharides components in the kidney of both normal and HFDdiabetic male rats, so in this discussion, we described the results of every study of every investigated organ without comparing it to publications of others authors dealing with the same study /organ.

#### Cell Biological Changes in Renal Tubules Cells of Kidney (Karyometric studies):

In experiment I: From the cytological point of view, the present results showed the kefir has a stimulatory effect on the volume nuclei of renal tubule cells in the kidney of control male rats. In contrast, the high diet food has an inhibitory effect on the cellular activities of renal tubules cells of kefirreceived male rats.

**In experiment II:** From the cytological point of view, our present results showed that although both kefir and insulin have a stimulatory effect on the cellular activities of renal tubules cells in the kidney of diabetic male rats the stimulatory effect of insulin is higher than that of kefir.

From a Cell biological point of view, both kefir and insulin have a stimulatory effect on the cellular activity of both the examined normal and diabetic renal tubule cells.

#### The Histochemical Examination:

The histochemical examination methods used for the determination of DNA content, RNA materials content, total proteins content, collagen fibers, polysaccharides and phospholipids content in the kidney revealed variable differences between the treated groups. kidney tissue, in both In the experiments (I, II) there were variable between different results the histochemical methods.

Our results revealed no changes in DNA contents between the compared groups in both experiments I or II. From the histochemical concept, kefir does not affect the DNA content of both the normal and diabetic renal tubule cells.

There were no changes in RNA materials content between the compared groups in both experiments I or II. From the histochemical concept, kefir does not affect the RNA content of both the normal and diabetic renal tubule cells.

In experiment I, the total protein content in the animal group which fed on HFD+kefir slightly decreased than the others, while the diabetic animal group treated with kefir showed a slight increase in the total protein contents than the other groups. Histochemically, Kefir has a slight stimulatory effect on protein synthesis in diabetic renal cells.

Related to the collagen contents in experiment I, there were no changes or effects by the treatment or type of the diet, while in experiment II, the untreated diabetic animal group showed a slight increase in collagen fibrosis than the treated ones. Histochemically, both kefir and insulin have a slight inhibitory effect on collagen synthesis in diabetic renal cells.

Regarding the polysaccharides content, in both experiments I and II, there were no differences by feeding different diets or variable treatments. From the concept of histochemistry, both kefir and insulin do not affect polysaccharides synthesis in both examined normal and diabetic renal tubule cells.

In the experiment, I, the animal group fed on SD+kefir had fewer phospholipid materials content than the other groups, so maybe due to the kefir beverage; vice versa in the diabetic treated animals with kefir. the phospholipid materials content were higher than the others, so maybe due to the HFD+kefir effect. These results agree with Kefir has efficacy to prevent the loss in body weight of diabetic male rats (Aref et. al., 2020). From the Histochemical point of view, kefir has a stimulatory effect on lipoproteins materials in the diabetic renal cells, in contrast, it has an inhibitory effect in the normal renal cells.

Pathologically, kefir repaired the diabetic pathological changes in the renal tubule cells in the male rats.

From the Histopathological point of view, kefir has beneficial efficacy and it is possible to repair the diabetic pathological changes in the renal tubule cells in the male rat.

Histopathological findings in some studies supported that the kidney of the kefir-added group, close to the normal histological structure was observed; concluded it that consumption of kefir beverage would be beneficial against T2DM which causes serious damage to different body organs especially the liver and kidney (Bülent et al., 2017).

It was clear that the mean relative weight of kidneys in the normal rat male groups was significantly decreased than the diabetic rat male groups; we expected the increased weight of kidneys in the treated and untreated diabetic rat males.

However, the studies by Agerholm-Larsen *et al.* (2000) and Lee *et al.* (2014) were the only studies reporting either increased amounts of fat mass or lower reduction in fat mass in the intervention group compared with the control group,

Urdaneta et al. (2007); Sahin

and Yardimci (2009) showed that using a kefir supplemented diet had no significant differences in the weight of the body organs examined.

For the biochemical markers that analyzed in the blood serum, it was included the total cholesterol, MCPland resistin, the results showed significance between all the group trials, it found a gradual decrease in groups five and sixth which treated with kefir beverage and insulin dose. From the biochemical point of view, both kefir and insulin highly significantly decreased the total cholesterol level, MCP-1, and resistin in the blood serum of diabetic male rats, exceptionally insulin did not change the serum resistin.

Most of the previous studies go with the noticeable effect of kefir dose for decreasing the cholesterol level and the lipid profile (Mann and Spoerry 1974; Anderson and Gilliland 1999; St-Onge *et al.*, 2000; Xiao *et al.*, 2003; Nakajima *et al.*, 1992; De Roos *et al.*, 1998; St-Onge *et al.*, 2000; Xiao *et al.*, 2003).

Also, isolated yeast from kefir, when applied to dairy products, was reported to provide a hypocholesterolemic effect in the product (Tamai *et al.*, 1996; Noh *et al.*, 1997).

Wojtowski *et al.* (2003) was observed that sheep milk has more beneficial effects to produce kefir about hypocholesterolemia activity as compared to cow and goat milk.

Two substances, i.e., orotic acids and/or hydroxymethyl glutaric are thought to restrict the rate-limiting enzyme that is important in the synthesis of cholesterol (Shahani and Chandan 1979). Another researcher explained a new concept for the reduction of cholesterol in humans that is based on the loss of orotic acids during kefir fermentation (Ozer and Ozer 1999).

Several scientists reported the role of exopolysaccharides in the

reduction of serum cholesterol levels in rats when they consumed excessive dietary cholesterol (Maeda *et al.*, 2004).

Oliveira Leite 2013, indicated that the reduced cholesterol levels in the serum may be ascribed to the suppression of 3HMG-Co Α, an intermediary compound of mevalonate, during the production of cholesterol from acetyl-Co A in fermented milk products The researchers also reported cholesterol assimilation properties of L. Plantarum and L. paracasei and certain Bifidobacterium species in Kefir (Yoon 1999).

Vujicic *et al.* (1992) showed that a wide range of kefir grains exhibited a high cholesterol assimilation capacity and decreased the cholesterol by 62% in milk under incubation at 20 ° C for 24 hours.

A research analysis conducted by Kalavathy (2009) the depletion of cholesterol by Lactobacillus strains may be dependent on the type of strain.

Additionally, researchers have also observed a reduction in the serum cholesterol concentrations in kefirsupplemented chickens in a dosedependent fashion (Cenesiz 2008).

The cholesterol-lowering effect was also found in two different rat models fed with kefiran and supplemented with cholesterol and orotic acid. Kefiran enhanced the excretion of elimination of sterol and prevented liver injury damage (Maeda 2005).

Administration of LAB in rats showed a significant decrease in the concentrations of total cholesterol, triglyceride, and lipoprotein cholesterol in serum as well as liver compared to rats fed with a high cholesterol diet in absence of LAB supplementation (Huang 2013).

Zheng et al. have confirmed the probiotic characteristics of three Lactobacillus species namely, *Lactobacillus acidophilus* LA15, and *Lactobacillus kefir* D17, *Lactobacillus Plantarum* B 23, which demonstrated resistance to acid and bile salts and facilitated in-vitro attachment to Caco-2 cells (Zheng 2013).

The researchers reported a significant reduction (P < 0.05) in total cholesterol, triglyceride, and low-density lipoprotein fractions in the rats treated with LAB, relative to the rats fed with high cholesterol diet with no LAB administration (Zheng 2013).

Guven (2003) has shown a sizeable decline in the malondialdehyde concentrations in plasma, suggesting an antagonistic action of fermented products on the peroxidation of lipids.

Wang et al. showed a sizeable reduction in the serum levels of total cholesterol, triglycerides, and lowdensity lipoproteins, whereas the highdensity lipoproteins remain unaffected in mice administered with a cholesterolrich diet augmented with *Lactobacillus Plantarum* MA2 (Wang 2009).

The latter effect could be a consequence of a kefir-induced reduction in the inflammatory response (Firouzi *et al.*, 2016).

In agreement with these results, it has been shown that kefir reduced pro-inflammatory cytokines, including tumor necrosis factor- $\alpha$  (TNF $\alpha$ ), in DM (Hadisaputro *et al.*, 2012; Tonucci *et al.*, 2015).

Probiotics may enhancement insulin resistance by reducing the inflammatory response in diabetes (Lye *et al.*, 2009).

Moreover, kefir treatment of T1DM rats led to a decrease in the proinflammatory cytokines IL-1 and IL-6 as well as an increase of antiinflammatory IL-10 compared to control groups (Aune *et al.*, 2013).

Consumption of kefir has been associated with several healthpromoting properties, such as antimicrobial (Rodrigues *et al.*, 2005), anti-inflammatory (Lee *et al.*, 2007).

There is evidence that kefir and its polysaccharide extract possess antiinflammatory activity (Rodrigues *et al.*, 2005). Hyperglycemia, increased ketones in the bloodstream, and metabolic acidosis, and it might be caused by several factors, including reduced secretion and action of insulin, and raised levels of anti-insulin hormones (Kitabchi and Nyenwe 2006; Davis and Umpierrez 2007).

Aref et al. (2021) showed that from the cell biological, histochemical, and histopathological point of view; we can say that logically and biologically, any biological stress factor affects the size of cells nuclei that change the cellular activities such as metabolism and cellular membranes permeability and then lead to quantitatively and qualitatively changes in the chemical components in cells and tissues such as nucleic acids, protein, carbohydrates, and lipids, then these changes are reflected in a form of pathological manifestations and then finally dysfunction of the organ occurs in the organism.

Our results showed diabetes, like stress, highly stimulate collagenous fibers in renal tubule cells which may finally cause kidney dysfunction, by a mechanism like a mechanism of forming tramadol-induced kidnev dysfunction in Aref et al. (2021), where we propose may Diabetes intensely provided collagen fibers in form intense (1) glomerular fibrosis (in the basement membrane of endothelium and white and reticular fibers around the blood capillaries), (2) periglomerular and perivascular fibrosis, and (3) interstitial renal tubular and basement membrane of epithelial cells in renal tubules fibrosis: these collagen fibers may obstruct or block the passage of various substances through the basement membranes (via the selective permeability process) of epithelial cells in the walls of both blood vessels in the glomeruli and renal tubules that forming nephrons. Consequently, the toxic substances, water, and various components of urine are not filtered from the glomeruli to the renal tubules, and on contrary, also water and

beneficial materials are not restored from renal tubules to beside blood vessels, ultimately the kidneys lose their blood purification function and maybe kidney failure occurs. In contrast, our results showed that kefir highly reduces the collagen formation in the renal cells that prevent renal nephron from its function. Probably kefir treats kidney failure as a side effect of diabetes, by a mechanism that is opposite to the proposed mechanism for the formation of this kidney failure induced by diabetes.

# Conclusion

From the cell biological, histochemical, and histopathological conceptions, both kefir and insulin have various effects on cellular activities and different chemical materials contents, such as DNA, RNA, total protein, collagen, polysaccharides, and lipoproteins, in the examined normal and diabetic renal tubule cells of the male rats.

Biochemically, both kefir and insulin have a highly significant inhibitory effect on the total cholesterol level, MCP-1, and resistin in the blood serum of the diabetic male rats, exceptionally insulin does not affect the serum resistin. Therefore, kefir beverages may, to some extent, repair the diabetic pathological side effects such as kidney dysfunction.

The positive impact of using beverage in treating kefir the pathogenic effects of streptozotocin, STZ on the kidneys of the rats yielded beneficial clinical applications/implications. Therefore, these findings encourage us to continue working and completing various preclinical and clinical trial phases long-term.

# Acknowledgment

The first author, Dr. Abdel-Baset Aref, wishes to thank his wife, Rofida M Sameir, and their boys for help in finish this work. The authors wish to thank Marium M Jad, assistant lecturer for charing use of this work.

## REFERENCES

- Abdel-Moneim A, El Zayat E, Ahmed OM (1999) Studies on the effects of glimepiride and some antidiabetic plants on protein metabolism of streptozotocin rats. *Journal of the Egyptian-German Society of Zoology*, 28(A):79–98.
- Agerholm-Larsen L, Raben A, Haulrik N, Hansen AS, Manders, M, Astrup A (2000) Effect of 8week intake of probiotic milk products on risk factors for cardiovascular diseases. *European Journal of Clinical Nutrition*, 54(4): 288–297.
- Ali L, Khan AA, Mamun MIR, Mosihuuzzaman M, Nahar N, Nur-e-Alam M, Rokeya B (1993) Studies on hypoglycemic effects of fruit pulp, seed, and whole plant of *Momordica charantia* on normal and diabetic model rats. *Planta Medica*, 59(5): 408–412.
- Anderson JW, Gilliland SE (1999) Effect of fermented milk (yogurt) containing Lactobacillus acidophilus L1 on serum cholesterol in hypercholesterolemic humans. *Journal* of the *American College* of *Nutrition*, 18(1): 43–50.
- Aref AM, Momenah MA, Jad MM, Semmler M, Mohamedaiin HS, Ahmed A, Mohamedien D (2021)Tramadol Biological Effects: 4: Effective Therapeutic Efficacy of Lagenaria siceraria preparation (Gamal & Aref1) Melatonin and on Cell Biological, Histochemical and Histopathological Changes in Kidney of Tramadol-Induced Male Mice. Microscopy and *Microanalysis* 1-13. d oi:10.1017/S1431927621000271
- Aref AM, Semmler M, Ahmed OM, Ünlü G, Ali LA, Haridy M (2020) Possible Kefir Biological Effects: 4: Effect of Kefir

The Beverage on Histopathological and Macroscopical Changes in Adipose Tissue of High Fat-Fed STZ-Induced Diabetic Male Wistar Rat. Egyptian Academic Journal of Biological Sciences (C Physiology & Molecular *Biology*), Vol. 12(1) 51-63.

- Aune D, Norat T, Romundstad P, Vatten LJ (2013) Dairy products and the risk of type 2 diabetes: A systematic review and doseresponse meta-analysis of cohort studies. *The American Journal of Clinical Nutrition*, 98(4): 1066–1083.
- Boyle KK, Rachala S Nodzo SR (2018) Centers for Disease Control and Prevention 2017 Guidelines for Prevention of Surgical Site Infections: Review and Relevant Recommendations. *Current Reviews in Musculoskeletal Medicine*, 11(3): 357–369.
- Bülent Ö, Altuğ K, Şule YÖ, Nihat Y
  (2017) Investigation the Protective Effects of Kefir in Experimental Diabetes Mellitus and Nonalcoholic Liver Fattened Rats. Harran Üniversitesi Veteriner Fakültesi Dergisi, 6(2): 142–146.
- Carleton HM, Drury RA. B, Wallington EA (1980) Carleton's histological technique. Oxford University Press, USA.
- Cenesiz S (2008) Effects of kefir as a probiotic on serum cholesterol, total lipid, aspartate amino transferase and alanine amino transferase activities in broiler chicks. *Medycyna Weter*, 64(2): 168-170.
- Cludts I, Spinelli FR, Morello F, Hockley J, Valesini G, Wadhwa M. (2017) Anti-therapeutic antibodies and their clinical impact in patients treated with the TNF antagonist adalimumab. *Cytokine*, 96:16-23.
- Davis SN, Umpierrez GE (2007) Diabetic ketoacidosis in type 2

diabetes mellituspathophysiology and clinical presentation. *Nature Clinical Practice Endocrinology & Metabolism*, 3(11): 730–731.

- De Roos, NM, Schouten G Katan MB (1998) Yoghurt enriched with Lactobacillus acidophilus does not lower blood lipids in healthy men and women with normal to borderline high serum cholesterol levels. *European Journal of Clinical Nutrition*, 53(4): 277–280.
- Firouzi S, Majid HA, Ismail A, Kamaruddin NA Barakatun-Nisak MY (2016) Effect of multi-strain probiotics (multistrain microbial cell preparation) on glycemic control and other diabetes-related outcomes in people with type 2 diabetes: A randomized controlled trial. European Journal of Nutrition, 56(4): 1535-1550.
- Guven A (2003) The effect of kefir on the activities of GSH-Px, GST, CAT, GSH, and LPO levels in carbon tetrachloride induced mice. *Journal of Veterinary Medicine*, 50(8): 412-416.
- Hadisaputro S (2011) Effects of oral clear kefir probiotics on glycemic status, lipid peroxidation, antioxidative properties of streptozotocin induced hyperglycemia wistar rats. *Gizi Indonesia*, 34(1): 1-6.
- Hadisaputro SD, jokomoeljanto RR Judiono Soesatyo MH (2012) The effects of oral plain kefir supplementation on proinflammatory cytokine properties of the hyperglycemia Wistar rats induced by streptozotocin. Acta Medica Indonesiana, 44(2): 100-104.
- Huang Y (2013): Lactobacillus plantarum strains as poten tial probiotic cultures with cholesterol-lowering activity. *Journal of Dairy Science*, 96(5): 2746-2753.

- Institute of Medicine of the National Academies (2015): Cognitive Aging: Progress in Understanding and Opportunities for Action [Internet]. Available from.
- Kalavathy RE (2009) Bile salt deconjugation and cholesterol removal from media by Lactobacillus strains. *Wiley Inter Science*, 90(1): 65-69.
- Kirkman MS, Briscoe VJ, Clark N, Florez H, Haas LB, Halter JB Swift CS (2012) Diabetes in older adults. *Diabetes Care*, 35(12): 2650-2664.
- Kitabchi AE, Nyenwe EA (2006) Hyperglycemic crises in diabetes mellitus: Diabetic ketoacidosis and hyperglycemic hyperosmolar state. Endocrinology and *Metabolism Clinics of North America*, 35(4): 725–751.
- Lee EE, Hong S, Martin AS, Eyler LT Jeste DV (2017) Inflammation in Schizophrenia: Cytokine Levels and Their Relationships to Demographic and Clinical Variables. *The American Association for Geriatric Psychiatry*, 25(1): 50-61.
- Lee MY, Ahn KS, Kwon OK, Kim MJ, Kim MK, Lee IN, Oh SR, Lee HK (2007) Anti-inflammatory and anti-allergic effects of kefir in a mouse asthma model. *Immunobiology*, 212(8): 647– 654.
- Lee SJ, Bose S, Seo JG, Chung WS, Lim CY, Kim H (2014) The effects of co-administration of probiotics with herbal medicine on obesity, metabolic endotoxemia and dysbiosis: a randomized double-blind controlled clinical trial. *Clinical Nutrition*, 33(6): 973–981.
- Lye HS, Kuan CY, Ewe JA, Fung WY, Liong MT (2009) The improvement of hypertension by probiotics: effects on

cholesterol, diabetes, renin, and phytoestrogens. *International Journal of Molecular Sciences*, 10(9): 3755-3775.

- Maeda H, Zhu X, Suzuki S, Suzuki K, Kitamura S (2004) Structural characterization and biological activities of an exopolysaccharide kefiran produced by Lactobacillus kefiranofaciens WT-2B (T). Journal of Agricultural and Food Chemistry, 52(17): 5533-5338.
- Maeda HE (2005) Effects of Kefiran-Feeding on fecal Cholesterol Excretion, hepatic injury, and intestinal histamine concentration in rats. *Biosci Microflora*, 24(2): 35-40.
- Mann GV Spoerry A (1974) Studies of a surfactant and cholesterolemia in the Maasai. *The American Journal of Clinical Nutrition*, 27: 464–669.
- Masiello P, Broca C, Gross R, Roye M, Manteghetti, Hillaire-Buys, D.; Novelli, M. and Ribes, G. (1998): Experimental NIDDM: Development of a new model in adult rats administered streptozotocin and nicotonamide. *Diabetes;* 47 (2): 224-229.
- Mathe D (1995) Dyslipidemia and diabetes: animal models. *Diabetes & Metabolism*, 21(2)106-111.
- Nakajima H, Suzuki Y Hirota T (1992) Cholesterol-lowering activity of ropy fermented milk. *Journal of Food Science*, 57(6): 1327– 1329.
- Noh DO, Kim SH, Gilliland SE (1997) Incorporation of cholesterol in the cellular membrane of Lactobacillus acidophilus ATCC 43121. Journal of Dairy Science, 80(12) 3107–3113.
- O'Brien T, Butler P, Westermark P, Johnson K (1993) Islet amyloid polypeptide: a review of its

biology and potential roles in the pathogenesis of diabetes mellitus. *Veterinary Pathology*,30(4): 317-332.

- Ohno T, Kitoh J, Yamashita K, Ichikawa Y, Horio F, Terada M, Tanaka S, Namikawa T (1998) Toxin-induced IDDM (insulin dependent diabetes mellitus) in the musk shrew. *Life Sciences*, 63(6): 455-462.
- Oliveira Leite AE (2013) Microbiological, technological and therapeutic properties of kefir: a natural probiotic beverage. *Brazilian Journal of Microbiology*, 44(2): 341–349.
- Ostenson CG, Grill V, Roos M (1989) Studies on sex dependency of βcell susceptibility to streptozotocin in rat model of type II diabetes mellitus. *Experimental and clinical endocrinology*, 93(2-3) 241-347.
- Ozer D, Ozer BH (1999) Product of Eastern Europe and Asia. In: *Encyclopedia* of *Food Microbiology*, 2: 798–805.
- Rawi SM, Abdei Moneim A, Ahmed OM (1996) Studies on the effect of garlic oil and glibenclamide on alloxan diabetic rats. 1-Hypoglycemic and histopathological effects. *Journal of Union Arab Biology*, 6(A) 121-142.
- Rodrigues KL, Caputo LRG, Carvalho JCT, Evangelista J, Schneedorf JM (2005) Antimicrobial and healing activity of kefir and kefiran extract. *International Journal of Antimicrobial Agents*, 25(5): 404–408.
- Root M, Collier SR, Zwetsloot KA, West KL McGinn MC (2013) A randomized trial of fish oil omega-3 fatty acids on arterial health, inflammation, and metabolic syndrome in a young healthy population. *Nutrition Journal*, 12(40) 1-6.
- Sahin EH, Yardimci M (2009) Effects

- of Kefir as a Probiotic on Growth Performance and. Journal of Animal and Veterinary Advances, 8(3)562-567.
- Shahani KM, Chandan RC (1979) Nutritional and healthful aspects of cultured and culturecontaining dairy foods. *Journal of Dairy Science*, 62(10) 1685– 1694.
- Srinivasan K, Patole PS, Kaul CL Ramarao P (2004) Reversal of glucose intolerance by pioglitazone in high fat diet-fed rats. *Methods and Findings in Experimental and Clinical Pharmacology*, 26(5): 327-333.
- St-Onge MP, Farnworth ER, Jones PJH (2000) Consumption of fermented and nonfermented dairy products: Effects on cholesterol concentrations and metabolism. *The American Journal of Clinical Nutrition*, 71(3): 674-681.
- H, Djokomoeljanto Suharyo RRJ. Judiono M, Soesatyo HNE (2012) The Effects of Oral Plain Kefir Supplementation on Proinflammatory Cytokine Properties of the Hyperglycemia Wistar Rats Induced by Streptozotocin. Acta Medica Indonesiana \_ Indonesian Journal of Internal Medicine, 44(2)100-104.
- Tamai Y, Yashimitsu N, Watanabe Y, Kuwarbano Y, Nagai S (1996) Effects of milk fermented by culturing with various lactic acid bacteria and a yeast on serum cholesterol level in rats. Journal of Fermentation and Bioengineering, 81(2) 181–182.
- Tonucci LB, Olbrich Dos Santos KM, Licursi de Oliveira L, Rocha Ribeiro SM Duarte Martino HS (2015) Clinical application of probiotics in type 2 diabetes mellitus: A randomized, doubleblind, placebo-controlled study. *Clinical Nutrition*, 36(1) 85-92.

### Efficacy of Kefir Beverage on The Cell Biological, Histochemical, 135 Histopathological and Biochemical Changes in Kidney

- Ulicna O, Volkovova K, Istvanova B (1996) Bioenergetics of liver mitochondria in rats in experimental insulin-dependent diabetes. *Bratislavske Lekarske Listy*, 97(10) 619-624.
- Urdaneta E, Barrenetxe J, Aranguren P, Irigoyen A, Marzo F, Ibáñez FC (2007) Intestinal beneficial effects of kefir-supplemented diet in rats. *Nutrition Researchm*, 27(10) 653-658.
- Wang Y (2009) Effects of Lactobacillus plantarum MA2 isolated from Tibet kefir on lipid metabolism and intestinal microflora of rats fed on high-cholesterol diet. *Applied Microbiology and Biotechnology*, 84(2) 341–347.
- Wilson JD, Dhall DP, Simeonovic CJ, Lafferty KJ (1986) Induction and management of diabetes mellitus in the pig. *Australian journal of experimental biology and medical science*, 64(6) 489-500.

- Wojtowski J, Dankow R, Skrzypek R, Fahr RD (2003) The fatty acid profiles in Kefirs from sheep, goat and cow milk. *Milchwiss* 58: 633–636.
- Xiao JZ, Kondo S, Takahashi N, Miyaji K, Oshida K, Hiramatsu Å, vIwatsuki K, Kokubo S, Hosono (2003)Effects of milk А fermented products by *Bifidobacterium* longum on blood lipids in rats and healthy adult male volunteers. Journal of Dairy Science, 86(7) 2452-2461.
- Yoon YH (1999) Antimutagenic activity of Lactobacillus spp. isolated from kefir and yoghurt and non-starter strains. *Korean Journal of Animal Science*, 41:39-44.
- Zheng Y (2013) Probiotic Properties of Lactobacillus Strains Isolated from Tibetan Kefir Grains. *PloS One*, 8(7) e69868-e69876. 45.