Thrombosis, an Early Presentation and Extensive Spondylosis, a **Late Complication of Inflammatory Bowel Disease**

Mohamed H Emara, Tarek I Zaher, Maged Bahgat Tropical Medicine Department, Faculty of Medicine, Zagazig University, Egypt

Corresponding author: Mohamed H Emara e mail: emara _20007@yahoo.com Mobile: +20102724482 Received: 4/2/2011 Accepted after revision: 1/8/2011 Keywords: IBD: Thrombosis; Spondylosis Inflammatory bowel disease(IBD) comprises two major disease entities, ulcerative colitis and Crohn's disease, that may be complicated by a variety of extra-intestinal manifestations. We reported a 55 years old male patient presented by leg thrombosis years before developing florid intestinal manifestations of IBD.

After a detailed history taking and investigations, the patient proved to have ulcerative colitis with extensive spondylosis of the spine and had thrombocytosis. The condition of the patient improved on medical therapy for ulcerative colitis plus anti-platelet drug.

INTRODUCTION

Inflammatory bowel disease (IBD), disease comprise two major entities: ulcerative colitis (UC) and Crohn's disease (CD). **IBD** associated with a variety extraintestinal disorders, including thromboembolism (TE), arthritis, spondylitis, uveitis, ankylosing pyoderma gangrenosum, and erythema nodosum[1].

CASE PRESENTATION

A 55 years old male patient presented outpatient to the clinic with dizziness, fatigue, weakness. mild of haematochezia. attacks On detailed history taking the patient gives troublesome since 1996, when he developed severe pain in the left lower limb below the knee diagnosed as thrombosis, 6 months developed later the patient numbness tingling and in both lower limbs and the patient improved after hospital admission, 2 months later he experienced he consulted same complain, neurosurgeon, he was examined by MRI and diagnosed as having L2-3 disc prolapse and operated upon,

when the patient visited our outpatient clinic the due previous non-specific symptoms he was investigated by CBC showed HB: 6 gm/dl (microcytic hypochromic), WBCs :18x10³/dl (neutrophils), platelets mainly reticulocytic $:1066 \times 10^{3} / dl,$ count (R.C): 3%, serum iron: 53.7 ug/dl, serum ferritin: 11.4 ng /ml, bone marrow aspiration was hypercellular with increased megakariocytes series in immature and dwarf forms, while myeloid and erytheroid series were normal, kidney functions were normal, liver functions apart from low albumin level (2.8 gm/dl)normal, ESR>100, stool analysis showed pus and mucus, urine analysis was normal, US examination revealed mildly enlarged homogenous liver, CT scan detected enlarged para-tracheal lymph nodes. The patient was discharged to be followed and prescribed aspirin 150 mg daily as antiplatelet aggregation drug. On revision the patient was still complaining of small recurrent attacks of haematochezia and still had high platelet count, decision was taken to examine the patient

colonoscopy, findings revealed internoby external piles, severe inflammation and ulceration seen all over the rectum, descending and transverse colon, multiple biopsies were taken for histopathological examination that revealed microscopic picture of ulcerative colitis (focal surface sloughing, the glands showed goblet cell depletion and reduced mucous secreting activity early crept abscesses formation with laminal edema and inflammation). The condition the patient was controlled by of blood transfusion, antibiotics, salazopyrine 500 mg 2 tablets/8 hours, prednisone 60 mg/day that later tapered gradually over 2 weeks. One month later the patient suddenly stopped salazopyrine experienced bleeding per rectum and abdominal pain, upon giving the original dose

condition controlled. salazopyrine the the patient admitted due to months later exacerbation in the form of severe abdominal pain and distension, dizziness, tingling and numbness both lower limbs, the condition was controlled antibiotics, steroids by and CBC salazopyrine, showed mild polymorphonuclear leucocytosis (11.5x10³), mild microcytic hypochromic anemia (10.1g/dl), thrombocytosis (829x10³), kidney functions were normal, serum albumin level was low (1.9 gm/dl), to evaluate the numbness of both lower limbs, lumbar X-ray was done and followed by X-ray examination of the cervical spine both showed sondyltic lesions, osteophytes calcified disc spaces but no soft tissue pathology was noticed.

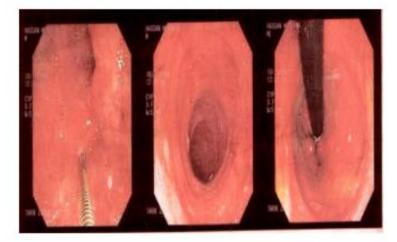

Fig 1: Colonoscopic findings of ulcerative colitis.

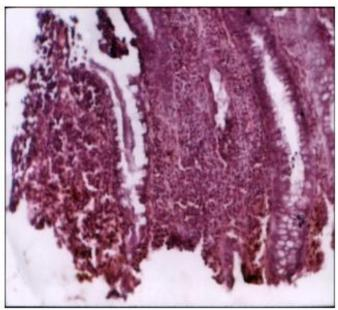

Fig 2: Histopathological findings of UC

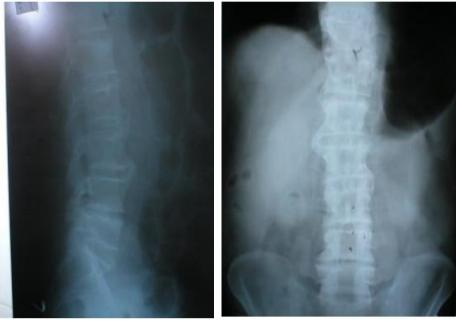

Fig 3: X-ray lumbar spine shows extensive spondylosis.

DISCUSSION

Prevalence of TE in IBD, varies between 1.2% and 6.7% in clinical studies and rising to 39% in postmortem studies. IBD found to be a 3.6 fold higher in the risk of TE compared with controls matched for age and sex. This represents a relevant extra-intestinal complication of IBD, including life threatening pulmonary embolism[2]. The mechanism of enhanced procoagulant activity is not understood. Thrombosis in inflammatory bowel disease is important because it occurs in a young population, often in unusual sites, and has a high mortality. The development of thrombosis is related to active inflammatory disease in most patients Crohn's disease but apparently not in those with ulcerative colitis[3]. In IBD, the platelet count correlates with disease activity, high counts are more likely associated with severe UC than with mild disease[4], this coincide with our case. In our patient thrombocytosis and thrombotic diathesis preceded florid colonic manifestations by a long period of time, this should raise the suspicion of IBD in causes of acquired thrombophillia even in absence of colonic manifestations. Spontaneous platelet aggregation is common with IBD but there is no correlation with disease activity. **Patients** IBD have abnormal platelet with contribute to activity, which may process[5]. inflammatory Inflammatory arthropathies are common the most

extraintestinal manifestations in IBD patients with a prevalence ranging between 7% and 25% [6]. Articular and musculoskeletal manifestiations in the spondyloarthropathies are included that are a group of seronegative (SpAs) autoimmune related disorders with common characteristics including: ankylosing spondylitis, reactive arthritis, psoriatic arthritis, inflammatory bowel disease, some forms of juvenile arthritis and acute uveitis[7]. Articular anterior involvement (peripheral or axial) can precede, synchronous or begin afterward diagnosis of IBD, it is characteristically pauciarticular, asymmetrical, transitory, migrating, prevalently non deforming. This occurred in our patient, where he consulted a neurosurgeon and operated upon for disc prolapse with unsatisfactory improvement. The involvement can vary from asymptomatic sacroiliitis to inflammatory lower back pain to ankylosing spondylitis (that occurs in 3% of IBD patients)[6]. Ankylosing spondylitis (AS) affects the vertebral column by progressive ankylosis of the vertebral facet joints and the sacroiliac joint. The prevalence of AS in IBD higher than in the general (1%-6%) is population (0.25%-1%)[8]. Bacteria and gut inflammation seem to play an important role in the pathogenesis of AS. Interestingly, ileocolonoscopy patients with idiopathic in spondylarthropathies reveals ileal inflammation in more than two thirds of patients[9]. The

clinical course of AS in IBD is similar to idiopathic AS, and disease progression leads to increasing immobility of the spine resulting in ankylosis (bamboo spine). Secondary to reduced chest expansion, poor lung expansion with fibrosis and dilatation of the aortic root can occur. AS is associated with peripheral arthritis in about 30% of patients and with uveitis in 25% of patients[10]. Although in our patient mobility disorders were evident, no pulmonary or aortic damage were seen.

In conclusion: Thrombocytosis and thrombosis may precede colonic manifestations and add to the risk of TE in IBD, while extensive spondylosis may complicate IBD and results in marked disability.

Conflicts of interest: Non declared.

Funding: Non

Ethical approval: Not needed.

REFERENCES

- 1. Gupta G, Gelfand JM, Lewis JD. Increased risk for demyelinating diseases in patients with inflammatory bowel disease. Gastroenterology 2005; 129:819-26.
- 2. Miehsler W. Reinisch W, Valic E, Osterode W, Tillinger W, Feichtenschlager Tet al., Is inflammatory

- bowel disease an independent and disease specific risk factor for thromboembolism? Gut 2004;53:542-48.
- 3. Jackson LM, O'Gorman PJ, O'Connell J, Cronin CC, Cotter KP, Shanahan F. Thrombosis in inflammatory bowel disease: clinical setting, procoagulant profile and factor V Leiden. QJM 1997;90(3):183-8.
- 4. Talstad I, Rootwelt K , Gjone E. Thrombocytosis in ulcerative colitis and Crohn's disease. Scand J Gastroenterol 1973;8:135-8.
- 5. Webberley MJ, MT, Melikian V Hart Thromboembolism in inflammatory bowel disease: role of platelets. Gut 1993;34(2):247-51.
- 6. De Vos M. Review article: joint involvement in inflammatory bowel disease. Aliment Pharmacol Ther 2004; 20: 36-42.
- 7. Dougados M, van der Linden S, Juhlin R Huitfeldt B, Amor B, Calin A, et. al. The European Spondylarthropathy Study Group preliminary criteria for the classification of spondylar-thropathy. Arthritis Rheum 1991; 34: 1218-27.
- 8. de Vlam K, Mielants H, Cuvelier C, , De Keyser F, Veys EM, De VosM. Spondyloarthropathy is underestimated in inflammatory bowel disease: prevalence and HLA association. J Rheumatol 2000; 27: 2860-65
- 9. Mielants H, Veys EM, Cuvelier C, De Vos M, Goemaere S, De Clercq L, et al. The evolution spondyloarthropathies in relation to gut histology. JRheumatol 1995; 22: 2266-72
- 10.Rothfuss KS, Stange EF, Herrlinger KR. Extraintestinal manifestations and complications in inflammatory bowel diseases. World J Gastroenterol 2006;12(30):4819-31.