### **Role of MRI in Diagnosis of Endometrial Cancer**

### Lobna Abdelmonem Habib, Mona Mohamed Salaheldin Alhawary, Emad Hamed Abd Eldayem, Ahmed Fathy Abd Alghany.

Radiology Department, Faculty of Medicine, Ain Shams University, Cairo, Egypt Corresponding author: Mona Mohamed Salaheldin Alhawary, Mobile: +201228366488, E-mail:m16mona@yahoo.com

### ABSTRACT

**Background:** the role of MRI in female pelvic imaging has been magnified nowadays by the aid of diffusion weighted magnetic resonance imaging (DW-MRI) and contrast enhanced imaging for better assessment of endometrial cancer. **Aim of the Work:** this study aimed to show MRI role in diagnosis of female patients with endometrial cancer for better evaluation, prognosis and treatment strategies according to preoperative MRI staging. **Patients and Methods:** this study carried out in Radiology Department of Ain Shams University Hospitals. This study included 25 patients. All patients were subjected to careful history taking, histologic diagnosis of endometrial carcinoma and pelvic MRI was done. **Results:** the diagnosis capability of the MRI in comparison to histopathology in patients with endometrial carcinoma was significant. **Conclusion:** MR imaging with the aid of contrast enhanced images, diffusion weighted images and ADC mapping, had a great role in diagnosis of endometrial cancer as part of pre-operative assessment for lesion characterization and staging of the disease, that improve overall survival rate of patients by choosing better treatment plan.

Keywords: Endometrial Carcinoma, MRI.

### **INTRODUCTION**

Endometrial carcinoma is the most common malignancy of the female genital tract (1). The disease occurs most frequently in women during the sixth and seventh decades of life <sup>(2)</sup>. It typically presents with abnormal uterine bleeding in 75% to 90% of patients <sup>(3)</sup>. MRI has been shown to be the best imaging modality in disease staging and treatment planning compared to endo-vaginal ultrasound and computed tomography, because of its contrast resolution and multi-planar capability <sup>(4)</sup>. The role of MRI in endometrial cancer includes the evaluation of depth of myometrial invasion, cervical invasion, and nodal metastasis. This greatly optimize the surgical procedure and therapeutic strategy<sup>(1)</sup>. Prognosis depends on patient's age, histological grade, depth of myometrial invasion, cervical invasion, and the presence of lymph node metastases <sup>(4)</sup>. Magnetic resonance imaging has proven to be an accurate tool for assessing the depth of myometrial invasion. It differentiates the presence of deep myometrial invasion from more superficial involvement. The depth of myometrial invasion could be identified on a T2-weighted image according to junctional zone invasion <sup>(5)</sup>. In postmenopausal women, the junctional zone may be poorly visible and the myometrium may be thinned due to uterine involution, making the presence and depth of myometrial infiltration more difficult to assess<sup>(6)</sup>. Endometrial cancer is usually demonstrated as thickened endometrium or mass displaying hypoto-isointense on T1WI with an intermediate signal intensity on T2WI<sup>(7)</sup>. On MRI, lymph node

metastases were diagnosed when the short-axis diameter of the LN was 10 mm or above and describing the characteristics of malignancy <sup>(5)</sup>. The histological grade of the tumor is well known as one of the most important prognostic factors regarding the lymph nodes metastasis and overall survival of the patient <sup>(8)</sup>. Diffusion-weighted imaging (DWI) with the aid of quantitative apparent diffusion coefficient (ADC) measurement is a unique, noninvasive modality that was shown to improve the radiological diagnosis of malignant tumors<sup>(9)</sup>. Areas characterized by high signal intensity (restricted diffusion) at DWI or by low values of the ADC generally correspond with foci of hypercellularity represents a malignant tissue <sup>(10)</sup>. Overall MRI helps in decreasing endometrial carcinoma mortality rate due to early diagnosis and pre-operative staging. Post-operative MRI of the pelvis helps in assessing tumor reduction and decrease recurrence rate by choosing proper postoperative management<sup>(11)</sup>.

## AIM OF THE WORK

The aim of this study was to show the MRI role in diagnosis of female patients with endometrial cancer.

#### **PATIENTS AND METHODS**

The current study is a cross sectional prospective study patients were referred from the Gynecology Department to the Women's imaging Unit at Radio-Diagnosis Department of Ain Shams University Hospitals in the period from November 2017 to April 2018. The study was approved by the Ethics Board of Ain Shams University and

Received:21/6/2018 Accepted:30/6/2018 an informed written consent was taken from each participant in the study. Study Population: Prior to MRI imaging all cases were subjected to full history taking. Inclusion criteria: The study includes 25 female patients with pre-menopausal abnormal vaginal bleeding or postmenopausal bleeding suspecting endometrial cancer. Exclusion Criteria: Patients who have absolute contraindications to MRI as: brain aneurysm clips, pacemakers, certain artificial heart valves, inner ear (cochlear) implants, recently placed artificial joints, some older types of vascular stents, orbital Foreign bodies. Evaluation: The standard reference for the study was the complete pathologic specimen following hysterectomy or curettage samples. Study Tools: All MRI studies weredone on 1.5-T MRI unit (Achieva, Philips medical system) with a pelvic phased-array coil. Study Procedures: Patients were fasting for at least 4 hours prior to the examination and void to empty the bladder before exam to avoid image artifacts. MR images of the pelvis were performed from the symphysis pubis up to the renal hilum while patients were lying in the supine position. MRI Imaging Protocol: This includes: Pre-contrast images with high-resolution fast spin echo sequences: Axial obliqueT1 WI (3 mm slice thickness), axial T2 WI (4 mm slice thickness), sagittal T2 WI (4 mm slice thickness), coronal T2WI (4 mm slice thickness). Diffusion study and ADC mapping: Axial oblique DWI was performed. Data acquisition was obtained by applying three different b factors of 0, 500, and 1000 s/mm with 4 mm slice thickness, DW images were utilized for calculation of the ADC values, ADC measurements were automatically calculated by drawing the largest possible region of interest (ROI) with focus on the solid component of the uterine carcinomas. ADC value was usually expressed in  $(x \ 10^{-3})$  square millimeters per second. Post (Gadolinium-DTPA) contrast study: T1 fat saturation images were taken at 180 seconds after intra venous administration of the contrast material. Image Interpretation: MR images analysis for following parameters: Thickness of the endometrium, tumor size on T2WI on the sagittal images by measuring the longitudinal diameter of the tumor along the long axis of the endometrial cavity and the anteroposterior diameter, tumor signal intensity onT2-weighted image compared with that of adjacent myometrium, uterine enhancement pattern at post contrast images,

myometrial invasion, extension of the tumor to cervix or vagina, extra uterine extension and distant metastasis, lymph node assessment, areas of restricted diffusion on DW MR Images, ADC value is lower in carcinoma than normal endometrium and polyps. The more lower the value, the more aggressive the tumor according to pathological grading. In this study we use a cut off ADC value =  $1.2 \times 10^{-3} \text{mm}^2/\text{s}.$ to distinguish endometrial carcinoma from benign lesions while normal endometrium measures  $(1.53 \pm 0.10) \times 10-3$  mm2/s. Statistical Analysis: The collected date were revised, coded, tabulated and introduced to a PC using Statistical package for Social Science (SPSS 15.0.1 for windows; SPSS Inc., Chicago, IL, 2001). Data were presented as mean and standard deviation ( $\pm$  SD) for quantitative parametric data, and median and interquartile range for quantitative non parametric data. Frequency and percentage were used for presenting qualitative data. Suitable analysis were done according to the type of data obtained. Student T test or Mann Whitney test wereused to analyze quantitative data while chi square test and fisher exact test wereused to analyze qualitative (NS): P<0.05: Significant (S), P<0.01: Highly significant (HS). Statistical Package: Statistical package for Social Science (SPSS 15.0.1 for windows; SPSS Inc., Chicago, IL, 2001).

## RESULTS

This study included (25) female patients with suspected endometrial carcinoma. They were sent for confirmation of diagnosis and preoperative staging and histopathology. **Study group Age:** The patients age ranged from (39-78) years old and the mean age was 61.6 years (table 1)

Table (1): Age distribution among the study group.

Age (years)	No.	%		
<=60 years	9	36		
>60 years	16	64		
Total	25	100		
Mean	6	1.6		
Range	39	-78		
SD	1	10.3		
Variance	10	106.5		

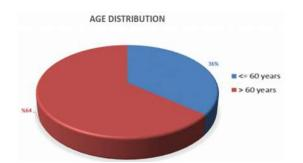

Chart (1): Age distribution in the study group.

### Study group Symptoms

 Table (2):
 Symptoms distribution in the study group distribution

Symptoms	No.	%
Menorrhagia	5	20
Post-menopausal bleeding	20	80
Total	25	100

5 Patients presented with menorrhagia and 20 patients with postmenopausal bleeding.

Symptoms Distribution

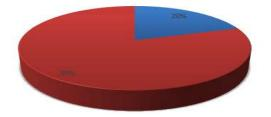

Chart (2): Symptoms distribution in the study group distribution.

### **Endometrial thickening**

Table (3): Endometrial thickening

Endometrial thickness	No.	%
<=20 mm	9	36
> <b>20</b> mm	16	64
Total	25	100

Endometrial thickening was less or equal 20 mm in 9 patients and more than 20 in 16 patients.

#### Endometrial thickness

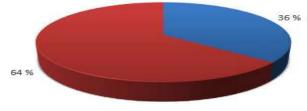

Chart (3): Endometrial thickening.

<u>**Histopathological findings:**</u> Histopathology was done for all patients postoperatively and the results were 22 patients with endometrial carcinoma and 3 patients with endometrial hyperplasia.

 Table (4): Histopathological diagnosis of the study group

Diagnosis	Number	%
Endometrial carcinoma	22	88
Endometrial hyperplasia	3	12
Total	25	100%

#### HISTOPATHOLOGIAL DIAGNOSIS DISTRIBUTION

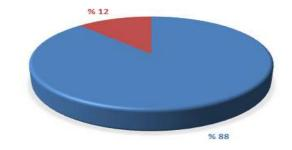

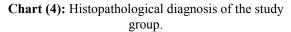

	<b>Histological</b>	type	distri	bution	of	
<u>adenoc</u>	arcinoma:	21	case	diagno	osed	
histopathological as Endometrioid adenocarcinoma						
and onl	y 1 case as sere	ous aden	locarcino	ma		

**Table (5):** Histological type distribution among the endometrial carcinoma cases

Histological type	Number	%
Endometrioid adenocarcinoma	21	95.5
Serous adenocarcinoma	1	4.5
Total	22	100%

### HISTOLOGICAL TYPE DISTRIBUTION OF ADENOCARCINOMA

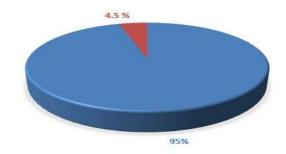

**Chart (5):** Histological type distribution among the endometrial carcinoma cases.

FIGO Grading distribution among endometrioid endometrial adenocarcinoma study cases: In this study population, 21 patients had endometrioid endometrial adenocarcinoma and are classified according to FIGO grading system to: Grade 1 endometrioid adenocarcinoma (well differentiated) was seen in 10 cases bv histopathology, Grade 2 endometrioid adenocarcinoma (moderately differentiated) was seen in 6 of cases, Grade 3 endometrioid adenocarcinoma (High Grade) in 5 patients.

 Table (6): FIGO Grade distribution among endometrioid endometrial adenocarcinoma

Grade of tumor	Number	%
Grade 1 endometrioid adenocarcinoma (well differentiated)	10	47.6
Grade 2 endometrioid adenocarcinoma (moderately differentiated)	6	28.5
Grade 3 endometrioid adenocarcinoma (High grade)	5	23.8
Total	21	100%

FIGO Grade distribution among endometrioid endometrial adenocarcinoma

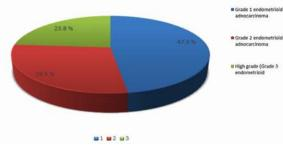

Chart (6): FIGO grade distribution among endometrioid endometrial adenocarcinoma.

**Diagnosis of Endometrial carcinoma:** MRI was performed for all patients preoperatively and we compared the results with our golden standard (surgical histopathology) postoperatively: by MRI 21 cases were diagnosed as endometrial carcinoma and 4 cases as endometrial hyperplasia, By Histopathology, 22were diagnosed as endometrial carcinoma and 3 as endometrial hyperplasia.

**Table (7):** Correlation of diagnosis between MRI and histopathological diagnosis of the study group.

Diagnosis	By MRI	%	By Histopathology	%
Endometrial carcinoma	21	84	22	88
Endometrial hyperplasia	4	16	3	12
Total	25	100%	25	100%

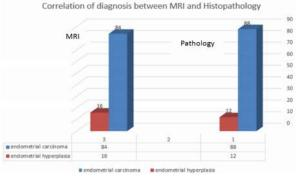

**Chart (7):** Correlation of diagnosis between MRI and Histopathology of the study group.

<u>MRI signal characteristics in the study</u> <u>group:</u> no case showed hypo-intense T2 signal, 9 cases showed iso-intense T2 signal and 16 cases showed hyper-intense T2 signal, 7 Cases showed hypo-enhanced endometrium after contrast uptake, 3 cases showed homogenous contrast uptake and 15 cases showed heterogeneous contrast uptake, high signal intensity in DWI was registered in 24 cases and low signal intensity was seen in only 1 case of endometrial hyperplasia.The ADC values elicited from the corresponding ADC maps were calculated and found to be  $<1.2 \times 10^{-3}$  mm<sup>2</sup>/s in 21 cases and  $>=1.2 \times 10^{-3}$  mm<sup>2</sup>/s in 4 cases.

 Table (8): MRI signal characteristics in the study group

		22 malignant (endometrial carcinoma)	3 benign (endometrial hyperplasia)	Total	%
		Number	Number		
T2 signal	Hypointense	0	0	0	0%
intensity in	Isointense	8	1	9	36%
relation to myometrium	Hyperintense	14	2	16	64%
	Hypo-enhanced	7	0	7	28%
Contrast uptake	Homogenous enhancement	0	3	3	12%
ириаке	Heterogeneous enhancement	15	0	15	60%
DWI	High signal intensity	22	2	24	96%
DWI	Low signal intensity	0	1	1	4%
	$<1.2\times10^{-3}$ mm <sup>2</sup> /s	21	0	21	84%
ADC value	$>=1.2\times10^{-3}$ mm <sup>2</sup> /s	1	3	4	16%

<u>Accuracy measures of cut off ADC value</u> <u>in discrimination between malignant and benign</u> <u>endometrial tumors:</u> applying our cut off ADC value of  $1.2 \times 10^{-3}$  mm<sup>2</sup>/s, achieved 95.5 % sensitivity, 100 % specificity, and 96 % to

differentiate between endometrial carcinoma and hyperplasia, the different ADC values elicited from the corresponding ADC maps were calculated and found statistical difference between the malignant and benign tumors with p-value 1 0.001 that was considered of statistical (HS) high significance.

 Table (9): Accuracy measures of cut off ADC

 value in discrimination between malignant and

 benign endometrial tumors

ADC	By Histopathology					
value (×10 <sup>-3</sup> mm <sup>2</sup> /s)	Endometrial carcinoma	Endometrial hyperplasia	Sens.	Spec.	Accur.	p-value
< 1.2	21 (93.7%)	0 (0%)				< 0.001
>= 1.2	1 (6.3%)	3 (100%)	95.5%	100%	96%	(HS)
Total	22 (100%)	3 (100%)				(115)

<u>Correlation between histological grade of</u> <u>endometrial carcinoma and the ADC value of</u> <u>each grade:</u> The mean ADC values were  $0.79 \pm 0.09 \times 10^{-3}$  mm<sup>2</sup>/s for grade 1,  $0.73 \pm 0.13 \times 10^{-3}$  mm<sup>2</sup>/s for grade 2, and  $0.75 \pm 0.10 \times 10^{-3}$  mm<sup>2</sup>/s for grade 3 endometrial carcinoma.

**Table (10):** Correlation between histological grade of endometrial carcinoma and the ADC value.

Grade of tumor	Mean
Grade 1	0.79±0.09
Grade 2	0.73±0.13
Grade 3	0.71±0.11

## **Staging of Endometrial carcinoma:**

**Table (11):** Correlation between MRI and Histopathology in FIGO staging of endometrial carcinoma.

FIGO stage	By MRI	Histopathology
Stage I A	6	5
Stage I B	3	3
Stage II	2	1
Stage III A	1	2
Stage IIIB	0	0
StageIIIC1	4	4
StageIIIC2	2	2
Stage IVA	0	1
Stage IVB	4	4
Total	22	22

FIGO staging by MRI was concordant with histopathology in 86.3% of cases. It was overestimated in 9 % and underestimated in 9 % of cases.

### DISCUSSION

of endometrial carcinoma Prognosis depends on patient's age, histological grade, depth of myometrial invasion, cervical invasion, and the presence of lymph node metastases. <sup>(1)</sup>.The histological grade of the tumor is one of the most important prognostic factors regarding overall survival of the patients <sup>(8)</sup>. MRI of the uterus represents up to now the sole imaging technique with scientific evidence of accurate pre-operative assessment of myometrial invasion Optimization of MR imaging protocols with the use of T2-weighted images, diffusion-weighted, and contrast-enhanced images improves staging and treatment planning in patients with endometrial cancer<sup>(13)</sup>. The European Society for Urogenital Imaging and the UK Royal College of Radiologists' cancer imaging guidelines also recommend MR imaging for staging of endometrial carcinoma<sup>(14)</sup>. This study was conducted at the Radiology Department at Ain Shams University Hospitals in November 2017 until April 2018.Our aim was to detect the role and sensitivity of magnetic resonance imaging in diagnosis of endometrial carcinoma, with histopathological diagnosis taken as a reference. The study included 25 females with pre-menopausal abnormal vaginal bleeding or postmenopausal bleeding. Their ages ranged from 39-78 years old. 9 patients (36%) were  $\leq 60$  years and 16 patients (64%) were > 60 years with mean age 61.6 years. In our study, 95.5% of the cases were found to have endometrioid adenocarcinoma 4.5% and have serous adenocarcinoma. Diffusion weighted magnetic resonance imaging (DW-MRI) is now part of the standard imaging protocols for accurate diagnosis of uterine malignancies. The DW images should always be evaluated together with ADC maps in order to avoid potential pitfalls in image interpretation such as T2 shine-through, water restriction in normal and non-malignant tissues and lesions with low cellularity <sup>(15)</sup>. In our study, b 0, b 500, and b 800 DW images were obtained. We used the b 800 image in our interpretation. Many studies used b value of 800, other studies used b 1000 DW image and *Beddy et al.*<sup>(15)</sup>used b value of 500.According to Andreano et al.<sup>(16)</sup>. metaanalysis this difference in b values did not seem to affect the final results. Tamai et al. <sup>(4)</sup>performed a study on 30 female patients and concluded that The ADC values of endometrial cancers of higher grade

showed tendency to decrease compared to those of lower grade. According to their results; the mean ADC value of endometrial cancer was (0.88  $\pm$ 0.16), which was significantly lower (P < 0.01) than that of normal endometrium  $(1.53 \pm 0.10)$ . The mean ADC value for each histologic grade was  $0.93 \pm 0.16$  (G1),  $0.92 \pm 0.13$  (G2), and  $0.73 \pm 0.09$ (G3). However, the diagnostic value of DWI with quantitative ADC in grading of the endometrial carcinoma has been controversial <sup>(17)</sup>. In 2011, Bharwani et al.<sup>(18)</sup>. performed a study on 23 female patients with histologically proved endometrial cancer aiming to correlate the ADC value with the histological tumor grade. The study concluded that there was considerable overlap and no statistically significant difference between tumor grades for mean ADC or minimal ADC values. In our study, our results were similar to *Tamai et al.* <sup>(4)</sup>where all cases of endometrial cancer demonstrated high signal intensity on DW images with mean ADC values for endometrial cancer equal  $0.74\pm$  $0.11 \times 10^{-3}$  mm<sup>2</sup>/s. The mean ADC value for each histologic grade was 47.6% for grade (1), 28.5% for grade (2) and 23.8% for grade (3). In which the lower the ADC value the higher the grade of the tumor.In 2011, Motoshima et al.<sup>(10)</sup>. used a DWI with a high b-value of 0 and  $1,000 \text{ sec/mm}^2$  and a reversed and a cut-off ADC values of 1.15×10<sup>-</sup> <sup>3</sup> mm<sup>2</sup>/sec for endometrial carcinoma. In our study, we applied a cut-off ADC value of  $1.2 \times 10^{-3}$  mm<sup>2</sup>/s and the sensitivity, specificity, and accuracy in differentiation between malignant and benign lesions were 95.5%,100% and 96% respectively and the mean ADC value of endometrial carcinoma was  $0.74\pm0.11$ . Our results showed that uterine cancer of higher grade tended to have lower ADC values as compared to cancer of lower grade. Post CE images were used for evaluation of the depth of myometrial invasion. They were obtained in the portal venous phase whereas the maximum tumor to myometrium contrast was achieved in the equilibrium phase (2 - 5 minutes, post injection), which was the most optimal phase of enhancement for assessment of the depth of myometrial invasion <sup>(14)</sup>. In our study, weacquired delayed post contrast T1 fat suppression enhanced images at 3 minutes post gadolinium injection. In 2012, Beddy et al.<sup>(15)</sup>. showed that contrast-enhanced images, when read together with T2-weighted images, have a diagnostic accuracy up to 98% for assessing myometrial invasion. However, there is some

controversy in the literature regarding the added value of dynamic contrast-enhanced MR imaging for overall FIGO staging: Although the majority of published studies showed an improvement in staging accuracy with dynamic contrast-enhanced MR imaging, some authors have found no benefit. In our study the sensitivity, specificity and accuracy of delayed CE-MRI in assessment of myometrial invasion were 91.6%, 100% and 93.7% respectively. The staging accuracy of diffusionweighted MR imaging was superior to that of dynamic contrast-enhanced MR imaging <sup>(15)</sup>. The overall MR accuracy of the staging of endometrial carcinoma was 81% according to (19,20). In our study, the overall staging accuracy by MRI was 86.3 % with 9 % overestimation and 9% underestimation of tumor staging.

### CONCLUSION

MR imaging is highly sensitive and specific for depicting important prognostic factors of the endometrial carcinoma as depth of myometrial invasion, cervical invasion and the presence of lymph node metastases, which is essential for accurate pre-operative staging, which helps in treatment planning and improves overall patient survival. MRI had been shown to be the best imaging modality in disease staging and treatment planning compared to endo-vaginal ultrasound and computed tomography. The purpose of this study was to evaluate the role of magnetic resonance imaging in diagnosis of endometrial carcinoma, with histopathological diagnosis taken as the reference. Our study was conducted on twenty five patients, MRI correctly diagnosed 21 patients with endometrial carcinoma correlated with post-operative histopathological diagnosis. Combining T2-weighted imaging, contrast enhanced imaging and Diffusionweighted MR imaging, improved morphologic imaging, depth of myometrial invasion and overall staging accuracy. Post Contrast Enhanced images are very depth of the useful for evaluation of the tumor.Endometrial carcinoma relatively showed weak contrast enhancement in comparison with intensely enhanced normal myometrium. Mean ADC value measurement could provide useful information for differentiation of benign and malignant endometrial lesions.Malignant tumors had significantly lower ADC values than benign lesions such as endometrial polyps and submucosal leiomyomas. Also, lower ADC values were associated with high grade endometrial tumors. The sensitivity, specificity and accuracy of ADC value in discrimination between benign and malignant endometrial lesions by using a cut-off ADC value of  $1.2 \times 10^{-3}$  mm<sup>2</sup>/s, were 95.5%, 100% and 96% respectively.

# **CONFLICTS OF INTEREST**

There are no conflicts of interest.

# REFERENCES

- 1- Agrawal G, Louis S, Sethi I, and Oto A (2012): MR of the female pelvis. Applied Radiology, 1: 2251-3012.
- 2- Manfredi R, Gui B, Maresca G, Fanfani F, and Bonomo L(2005):Endometrial cancer. Magnetic resonance imaging,30:626–636.
- **3- Jemal A, Bray F, Center M, Ferlay J, Ward E, and Forman D (2011):** Global cancer statistics. Cancer Journal for Clinicians, 61(2):69-90.
- 4- Tamai K, Koyama T, Saga T, Umeoka S, Yoshiki Mikami Y, Fujii S and Togashi K (2007): Diffusion-weighted MR imaging of uterine endometrial cancer. Journal of MRI., 26:682–687.
- 5- Ryoo UN, Choi CH, Yoon JY, Noh SK, Kang H, Kim WY, Kim BH, Kim T, Lee JMD1, Lee J, Kim B and Bae D(2007): MR Imaging in Endometrial Carcinoma as a Diagnostic Tool for the Prediction of Myometrial Invasion and Lymph Node Metastasis Cancer Research and Treatment. Official Journal of Korean Cancer Association, 39(4):165-170.
- 6- Mubarak F, Akhtar MW, Khanda G, and Husen YA (2009):Staging of endometrial carcinoma by Magnetic Resonance Imaging: Correlation with surgery and histopathology.Journal of Pakistan medical,59:622-625.
- 7- Savelli L, Ceccarini M, Ludovisi M, Fruscella E, De Iaco PA, Salizzoni E, Mabrouk M, Manfredi R, Testa AC,and Ferrandina G(2008): Preoperative local staging of endometrial cancer: transvaginal sonography vs. magnetic resonance imaging Ultrasound .Obstetrics and gynecology journal, 31,560-566.

- 8- Creasman WT (2017): Endometrial Carcinoma. https://emedicine. medscape. com/article/ 254083-overview# showal.
- 9- Levy A, Medjhoul A, Caramella C, Zareski E, Berges O, Chargai C, Boulet B et al. (2011): Interest of diffusion weighted echo-planar MR imaging and apparent diffusion coefficient mapping in gynecological malignancies a review. Journal of Magnetic Resonance Imaging, 33(5):1020-27.
- **10- Motoshima S, Irie H, and Kudo S (2011):** Diffusion-weighted MR imaging in gynecologic cancersJ. Gynecol Oncol., 22(4): 275-287.
- 11- Frei KA, and Kinkel K (2001): Role ofmagnetic resonance imaging. Women's MR., 13:850–855.
- 12- Freeman SJ, Aly AM, Kataoka MY, Addley HC, Reinhold C and Sala E (2012): The Revised FIGO Staging System for Uterine Malignancies: Implications for MR Imaging. RadioGraphics, 32 (6): 1805-1827.
- 13- Rauch GM, Kaur H, Choi H, Ernst RD, Klopp AH, Boonsirikamchai P, Westin SN, Marcal L (2014): Optimization of MR Imaging for Pretreatment Evaluation of Patients with Endometrial and Cervical Cancer. Radio Graphics, 34:1082–1098.
- 14- Sala E, Rockall A, Rahel A, and Huch K(2011): Advances in magnetic resonance imaging of endometrial cancer. European Radiology, 21 (3) 468–473.
- 15- Sala E, Rockall AG, Freeman SJ, Mitchell DG and Reinhold C (2013): The Added Role of MR Imaging in Treatment Stratification of Patients with Gynecologic Malignancies: What the Radiologist Needs to Know. Radiology, 266: 717-729.
- 16- Beddy P, Moyle P, Kataoka M et al. (2012): Evaluation of depth of myometrial invasion and overall staging in endometrial cancer: comparison of diffusion-weighted and dynamic contrastenhanced MR imaging. Radiology, 262(2):530-537.

- 17- Andreano A, Rechichi G, Rebora P, Sironi S, Valsecchi M G, Galimberti S (2014): MR diffusion imaging for preoperative staging of myometrial invasion in patients with endometrial cancer: a systematic review and metaanalysis. European Radiology, 24(6): 1327–1338.
- **18- Nakamura H, Murakami R, Sugahara T** *et al.* **(2007):** Malignant supratentorial astrocytoma treated with postoperative radiation therapy: prognostic value of pretreatment quantitative diffusion-weighted MR imaging. Radiology, 243:493.
- 19- Bharwani N, Miquel ME, Sahdev A, Behera MA, Gest TR *et al.* (2011): Diffusion weighted imaging in the assessment of tumour grade in endometrial cancer. The British journal of radiology, 84 (1007):997-1004.
- 20- Shin K, Park BK, Kim CK, Bae DS, Song SY and Kim B (2011): MR staging accuracy for endometrial cancer based on the new FIGO stage. Acta Radiol.,5 2(7):818-24.