

Bull. of Egyp. Soc. Physiol. Sci.

(Official Journal of Egyptian Society for Physiological Sciences) (pISSN: 1110-0842; eISSN: 2356-9514)



Mediating the cardiovascular and renal effects of hyperhomocysteinemia in rats: Role of angiotensin Π type I receptor

Karima El-Sayed Ismail Ahmed¹, Salah Eldin Kassab², Angie Mohamed Amin¹, Noha Mohesn Abogresha¹

> ¹Physiology Department, Suez Canal University, Ismailia, 41522, Egypt. ²Department of Basic Sciences, College of Medicine, Qatar University, Qatar

Abstract

Received: 4 Dec. 2018 Accepted: 22 Feb 2019 Available online: 27 April 2019

Keywords

- Hyperhomocysteinemia
- Valsartan
- Methionine

Hyperhomocysteinemia is usually associated with cardiovascular and renal disorders. Hyperhomocysteinemia is proved to be a cause of cell cytotoxicity, lipid peroxidation, platelet aggregation, increased activation of the coagulation system and stimulation of vascular smooth muscle cell proliferation. Aim: To identify whether the pathological changes on cardiovascular and renal systems induced by hyperhomocysteinemia could be mediated through the activation of angiotensin II type 1 receptors (AT1R) in rats.Methods: Animals were randomized into 3 groups. Each group contained 5 rats. Hyperhomocysteinemia was induced by methionine delivered in drinking water in a concentration of 1.5 g/kg/day per rat based on average water intake for 12 weeks in group II and group III. Valsartan was administered orally in drinking water at a concentration to deliver 30 mg/kg/day per rat in group III. Withdrawal of blood samples for chemical and spectral assay of antioxidant markers was done .Animals were sacrificed, heart, kidney and blood vessels were processed for histopathology .Results: There was a significant improvement in the serum levels of blood urea nitrogen in methionine-valsartan-treated group (GIII) rather than methionine-induction group (GII). In addition, there was marked improvement in methionine-valsartan treated group (GII) than in methionine-induction group (GII) regarding interstitial edema, focal degeneration of myocytes and congestion. When comparing vacuolar degeneration of the medial layer, focal endothelial injury and wall thickness, we found marked improvement in methionine-valsartan-treated group (GIII) than in methionine-induction group (GII).Conclusion: Blocking Ang II AT1- receptors by valsartan reduces cardiovascular and renal changes in rats with hyperhomocysteinemia.

Corresponding author: Dr.Noha Abogresha ,Physiology Department, Suez Canal University, Ismailia, 41111, Egypt. E-mail: hunyajana_hazem@yahoo.com. Phone number: +201023201534.

INTRODUCTION

Homocysteine is a homologue of the amino acid cysteine. It can be converted into cysteine or recycled into methionine with the aid of certain Bvitamins(1). Hyperhomocysteinemia is an independent risk factor for cardiovascular diseases such as arteriosclerosis, coronary arteries and cerebrovascular disorders (2,3,4,5).

Hyperhomocystienemia is a risk factor for vascular disease mostly in patients with chronic renal insufficiency and end-stage renal disease. In endstage renal disease, median levels of homocysteine are markedly elevated which is a risk factor for vascular disease in both normal individuals and those with renal disease (6).

Hyperhomocystienemia activates the reninangiotensin system (RAS) which plays an important role in elevation of arterial blood pressure. Angiotensin II type-1 receptor (AT1R) activation is also involved in vascular and cardiac cardiac remodeling, endothelial hypertrophy, dysfunction and processes leading to atherothrombosis (7, 8, 9).Therefore, valsartan, which is a selective AT1- receptor antagonist, has been used to prevent vascular and models cardiac hypertrophy in of hyperhomocyctienemia (10).

Animal studies examining the association between hyperhomocysteinemia and the RAS activation in the pathogenesis of ventricular hypertrophy suggest that vasomotor responsiveness of isolated vascular smooth muscle cells or carotid rings to angiotensin II is enhanced in the presence of high serum levels of homocystiene (11). In addition, Ang II promotes the stiffness and collagen deposition of small arteries in mice with mild hyperhomocysteinemia (12).

So, the aim of this work was to determine the Pathophysiological changes on cardiovascular and renal systems induced by hyperhomocysteinemia through studying functional, biochemical and histopathological cardiac and renal changes. Also, clarifying the role of angiotensin II type 1 receptors (AT1R) inmediating these changes .

Materials:

Animals:

All experimental protocols were approved by the Research Ethics Committee at the Faculty of Medicine, Suez Canal University. All efforts were made to minimize animal suffering and to reduce the number of animals used. Sixty adult male Albino rats weighing average of 200-250gm, 8 month old, were used in this study. Animals were purchased from the Ophthalmology Research Institute in Giza. Animals were housed in the Physiology department, Faculty of Medicine, Suez Canal University in spacious plastic cages at controlled room temperature and were kept with free access to standard rat chow diet and tap water. The rats were left for acclimatization for one week before the start of the study.

Study groups: Rats were randomly divided into 3 groups each containing 20 rats.Group (I) Normal group; received normal saline for 12 weeks.Group (II): Methionine group; concentration of methionine in water was adjusted to deliver 1.5 g/kg/day per rat based on average water intake for 12 weeks (13).Group (III): Methionine and valsartan group; concentration of methionine in

water was adjusted to deliver 1.5 g/kg/day per rat based on average water intake for 12 weeks.Valsartanwas administered orally in drinking water at a concentration to deliver 30 mg/kg/day per rat (14).

Methods

1-Spectrophotometric assay of antioxidant markers:at the end of the experiment, superoxide dismutase (SOD), lipid peroxide, Malondialdehyde (MDA), reduced glutathionewere measured in serum, heart, kidney and blood vessels

2- Kidney function test: serum creatinine and blood urea nitrogen levels were measured at the end of the experiment.

3-Assessment of cardiac parameters:

Arterial blood pressure and heart rate were measured in rats using BIOPAC system weekly.

4-Histopathological assessment:

Rats were sacrificed under general anesthesia, Right kidney, heart, aorta, left common carotid artery and the normal arteries were collected, fixed in 10% neutral buffered formalin and embedded in paraffin. Each paraffin block was cut into 5 μ m sections and stained with Hematoxylin and Eosin (H&E).

- Kidney histopathology: Evaluation of renal glomerular and tubular damage was scored according to the method of *Uehara et al.* (1994). The scoring system for the degree of renal tubular damage was as follows: 0, no lesion, 1 + very mild focal dilatation, 2+ large number of dilated tubules with widening of the interstitium, 3+, fairly extensive dilatation of tubules with cystic formation and/or protein cast and widening

of the interstitium, and 4+, complete atrophy of the tubules. Each animal was given a score (0 to 4+). Individual scores were then averaged for each group as previously described *Uehera et al.* (1994). Scoring system for evaluation of glomerular damage was from 0 to 4+ as follows:0 no sclerosis; (1+) 1-25% mesangial expansion and sclerosing glomerulus; (2+) 25-50% mesangial expansion and sclerosing glomerulus; (3+) 50-75% mesangial expansion and sclerosing glomerulus; (4+) 75-100% mesangial expansion and sclerosing glomerulus.

- Heart and blood vessels histopathology:

Interstitial edema, focal degeneration and congestion of cardiac myocytes were inspected by blind pathologist for histopathological changes. The luminal, neointimal, and adventitial areas were also assessed.

4- Quantitative assessment of collagen type 1 and AT1R by ELISA

Freshly isolated blood vessels, heart and kidney were homogenized in 1 mL sterile phosphate buffered saline (PBS; Sigma-Aldrich Ltd, cat. No. P7059) pH 7.4.(15).Resultant supernatants of the blood vessels, heart and kidneys were used for quantitative assessment of collagen type 1 and AT1R in rats using ELISA kits.(16).

Statistical analysis:

One-way analysis of variance test was used to test the differences between the study groups followed byBonferroni test as a post-hoc.P < 0.05 was considered significant.

Results:

1-Arterial blood pressure and heart rate in conscious rats: Systolic and diastolic blood pressure means were significantly higher in methionine group when compared either to control or valsartan group. Valsartan group blood pressure values showed no difference when compared to normal values. Heart rate is significantly higher in GII when compared with GI and GIII.(Shown in table 1).

2-Blood Chemistry: After 12 weeks of methionine induction, BUN level showed a significant increase when compared to normal group. Valsartan treated group showed significant improvement when compared to GII and GI. (Shown in table 2).

3-Spectrophotometric assay of oxidative stress markers in serum:

MDA levels showed significant increase in methionine group while SOD and reduced glutathione means showed significant increase in valsartan treated group (shown in table 3).

Table	(1):	Blood	pressure	and	heart rate.
-------	------	-------	----------	-----	-------------

4-Spectrophotometric assay of oxidative stress markers in tissues:

-Kidney: Only MDA means showed significant increase in methionine group when compared to normal and valsartan groups. (Shown in table 3)

-Heart: heart MDA values weresignificantly higher in GII than in GI and GIII while means of reduced glutathione weresignificantly lower in GII than in GI and GIII.(Shown in table 3)

- **blood vessels:** MDAvaluesweresignificantly higher in GII than in GI and GIII. The blood vessels reduced glutathione weresignificantly higher in GIII than in GI and GII. (Shown in table 3)

4-Quantitative assessment of collagen type 1 in kidney, heart and blood vessels:

Collagen type 1 in kidney, heart and blood vessels showed a significant increase after 12 weeks of methionine induction. Valsartan treatment group showed significant decrease in collagen type I means when compared to methionine group.(Shown in fig. 1).

DIC	(1). Dioou pressure and	neart rate.		
		Systolic blood	Diastolic blood	Heart rate (beats/
	Groups	pressure (mm/Hg)	pressure (mm/Hg)	minute)
	GI	119±1.45	75.6±1.24	168±2.51
	GII	198±4.53*	126±3.09*	367±13.30*
	GIII	116±2.41	84.8±2.30	190±16.40
	P value	0.000*	0.000*	0.000*

There is homogeneity of the experimental groups. Results are expressed as mean \pm SEM and analyzed using one way ANOVA followed by post-hoc Bonferroni multiple comparison test. * $P \le 0.05$ compared to normal group. ${}^{\Delta}P \le 0.05$ compared to valsartan- treated group. Table (2) :Kidney function tests.

Groups	Serum creatinine (U/ml)	Blood urea nitrogen (U/ml)
GI	$3.32 \pm .048$	29.2 ±1.42
GII	3.46± .037	103.3 ±13.09*
GIII	3.36±.029	33.20 ±2.15
P value	0.076	0.000*

There is homogeneity of the experimental groups. Results are expressed as mean \pm SEM and analyzed using one way ANOVA followed by post-hoc Bonferroni multiple comparison test. * $P \le 0.05$ compared to normal group. ${}^{A}P \le 0.05$ compared to valsartan- treated group

Oxidative stress	SOD MDA					Reduced glutathione						
markers	Serum (nmol/ml)	Kidney (nmol/g)	Heart (nmol/g)	Vessels (nmol/g)	Serum nmol/ml	Kidney nmol/g	Heart nmol/g	vessels nmol/g	Serum (nmol/ml)	kidney (nmol/g)	Heart (nmol/g)	vessels (nmol/g)
GI	.804 ±.032	.946 ±.350	.853 ±.049	.821 ±.046	.134 ±.052	.124 ±.008	.118 ±.018	.118 ±.008	.018 ±.006	.060 ±.116	.047 ±.006	.174 ±.016
GII	.836 ±.039	.810 ±.250	.840 ±.041	.810 ±.043	.296 ±.144*	.389± .113*	.350± .140*	.165± .019*	.008±.004	.039± .014	.007 ±.003*	.155± .033
GIII	.956±.153 π	.928± .242	.861 ±.037	.831 ±.035	.189 ±.064	.126 ±.007	.124 ±.017	.124 ±.010	$.033 \pm .017^{\pi}$.071± .007	.085± .025	.330 ±.093 ^π
P value	0.001*	0.314	0.727	0.159	0.001*	0.000*	0.000*	0.000*	0.000*	0.152	0.000*	* 0.000

Table (3) :Spectrophotometric assay of oxidative stress markers in serum and tissues.

There is homogeneity of the experimental groups. Results are expressed as mean \pm SEM and analyzed using one way ANOVA followed by post-hoc Bonferroni multiple comparison test. * $P \le 0.05$ compared to normal group. $\pi P \le 0.05$ compared to methionine group.

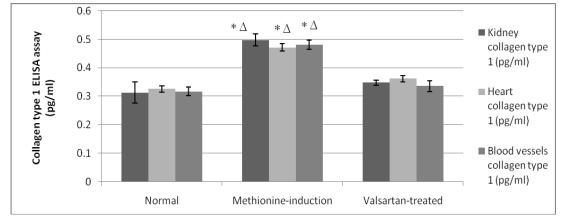

Fig. (1): Collagen type 1 (in kidney, heart and blood vessels). There is homogeneity of the experimental groups. Results are expressed as mean \pm SEM and analyzed using one way ANOVA followed by post-hoc Bonferroni multiple comparison test. * $P \leq 0.05$ compared to normal group. ${}^{\Delta}P \leq 0.05$ compared to valsartan-treated group.

5-Quantitative assessment of AT1R in kidney, heart and blood vessel

AT1R in kidney and blood vessels showed a significant decrease after 12 weeks of methionine induction. Significant high levels of AT1R in Valsartan group when compared to methionine group. (shown in fig.2).

6-Histopathology

Kidney tubular, glomerular and congestion score showed significant difference among the three groups.GIII (treated with valsartan) has significant amelioration and preservation of tubular and glomerular architecture when compared to GII (methionine group). Congestion score showed significant decrease inGIII when compared to GII. (Table 4-A) (Figure 3A-C).

Heart interstitial edema, focal degeneration of myocytes and congestion showed significant amelioration in GIII when compared to GII. GII cellular changes score showed significant increase when compared to GI scores of normal architecture.(Table 4-B) (Figure 4A-C)

Only focal endothelial injury scores have significant increase in GII. Vacuolar degeneration of media layer and wall thickness score showed no significant changes. (Table 4-C) (Figure 5A-C). A

B

С

Table4: comparison between all groups according to morphological change inkidney(4- A), heart 4-B), blood vessels(4- c). There is homogeneity of the groups.

Kidney morp	hological changes	GI	GII	GIII	P valu		
	Preserved architecture, no changes	100%	0%	25%			
	Preserved architecture, mild focal dilatation	0%	0%	75%			
Tubular	large number of dilated tubules with widening of the interstitium	0%	85%	0%	0.043		
score	extensive dilatation of tubules with cystic formation and/or protein cast and widening of the interstitium	¹ 0%	15%	0 %			
	complete atrophy of the tubules	0%	0%	0 %			
Glomerular score	No mesangial expansion and no sclerosing glomerulus	100%	0%	50%			
	1-25% mesangial expansion and sclerosing glomerulus	0%	0%	50%	0.025		
	25-50% mesangial expansion and sclerosing glomerulus	- 0%	30%	0%	_		
	75% mesangial expansion and sclerosing glomerulus		70%	0%			
	No Congestion	100%	0%	80%			
Congestion	Mild Congestion	0%	0%	20%	0.055		
congestion	Moderate Congestion	0%	28%	0%	0.055		
	Sever Congestion	0%	72%	0%			
Heart morph	ological changes	GI	GII	GIII	P value		
interstitial	Preserved architecture, no changes	100%	0%	50%	1		
edema	mild interstitial edema	0%	25%	30%	-		
	Moderate interstitial edema	0%	25%	20%	0.072		
	Marked interstitial edema	0%	50%	0 %			
	No focal degeneration of myocytes	100%	0%	70%			
focal	Mild focal degeneration of myocytes	0%	50%	30%	0.001*		
degeneration	Moderate focal degeneration of myocytes	0%	50%	0%	0.001		
of myocytes	Sever focal degeneration of myocytes	0%	0%	0%			
	No Congestion	100%	0%	100%			
	Mild Congestion	0%	75%	0%			
Congestion	Moderate Congestion	0%	25%	0%	0.210		
	Sever Congestion	0%	0%	0%			
	Sever Congestion	070	070	0 70			
Morphologica	l changes	GI	GII	GIII	P valu		
Vacuolar	Preserved architecture, no changes	100%	0%	75%	0.072		
degeneration	mild vacuolar degeneration of medial layer	0%	25%	20%			
of medial	Moderate vacuolar degeneration of medial layer	0%	25%	5%			
ayer	Marked vacuolar degeneration of medial layer	0%	50%	0 %			
Focal endothelial injury	No focal endothelial injury	100%	0%	70%			
	Mild focal endothelial injury	0%	0%	30%	0.001*		
	Moderate focal endothelial injury	0%	50%	0%			
	Sever focal endothelial injury						
iiijui y			0.0/	100%	<u>ó</u>		
injury	average wall thickness	100%	0%	100%			
Wall	average wall thickness Mild increase in wall thickness	100% 0%	25%	0%	0.010		
					0.210		

Results are analyzed using one way ANOVA followed by post-hoc Bonferroni multiple comparison test.

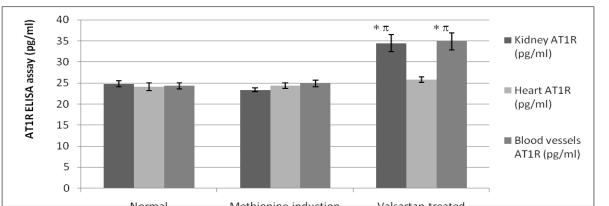

Fig. (2):AT1R (in kidney, heart and blood vessels). There is homogeneity of the experimental groups. Results are expressed as mean \pm SEM and analyzed using one way ANOVA followed by post-hoc Bonferroni multiple comparison test. * $P \leq 0.05$ compared to normal group. $\pi P \leq 0.05$ compared to methionine- induction group.

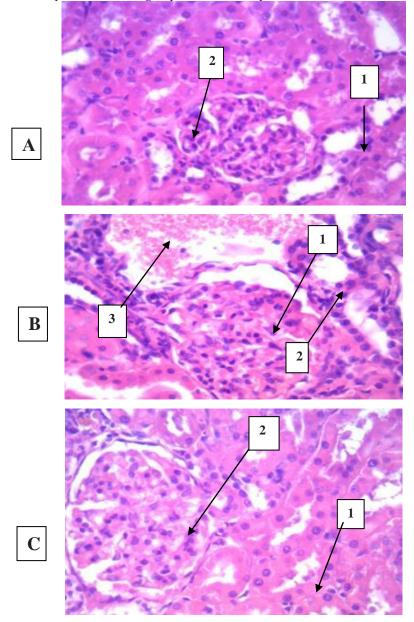

Fig. (3):(A)Section from kidney tissue of GI showing normal kidney tissue; preserved architecture, No tubular changes (2), No mesangial expansion and no sclerosing glomerulus (1) and no congestion (H&E X400). (B) Section from kidney tissue of GII showing large number of dilated tubules with widening of the

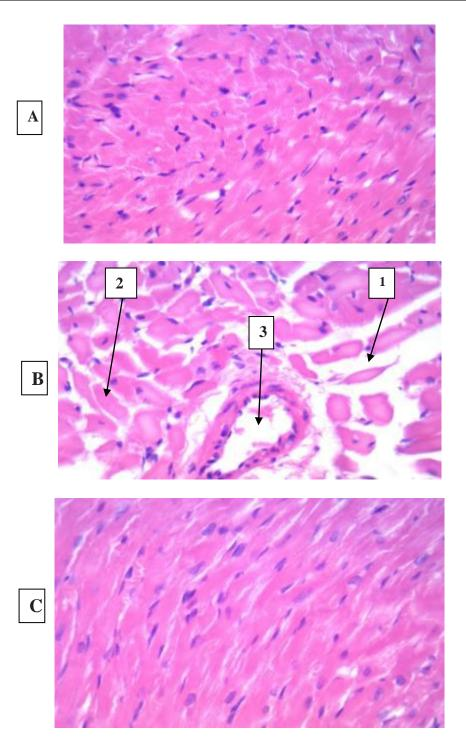

Fig. (4):(*A*): Section from heart tissue of GI showing normal heart tissue; preserved architecture, No interstitial edema, no focal degeneration of myocytes and no congestion. (B): Section from heart tissue of GII showing marked interstitial edema (1), moderate focal degeneration of myocytes (2) and mild congestion (3). (C): Section from heart tissue of GI showing normal heart tissue; preserved architecture, No interstitial edema, no focal degeneration of myocytes and no congestion.

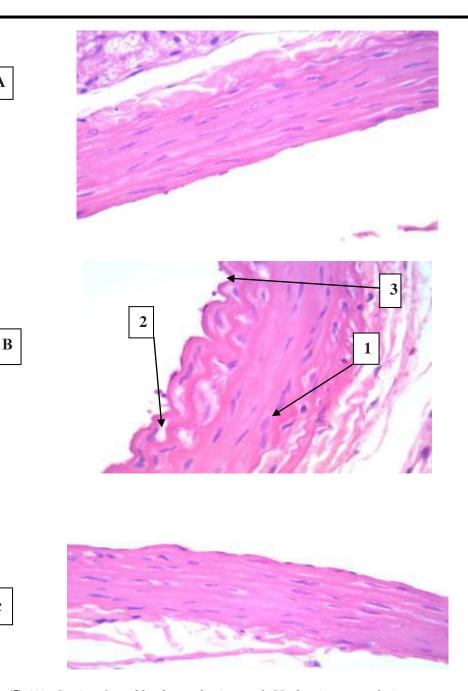

Fig.(5):(*A*): Section from blood vessels tissue of GI showing normal tissue; preserved architecture, no vacuolar degeneration of medial layer, no focal endothelial injury and average wall thickness.(B): Section from blood vessels tissue of GII showing marked vacuolar degeneration of medial layer (1), moderate focal endothelial injury (2) and moderate increase in wall thickness (3). (C): Section from blood vessels tissue of GII showing normal tissue; preserved architecture, no vacuolar degeneration of medial layer, No focal endothelial injury and average wall thickness.

Discussion

С

In this study, serum homocysteine level was increased in both methionine- induced group (GII) and methionine-valsartan-treated group (GIII) after12 weeks of methionine induction as well as valsartan treated group(GIII). Methionine induction for 12 weeks was associated with a significant increase in arterial pressure, ECG changes, increased collagen type 1 deposition and oxidative stress response in methionine- induction non- treated rats (GII).

On the other hand, all these pathological changes were significantly attenuated in methioninevalsartan treated rats (GIII). We use this model of hyperhomocysteinemia because there is а significant correlation between hyperhomocysteinemia and cardiovascular disease and its complications as heart attacks and strokes (17).Our results similar are toprevious studies(18,19,20, 14 and 21) which reported that activation of angiotensin system is one of the mechanisms involved in homocysteine-mediated hypertension. However, other reported mechanisms indicated that homocysteine can promote hypertension by both nitrative and oxidative stress(14). Previous studies demonstrated thathomocysteine plays a role in the pathogenesis of essential hypertension mediated by arteriolar constriction, renal dysfunction and increased sodium reabsorption, and increases arterial stiffness(22).

We also found that heart rate decreased in methionine-valsartan treated group (GIII) more than in methionine-induction group (GII). This result is concordant with other studies reporting that elevated plasma homocysteine level was associated with an increase in heart rate due to increased arterial stiffness which leads to hypertension and increased heart rate(23).

Elevation of serum SOD level in methioninevalsartan-treated group (GIII) means that there is a powerful anti-inflammatory activity done by SOD in this group due to treatment with valsartan. This effect decreases the oxidative stress done by homocysteineby blocking angiotensin II receptors on which homocysteineact and causes its pathology(24). Our results are comparable to a study which reported that SOD is a highly effective experimental treatment of chronic inflammation and treatment with SOD decreases reactive oxygen species generation, oxidative stress. inhibits endothelial cell activation, reduces free radical damage and fibrosis(25).

We also measured serum malondialdehyde (MDA) as another oxidative stress marker which was significantly higher in methionine-induction group (GII) than in methionine- valsartan-treated group (GIII) and normal group (GI). Measurement of malondialdehyde is widely used as an indicator of lipid peroxidation that has been associated with a wide variety of chronic diseases in both humans and animal models (26).

Decreased MDA serum level in methioninevalsartan treated group (GIII) may be explained that valsartan is a selective angiotensin II type 1 receptor antagonism thus decreasing the action of homocysteine on these receptors leading to increasing its oxidative stress action. This is consistent with another study which demonstrated a positive correlation between elevated plasma homocysteine level and lipid peroxidation mediated by MDA (27).

By measuring reduced serum glutathione as another oxidative stress marker, we found that it was significantly higher in methionine- valsartantreated group (GII) than in methionine-induction group (GI) and normal group (GI). It was found also by another study that the elevated level of homocysteine results in a decrease in the activity of cellular glutathione reduced which is an intracellular antioxidant enzyme that reduces hydrogen peroxide and lipid peroxides(28). On the other hand, MDA was significantly higher in methionine-induction group (GII) than in methionine-valsartan-treated group (GIII) and normal group (GI) in all tissues (kidney, heart and blood vessels). It was explained previously by another studythat there is a positive correlation between elevated plasma homocysteine level and lipid peroxidation mediated by MDA, which may suggest the role of homocysteine in the release of reactive oxygen species and mediation of oxidative stress(29).

In current study regarding quantitative assessment of collagen type 1 deposition in cardiovascular and renal systems we found that the collagen type 1 deposition in heart, kidney and blood vessels were significantly higher in methionine-induction group (GII) rather than in methionine-valsartan-treated group(GIII). Our results agreed with another studystating that homocysteinehas growth promoting and collagen production-stimulating effects on vascular smooth musclecausing endothelial and structural vascular (*30*).

Marson et al. (2015) suggested that activation of Ang II, through AT1-receptors, appears to play a role in collagen deposition in cardiovascular system in hyperhomocysteinemic rats(31). However, an alternative explanation reported by *Undas et al.* (2017)who stated that the blunted blood pressure elevation observed in methioninevalsartan-treated group (GIII) is responsible for the attenuation of collagen type 1 deposition(32).

Regarding quantitative assessment of AT1R expression in cardiovascular and renal systems we found that the AT1R expression in kidney and blood vessels was significantly higher in valsartan-treated group (GIII) than in methionine –induction

group (GII). *Jardine et al. (2012)* data reported that angiotensin II type 1 receptor (AT1R) blockade was associated with AngII type 1 receptor (AT1R) up-regulation and activation(*33*).

In the current study there was no significant difference in serum creatinine level between study groups. It is found that there was a significant improvement in the serum levels of blood urea nitrogen in methionine-valsartan-treated group (GIII) rather than methionine-induction group (GII). Vyssoulis et al. (2011)reported that there is an independent relationship between homocysteine and elevated BUN. Since BUN is excreted by filtration, glomerular which interpret the relationship between hypertension and BUN(34).Kolluru et al. (2013) andCheug et al. (2015)reported that hyperhomocyctienemia is strongly associated with elevation of serum BUN in methionine-treated rats (GII)(35,36).

Boset al. (2013), used *Uehera*scoring system for assessment of renal tissue damage. The histopathological results showed that renal tissue recovery from damage was much better in GIII, which was treated with valsartan(*37*).

Histopathological assessment of the extent of myocardial injury found marked improvement in methionine-valsartan-treated group (GIII) than in methionine-induction group (GII) regarding interstitial edema, focal degeneration of myocytes and congestion. Our results are Consistent with the results of Joseph et al. (2013), Cheng et al. (2016), who reported that AT1-receptor antagonism significantly reduced the myocardial injury, congestion and collagen content in hyperhomocysteinemic rats(38,39).

169

Conclusion: In conclusion, the present study demonstrates that hyperhomocysteinemia causes hypertension, ECG changes, renal and cardiovascular changes. All these changes were significantly attenuated by blocking Angiotensin II AT1- receptors.

References:

- Martí-Carvajal, and Solà, I; Lathyris, D (2015): "Homocysteine-lowering interventions for preventing cardiovascular events"
- 2. Jager, A; Kostense, PJ; Nijpels, G; Dekker, JM; Heine, RJ; Bouter, LM; Donker and AJ: Stehouwer, CD (2011): "Serum homocysteine levels are associated with the development of (micro)albuminuria: the Hoorn study.". Arteriosclerosis, thrombosis, and vascular biology 21 (1): 74–81. Doi: 10.1161/01.ATV.21.1.74.
- Champe, PC and Harvey, RA (2008): Cerebrovascular stiffness in hypertensive patients, especially elderly males. NaturecomSci Rep; 4:5663.
- Boers GH (2014): Mild hyperhomocysteinemia is an independent risk factor of arterial vascular disease. SeminThrombHemost 26(3):291–5.
- Sanchez-Margalet, M. Valle, F.J. Ruz, F. Gascon, J. Mateo and R.Goberna (2012): Elevated plasma total homocysteine levels in hyperinsulinemic obese subjects, J. Nutr. Biochem. 13 -75-79.
- 6. Van Guldener C and Stehouwer CD (2015): Hyperhomocysteinemia, vascularpathology,

and endothelial dysfunction. SeminThrombHemost 26(3):281–9.

- Kaschina E, Unger T, Ikegaya N, Yanagisawa C and Kumagai H (2013): Angiotensin AT1/AT2 receptors: regulation, signalling and function. Blood Press; 12:70-88.
- Kassab, S.; Garadah, T.; Abu-Hijleh, M.; Golbahar, J.; Senok, S.; Wazir and J.; Gumaa, K (2006): The angiotensin type 1 receptor antagonist valsartan attenuates pathological ventricular hypertrophy induced by hyperhomocysteinemia in rats. J. Renin Angiotensin Aldosterone Syst. 7, 206–211.
- Dahlof B (2015): Left ventricular hypertrophy and angiotensin II antagonists. Am J Hypertens 14:174-82.
- Kaschina E and Unger T (2013): Angiotensin AT1/AT2 receptors: antioxidant protection and the role of homocysteine, Basic Res. Cardiol. 95 -65–71.
- 11. Bonaventura D, Tirapelli CR, Haddad R, Hoehr NF Eberlin MN and de Oliveira AM (2014): Chronic methionine load-induced hyperhomocysteinemia enhances rat carotid responsiveness for angiotensin II. Pharmacology; 70:91-9.
- Mujumdar VS, Hayden MR and Tyagi SC (2012): Homocysteineandcardiovascular disease. Annu Rev Med 49:31–62. Regulation signalling and function. Blood Press 12:70-88.
- Sen U, Sathnur PB, Kundu S, Givvimani S, Coley DM, Mishra PK, Qipshidze N, Tyagi N, Metreveli N and Tyagi SC (2012):

Increased endogenous H2S generation by CBS, CSE, and 3MST gene therapy improves ex vivo renovascular relaxation in hyperhomocysteinemia. American Journal of Physiology-Cell Physiology; 303:C41–C51.

- 14. Loscalzo J, Nijpels G; Dekker, JM; Heineand Handy DE (2015): Epigenetic modifications: basic mechanisms and role in cardiovascular disease (Grover Conference Series). PulmCirc; 4(2):169–74.
- 15. Uehara Y, Takada S, Hnrwa N, Kawabata Y, Ohshnna N, Numabe A, Ishnmtsu T, Goco A, Yagl S and Omata M (1994): Vasoconstrictors and renal protection Induced by Bl-selective adreno-rceptor antagonist Bisoprolol J Cardiovas- Pharmacol,23 897-90.
- 16. Miller A, Mujumdar V and Palmer L (2002): Reversal of endocardial endothelial dysfunction by folic acid in homocysteinemic hypertensive N-homocysteinylation in mice. FASEB J; 23:1721–7.
- 17. Faeh D, Chiolero A, Paccaud F (2013): Homocysteine as a risk factor for cardiovascular disease: should we (still) worry about it? Swiss Med Wkly; 136:745–56.
- Van de Laar IM, Oldenburg RA and Pals G (2011): Mutations in SMAD3 cause a syndromic form of aortic aneurysms and dissections with early-onset osteoarthritis. Nat Genet; 43:121–126.
- Bondi CD, Manickam N, Lee DY, Block K, Gorin Y, Abboud HE and Barnes JL (2010): NAD (P) H oxidase mediates TGFbeta1-induced activation of kidney myofibroblasts. J Am SocNephrol; 21:93–102.

- Mangge H, Becker K, Fuchs D and Gostner JM (2013): Antioxidants, inflammation and cardiovascular disease. World J Cardiol; 6(6):462–77.
- 21. Suzuki K, Olah G, Modis K, Coletta C, Kulp G, Gero D, Szoleczky P, Chang TJ, Zhou ZM, Wu LY, Wang R. Papapetropoulos A and Szabo C (2011): Hydrogen sulfide replacement therapy protects the vascular endothelium in hyperglycemia by preserving mitochondrial function. Proceedings of the National Academy of Sciences of the United States of America; 108:13829-13834.
- 22. Hayyan GG, Schiavoni M, Francia P, Bachschmid M, Martin-Padura I, Hersberger M, Tanner FC, Pelicci P, Volpe M, Anversa P, Luscher TF and Cosentino F (2016): Genetic deletion of p66(Shc) adaptor protein prevents hyperglycemia-induced endothelial dysfunction and oxidative stress. ProcNatlAcadSci U S A; 104:5217–22.
- 23. Buddi MR, Miljkovic JL, Nauser T, Royzen M, Klos K, Shubina T, Koppenol WH, Lippard SJ and Ivanovic-Burmazovic I (2012): Chemical Characterization of the Smallest S-Nitrosothiol, HSNO; Cellular Cross-talk of H2S and S-Nitrosothiols. J Am ChemSoc; 134:12016–12027.
- 24. Nair AP, Nemirovsky D, Kim M, Geer EB, Farkouh ME, Winston J, Halperin JL and Robbins MJ (2015): Elevated homocysteine levels in patients with end-stage renal disease. Mt Sinai J Med; 72:365–73.

- 25. Paneni F, Capretti G, Costantino S, Chiandotto S, Akhmedov A, Di Stasio E, Rocca B, Luscher TF, Volpe M and Cosentino F (2013): The lifespan determinant p66shc drives obesity-induced oxidative stress, mitochondrial dysfunction and vascular inflammation. European Heart Journal; 34:159–159.
- 26. Nagase H, Visse R and Murphy G, Nair AP, Nemirovsky D, Kim M, Geer EB, Farkouh ME, Winston J, Halperin JL and Robbins MJ (2015): Elevated homocysteine levels in patients with end-stage renal disease. Mt Sinai J Med; 72:365–73.
- 27. Sasamura H, Hein L, Saruta T and Pratt RE (2011): Evidence for internalization of both type 1 angiotensin receptors subtypes (AT1a, AT1b) by a protein kinase C independent mechanism. Hypertens Res; 20:295–300.
- 28. Topal G, Brunet A, Millanvoye E, Boucher JL, Rendu F, Devynck MA and David-Dufilho M (2014):Homocysteine induces oxidative, stress by uncoupling of NO synthase activity through reduction of tetrahydrobiopterin. Free Radical Biology and Medicine; 36:1532–1541.Transplant; 22:1685–9.
- 29. Pang X, Liu J, Zhao J, Mao J, Zhang X and Feng L (2014): Homocysteine induces the expression of C - reactive protein via NMDAr-ROS-MAPK-NF-κBsignalpathway in rat vascular smooth muscle cells. Atherosclerosis; 236:73–81.

- 30. King AL, Polhemus DJ, Bhushan S, Otsuka H, Kondo K, Nicholson CK, Bradley JM, Islam KN, Calvert JW, Tao YX, Dugas TR, Kelley EE, Elrod JW, Huang PL, Wang R and Lefer DJ (2014): Hydrogen sulfide cytoprotective signaling is endothelial nitric oxide synthase-nitric oxide dependent. ProcNatlAcadSci U S A; 111:3182–7.
- 31. Marson A, Rock MJ, Cain SA, Freeman LJ, Morgan A, Mellody K, Shuttleworth CA, Baldock C and Kielty CM (2015):Homotypic fibrillin-1 interactions in microfibril assembly. J BiolChem; 280:5013–21.
- 32. Undas A, Kolarz M, Kopec G, Glowacki R, Placzkiewicz-Jankowska E and Tracz W (2017): Matrix metalloproteinases in kidney homeostasis and diseases. American Journal of Physiology-Renal Physiology; 302:F1351– F1361.
- 33. Jardine O, Yanez-Mo M, Serrador JM, Montoya MC, Vicente-Manzanares M, Tejedor R, Furthmayr H and Sanchez-Madrid F (2012): Dynamic interaction of VCAM-1 and ICAM-1 with moesin and ezrin in a novel endothelial docking structure for adherent leukocytes. J Cell Biol; 157:1233–45.
- 34. Vyssoulis E, Vermes E, Ducharme A, Bourassa MG, Lessard M, White M and Tardif J-C (2011):Enalapril reduces the incidence of diabetes in patients with chronic heart failure: insight from the Studies Of Left Ventricular Dysfunction (SOLVD). Circulation; 107:1291-96.

- 35. Kolluru GK, Shen X and Kevil CG (2013): Hyperhomocysteinemia, nutritional status, and cardiovascular disease in hemodialysis patients. Kidney Int; 57:1727–35.
- 36. Cheug ZJ, Jiang XH, Kruger WD, Pratico D, Gupta S, Mallilankaraman K, Madesh M, Schafer AI, Durante W, Yang XF and Wang H (2015): .Hyperhomocysteinemia impairs endothelium-derived hyperpolarizing factor-mediated vasorelaxation in transgenic cystathionine beta synthase-deficient mice. Blood; 118:1998–2006.
- 37. Bos EM, Wang R, Snijder PM, Boersema M, Damman J, Fu M, Moser J, Hillebrands JL, Ploeg RJ, Yang G, Leuvenink HG and van Goor H (2013):Cystathionine gammalyase protects against renal ischemia/reperfusion by modulating oxidative stress. J Am SocNephrol; 24:759–70.
- Joseph J, Joseph L and Shekhawat NS (2013): Hyperhomocysteinemia leads to pathological ventricular hypertrophy in normotensive rats. Am J Physiol Heart CircPhysiol; 285:H679-86.
- 39. Cheng S, Pollock AS, Mahimkar R, Olson JL and Lovett DH (2016): Matrix metalloproteinase 2 and basement membrane integrity: a unifying mechanism for progressive renal injury. FASEB journal: official publication of the Federation of American Societies for Experimental Biology; 20(11):1898–900.