

Volume 28, Issue 1, January 2022, Page 115-121

**Manuscript ID** 

ZUMJ-1906-1286

DOT 10.21609/=um

10.21608/zumj.2019.14113.1286

## **ORGINAL ARTICLE**

# Comparative Study Between Open and Endoscopic Carpal Tunnel release

<sup>(1)</sup> Abdallah Attia,<sup>(1)</sup> Mohammad Abdel- Fattah Sebaei,<sup>(1)</sup> Ahmed Mohammad Abdel-Wahab and <sup>(2)</sup> Wisam Majdi Abuzaid

(1) Department of Orthopedic Surgery, Faculty of Medicine – Zagazig University, Egypt.

CorrespondingAuthor:Name: Wisam Majdi Abuzaid Tel: 01128036825 Email: abozaidwisam@gmail.com

#### **ABSTRACT**

**Background:** Carpal tunnel syndrome (CTS) is a nerve entrapment disorder characterized by pain, paraesthesia and hand muscle wasting. Appropriate treatment used to avoid permanent disability development. Conservative treatment could be enough, although some patients need surgery. Surgical treatment includes open or endoscopic technique. Objectives: This study was aimed to compare the endoscopic carpal tunnel release (CTR) results of open CTR in patients having idiopathic Carpal tunnel syndrome (CTS). Patients and Methods: This study carried out in the Department of Orthopedic Surgery in the Faculty of Medicine, Zagazig University Hospital (Egypt) and Misurata Medical Centre (Libya) on 48 patients subjected to surgical and endoscopic approach (24 Cases for each). Results: Endoscopic group was significantly better than open group regard Boston Carpal Tunnel Syndrome Questionnaire (BCTQ) and Boston Carpal Tunnel Syndrome Questionnaire (BCTQ). There was no statistical significant difference in the studied groups regard any score and both groups were nearly matched both group were significantly improved from pre to early and also late post operative. There was no statistical significant difference between studied groups regarding general distribution of complication between groups but infection and pillar pain was significantly higher in open but recurrence significantly higher in endoscopic group. Conclusions: Short-term outcomes were better in the endoscopic method according to the absence of scar tenderness and the comparable results at six months in the surgical and endoscopic approach. There were no statistical significant difference regarding complications in the carpal tunnel release by the two methods in the studied groups.

**Keywords** Endoscopic Carpal syndrome(CTS), carpal tunnel, carpal tunnel release (CTR)

## **INTRODUCTION**

Surgical treatment of carpal tunnel syndrome (CTS) is performed in case of symptoms severity or fail of conservative management. The traditional open carpal tunnel release (OCTR) considered the standard method for CTS [1].

The endoscopic carpal tunnel release was introduced to reduce the morbidity and expediting recovery of early surgery,

Endoscopic carpal tunnel release has widely adopted as open release with advantages of postoperative pain reduction, fast grip power return, early return for work and return to work activities and less wound complications related to OCTR such as hypothenar pain, thenar pillar pain and scar tenderness <sup>[2]</sup>.

The common disadvantage of this technique is the occurrence of hypertrophic scars in the thenar and hypothenar eminences

Attia A., et al

<sup>(2)</sup> Department of Orthopedic Surgery Faculty of Medicine - Misurata University, Libya.

with pain, which require more technically demand, cost and additional tools comparing to the OCTR [3].

There is no general acceptance for proper surgical management of idiopathic CTS regarding the efficacy and safety of ECTR and OCTR, especially the complications such as and vascular injuries, tendon, nerve postoperative hand function, wound infections and the return to work [4].

### AIM OF WORK

The aim of this study was to compare the endoscopic carpal tunnel release (CTR) results of open CTR in patients having idiopathic Carpal tunnel syndrome (CTS).

## PATIENTS AND METHODS

This study carried out in Department of Orthopedic Surgery in the Faculty of Medicine, Zagazig University Hospital (Egypt) and Misurata Medical Centre (Libya) during the period from September 2018 to March 2019. The study included 48 patients of carpal tunnel syndrome, they were 37 females and 11 males their age ranged between 25 to 60 years with mean age 42 years, 20 patient had comorbidities such as (8 patients with hypertension, and 5 patients were Smokers and 15 patients with high body mass index) while other 28 patient with no comorbidities. They were treated by open and endocopic release of CTS.

Written informed consent was obtained from all patients and the study was carried according to the research ethical committee, of Faculty of Medicine, Zagazig University, the work was carried out in accordance with The Code of Ethics of the World Medical Association (Declaration of Helsinki) for studies involving human.

## Patients were divided into 2 groups:

Group I: included (24) patients operated by open technique

Group II: included (24) patients operated by single portal endoscopic release (Agee technique)

## **Inclusion Criteria:**

- 1- Patients with Primary idiopathic Carpal tunnel syndrome.
- 2- symptoms duration was three months at least.
- 3- Patients treated six weeks for wrist splint with Inadequate response

4- Nerve conduction test showed median neuropathy of wrist.

## **Exclusion Criteria:**

- 1- patients have Inflammatory joint disease,
- Diabetes mellitus.
- 3- Thyroid gland disorder.
- 4- Pregnant patients.
- 5- Hand trauma during the last year and previous surgery carpal tunnel release for the affected hand.

## Surgical Technique:

All patients underwent carpal tunnel under local anesthesia except ten patient done under general anesthesia due to the patients request. We started by cleaning the limb with disinfectant such as surgical soap and saline. After that sterilization of surgical field using (iodine) furthermore drapping of the whole limb with complete aseptic technique.

# **Operative steps:**

# A - Open release of carpal tunnel syndrome (24 Patients)

Patient in supine position, tourniquet applied above elbow.

make The incision was made at the Kaplan cardinal line intersection and the radial border of the fourth ray ending at the wrist crease. to be long enough that distal and proximal aspects of the TCL can be visualized.

Expose the TCL use a scalpel to dissect through the subcutaneous fat and palmar tissue ,the palmaris brevis muscle is often seen superficial to the TCL. Incise and feather the palmaris brevis muscle from the TCL to allow sufficient visualization.(fig 1)

Visualize the superficial surface of the TCL place a retractor, to protect the critical structures that are located between the skin and the TCL. Release the TCL medially ,identify the most ulnar aspect of the TCL in the canal close to the hook of hamate, release the TCL under direct visualization

Release the distal anti brachial fascia proximally is another site of this compression.(fig 2)

Confirm release of the TCL proximally and distally ,Superficial wound closure use 3-0 proline to close skin

# B - Endoscopic release of carpal tunnel syndrome (24 pateints)

Attia A., et al **116** | Page

Make the incision through a limited single opening in the wrist flexor crease through open less than 1 cm (fig 3), device is inserted into the carpal tunnel through this opening (fig 4). Viewing the transverse carpal ligament (TCL) deep side under direct visualization at the instrument tip, the surgeon elevates the blade to cut the ligament at the instrument withdrawal, then the tourniquet after obtaining an adequate released haemostasis, the skin sutured with 5-0 proline (fig 5). A sterile dressing was applied for the wound.

## Statistical analysis

Data were analyzed by SPSS 20, software for Windows. The significance level was set at P < 0.05

### **RESULTS**

Table (1), showed that the mean age was 56.33±6.36 with no statistical significant difference in the studied groups, regarding to sex there was no statistical significant difference in the studied groups. Table (2),

showed that there was no significant difference in the studied groups according to complain side. Also, there was no significant difference between the studied groups regarding nerve conduction (Compression type). Table (3), showed that before the surgical intervention, there was no statistical significant difference in the studied groups as regard the Hand assessment scores before operation. Endoscopic group were significantly better than open group regarding to the Hand assessment scores after operation in first 9 weeks post operative. There was no statistical significant difference in the studied groups final assessment, regarding they significantly improved postoperatively. Table (4), showed that there were insignificant difference regarding to general distribution of complication between studied groups, but the infection and pillar pain were significantly higher in open group and recurrence was higher significantly in the endoscopic group

Table (1): Age and sex distribution between studied groups

			Endoscopic	Open	$X^2/t$	P	
	(N=24)	(N=24)					
Age			56.33±6.36				
Sex	Female	N	17	20	1.22	0.224	
		%	70.8%	83.3%			
	Male	N	7	4			
		%	29.2%	16.7%			
Total N			24	24			
		%	100.0%	100.0%			

Table (2): Patients characters distribution between studied groups

Attia A., et al 117 | Page

			Operation type		Total	$\mathbf{X}^2$	P
		Endoscopic	Open				
Side	Left	N	10	6	16	1.5	0.22
		%	41.7%	25.0%	33.3%		
	Right	N	14	18	32		
		%	58.3%	75.0%	66.7%		
Compression	Mild	N	3	0	3	5.6	0.058
type		%	12.5%	0.0%	6.2%		
	Moderat	N	10	6	16		
	e	<b>%</b>	41.7%	25.0%	33.3%		
	Severe	N	11	18	29		
		<b>%</b>	45.8%	75.0%	60.4%		
Total N		N	24	24	48		
		%	100.0%	100.0%	100.0%		

Table (3): Boston Score distribution between groups at pre operative, early post operative and late post operative

Pre operative symptom	45.83±7.23	47.95±5.3	1.772	0.072
Pre operative function	33.91±5.42	35.37±3.6	1.880	0.061
Early post operative symptom	15.04±2.92	21.7±3.8	6.704	0.00**
Early Post operative functional	10.37±2.1	16.37±4.5	5.857	0.00**
Late post operative symptom	13.12±4.7	12.16±2.05	0.907	0.369
Late post operative functional	9.73±3.2	8.71±1.57	0.933	0.356

Table (4): Complication distribution between studied groups

			Endoscopic	Open				
Complication	Normal	N	21	21	42		4.1	0.26
		%	87.5%	87.5%	87.5%			
	Infection	N	0	2	2	0.01*		
		<b>%</b>	0.0%	8.3%	4.2%			
	Pillar pain	N	1	2	2	0.242		
		<b>%</b>	4.2%	8.3%	4.2%			
	Recurrence	N	2	0	2	0.01*		
		%	8.4%	0.0%	4.2%			
Total		N	24	24	48			
		%	100.0%	100.0%	100.0%			

Attia A., et al 118 | Page

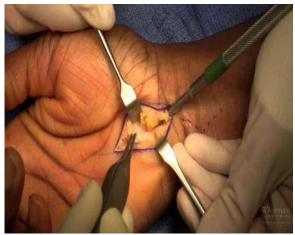

Fig (1): Open release of TCL

### DISCUSSION

variations of the endoscopic Many approach were developed, several studies evaluated their safety and compared them with the traditional open technique [5].

Open Carpal tunnel release (CTR) is considered the operative approach choice for releasing the median nerve in the wrist. Endoscopic carpal tunnel release (ECTR) has the advantage of minimal scarring and pain due to the small opening, a short recovery period and a highly satisfaction. Recent studies reported that the endoscopic CTR long-term results are similar to open CTR results, although other studies reports was disagreement with the result of functional recovery postoperative pain in the endoscopic carpal tunnel release [6].

Dalziel and Shimi [7] Concerns persist endoscopic release resulting about incomplete release, higher recurrence rate along with questionable safety of endoscopic approach, endoscopic equipment cost and difficulty of the operation.

Our study demonstrated that age was distributed between groups as 56.33±6.36 with no significant difference in the studied groups, female were majority in both groups with no significant difference between studied groups as regard sex.

Our study demonstrated that there was no significant statistical difference in the two groups as regard preoperative score.

The results of **Fernandes** et al. [8] who conducted a clinical trial in Brazil including 15 patients (30 hands) were estimated by

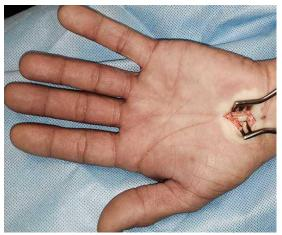

Fig (2): Median nerve after decompression

Boston Questionnaire and Michigan hand questionnaire, palmar grip strength, and tripod pinch strengths were in agreement with our study, where they found no statistical significant difference between the means of the preoperative period.

The study of **Hu et al.** [9] revealed that the symptom severity was reduced by ECTR and OCTR compared with the preoperative case. ECTR had a significant improvements in the recovery of hand function, where daily living and self-care activities of patients such as personal care, work, and leisure were highly improved during a short postoperative time.

The study of Sayegh and Strauch [2], demonstrated that patients who underwent ECTR returned to work sooner according to the validation scores.

In our study endoscopic group was significantly better than open group regard **Boston** Carpal Tunnel **Syndrome** Questionnaire (BCTQ) in early stage, then the studied groups became the same in late stage.

Also, there was no significant statistical difference between studied groups regard any score and both group were nearly matched both group were significantly improved from pre to early and also late post.

et al. [8] verified that the Fernandes endoscopic and open surgeries regarding threedigit (tripod) pinch grip power scores, no dissimilarity was detected in the mean scores in the preoperative period, and at 14 days, 30 days, and 90 days postoperatively. At 180 days postoperatively, the open surgery group

Attia A., et al 119 | Page presented higher three-digit grip strength than the endoscopic surgery group.

Results of our study were coincide with the study of **Hu et al.** [9] who reported that symptom severity was reduced by ECTR and OCTR, compared to the preoperative case. ECTR had a significant progresses in hand improvement, which allow patients to reach higher gains in self care and daily living activities, such as work, self care and leisure during a short postoperative time [15].

Chen et al. [10] reported that ECTR the required time for return to work by 8 days in comparison to OCTR.

Larsen et al. [11] found that ECTR reduced the pain in the scar area, good esthetic results, daily activities and a rapid return to work.

Al-kelabi and Alashraf [12] reported that there was no significant statistical difference in the studied groups regard any scores of symptoms severity in all postoperative follow up periods and both group showed identical symptoms relief.

Vasiliadis et al. [6] demonstrated that patients in endoscopic surgery group were had recover palmar and finger grip strengths faster than patients in open surgery group.

Klein et al. [13] reported that endoscopic release had quicker recovery, less scar tenderness, and early return to work. However, ECTR had great complication rates ranged between 0.43 - 24 %.

In our study there was no significant statistical difference between studied groups regard general distribution of complication between groups but infection and pilar pain was significantly higher in open but recurrence significantly higher in endoscopic group, these results were agreed with the study of Hu et al. [15] reported that there was no statistical significant difference between ECTR group and OCTR group as regard complications.

Also, Vasiliadis et al. [6] reported that complications were infrequently in study of 25 patients, where complications recorded in 10 patients. Major complication ere reported in 12 patients in ECTR group and in 12 patients also in OCTR group.

In contrary to our results, Thoma et al. [14] who reported that ECTR was associated with frequent complications and high costs

which requires additional equipment. The limits of this study was due to the fact that the hands were not operated during the same surgical procedure. In the current study, surgery was indicated for the contralateral hand according to justified symptoms for surgical treatment.

Our results suggest that short-term results were good with the endoscopic approach due to absence of scar tenderness and results after more than 9 weeks (late) were comparable in studied groups. There were no statistical significant difference regarding complications in the carpal tunnel release by the two methods in the studied

**Conclusion :** Short-term outcomes were better in the endoscopic method according to the absence of scar tenderness and the comparable results at six months in the surgical and endoscopic approach. There were no statistical significant difference regarding complications in the carpal tunnel release by the two methods in the studied groups.

## REFERENCES

- 1- Ismail MSAM (2018): Outcome of endoscopic carpal tunnel release versus open carpal tunnel release in diabetic patients: a randomized controlled prospective double blinded study; 23(5): 241–6
- 2- Sayegh ET and Strauch RS (2015): "Open versus Endoscopic Carpal Tunnel Release: A Meta-Analysis of Randomized Controlled Trials. Clinical Orthopaedics and Related Research®, 473(3), 1120-1132..
- 3- Saw NL, Jones S, Shepstone L, Meyer M, Chapman PG and Logan AM. (2003): Early outcome and cost-effectiveness of endoscopic versus open carpal tunnel release: a randomized prospective trial. J Hand Surg.; 28 (5): 444–9
- 4- Chammas M. (2014): Carpal tunnel syndrome. Chirurgie de la main.; 33 (2): 75-94.
- 5- Zuo D., Zhou Z., Wang H., Liao Y., Zheng L., Hua Y. et al. (2015): Endoscopic versus open carpal tunnel release for idiopathic carpal tunnel syndrome: meta-analysis of randomized controlled trials. Journal of orthopaedic surgery research, 10 (1): 12.
- 6- Vasiliadis H., Xenakis T., Mitsionis G., Paschos N. and Georgoulis A. (2010): Endoscopic versus open carpal tunnel release. Arthroscopy: The Journal of Arthroscopic & Related Surgery, 26 (1): 26-33.
- 7- Dalziel H. and Shimi S. (2018): Endoscopic Therapeutic Procedures. Current and Developments in Surgery Volume 2: Oesophagogastric Surgery, 2, 211.
- 8- Fernandes C., Meirelles L., Fernandes M., Nakachima L., Santos J. and Fallopa F. (2018): Intra-individual evaluation of results between open

Attia A., et al 120 | Page

- and endoscopic release in bilateral carpal tunnel syndrome. Revista brasileira de ortopedia, 53 (6): 696-702.
- 9- Hu K., Zhang T. And Xu W. (2016): Intra individual comparison between open and endoscopic release in bilateral carpal tunnel syndrome: a meta-analysis of randomized controlled trials. Brain and behavior, 6(3), e00439.
- 10- Chen L., Duan X., Huang X., Lv J., Peng K., and Xiang Z. (2014): Effectiveness and safety of endoscopic versus open carpal tunnel decompression. Arch. Orthop. Trauma Surg., 134:585-593
- 11- Larsen MB, Sorensen AI, Crone KL, Weis T and Boeckstyns ME (2013): Carpal tunnel release: a randomized comparison of three surgical methods.

- Journal of Hand Surgery (European Volume), 38(6), 646-650.
- 12- Al-kelabi A. and Alashraf A. (2012): Clinical Comparative Study of Open Surgical Treatments of Carpal Tunnel Syndrome: Mini Open versus Classical Open Incision, 9 (3): 545-562.
- 13- Klein R, Kotsis S and Chung K (2003): Open carpal tunnel release using a 1-centimeter incision: technique and outcomes for 104 patients. Plast Reconstr Surg.; 111(5):1616–1622.
- 14-Thoma A, Beltri K, Haines T and Duku E (2004): A systematic review of reviews comparing the effectiveness of endoscopic and open carpal tunnel decompression. Plast Reconstr Surg. .;113(4):1184-1191.

#### To Cite

Abuzaid, W., Mohamed, A., Sebaei, M., abdelwahab, A. Comparative Study Between Open and Endoscopic Tunnel release. Zagazig University Medical Journal, 2022; (115-121): -. doi: 10.21608/zumj.2019.14113.1286

**Attia** A., et al **121** | Page