

Effects of Chemical and Biological Anti-mycotoxins on Performance, Haematological, Biochemical and Immunological Parameters of Broiler Chickens during Aflatoxicosis

Omnia E. kilany^{1*}, Rania Abdou Helmi², I.M. Fares³, and Manal M.A. Mahmoud⁴ 1-Department of Clinical Pathology, Faculty of Veterinary Medicine, Suez Canal University, Ismailia, 41522, Egypt. 2-Department of Forensic Medicine and Toxicology, Faculty of Veterinary Medicine, Suez Canal University, Ismailia, 41522, Egypt. 3- Department of Animal Hygiene, Zoonosis, and Behavior, Faculty of Veterinary Medicine, Suez Canal University, Ismailia, 41522, Egypt. 4- Department of Nutrition and Clinical Nutrition, Faculty of Veterinary Medicine, Suez Canal University, Ismailia, 41522, Egypt. *Email:omniakilany@vet.suez.edu.eg-rania-vet@hotmail.com-Ibrahimfares50@yahoo.com-Dr.manalah@gmail.com

ARTICLE INFO ABSTRACT Article History Background: Contamination of feedstuffs with mycotoxins is a worldwide Received:30/3/2020 problem of great importance. Mycotoxins are secondary toxic fungal Accepted:22/4/2020 metabolites. There are great interests to create effective prevention and Keywords: decontamination methods to diminish the toxic effects of AFs in animal Broilers, and poultry production. **Objectives**: The present study was designed to evaluate the toxic effects aflatoxicosis, of aflatoxin on performance, some hematological, serum biochemical and anti-mycotoxins, immunological parameters and to determine the preventive effect of added immunity, anti-mycotoxins. hematology, Methods: In this study, a total of 180 broilers were used and divided into 6 biochemistry, equal groups. They received zeocem (chemical synthetic anti-mycotoxin) histopathology. at a dose of 1 kg/ton feed and nutritox (biological synthetic antimycotoxin) at a dose of 0.25 kg/ton feed, to treat broiler fed aflatoxin. All treatments were administered from 1-42 days of age. Results: By the end of the experiment, nutritox (biological synthetic antimycotoxin) alleviated the hazardous effects of aflatoxin on performance, hematological, serum biochemical and immunological parameters rather than zeocem (chemical anti-mycotoxin) fed broilers. Conclusion: Treatment with biological synthetic anti-mycotoxin (nutritox) is better than using chemical synthetic anti-mycotoxin (zeocem) in control of aflatoxicosis in broilers.

INTRODUCTION

Contamination of feedstuffs with mycotoxins is a worldwide problem of great importance. Mycotoxins are secondary toxic fungal metabolites. Aflatoxins (AFs) are mainly formed during the growth of Aspergillus flavus and A. parasiticus and can be harmful to human and animal health; causing economic losses in animal production especially in the poultry industry by suppressing immunity in flocks and increasing susceptibility to several infections, decreasing egg and meat production, decreasing feed consumption and growth inhibitory effect (Pimpukdee *et al.*, 2004), (Verma, 2004), (Bhat *et al.*, 2010) and (Gutleb *et al.*, 2015). AFs are recognized hepatotoxic, mutagenic, carcinogenic and immunosuppressive agents in animals and poultry (Richard, 2007), (Rawal *et al.*, 2010) and (Magnoli *et al.*, 2011). Other undesirable Biochemical, hematological, immunological effects of AFs have also been reported (Manafi *et al.*, 2014), (Nemati *et al.*, 2015) and (Magnoli *et al.*, 2017). There are four aflatoxins produced naturally, B1, B2, G1, and G2. Aflatoxin B1 (AFB1) is the most common in feed and believed to be the most biologically active form causing cytotoxicity, genotoxicity and oxidative stress (Sweeney and Dobson, 1998); (Vaamonde et al., 2003) and (El-Nekeety *et al.*, 2017). AFB1could be activated by cytochrome P450 (CYP450) into a highly reactive metabolite that reacts with DNA and proteins inducing genotoxicity and cytotoxicity (Cervino *et al.*, 2007) and (Muhammad *et al.*, 2017).

There are great interests to create effective prevention and decontamination methods to diminish the toxic effects of AFs in animal and poultry production. Many natural adsorbents and organic compound; such as zeolites, bentonites, lactic acid bacteria, yeast and yeast cell wall; have been used to control and reduce the negative effects of AFs (Daković *et al.*, 2008), (Onwurah *et al.*, 2013) and (Roto *et al.*, 2015). mycotoxicosis can be controlled by using mycotoxin binders to decrease their absorption and bioavailability. The most famous binders used are zeolite, hydrated sodium calcium aluminosilicate (HSCAS), bentonite, montmorillonite, and active carbons. Another control approach is converting mycotoxins into non-toxic metabolites using bacteria and yeast cell walls, enzymes, vitamins, amino acids, and synthetic polymers as cholestyramine and polivinil-polipirrolidon polymers

Zeocem is a mixture of zeolites and (HSCAS) while, Nutritox is a biological synthetic food additive composed of bacteria (*lactobacillus acidophilus*), organic acids, anti-inflammatory (papin), lipase and protease enzymes, vitamin B complex, vitamin E and propylene glycol.

The aim of the present study was to investigate the undesirable effects of aflatoxicosis on performance, blood hematology, serum biochemical and immunological parameters in addition to pathological changes. Also to evaluate and compare the preventive efficacy of the biological antimycotoxin (nutritox) and the chemical antimycotoxin (zeocem) against aflatoxicosis in broilers.

MATERIALS AND METHODS

Ethical Statement:

Animal Care and Ethics Review Committee at the Faculty of Veterinary Medicine, Suez Canal University, Ismailia, Egypt (The approval NO. 201710), approved animal care and housing, as well as the experimental protocol. In addition, the experimental protocol is in accordance with guidelines for the care and use of laboratory animals of the National Institute of Health. Appropriate procedures were used to reduce potential pain, distress, and discomfort. Animals were housed in groups in order to promote social behavior.

Experimental Chickens:

One hundred and eighty Isa Hubbard broiler chicks (one day old) were obtained from Ismailia Poultry Company Ismailia City, Egypt. Chicks were reared in litter under standard environmental and hygienic conditions and were fed on a balanced basal ration formulated according to NRC (NRC, 1994) (Table1). Feed and water were given ad*libitum*. The temperature was adjusted to 32°C during the first week of age and decreased by 2°C per week (Harrison and Harrison, 1986). All birds were vaccinated against Newcastle disease and against Gumboro disease at proper times (Giambrone and Clay, 1986).

Ingredients	Starter (0-3weeks)	Grower-Finisher (4-6 weeks)
Ground yellow corn	56.7	66.6
Soya bean meal (44% CP)	29.5	23.53
Fish meal (60.5% CP)	7.0	5.0
Soya bean oil	4.06	2.02
Dicalcium phosphate	0.88	0.6
Limestone	1.26	1.69
DL – Methionine (purity 96%)	0.1	0.06
Iodized sodium chloride	0.25	0.25
Vitamins & mineral premix*	0.25	0.25
Calculated composition		
Crude protein	22.0	19.0
ME kcal per kg	3060.0	3040.0
Calorie/protein ratio(C/P)	139.0	160.0

Table 1: Composition of the experimental diets

* Each 2.5 kg contain the following vitamins and minerals:

Vit. A 12 mIU, vit. D3 2 mIU, vit. E 1000mg, vit. k3 2000mg, vit. B1 1000mg, vit. B2 5000mg, vit. B6 1600mg, vit. B12 10mg, biotin 50mg, pantothinic acid 10000mg, nicotinic acid 30000mg, folic acid 1000mg, manganese 6000mg, zinc 5000mg, iron 3000mg, copper 10000mg, iodine 1000mg, selenium 100mg, cobalt 100mg, carrier(CaCO3) to 2.5kg. (AGRI-VET. Under technical assistance of HELM Germany).

Protective Agents Against Aflatoxin:

a) Zeocem: is a chemical synthetic product of Agro Company, (Slovak Republic), composed of a mixture of mycotoxin binders, zeolites, and Hydrated Sodium Calcium Aluminium Silicates (HSCAS).

b) **Nutritox**: is a biological synthetic feed additive manufactured by Eldwelea company, composed of lactobacillus acidophilus bacteria (L-form), organic acids, papin (has proteolytic & anti-inflammatory activities), lipase and protease enzymes, vitamin B complex and vitamin E and propylene glycol (a source of energy).

Standard Aflatoxin:

Aflatoxin B1 (AFB1) was purchased from Sigma Chemical Co. (St. Louis, MO 63118, USA).

Experimental Design:

A total number of chicks (180) was divided into 6 equal groups (n = 30 each group with three replicates). Group (I): fed the normal diet and kept as control. Group (II): fed diet containing zeocem at a dose of 1 kg/ton feed. Group (III): fed diet containing nutritox at a dose of 0.25 kg/ton feed. Group (IV): fed 2.5mg aflatoxin/kg diet according to (Kececi et al., 1998) with zeocem at a dose of 3 kg/ton feed. Group (V): fed diet containing 2.5 mg aflatoxin/kg diet with nutritox at a dose of 0.5 kg/ton of feed and group (VI): fed 2.5 mg aflatoxin/kg diet. All treatments were administered from 1-42 days of age.

Growth Performance:

Body weight was individually determined on weekly basis. Body weight gain, feed consumption and feed conversion ratio (FCR) were calculated. Body weight gain, feed consumption, and FCR were calculated for the whole experimental period (Brady, 1968).

Sampling:

Two blood samples were obtained from each bird from wing vein at the end of the 2nd, 4th and 6th week. The first sample (1 ml of whole blood) was used for evaluation of the hemogram. Serum was prepared from the second sample and used for assays of serum biochemical and immunological parameters. After blood sampling, chicks were sacrificed to obtain livers and kidneys for histopathological examination.

Hemogram:

Parameters of the hemogram (RBC, Hb, PCV, MCV, MCH, MCHC, TLC and differential leucocytic count) were determined according to the standard techniques described by (Jain, 1986). Blood films were stained by Giemsa stain. The percentage and absolute value for each type of white cells were calculated according to (Feldman *et al.*, 2000). **Serum Biochemical Parameters:**

Alanine aminotransferase (ALT), Gamma-glutamyl transfrase (GGT) activities, total and direct bilirubin were determined colorimetrically according to the methods of (Reitman and Frankel, 1957) and (1970)(Laemmli, 1970) respectively, using commercial kits of Randox co. UK. Serum total protein and albumin were determined using Stanbio kits according to (Gornall *et al.*, 1949) and (Bablok *et al.*, 1988) respectively. Globulin was estimated by subtract the total serum albumin from total serum protein according to (Knight *et al.*, 1972). Cholesterol was evaluated according to (Allain *et al.*, 1974) using kits obtained from Spinreact company. Serum glucose was assessed according to (Beach and Turner, 1958) from Spinreact company. Serum uric acid was determined according to (1990) by using Spinreact kits._Creatinine was determined according to (Larsen, 1972) using Human company, Germany.

Immunological Analysis:

(IgG, IgM) were evaluated using Elisa kits obtained from Bethyl laboratories, Inc. and were determined according to (Larsson *et al.*, 1993). Interleukins 1 and 10 (IL1& IL10) ELISA kits were purchased from Kamiya biomedical company and were determined according to manufacturer's protocol While, Tumor necrotic factor– α (TNF- α) and interleukin 6 (IL6) ELISA Kits were obtained from Genorise scientific, Inc., and determined according to (Wajant *et al.*, 2003).

Histopathological Examination:

Specimens of livers and kidneys were taken from all groups then fixed in 10% neutral formalin, embedded in paraffin, sectioned at 5-micron thickness and stained with Hematoxylin and Eosin (H&E) for histopathological examination (Mepham, 1991).

Statistical Analysis:

Data that were collected from performance parameters, hematological and serum biochemical analysis of treated and control groups were statistically analyzed. Results expressed as mean \pm standard error (S.E.). Significance of the results was evaluated using the one-way analysis of variance (ANOVA). Results were considered statistically significant at a level of p \leq 0.05.

RESULTS

Growth Performance:

Final weight and body weight gain were significantly higher in groups I, II, and III compared to aflatoxin treated groups IV, V, and VI. Group V significantly had higher final body weight and gain compared to group IV. Feed consumption was significantly higher in groups III, IV. Significantly followed by groups VI, and I. Groups II and V had the lowest feed consumption. A significant improvement in FCR was seen in groups I, II, and III followed by group VI. The significantly worst FCR was seen in group IV (Table 2).

Groups	I	п	III	IV	v	VI			
Parameters									
Initial weight (g/bird)	46.92±0.93ª	45.25±0.50 ª	45.91±0.73 ª	45.07±1.41 ª	45.80±1.21 ª	46.03±1.90 ª			
Final weight (g/bird)	2328.79±30.91 ª	2270.10±5.83 ª	2278.63±6.06 ª	1170.60±57.73 d	1760.18±53.56°	2010.51±55.19b			
Body weight gain(g/bird)	2281.87±30.09 ª	2224.85±6.33 ª	2232.75±5.66 ª	1125.53±58.91 d	1714.38±52.40 °	1964.48±53.40 ^b			
Feed consumption	3418.00±13.05 bc	3353.67±3.71 °	3640.67±54.86 ª	3635.00±57.83 ª	3391.67±17.85°	3524.33±20.63 b			
(g/bird)									
FCR	1.50±0.02 ^d	1.51±0.00 ^d	1.63±0.02 cd	3.25±0.15 ª	2.01±0.03 ^b	1.80±0.06 °			

Table 2: The effect of Aflatoxicosis, nutritox and zeocem on growth performance parameters (mean \pm SE) of different groups.

Within the same row, means with different superscripts significantly differ among the studied groups ($P \le 0.05$).

Hematological Results:

After two weeks, total erythrocytic count, hemoglobin, PCV, heterophils, lymphocytes as well as total leucocytic count were significantly decreased in groups IV and VI while, insignificantly changed in the other groups compared with the control (Tables 3&4). The decreases in total leucocytic count, heterophils and lymphocyte in group VI were more than in group IV. No significant changes were recorded in MCV, MCH, MCHC, total eosinophilic and basophilic count.

After 4 weeks total erythrocytic count, hemoglobin, PCV, MCV, MCH and MCHC were significantly decreased in groups IV and VI, while significantly increased in groups III and V when compared to control one (Table 5). Also, total erythrocytic count and PCV were significantly increased in group V while, all these parameters were insignificantly changed in group II. As shown in table 6, total leucocytic count was significantly decreased in groups IV and VI and significantly increased in group III. The decrease in total leucocytic count in group VI was more obvious than in group IV. In groups II, V there was no significant changes. Heterophils were significantly decreased in groups IV and VI were significantly increased in that parameter. Lymphocytes were significantly decreased in group VI.

Table ((3):	The	effect	of	Aflatoxicosis,	nutritox	and	zeocem	on	some	erythrogram
		para	ameters	(m	ean ±SE) on dif	fferent gro	oups	after two	wee	eks .	

Group						
		II	Ш	IV	v	VI
Parameter						
RBC (10 ⁶ /µl)	$2.74\pm0.07^{\text{ab}}$	$2.72\pm0.07^{\text{ab}}$	$2.81\pm0.05^{\mathtt{a}}$	$2.60\pm0.06^{\text{b}}$	$2.78\pm0.05^{\mathtt{a}}$	$2.50\pm0.03^{\circ}$
Hb (gm/dl)	$9.80\pm0.23^{\texttt{a}}$	$9.70\pm0.17^{\texttt{a}}$	9.90 ± 0.09^{a}	$9.31\pm0.21^{\texttt{b}}$	$9.83\pm0.11^{\texttt{a}}$	$8.81\pm0.09^{\text{c}}$
PCV (%)	34.4 ± 1.51^{b}	$34.0\pm2.07^{\text{b}}$	35.1 ± 1.30^{a}	$32.5\pm1.67^{\rm c}$	$34.8 \pm 1.30^{\texttt{a}}$	$31.4\pm0.89^{\text{d}}$
MCV (Fl)	$125\pm1.44^{\mathrm{a}}$	$125\pm1.11^{\mathrm{a}}$	$125\pm0.90^{\mathtt{a}}$	$125\pm0.44^{\mathtt{a}}$	$125\pm0.89^{\mathtt{a}}$	$126\pm1.02^{\mathtt{a}}$
MCH (Pg)	$35.8\pm2.34^{\mathtt{a}}$	$35.7\pm2.19^{\mathtt{a}}$	$35.2\pm1.69^{\mathtt{a}}$	$35.8\pm1.06^{\texttt{a}}$	$35.4\pm0.54^{\mathtt{a}}$	$35.2\pm1.43^{\mathtt{a}}$
MCHC (%)	$28.5\pm2.06^{\mathtt{a}}$	$28.5\pm2.00^{\mathtt{a}}$	$28.2\pm1.26^{\mathtt{a}}$	$28.7\pm0.83^{\mathtt{a}}$	$28.3\pm0.61^{\mathtt{a}}$	$28.1\pm1.22^{\mathtt{a}}$

Within the same row, means with different superscripts are significantly differ among the studied groups at ($P \le 0.05$).

Table 4: The effect of Aflatoxicosis, nutritox and zeocem on leucogram parameters $(mean \pm SE)$ on different groups after two weeks

Group Parameter	I	п	ш	IV	v	VI
WBC (10 ³ /µl)	$35.6\pm0.75^{\mathtt{a}}$	$35.2\pm1.01^{\texttt{a}}$	$36.4\pm0.75^{\mathtt{a}}$	$32.4\pm0.75^{\mathrm{b}}$	$35.6\pm0.75^{\mathtt{a}}$	$28.8 \pm 1.01^{\circ}$
Heterophils (10 ³ /µl)	$12.0\pm0.25^{\mathtt{a}}$	$11.4\pm0.45^{\text{ab}}$	$11.9\pm0.35^{\text{ab}}$	$10.7\pm0.23^{\mathrm{b}}$	$11.5\pm0.42^{\text{ab}}$	$9.21\pm0.36^{\circ}$
Lymphocytes (10 ³ /µl)	$22.0\pm0.42^{\texttt{a}}$	$22.1\pm0.55^{\text{a}}$	$22.7\pm0.56^{\rm b}$	$20.0\pm0.63^{\rm b}$	$22.3\pm0.46^{\rm b}$	$17.9\pm0.74^{\circ}$
Monocytes (10 ³ /µl)	$0.79\pm0.14^{\mathtt{a}}$	$0.92\pm0.10^{\mathtt{a}}$	$0.94\pm0.09^{\mathtt{a}}$	$0.97\pm0.02^{\texttt{a}}$	$0.99\pm0.07^{\mathtt{a}}$	$0.86\pm0.03^{\mathtt{a}}$
Eosinophils (10 ³ /µl)	$0.57\pm0.08^{ extsf{a}}$	$0.56\pm0.08^{\mathtt{a}}$	$0.51\pm0.09^{\mathtt{a}}$	$0.52\pm0.70^{\texttt{a}}$	$0.49\pm0.08^{\texttt{a}}$	$0.52\pm0.09^{\mathtt{a}}$
Basophils (10 ³ /µl)	$0.28\pm0.07^{\mathtt{a}}$	$0.21\pm0.08^{\texttt{a}}$	$0.36\pm0.01^{\texttt{a}}$	$0.19\pm0.08^{\texttt{a}}$	$0.28\pm0.07^{\texttt{a}}$	$0.24\pm0.06^{\texttt{a}}$

Within the same row, means with different superscripts are significantly differ among the studied groups at ($P \le 0.05$).

Group Parameter	I	п	ш	IV	v	VI
RBC (10 ⁶ /µl)	$2.80\pm0.04^{\text{b}}$	$2.83\pm0.07^{\text{b}}$	$3.10\pm0.60^{\texttt{a}}$	$2.42\pm0.60^{\text{c}}$	$2.90\pm0.05^{\mathtt{a}}$	$2.41\pm0.06^{\text{c}}$
Hb (gm/dl)	$10.9\pm0.21^{\text{b}}$	$11.0\pm0.12^{\text{b}}$	$11.9\pm0.21^{\texttt{a}}$	$8.62\pm0.13^{\text{c}}$	$11.1\pm0.12^{\text{b}}$	$8.60\pm0.14^{\text{d}}$
PCV (%)	$35.1\pm0.51^{\circ}$	$35.5\pm0.58^{\circ}$	$38.8\pm0.74^{\texttt{a}}$	$29.5\pm0.71^{\text{d}}$	$36.3\pm0.37^{\texttt{b}}$	$29.5\pm0.66^{\text{d}}$
MCV (Fl)	$125\pm0.71^{\texttt{a}}$	$125\pm1.16^{\mathrm{a}}$	$125\pm0.75^{\mathtt{a}}$	$122\pm0.70^{\text{b}}$	$125\pm1.19^{\mathtt{a}}$	$122\pm1.08^{\rm b}$
MCH (Pg)	$38.9\pm0.63^{\mathtt{a}}$	$38.9\pm0.99^{\mathtt{a}}$	$38.4 \pm 1.09 ^{\texttt{a}}$	$35.6\pm0.71^\circ$	$38.2\pm0.97^{\mathtt{a}}$	$35.7\pm0.92^{\circ}$
MCHC (%)	$31.1\pm0.36^{\text{a}}$	$31.0\pm0.58^{\texttt{a}}$	30.7 ± 0.87^{a}	$29.2\pm0.62^{\mathrm{b}}$	30.5 ± 0.60^{a}	$29.1\pm0.79^{\text{b}}$

Table 5: The effect of Aflatoxicosis, nutritox and zeocem on some erythrogram parameters (mean \pm SE) on different groups after four weeks.

Within the same row, means with different superscripts are significantly differ among the studied groups at ($P \le 0.05$)

Table 6: The effect of Aflatoxicosis, nutritox and zeocem on leucogram parameters
(mean \pm SE) on different groups after four weeks .

Group Parameter	I	п	ш	IV	v	VI
WBC (10 ³ /µl)	$36.8\pm1.01^{\text{b}}$	$36.8\pm1.02^{\texttt{b}}$	$39.5\pm0.75^{\mathtt{a}}$	$29.6 \pm 0.75^{\circ}$	$37.9\pm0.75^{\text{ab}}$	25.85 ± 0.89^{d}
Heterophils (10 ³ /µl)	$11.3\pm0.32^{\circ}$	$11.5\pm0.30^{\text{bc}}$	$12.8\pm0.28^{\mathtt{a}}$	$9.47\pm0.34^{\text{d}}$	$12.4\pm0.27^{\text{ab}}$	8.27 ±0.36 ^e
Lymphocytes (10 ³ /µl)	23.6 ± 0.69^{a}	$23.4\pm0.74^{\mathtt{a}}$	$24.7\pm0.46^{\text{a}}$	$18.4\pm0.64^{\text{b}}$	$23.3\pm0.48^{\texttt{a}}$	16.10 ±0.45°
Monocytes (10 ³ /µl)	$1.02\pm0.07^{\texttt{a}}$	$0.96\pm0.09^{\mathtt{a}}$	$0.87\pm0.08^{\text{ab}}$	$0.82\pm0.05^{\text{ab}}$	$0.83\pm0.08^{\text{ab}}$	0.68 ± 0.08^{b}
Eosinophils (10 ³ /µl)	0.58 ± 0.08^{a}	0.66 ± 0.07^{a}	$0.78\pm0.02^{\mathtt{a}}$	$0.58\pm0.13^{\text{a}}$	0.67 ± 0.07^{a}	$0.58\pm\!0.07^a$
Basophils (10 ³ /µl)	$0.23\pm0.09^{\mathtt{a}}$	$0.22\pm0.09^{\mathtt{a}}$	$0.32\pm0.08^{\mathtt{a}}$	$0.29\pm0.01^{\mathtt{a}}$	$0.37\pm0.01^{\mathtt{a}}$	0.22±0.05ª

Within the same row, means with different superscripts are significantly differ among the studied groups at ($P \le 0.05$).

Tables 7&8 represented the hematological results after six weeks; total erythrocytic count, hemoglobin, PCV MCV, MCH and MCHC were significantly decreased in groups IV and VI when compared to control one, while groups III, V were significantly increased in total erythrocytic count, hemoglobin and PCV. The other groups of chicks were insignificantly changed in the erythrogram parameters (Table 7).

Total leucocytic count, lymphocytes and heterophils in table (8) were significantly decreased in groups IV and VI, while group III was significantly increased in those parameters. Significant monocytopenia was recorded in group VI whereas there was monocytosis in group III. Significant eosinopenia occurred only at group VI. Significant basopenia was recorded in groups IV and VI. The other groups were insignificantly changed in comparison to control.

Group Parameter	I	п	ш	IV	v	VI
RBC (10 ⁶ /µl)	$2.95\pm0.09^{\rm b}$	$2.89\pm0.06^{\rm b}$	$3.14\pm0.06^{\texttt{a}}$	2.66 ± 0.07 °	$3.02\pm0.07 \texttt{a}$	$2.43\pm0.06^{\texttt{d}}$
Hb (gm/dl)	$10.9\pm0.19^{\text{c}}$	$10.7\pm0.07^{\circ}$	$11.4\pm0.16^{\mathtt{a}}$	$8.52\pm0.19^{\text{d}}$	$10.9\pm0.05^{\text{b}}$	$7.96\pm0.50^{\text{e}}$
PCV (%)	$36.4\pm0.51^\circ$	$35.7\pm0.73^{\circ}$	$38.8\pm0.66^{\texttt{a}}$	$31.3\pm0.81^{\text{d}}$	$37.2\pm0.80^{\text{b}}$	$28.8\pm0.37^{\text{e}}$
MCV (Fl)	$123\pm0.39^{\mathtt{a}}$	$124\pm0.72^{\mathtt{a}}$	$124 \pm 1.20^{\mathtt{a}}$	$118\pm1.17^{\circ}$	123 ± 0.76^{a}	$119\pm1.37^{\rm b}$
MCH (Pg)	$36.9\pm0.98^{\mathtt{a}}$	$37.1\pm0.76^{\mathtt{a}}$	$36.3\pm0.84^{\text{ab}}$	$32.0\pm0.37^{\text{c}}$	$36.2\pm0.95^{\texttt{b}}$	$32.8\pm0.82^{\circ}$
MCHC (%)	$29.9\pm0.73^{\mathtt{a}}$	$30.0\pm0.67 \texttt{a}$	29.4 ± 0.73^{a}	27.2 ± 0.55^{b}	$29.4\pm0.67 \texttt{a}$	$27.6\pm0.57^{\mathrm{b}}$

Table 7: The effect of Aflatoxicosis, nutritox and zeocem on some erythrogramparameters (mean \pm SE) on different groups after six weeks .

Within the same row, means with different superscripts are significantly differ among the studied groups at ($P \le 0.05$).

Group Parameter	I	п	ш	IV	v	VI
WBC (10 ³ /µl)	$37.6\pm0.75^{\text{b}}$	$38.4\pm1.16^{\rm b}$	$44.3\pm0.75^{\mathtt{a}}$	$26.2\pm0.89^{\text{c}}$	38.6 ± 0.89^{b}	$22.6\pm1.01^{\text{d}}$
Heterophils (10 ³ /µl)	$12.3\pm0.37^{\text{b}}$	$12.5\pm0.48^{\text{b}}$	13.7 ± 0.29^{a}	$8.56\pm0.34^{\text{c}}$	$12.6\pm0.26^{\text{b}}$	$7.43\pm0.35^{\text{d}}$
Lymphocytes (10 ³ /µl)	$23.5\pm0.42^{\texttt{b}}$	$24.1\pm0.72^{\texttt{b}}$	$28.2\pm0.52^{\mathtt{a}}$	$16.2\pm0.36^{\text{c}}$	$24.1\pm0.69^{\text{b}}$	$14.1\pm0.69^{\text{d}}$
Monocytes (10 ³ /µl)	$0.90\pm0.09^{\text{b}}$	$0.84\pm0.06^{\text{b}}$	$1.16\pm0.12^{\mathtt{a}}$	$0.73\pm0.07^{\text{bc}}$	$0.93\pm0.09^{\text{ab}}$	$0.55\pm0.07^{\text{c}}$
Eosinophils (10 ³ /µl)	$0.67\pm0.08^{\text{ab}}$	$0.68\pm0.07^{\text{ab}}$	$0.88\pm0.01^{\texttt{a}}$	$0.53\pm0.09^{\text{bc}}$	$0.70\pm0.08^{\text{ab}}$	$0.38\pm0.07^{\texttt{c}}$
Basophils (10 ³ /µl)	0.29 ± 0.08^{ab}	$0.31\pm0.08^{\text{ab}}$	$0.44\pm0.01^{\mathtt{a}}$	$0.20\pm0.05^{\texttt{c}}$	$0.30\pm0.8^{\text{ab}}$	$0.13\pm0.05^{\texttt{c}}$

Table 8: The effect of Aflatoxicosis, nutritox and zeocem on leucogram parameters
(mean \pm SE) on different groups after six weeks .

Within the same row, means with different superscripts are significantly differ among the studied groups at ($P \le 0.05$).

Biochemical Parameters:

Biochemical changes were showed in tables 9, 10 and 11. After 2 weeks (Table 9): GGT and ALT were significantly increased in groups IV and VI when compared to control one. Meanwhile, the other groups are insignificantly changed. Total and direct bilirubin was significantly increased in groups VI and also, direct bilirubin showed significant increase in group IV when compared to control one. Meanwhile, the other groups are insignificantly changed. Concerning total protein and albumin they significantly decreased in groups IV and VI and increased in group II while, they were not changed in groups III and V in compare with control group. Globulin showed insignificantly changed in other groups compared with control group. Glucose was not changed in group III while, decreased significantly in the other groups when compared with control. Uric acid was significantly increased in groups IV and VI and Creatinine was significantly increased in group VI while the other groups are insignificantly changed compared with control.

Table 9: The effect of Aflatoxicosis, nutritox and zeocem on some serum biochemical
parameters (mean \pm SE) on different groups after two weeks .

Group						
Parameter	I	п	ш	IV	V	VI
GGT (U/I)	$27.6\pm0.70^{\rm c}$	$28.5\pm0.71^{\text{bc}}$	$27.1\pm0.45^{\text{c}}$	$30.2\pm0.54^{\text{ab}}$	$26.6\pm0.28^{\text{c}}$	$31.4\pm1.02^{\mathtt{a}}$
ALT (U/I)	$9.56\pm0.28^{\text{bc}}$	$10.2\pm0.27^{\text{b}}$	10.1 ± 0.19^{b}	11.5 ± 0.19^{a}	$9.22\pm0.15^{\rm c}$	11.8 ± 0.25^{a}
Total Bilirubin (mg/dl)	$0.36\pm0.01^{\text{b}}$	$0.37\pm0.01^{\text{b}}$	0.36 ± 0.33^{b}	$0.38\pm0.35^{\text{b}}$	$0.36\pm0.01^{\text{b}}$	$0.43\pm0.01^{\texttt{a}}$
Direct Bilirubin (mg/dl)	$0.05\pm0.01^{\text{bc}}$	$0.05\pm0.01^{\text{bc}}$	$0.05\pm0.01^{\circ}$	$0.08\pm0.01^{\texttt{a}}$	$0.03\pm0.01^{\circ}$	$0.07\pm0.01^{\text{ab}}$
Total protein (gm/dl)	$2.85\pm0.04^{\text{b}}$	$3.14\pm0.06^{\texttt{a}}$	$2.81\pm0.08^{\rm b}$	$2.44 \pm 0.11^{\circ}$	$2.82\pm0.02^{\texttt{b}}$	$2.44\pm0.13^{\circ}$
Albumin (gm/dl)	$1.66\pm0.03^{\text{b}}$	$1.86 \pm 0.03^{\text{a}}$	$1.62\pm0.06^{\text{b}}$	$1.44\pm0.07^{\circ}$	$1.69\pm0.01^{\text{b}}$	$1.37\pm0.08^{\circ}$
Globulin (gm/dl)	$1.18\ \pm\ 0.06^{ab}$	$1.28\pm0.03^{\texttt{a}}$	$1.19\pm0.03^{\text{ab}}$	$1.05\pm0.05^{\text{bc}}$	$1.13\pm0.01^{\text{bc}}$	$1.06\pm0.06^{\text{bc}}$
Cholesterol (mg/dl)	126±1.20ª	128 ± 1.06^{a}	$126\pm0.66^{\mathtt{a}}$	127 ± 1.02^{a}	$129\pm0.86^{\texttt{a}}$	$122\pm1.37^{\mathrm{b}}$
Glucose (mg/dl)	284 ± 1.32^{a}	$270\pm2.08^{\circ}$	$280\pm0.86^{\text{ab}}$	$269\pm1.90^{\circ}$	277 ± 1.15^{b}	$255\pm1.68^{\text{d}}$
Uric acid (mg/dl)	$10.5\pm0.35^{\text{c}}$	$10.6\pm0.28^{\text{bc}}$	$10.0\pm0.18^{\rm c}$	11.7 ± 0.26^{a}	$10.1\pm0.12^{\rm c}$	$11.5\pm0.52^{\text{ab}}$
Creatinine (mg/dl)	$0.36\pm0.07^{\text{b}}$	$0.42\pm0.01^{\text{b}}$	$0.41\pm0.01^{\text{b}}$	$0.42\pm0.01^{\text{b}}$	$0.44\pm0.01^{\text{b}}$	$0.48\pm0.01^{\mathtt{a}}$

Within the same row, means with different superscripts are significantly differ among the studied groups at ($P \le 0.05$).

After Four Weeks: biochemical changes were showed in table (10); GGT and ALT were significantly increased in groups IV and VI when compared to control one. Meanwhile the other groups are insignificantly changed. Total bilirubin was significantly increased in groups IV and VI while, direct bilirubin was significantly increased in groups IV and VI and significantly decreased in groups II, III, and V. Total protein, albumin and globulin were decreased in groups IV and VI when compared with control group. Globulin was significantly increased in groups II and V. Cholesterol was significantly decreased in groups IV and VI especially in group VI. Glucose was significantly decreased in groups II, IV and VI, while significantly increased in group V. Uric acid and creatinine were significantly increased in groups IV and VI, while other groups are insignificantly changed when compared to control.

Group						
Parameter	Ι	п	III	IV	V	VI
GGT (U/I)	$28.1\pm0.73^{\text{b}}$	$27.5\pm0.36^{\text{b}}$	$27.3\pm0.49^{\text{b}}$	$33.0\pm0.85^{\text{a}}$	$27.8\pm0.41^{\rm b}$	34.4± 0.89ª
ALT (U/I)	$9.96\pm0.36^{\text{b}}$	$10.4\pm0.23^{\text{b}}$	9.96 ± 0.12^{b}	$14.9\pm0.47^{\texttt{a}}$	$10.2\pm0.10^{\text{b}}$	$14.9\pm0.41^{\texttt{a}}$
Total Bilirubin (mg/dl)	$0.44\pm0.01^{\text{b}}$	$0.46\pm0.01^{\text{b}}$	$0.40 \pm 0.01 {}^{b}$	$0.56\pm0.01^{\mathtt{a}}$	$0.44\pm0.01^{\texttt{b}}$	$0.55\pm0.02^{\mathtt{a}}$
Direct Bilirubin (mg/dl)	$0.08\pm0.01^{\text{b}}$	$0.05\pm0.01^{\text{c}}$	$0.05\pm0.01^{\text{cd}}$	$0.11\pm0.01^{\texttt{a}}$	$0.03\pm0.01^{\text{d}}$	$0.13\pm0.01^{\texttt{a}}$
Total protein (gm/dl)	$3.28\pm0.05^{\mathtt{a}}$	$3.37\pm0.07^{\texttt{a}}$	$3.38\pm0.08^{\mathtt{a}}$	$2.67\pm0.11^{\text{b}}$	$3.40\pm0.07^{\texttt{a}}$	$2.70\pm0.07^{\text{b}}$
Albumin (gm/dl)	$1.90\pm0.06^{\mathtt{a}}$	$1.99\pm0.05^{\mathtt{a}}$	1.87 ± 0.04^{a}	$1.60\pm0.07^{\text{b}}$	$1.85\pm0.05^{\text{a}}$	$1.61\pm0.04^{\text{b}}$
Globulin (gm/dl)	$1.38\pm0.04^{\text{b}}$	$1.37\pm0.02^{\text{b}}$	$1.51\pm0.03^{\mathtt{a}}$	$1.07\pm0.04^{\text{c}}$	$1.55\pm0.03^{\texttt{a}}$	$1.08\pm0.03^{\circ}$
Cholesterol (mg/dl)	$137\pm1.00^{\mathtt{a}}$	$139\pm0.75^{\mathtt{a}}$	$139\pm0.95^{\mathtt{a}}$	$121\pm1.28^{\rm b}$	138 ± 0.86^{a}	$117\pm0.80^{\rm c}$
Glucose (mg/dl)	$276\pm1.70^{\mathrm{b}}$	$261\pm1.20^{\text{c}}$	$278 \pm 1.07^{\text{ab}}$	$217\pm1.01^{\text{d}}$	$279\pm0.93^{\mathtt{a}}$	$217\pm0.86^{\text{d}}$
Uric acid (mg/dl)	$9.84\pm0.24{}^{\mathrm{b}}$	$10.1\pm0.26^{\text{b}}$	$9.52\pm0.20^{\text{b}}$	$13.9\pm0.35^{\mathtt{a}}$	$9.96\pm0.27^{\text{b}}$	$14.3\pm0.27^{\mathtt{a}}$
Creatinine (mg/dl)	$0.45 \pm 0.02 ^{b}$	0.42 ± 0.02^{b}	$0.45\pm0.02^{\texttt{b}}$	0.67 ± 0.03^{a}	0.46 ± 0.01^{b}	$0.73\pm0.03^{\mathtt{a}}$

Table 10: The effect of Aflatoxicosis, nutritox and zeocem on some serum biochemicalparameters (mean \pm SE) on different groups after four weeks.

Within the same row, means with different superscripts are significantly differ among the studied groups at ($P \le 0.05$).

After Six Weeks: biochemical parameters were represented in table (11), GGT; total and direct bilirubins were significantly increased in groups IV and VI. ALT also increased significantly in groups IV and VI and significantly decreased in groups III and V. Total protein and albumin were significantly decreased in group IV and VI meanwhile, significantly increased in the other groups when compared to control. Globulin was significantly increased in group V. Cholesterol was significantly decreased in groups are insignificantly changed. Glucose was significantly decreased in groups IV and VI especially in group VI, significant increases were found in groups II and VI especially in groups IV and VI and was significantly decreased in groups III and VI especially in group VI, significant increases were found in groups III and V and increased significantly in groups IV and VI. Creatinine was significantly increased in groups IV and V and increased in groups IV and VI. Creatinine was significantly increased in groups IV and V and increased in groups IV and VI. Creatinine was significantly increased in groups IV and V and increased significantly in groups Were insignificantly changed.

Group	I	п	ш	IV	v	VI
GGT (U/I)	$28.6\pm0.52^{\rm b}$	28.6 ± 0.54^{b}	27.1 ± 0.38^{b}	$40.3\pm0.55^{\mathtt{a}}$	$27.8\pm0.31^{\text{b}}$	39.2 ± 1.01^{a}
ALT (U/I)	12.9±0.27°	$12.1\pm0.18^{\text{cd}}$	$11.1\pm0.26^{\text{de}}$	$21.7\pm0.52^{\rm b}$	$10.9\pm0.13^{\text{e}}$	$25.3\pm0.67\texttt{a}$
Total Bilirubin (mg/dl)	$0.43\pm0.02^{\circ}$	$0.46\pm0.01^{\circ}$	$0.41\pm0.01^{\circ}$	$0.88\pm0.04^{\text{b}}$	$0.44\pm0.02^{\circ}$	$1.4\pm0.10^{\mathtt{a}}$
Direct Bilirubin (mg/dl)	$0.06\pm0.01^{\circ}$	$0.05\pm0.01^{\circ}$	$0.03\pm0.01^{\circ}$	$0.11\pm0.01^{\text{b}}$	$0.04\pm0.01^{\circ}$	$0.14\pm0.02^{\mathtt{a}}$
Total protein (gm/dl)	$3.22\pm0.03^{\circ}$	$3.92\pm0.05^{\mathtt{a}}$	$3.93\pm0.05^{\mathtt{a}}$	$2.22\pm0.09^{\text{d}}$	$3.66\pm0.08^{\text{b}}$	$2.38\pm0.09^{\text{d}}$
Albumin (gm/dl)	$1.86\pm0.03^{\circ}$	$2.41\pm0.09^{\mathtt{a}}$	$2.30\pm0.05^{\text{ab}}$	$1.31\pm0.04^{\text{d}}$	$2.18\pm0.05^{\text{b}}$	$1.39\pm0.04^{\text{d}}$
Globulin (gm/dl)	$1.35\pm0.04^{\text{c}}$	$1.50\pm0.08^{\text{ab}}$	1.64 ± 0.03 a	$0.90\pm0.05^{\text{d}}$	$1.47\pm0.04^{\texttt{bc}}$	$0.98\pm0.05^{\text{d}}$
Cholesterol (mg/dl)	129±1.02b	127 ± 0.41^{b}	$142\pm0.71^{\mathtt{a}}$	$109\pm1.09^{\tt c}$	$130\pm0.86^{\text{b}}$	107±1.15°
Glucose (mg/dl)	247 ±1.28°	255 ± 1.63^{b}	$255\pm0.86^{\text{b}}$	$213\pm1.35^{\rm d}$	$269\pm0.70^{\mathtt{a}}$	$200\pm1.80^{\text{e}}$
Uric acid (mg/dl)	$8.34\pm0.18^{\text{c}}$	$8.26\pm0.19^{\text{c}}$	$6.75\pm0.19^{\text{d}}$	$13.1\pm0.38^{\text{b}}$	$6.70\pm0.13^{\text{d}}$	$15.0\pm0.25^{\mathtt{a}}$
Creatinine (mg/dl)	$0.46\pm0.01^{\rm c}$	$0.44\pm0.02^{\texttt{c}}$	$0.45\pm0.01^{\circ}$	1.16 ± 0.03^{b}	$0.45\pm0.01^{\circ}$	$1.20\pm0.01^{\mathtt{a}}$

Table 11: The effect of Aflatoxicosis, nutritox and zeocem on some serum biochemical
parameters (mean \pm SE) on different groups after six weeks .

Within the same row, means with different superscripts are significantly differ among the studied groups at ($P \le 0.05$)

Immunological Result:

The effects of aflatoxin, nutritox and zeocem on immunological parameters were evaluated and represented in table (12). Concerning levels of IgG and IgM were significantly decreased in groups IV and VI, while there were significant increases in groups III and V. TNF- α was significantly decreased in groups IV and VI, while there was significant increase in group III. IL-1, IL-6 and IL-10 were significantly decreased in groups IV and VI, while there was insignificantly changed in all tested immunological parameters.

Group Parameter	I	п	ш	IV	V	VI
IgG (mg/ml)	$1.02\pm0.01^{\rm b}$	$1.04\pm0.05^{\mathrm{b}}$	$1.20\pm0.01^{\mathtt{a}}$	$0.63\pm0.01^{\circ}$	$1.10\pm0.02^{\mathtt{a}}$	$0.65\pm0.04^{\circ}$
IgM (mg/ml)	$0.30\pm0.02^{\circ}$	$0.32\pm0.02^{\rm c}$	0.41 ± 0.24^{a}	$0.24\pm0.01^{\text{d}}$	$0.37\pm0.01^{\text{b}}$	$0.23\pm0.01^{\text{d}}$
TNF (pg/ml)	$20.5\pm0.63^{\texttt{b}}$	$21.2\pm1.34^{\rm b}$	$27.4\pm1.20^{\mathtt{a}}$	$17.9\pm0.51^{\circ}$	$26.3\pm0.36^{\text{ab}}$	$17.2\pm0.35^{\circ}$
IL-1 (pg/ml)	$16.7\pm0.19^{\mathrm{b}}$	$16.3\pm0.63^{\texttt{b}}$	$19.6\pm0.98^{\mathtt{a}}$	$13.0\pm0.24^{\circ}$	18.5 ± 0.63^{a}	$10.4\pm0.24^{\text{d}}$
IL-6 (pg/ml)	$107\pm1.69^{\circ}$	$105\pm2.13^{\circ}$	118 ± 1.97 a	65.8±1.22 ^d	$112\pm1.08^{\mathrm{b}}$	$62.6\pm0.50^{\text{e}}$
IL-10 (pg/ml)	$25.4\pm0.65^{\circ}$	$24.9 \pm 1.29^{\circ}$	35.7 ± 0.9^{a}	$22.0\pm0.56^{\text{d}}$	$30.5\pm1.30^{\text{b}}$	$20.3\pm0.44^{\text{e}}$

Table 12: The effect	Aflatoxicosis,	nutritox a	nd zeocem	on i	immunological	parameters		
(mean \pm SE) on different groups after six weeks.								

Within the same row, means with different superscripts are high significantly differ among studied groups at ($P \le 0.01$).

Histopathological Results:

Liver:

Group I: The hepatic parenchyma among all the sacrificed birds appeared normal (photo. A). **Group II**: The majority of hepatic parenchyma appeared normal with numerous bile ductules and leukocytic infiltration mainly lymphocytes in some portal areas (photo B). A few birds exhibited mild degenerative changes in the hepatic cells mainly microsteatosis.

Group III: The majority of the examined showed normal hepatic tissue. Portal and interstitial lymphocytic aggregation, hyperplastic kupffer cells slight dilatation in hepatic sinusoids also could be seen in a few birds (photo C).

Group IV: The majority of sacrificed birds restore the normal morphological features of the hepatic tissue which represented by slightly dilated sinusoids and blood vessels and apparently normal hepatic cells (photo D). A few birds had pericellular fibroblastic proliferation accompanied by numerous bile ductules and some leukocytes in the portal area.

Group V: The administration of the antimycotoxin ameliorates the majority of the hepatic lesions of sacrificed chickens of this period. A few birds still exhibited minimal lesions represented by numerous bile ductules with portal fibroblast proliferation, mild congestion and normal hepatic parenchyma (photo E).

Group VI: Sever destruction and necrosis of the hepatic parenchyma accompanied by intense congestions of blood vessels and hepatic sinusoids were common (photo F). Portal and interstitial area lymphocytic aggregations together with fibrosis and newly formed bile ductules were prevalent.

Kidneys:

Group I: The renal tissue appeared normal (photo G).

Group II: All the sacrificed chickens had normal renal parenchyma and few interstitial extravasated erythrocytes (photo H). A few birds had mild reversible degenerative changes in some renal tubules. Other birds revealed interstitial lymphocytic aggregations, mild congestions of blood vessels and capillaries and few hemorrhages.

Group III: The renal tissues of a few chickens revealed hypercellularity of some glomeruli, acute cell swelling of renal tubules and congestion (photo I).

Group IV: All the examined kidneys appeared with normal microscopic segments of nephrons and interstitium with slightly dilated glomerular spaces in a few birds (photo J).

Group V: The examined renal tissue of all sacrificed chickens had apparently normal parenchyma. A few birds revealed fibrous tissue band, tubular epithelial and regenerative attempts in some renal tubules (photo K).

Group VI: Multiple scattered areas of hemorrhages associated with necrosis of renal tubules and fibroblast proliferation were common in the sacrificed birds (photo L). Glomeruli had contracted tufts and an increase of its spaces; interstitial aggregations of lymphocytes were observed.

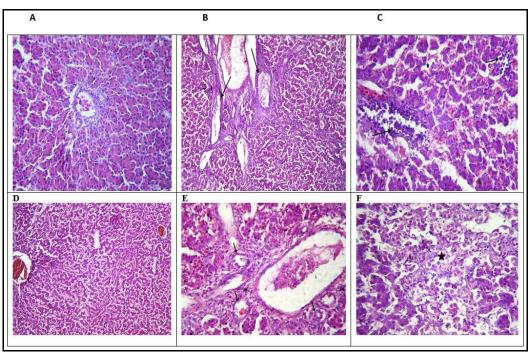

A: - Liver of chicken (Group I): Showing normal hepatic parenchyma H&E (X 1200). **B:** Liver of chicken (group II): Showing apparently normal hepatic parenchyma and numerous bile ductules and leukocytic infiltration in some portal areas (arrows). H&E (X300). **C:**- Liver of chicken (Group III): Showing portal and interstitial lymphocytic aggregation (arrows), hyperplastic kupffer cells slight dilatation in hepatic sinusoids (star). H&E (X1200). **D:** Liver of chicken (Group IV 6th week): Showing slightly dilated sinusoids and blood vessels and apparently normal hepatic cells. H&E (X300). **E:** Liver of chicken (GroupV 6th week): Showing numerous bile ductules (arrows) with portal fibroblast proliferations (arrow head), mild congestion and normal hepatic parenchyma. H&E (X 1200). **F:** Liver of chickens (Group VI 6th week): Showing severe destruction and necrosis of the hepatic parenchyma (star). H&E (X 1200).

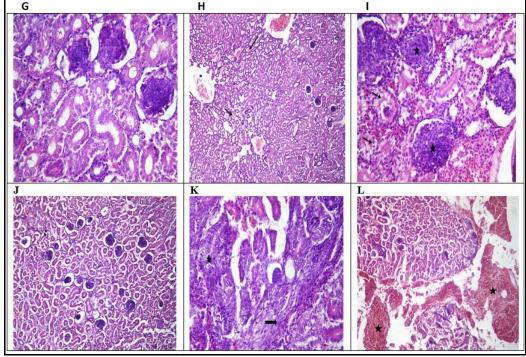

G:- Kidney of chicken (Group I): Showing normal renal parenchyma H&E (X 1200). **H:-** Kidney of chicken (Group II): Showing apparently normal renal parenchyma and few interstitial extravasated erythrocytes (arrows). H&E (X 300). **I:** Kidney of chicken (Group III): Showing hypercellularity of some glomeruli, acute cell swelling of renal tubules and congestion. H&E (X1200). **J:-** Kidney of chicken (Group IV 6th week): Showing normal renal tubules slightly dilated glomerular spaces H&E (X300). **K:-** Kidney of chicken (Group V 6th week): Showing fibrous tissue band (arrow), tubular epithelia and regenerative attempts (star) in some renal tubules H&E (1200). **L:** Kidney of chickens (Group VI 6th week): Showing intense hemorrhage (stars), necrosis of renal tubules and mild fibroblast proliferation H&E (X 300).

DISCUSSION

Poultry are considered one of the most sensitive birds to aflatoxin. Contamination of food of birds with these mycotoxins causes substantial losses among birds due to reduced rate of growth, reduced feed efficiency, marked drop in egg production and immune functions, liver damage, bile duct proliferation and most importantly decreased resistance to infectious diseases (Smith *et al.*, 1969), Pier and (Pier and Heddleston, 1970) and (Monson *et al.*, 2015). In the present work, the protective effects of zeosem and nutritox against aflatoxicosis were evaluated in chickens.

Growth performance was significantly reduced in AFB1 treated group VI compared to the control. Results showed significantly decreased final weight, body weight gain, and bad FCR in AFB1 treated group VI compared to the control. This harmful influence on growth performance is in harmony with the results reported by other studies (Hedayati et al., 2014), (Hussain et al., 2008), and (Gowda et al., 2009). The negative effect of AFB1 might be due to its damaging effects on carbohydrate, protein, lipid metabolism that results in poor energy utilization (Tessari et al., 2010). Aflatoxins metabolites cause liver damage, and reduction in pancreatic digestive enzymes that impair nutrients absorption leading to reduction in feed consumption and poor performance (Nazarizadeh and Pourreza, 2019). The present data revealed that either Zeocem treated group II or Nutritox treated group III differed significantly from the control group I in final weight, body weight gain, and FCR. This agrees with previous study by Abdalla et al. (Abdalla, 2012) who observed a non-significant effect of Nutritox on poultry FCR in control diet. In addition, Uriyanghai (Uriyanghai, 2016) showed that addition of Zeolite to control diet did not affect chickens performance. Our results revealed significant improvements in final weight, body weight gain, and FCR in Nutritox/AFB1 treated group V compared to Zeocem/AFB1 treated group IV. Supplementing Nutritox to AFB1 contaminated ration partially reduced the negative effects of AFB1 on growth performance of broilers in the present study. Abdalla et al. obtained the same result (Abdalla, 2012). The role of Nutritox to relive AFB1 toxic effect may be its adsorption mechanism(YAsUDA and Taga, 1980). Its L-bacterial fermentation extract (YAsUDA and Taga, 1980). It is bacterial ingredients can colonize chick's intestinal tract and secrete active substances that degrade AFs in ration, or decrease AFs absorption (Fan et al., 2013). Our findings also is in agreement with previous research that indicated Zeolite did not ameliorate the toxic effect of AFB1 in chickens diet (Sova et al., 1991), and, (Vekiru et al., 2015). This negative result may be because Zeolite was ineffective in AFB1 binding (Vekiru et al., 2015).

Evaluation of hemogram revealed significant changes only in chickens fed a ration supplemented with aflatoxin, while in groups that fed zeosem, nutritox, aflatoxin with zeosem or nutritox there were no significant changes along the experimental period. The picture of erythron mass in the present work after administration of aflatoxin was normocytic normochromic anemia at the 2nd week. Anemia in the 2nd week may be occurred due to the effect of aflatoxin on red cells or may be due to suppression of the bone marrow stem cell activity by the mycotoxin (myelotoxicity). Similar results were recorded by Tung (Tung *et al.*, 1975) who explained that aflatoxin associated anemia is due to decrease the life span of RBCs and by Murugesan (Murugesan et al., 2015). In the 4th and 6th week microcytic hypochromic anemia developed; this may be due to nutritional iron deficiency as a result of intestinal lesions and this also was noticed by Huff (Huff *et al.*, 1986) who mentioned that marked decline in PCV and Hb levels happened when broilers received 5 ppm of aflatoxin, They explained the decrease in occurred due to aflatoxin-induced cumulative toxicity. The rapid changes in PCV and Hb

levels induced by aflatoxin may be due to an inhibition of hematopoiesis in addition to defective hematopoiesis. Also, Jain (Jain, 1986) proved that in chronic toxicity; microcytic hypochromic anemia developed because the red cell life span is slightly shortened and there is no compensatory increase in red cell production. Abdel-Wahhab (Abdel-Wahhab et al., 2002) reported that microcytic hypochromic anemia occurred due to many factors such as inhibition of protein synthesis as evidenced by lower serum albumin (JJ, 1989), decrease of the total iron binding capacity (Harvey et al., 1991) and the hemopoietic cellular defects of aflatoxin (Abdel-Wahhab et al., 2002), (Van Vleet and Ferrans, 1992). Our results are in accordance with Ibtisam and Raghab (RR, 1997) and Oguz et al., (Oguz et al., 2000) as they reported that aflatoxicosis in broiler chickens caused microytic hypochromic anemia. Groups treated with nutritox and nutritox and aflatoxin showed erythrocytosis and also increases hemoglobin and PCV at 4 and 6 weeks, which may be attributed to the fact that, the probiotics used (lactobacillus acidophillus) increased the blood parameter values as a result of hemopiotic stimulation. These results matched the results of (SARMA et al., 2003); (Manohar, 2005), and (Kumar et al., 2006). Concerning total and differential leucocytic count there were leucopenia, lymphocytopenia and heteropenia in aflatoxin treated chicks. This result may be attributed to the toxic effect of aflatoxin on the circulating cells, sequestration of cells in the tissue and/or effect of aflatoxin on bone marrow and lymphoid tissue this result and explanation agree with earlier studies made by (Yaman et al., 1988), (RR, 1997), (Kececi et al., 1998). Who observed regression of the bursa of fabricius in young broilers exposed to aflatoxin. Also, (Espada et al., 1992) recorded that chickens administered 0.2 and 3 µg aflatoxin B1 (afb1) / g bodyweight for 21 days showed cellular diminution in the medulla of bursa of Fabricius as well as significant decreases in the absolute weights of bursa of Fabricius and spleen. (Dönmez et al., 2012) recorded significant reduction in erythrocyte count, leukocyte count, hemoglobin, and hematocrit levels with aflatoxin. It is important to note that histopathological examination performed on chicks of this group demonstrated lymphocytic infiltration in almost all of the examined organs. This result disagrees with (Sova *et al.*, 1991) who reported that leucocytosis was prominent in broiler treated with 2.5 ppm aflatoxin due to lymphocytosis and heterophilia and this difference may be attributed to differences in dose, duration of administration, type of aflatoxin and the breed of chickens. Chicks treated with zeocem (chemical synthetic antimycotoxin) and aflatoxin showed leucopenia, which in our opinion may be occurred due to the effect of aflatoxin that produced, since zeocem did not affect the toxin. Group treated with nutritox showed leukocytosis at 6 weeks, which may be attributed to lymphocytosis, which may be due to immunostimulatory activity of nutritox this result was in agreement with (Piard and Desmazeaud, 1991). Increase activities of serum GGT and ALT is accompanied with hepatocellular damage Even though, they are not liver specific in birds (Coles, 1986). The present study showed that aflatoxin induced significant increase in GGT and ALT, which may be due to the effect of aflatoxin on liver and heart. These results nearly similar to those reported by (Arshad et al., 1993), (Nath et al., 1996) and (Yang et al., 2012). Also, increased serum total bilirubin was observed in birds fed aflatoxin diet which may be due to bile duct hyperplasia. This result is in agreement with (Rizvi and Shakoori, 2000) and (Soliman et al., 2008). Our results confirmed histopathologically by degeneration and necrosis of hepatocytes with mononuclear leukocytes and heterophil infiltration. Meanwhile the liver transaminases were within normal values in groups treated with aflatoxin and nutritox, which means that nutritox has the ability to antagonize the side effects of aflatoxin. This conclusion approved histopathologically by the apparently normal hepatic tissues at 6th week. Serum total protein, albumin and globulin were significantly decreased after 4 weeks in aflatoxin administrated group. This result may be due to decrease feed intake, utilization by intestine and metabolism by liver in addition to the effects of the toxin on the kidneys, which leads to descending albumin. (Lafarge and Frayssinet, 1970) explained hypoproteinemia and hypoalbuminemia as aflatoxin inhabit RNA polymerase and subsequently protein synthesis. Quezada et al., (Quezada *et al.*, 2000) stated that Serum total protein is considered as a marker of protein synthesis, and the hypoproteinemia generated by aflatoxin may contribute to the decline of immunoglobulins. The occurrence of this hypoproteinemia may be attributed to damage of endothelium of glomerular tuft or most likely associated with inhibition of protein synthesis in the liver (Tung *et al.*, 1975). This indicated histopathologically by diffuse hydropic degeneration and necrotic changes of tubular epithelium. Our results are in agreement with (Oguz et al., 2000), (Quezada *et al.*, 2000), (Rosa *et al.*, 2001) and (Magnoli *et al.*, 2017) as they reported hypoproteinemia and hypoalbuminemia with aflatoxicosis.

Histopathological findings revealed presence of sever destruction and necrosis in the hepatic parenchyma and intense congestion of glomerular blood vessels and inter tubular capillaries with lymphocytic aggregations together with fibrosis could be seen inside lumina of collecting tubules. Our histopathological results were in agreement with that reported by (Ortatalli *et al.*, 2005) and (Karimy *et al.*, 2017) as they reported hepatomegaly, hydropic degeneration of liver, hyperplasia of bile duct, fatty liver, and periportal fibrosis in addition to vaculation of renal epithelium in chickens given aflatoxin by different doses. This can support the observed hypoprotinemia. Groups treated with zeocem, fungus (aflatoxin) showed significant reductions in total protein, and albumin, which may be attributed to failure of zeocem to eliminate the fungus, and so aflatoxin, produced and performed its effect.

Total protein, albumin and globulin increased at 4, 6 week in group treated with nutritox and group treated with nutritox and aflatoxin due to the protective effect of nutritox may be attributed to its antioxidants effect, where nutritox prevent free radical formation and intervention to neutralize existing free radicals (Abe *et al.*, 1995).

Concerning serum cholesterol there were a significant decrease in cholesterol level in group treated with fungus (aflatoxin) and zeocem and group treated with fungus (aflatoxin) alone. This result may be due to inhibition of cholesterol biosynthesis, with liver involvement and perhaps a shift of concentration from blood to liver. This result agrees with (Oguz *et al.*, 2000); (Zhao *et al.*, 2010). More explanations presented by (Manning and Wyatt, 1984) who reported that cholesterol is synthesized primarily in the liver, and aflatoxin has been shown to competitively inhibit mitochondria transport carrier proteins that could result in decreased energy for cholesterol synthesis. Cholesterol biosynthesis also requires a specific sterol carrier protein that binds squalene and sterol precursors of cholesterol and activates the microsomal enzymatic steps of cholesterol synthesis (Nes, 2011). Decreased sterol carrier protein occurred due to decreased protein synthesis.

Group treated with nutritox only showed increase in cholesterol level at 6 weeks. This is due to the presence of proplyne glycol, which is consider a source of energy. Proplyne glycol increase cholesterol level by inhibition of adipose adenylate cyclase activity and lipolysis by elevated insulin concentration this result reported by (Juchem *et al.*, 2004) more explanation by (•Stephenson KA, 1997) which reported that increase cholesterol level due to increase non estrified fatty acid or B-hydroxybutric acid in blood as result of presence of proplyne glycol in diet.

Regarding to the effect of the mentioned treatments on serum glucose level, there was decrease in group treated with fungus (aflatoxin) and zeocem, and group treated with fungus (Aflatoxin) alone. This result matches with (Panda *et al.*, 1987) and (Zhao *et al.*,

2010). This due to the aflatoxin induced liver injury probably induces glycogen synthesis in the liver by inhibiting phosphorylase or by stimulating glycogen synthetase resulting in low levels of glucose in the aflatoxin fed quail. In-group treated with nutritox alone or group treated with nutritox and aflatoxin there is increase of glucose level at 4 and 6 weeks. This due to presence of propylene glycol in nutritox as a source of energy which lead to increase glucose level as propylene glycol is a glucogenic precursor, which is quickly absorbed from the intestinal wall or partly transformed to propionate before being absorbed and converted to glucose (Nielsen and Ingvartsen, 2004). Grummer *et.al.*, (Grummer, 1993) noted a significant increase in blood glucose concentration after glycol treatment.

In the present work Aflatoxin affect the renal tissue leading to renal damage. This effect was <u>clearly</u> investigated by both clinical and histopathlogical means. This renal damage was indicated by the increase in serum uric acid and creatinine. Uric acid is the primary catabloic product of protein, non-protein nitrogen and purines in birds (Rock *et al.*, 2013). Hyperurecemia in birds occur with starvation, gout, some medications, massive tissue destruction and renal diseases (Coles, 1986) and (Pham *et al.*, 2014).

Creatinine is not a major non-protein nitrogen component of avian blood (Bell and Freeman, 1971). Some investigators think that serum creatinine may become elevated in birds with renal diseases but less reliably than uric acid (George et al., 2006). In the present study aflatoxin produce increase in both uric acid and creatinine. These results were agree with those reported by (El-Shewy *et al.*, 1997) and differ from those reported by (Kececi *et al.*, 1998) and (Oguz *et al.*, 2000) as they reported decrease in both serum uric acid and creatinine during aflatoxicosis. The differences may be due to differences in dose and duration of treatment.

Such biochemical change in present work is an outcome of nephropathy. Nephropathy is manifested by diffuse sub-capsular and serrosal hemorrhage together with focal necrosis of tubules, focal proliferation of fibroblast, contracted glomerular tufts and dilations of glomeruli spaces were prevalent. Cystic dilations of some renal tubules that contained erythrocytes were observed.

The nephrotoxicity of aflatoxin was apparent in this study from increased serum levels of uric acid and creatinine, tubule-nephrosis and necrotic changes, which were observed histopathologically in most of the renal tissues. This increase in uric acid level and creatinine was sensitive indicator of aflatoxicosis. Combined treatment with zeocem and fungus (aflatoxin) caused increase in uric acid and creatinine values. The histopathological results of the renal tissues in chicks treated with fungus (aflatoxin) and zeocem showed focal areas of coagulative necrosis and replacement of tissues with mononuclear cells. While, there were no changes occurred at treatment with nutritox with fungus. Kaki et al., (Kaki *et al.*, 2012) recorded inhibitory activity of zeolites against different fungi including aspergillus flavus and aspergillus parasiticus. The histopathological results showed normal architecture of renal tissues in chicks treated with fungus (aflatoxin) and zeocem at the end of experiment.

In group treated with nutritox alone there was a decrease in uric acid level. This is due to presence of Lipase and protease enzymes, supplementation of these enzymes lead to reduce concentration of blood uric acid (Swennen *et al.*, 2005) who suggested that enzymes contained in nutritox (Lipase and protease) preparation increased nutrient metabolism, particularly protein anabolism of birds, therefore, promoting the growth of chickens.

Immunoglobulin (G, M) in the present work was decreased in aflatoxin treated group and in aflatoxin and zeocem treated group. This may be due to Immunosuppression caused by aflatoxin toxicity. (Agag, 2004)concluded that exposure of chicken to aflatoxin

suppress immunoglobulin bearing cells of bursa. Apart from this, aflatoxin also causes aplasia of the thymus, spleen, and bursa Fabricious in chicken, whereas larger quantities (0.6-10 ppm) cause the suppression of class G and M immunoglobulins during immunization (Karaman et al., 2005). Agha *et al.*, (Yunus *et al.*, 2011) reported that aflatoxicosis decreased the weight of bursa and thymus. Bondy and Pestka (Bondy and Pestka, 2000) concluded that mycotoxicosis suppress both innate and adaptive immunity.

Immunoglobulin levels in nutritox and aflatoxin and nutritox treated groups were insignificantly increased in comparing with control, where nutritox could prevent the immunosuppression effect of aflatoxin. In the same line, (Casas and Dobrogosz, 2000) recorded immunostimulant effects of lactobacillus spp. by enhanceing the phagocytosis of peritoneal macrophages and regulate immune function. Concerning serum interleukins 1, 6, 10 (IL1, 6, 10) and tumor necrosis factor-alpha (TNF- α) there were a significant decrease in their level in group treated with aflatoxin and zeocem, and group treated with aflatoxin alone. This result may be due to Tumor necrosis factor- α is a potent immunoregulatory cytokine produced by several types of cells, especially macrophages which augments the production of other cytokines as well as enhances polymorphnuclear leukocytes (PMNLs) functions, including O2 and H2O2 production and causes leukocyte adhesion and infiltration (Feuerstein et al., 1994) and (Roilides et al., 1998). Additionally , TNF- α stimulates PMNLs to damage aspergillus hyphae, enhances phagocytosis , augments PMNLs oxidative respiratory burst and degranulation and its role in the immune response to bacterial and certain fungal, viral, and parasitic invasions as well as its role in the necrosis of specific tumors (Tracey and Cerami, 1990); (Roilides et al., 1998) and (Filler et al., 2005). At the end of this study, the examined serum samples taken from group treated with aflatoxin and zeocem, and group treated with aflatoxin alone expressed highly significant reduction of TNF- α release. In parallel to this respect (Dugyala et al., 1994); (Adrian et al., 1998) had demonstrated that inhibitory effects of aflatoxin on macrophage mediators could be a result of suppressed proliferation of the granulocyte-macrophage(GM) progenitor cells to granulocyte, macrophage and GMcolonies which primes macrophage to release proinflamatory mediators including IL (1, 6,10) and TNF- α . Hence, co-treatment of nutritox with a flatoxin appears to enhance the production of TNF-α because the ability of the included probiotic bacteria (Lactobacillus strains) to bind with aflatoxin (Peltonen et al., 2000). Group treated with nutritox and group treated with nutritox and aflatoxin showed increases in IL (1, 6, and 10) and TNF- α levels. This due to that nutritox can act as immunomodulatory agent by activating specific and non-specific host immune responses in chicks, which in turn help in prevention and control of various infectious diseases this result is reported by (Fuller, 2012) and (Koenen et al., 2004).

Conclusion

From the result of the research, it can be concluded that mycotoxicosis is one of the dangerous diseases that can result in great losses in poultry production. Antimycotoxin feed additives have a positive role and it must be added to the feed. Adding nutritox as antimycotoxin feed additive (biological synthetic) protects the chicks from the negative effect of mycotoxins. We found that the addition of zeocem as antimycotoxin feed additives (chemical synthetic) did not perform the desired effect in comparison with the nutritox (biological synthetic).

REFERENCES

- Abdalla, O.A., Ahmed, T.H.I., Almesalamy, M.M. (2012). Pathological and biochemical changes induced by aflatoxin in chickens and atrial for treatment using lactobacillus acidophilus. Assiut Veterinary Medicine Journal *58*, 74-82.
- Abdel-Wahhab, M., Nada, S., and Khalil, F. (2002). Physiological and toxicological responses in rats fed aflatoxin-contaminated diet with or without sorbent materials. Animal Feed Sci. and Techn. 97, 209-219.
- Abe, F., Ishibashi, N., and Shimamura, S. (1995). Effect of administration of bifidobacteria and lactic acid bacteria to newborn calves and piglets. J. of dairy sci. 78, 2838-2846.
- Adrian, L.J.R., Grazziutti, M.L., Rex, J.H., and Anaissie, E.J. (1998). The potential role of cytokine therapy for fungal infections in patients with cancer: is recovery from neutropenia all that is needed? Clinical infectious diseases *26*, 1270-1278.
- Agag, B. (2004). Mycotoxins in foods and feeds: 1-aflatoxins. Ass. Univ. Bull. Environ. Res 7, 173-205.
- Allain, C.C., Poon, L.S., Chan, C.S., Richmond, W., and Fu, P.C. (1974). Enzymatic determination of total serum cholesterol. Clin. Chem. 20, 470-475.
- Arshad, S., Khan, M., Siddique, M., and Javed, M. (1993). Studies on enzyme level and residual effects of aflatoxins in experimentally-induced mycotoxicosis in broiler chicks. Ind. Vet. J. 70, 898-902.
- Bablok, W., Passing, H., Bender, R., and Schneider, B. (1988). A general regression procedure for method transformation. Application of linear regression procedures for method comparison studies in clinical chemistry, Part III. Clin. Chem. and Lab. Med. 26, 783-790.
- Beach, E.F., and Turner, J.J. (1958). An enzymatic method for glucose determination in body fluids. Clin. Chem. 4, 462-475.
- Bell, D.J., and Freeman, B.M. (1971). Physiology and biochemistry of the domestic fowl. Volumes 1, 2, 3 (London, UK, Academic Press, Inc.).
- Bhat, R., Rai, R.V., nd Karim, A.A. (2010). Mycotoxins in food and feed: present status and future concerns. Comp. rev. in food sci. and food safety 9, 57-81.
- Bondy, G.S., and Pestka, J.J. (2000). Immunomodulation by fungal toxins. J. of Toxicol. and Environ. Health Part B: Critical Reviews *3*, 109-143.
- Brady, W. (1968). Measurements of some poultry performance parameters. Vet Rec 88, 245-260.
- Casas, I.A., and Dobrogosz, W.J. (2000). Validation of the probiotic concept: Lactobacillus reuteri confers broad-spectrum protection against disease in humans and animals. Microbial. ecol. in health and disease *12*, 247-285.
- Cervino, C., Knopp, D., Weller, M.G., and Niessner, R. (2007). Novel aflatoxin derivatives and protein conjugates. Molecules *12*, 641-653.
- Coles, E. (1986). Veterinary clinical Pathology 4th ed WB Saunders company Philadelphia. London, Toronto, Mexico, Riodejenario, Sydney, Tokyo & Hong Kong, 136-170.
- Daković, A., Matijašević, S., Rottinghaus, G.E., Ledoux, D.R., Butkeraitis, P., and Sekulić, Ž. (2008). Aflatoxin B1 adsorption by natural and copper modified montmorillonite. Colloids and Surfaces B: Biointerfaces 66, 20-25.
- Dönmez, N., Dönmez, H., Keskin, E., and Kısadere, I. (2012). Effects of aflatoxin on some haematological parameters and protective effectiveness of esterified glucomannan in Merino rams. The Scientific World Journal 2012.

- Dugyala, R.R., Kim, Y.-W., and Sharma, R.P. (1994). Effects of aflatoxin B1 and T-2 toxin on the granulocyte-macrophage progenitor cells in mouse bone marrow cultures. Immunopharmacology 27, 57-65.
- El-Nekeety, A.A., Salman, A.S., Hathout, A.S., Sabry, B.A., Abdel-Aziem, S.H., Hassan, N.S., and Abdel-Wahhab, M.A. (2017). Evaluation of the bioactive extract of actinomyces isolated from the Egyptian environment against aflatoxin B1-induce cytotoxicity, genotoxicity and oxidative stress in the liver of rats. Food and Chem. Toxicol. 105, 241-255.
- El-Shewy, E., Ashoub, M., and El-Hoshy, S. (1997). Toxicity of aflatoxin and ochratoxin and thier residues in some animal products [broiler, layer, duck, buffalo]. Alex. J. of Vet. Sci. (Egypt): 13 219-231
- Espada, Y., Domingo, M., Gomez, J., and Calvo, M. (1992). Pathological lesions following an experimental intoxication with aflatoxin B1 in broiler chickens. Res.in Vet. Sc. 53, 275-279.
- Fan, Y., Zhao, L., Ma, Q., Li, X., Shi, H., Zhou, T., Zhang, J., and Ji, C. (2013). Effects of Bacillus subtilis ANSB060 on growth performance, meat quality and aflatoxin residues in broilers fed moldy peanut meal naturally contaminated with aflatoxins. Food and chem. toxicol. 59, 748-753.
- Feldman, B.F., Zinkl, J.G., Jain, N.C., and Schalm, O.W. (2000). Schalm's veterinary hematology (Philadelphia: Lippincott Williams & Wilkins).
- Feuerstein, G., Liu, T., and Barone, F. (1994). Cytokines, inflammation, and brain injury: role of tumor necrosis factor-alpha. Cerebrovascular and brain metabolism reviews 6, 341-360.
- Filler, S.G., Yeaman, M.R., and Sheppard, D.C. (2005). Tumor necrosis factor inhibition and invasive fungal infections. Cli.infec. dis. 41, S208-S212.
- Fuller, R. (2012). Probiotics: the scientific basis (Springer Science & Business Media).
- Galvano, F., Piva, A., Ritieni, A., and Galvano, G. (2001). Dietary strategies to counteract the effects of mycotoxins: a review. J. of food prot. 64, 120-131.
- George, A., Balachandran, C., Manohar, B.M., Raj, G.D., and Kirubakaran, J. (2006). Pathological changes in broiler chicken exposed to sublethal doses of aflatoxin in broiler chicken. Paper presented at: Compendium of invited papers and abstracts and souvenir, XIII Indian Association of Veterinary Pathologist Conference: 27-29.
- Giambrone, J.J., and Clay, R.P. (1986). Vaccination of day-old broiler chicks against Newcastle disease and infectious bursal disease using commercial live and/or inactivated vaccines. Avian diseases 30, 557-561.
- Gornall, A.G., Bardawill, C.J., and David, M.M. (1949). Determination of serum proteins by means of the biuret reaction. J.of biol. chem. 177, 751-766.
- Gowda, N.K., Ledoux, D.R., Rottinghaus, G.E., Bermudez, A.J., and Chen, Y.C. (2009). Antioxidant efficacy of curcuminoids from turmeric (Curcuma longa L.) powder in broiler chickens fed diets containing aflatoxin B 1. Brit. J. of Nut. 102, 1629-1634.
- Grummer, R.R. (1993). Etiology of lipid-related metabolic disorders in periparturient dairy cows. J. of dairy sci. 76, 3882-3896.
- Gutleb, A., Caloni, F., Giraud, F., Cortinovis, C., Pizzo, F., Hoffmann, L., Bohn, T., and Pasquali, M. (2015). Detection of multiple mycotoxin occurrences in soy animal feed by traditional mycological identification combined with molecular species identification. Toxicol. rep. 2, 275-279.
- Harrison, G.J., and Harrison, L.R. (1986). Clinical avian medicine and surgery: including aviculture (Saunders) Company. Philadelphia, London.Toronto.40:850-855.

- Harvey, R., Kubena, L., Phillips, T., Corrier, D., Elissalde, M., and Huff, W. (1991). Diminution of aflatoxin toxicity to growing lambs by dietary supplementation with hydrated sodium calcium aluminosilicate. Am. J. of Vet. Res. 52, 152-156.
- Hedayati, M., Manafi, M., and Yari, M. (2014). Aflatoxicosis in broilers: efficacy of a commercial Mycotoxin binder on performance and immunity parameters. Int. J. Ecosyst *4*, 176-183.
- Huff, W.E., Kubena, L.F., Harvey, R.B., Corrier, D.E., and Mollenhauer, H.H. (1986). Progression of Aflatoxicosis in Broiler Chickens. Poul. Sci. 65, 1891-1899.
- Hussain, Z., Khan, M.Z., and Hassan, Z. (2008). Production of aflatoxins from Aspergillus flavus and acute aflatoxicosis in young broiler chicks. Pak. J. Agri. Sci. 45, 95-102.
- Jain, N.C. (1986). Schalms' Veterinary Hematology. 4th ed. Lee and Febiger, Philadelphia, U. S. A. 202-204.
- Juchem, S., Santos, F., Imaizumi, H., Pires, A., and Barnabe, E. (2004). Production and Blood Parameters of Holstein Cows Treated Prepartum with Sodium Monensin or Propylene Glycol1. J. of dairy sci. 87, 680-689.
- Kaki, S., Moeni, M., and Cheragi, J. (2012). Effects of zeolite and mycosorb on serum biochemical and hematological parameter of broilers chicken aflatoxicosis. J. Blood Lymph,(2) 2, 2-4.
- Karaman, M., Basmacioglu, H., Ortatatli, M., and Oguz, H. (2005). Evaluation of the detoxifying effect of yeast glucomannan on aflatoxicosis in broilers as assessed by gross examination and histopathology. Brit. Poul. Sci. 46, 394-400.
- Karimy, M., Sutrisno, B., Agus, A., Suryani, A., Istiqomah, L., and Damayanti, E. (2017). Aflatoxin effect on erythrocyte profile and histopathology of broilers given different additives. Paper presented at: IOP Conference Series: Earth and Environ.Sci. (IOP Publishing).
- Kececi, T., Oguz, H., Kurtoglu, V., and Demet, O. (1998). Effects of polyvinylpolypyrrolidone, synthetic zeolite and bentonite on serum biochemical and haematological characters of broiler chickens during aflatoxicosis. Brit. Poul. Sci. 39, 452-458.
- Knight, J.A., Anderson, S., and Rawle, J.M. (1972). Chemical basis of the sulfo-phosphovanillin reaction for estimating total serum lipids. Clin. chem. 18, 199-202.
- Koenen, M., Kramer, J., Van Der Hulst, R., Heres, L., Jeurissen, S., and Boersma, W. (2004). Immunomodulation by probiotic lactobacilli in layer-and meat-type chickens. Brit.Poul. Sci. 45, 355-366.
- Kumar, R., Mukherjee, S.C., Prasad, K.P., and Pal, A.K. (2006). Evaluation of Bacillus subtilis as a probiotic to Indian major carp Labeo rohita (Ham.). Aquac. Res. 37, 1215-1221.
- Laemmli, U.K. (1970). Cleavage of structural proteins during the assembly of the head of bacteriophage T4. Nature 227, 680.
- Lafarge, C., and Frayssinet, C. (1970). The reversibility of inhibition of RNA and DNA synthesis induced by aflatoxin in rat liver. A tentative explanation for carcinogenic mechanism. Int. j.of cancer *6*, 74-83.
- Larsen, K. (1972). Creatinine assay by a reaction-kinetic principle. Clinica chimica acta; Int. j. of clin. chem. 41, 209-217.
- Larsson, A., Balow, R.M., Lindahl, T.L., and Forsberg, P.O. (1993). Chicken antibodies: taking advantage of evolution--a review. Poult Sci 72, 1807-1812.
- Magnoli, A., Monge, M., Miazzo, R., Cavaglieri, L., Magnoli, C., Merkis, C., Cristofolini, A., Dalcero, A., and Chiacchiera, S. (2011). Effect of low levels of aflatoxin B1 on performance, biochemical parameters, and aflatoxin B1 in broiler

liver tissues in the presence of monensin and sodium bentonite. Poul. sci. 90, 48-58.

- Magnoli, A., Rodriguez, M., Pereyra, M.G., Poloni, V., Peralta, M., Nilson, A., Miazzo, R., Bagnis, G., Chiacchiera, S., and Cavaglieri, L. (2017). Use of yeast (Pichia kudriavzevii) as a novel feed additive to ameliorate the effects of aflatoxin b1 on broiler chicken performance. Mycot. res. 33, 273-283.
- Manafi, M., Hedayati, M., and Yari, M. (2014). Aflatoxicosis and Herbal Detoxification: The Effectiveness of Thyme Essence on Performance Parameters and Antibody Titers of Commercial Broilers Fed Aflatoxin B 1. Res. in Zool. 4, 43-50.
- Manning, R., and Wyatt, R. (1984). Toxicity of Aspergillus ochraceus contaminated wheat and different chemical forms of ochratoxin A in broiler chicks. Poul. Sc. 63, 458-465.
- Manohar, M. (2005). Probiotics and spirulina as a source of immunostimulants and growth factors in common carp. Ph.D. thesis, Manonmaniam Sundaranar Univ., Tamilnadu, India. 3:102-110.
- Mepham, B.L. (1991). Theory and practice of histological techniques, 3rd ed. J. D. Bancroft, A. Stevens (Eds). Churchill Livingstone, Edinburgh, 1990. No. of pages: 740. Price: £55. ISBN: 0 443 03559 8. The J. of Path. 164, 281-281.
- Monson, M., Coulombe, R., and Reed, K. (2015). Aflatoxicosis: Lessons from Toxicity and Responses to Aflatoxin B1 in Poultry. Agric. 5, 742.
- Muhammad, I., Sun, X., Wang, H., Li, W., Wang, X., Cheng, P., Li, S., Zhang, X., and Hamid, S. (2017). Curcumin successfully inhibited the computationally identified CYP2A6 enzyme-mediated bioactivation of aflatoxin B1 in arbor acres broiler. Fron. in pharma. 8, 143.
- Murugesan, G.R., Ledoux, D.R., Naehrer, K., Berthiller, F., Applegate, T.J., Grenier, B., Phillips, T.D., and Schatzmayr, G. (2015). Prevalence and effects of mycotoxins on poultry health and performance, and recent development in mycotoxin counteracting strategies. Poult. Sci. 94, 1298-1315.
- Nath, R., BISOL, P., Mohapatra, M., and MISHRA, S. (1996). Effect of livol powder on serum enzymes of birds affected by aflatoxin. Ind. vet. j. 73, 304-308.
- Nazarizadeh, H., and Pourreza, J. (2019). Evaluation of three mycotoxin binders to prevent the adverse effects of aflatoxin B1 in growing broilers. J. of Appl. Ani. Res. 47, 135-139.
- Nemati, Z., Karimi, A., and Besharati, M. (2015). Impact of Aflatoxin Contaminated Feed and Yeast Cell Wall Supplementation on Immune System in Broiler Chickens. Paper presented at: Proceedings of International Conference on Innovations in Chemical & Agricultural Engineering: 119-121.
- Nes, W.D. (2011). Biosynthesis of cholesterol and other sterols. Chemical reviews 111, 6423-6451.
- Nielsen, N.I., and Ingvartsen, K.L. (2004). Propylene glycol for dairy cows: A review of the metabolism of propylene glycol and its effects on physiological parameters, feed intake, milk production and risk of ketosis. Ani. Feed Sci. and Technol. 115, 191-213.
- NRC (1994). Nutrient Requirements of Poultry. (9th rev. Ed.). National Research Council National Academy Press. Washington, D.C., USA.
- Oguz, H., Kececi, T., Birdane, Y., Önder, F., and Kurtoglu, V. (2000). Effect of clinoptilolite on serum biochemical and haematological characters of broiler chickens during aflatoxicosis. Res. in Vet. Sci. 69, 89-93.

- Onwurah, F., Okejim, J., and Amaefula, K. (2013). Effect of yeast as water additive in the management of litter in the production starter broiler. Asian. J. Nat. Appl. Sci. 2, 127-130.
- Ortatatli, M., Oğuz, H., Hatipoğlu, F., and Karaman, M. (2005). Evaluation of pathological changes in broilers during chronic aflatoxin (50 and 100 ppb) and clinoptilolite exposure. Res. in Vet. Sci. 78, 61-68.
- Panda, B., Praharaj, N., Johri, T., and Sah, R. (1987). Experimental aflatoxicosis in Japanese quails: Evidence of some biochemical changes. Indian J. Poult. Sci. 22, 359-362.
- Peltonen, K.D., El-Nezami, H.S., Salminen, S.J., and Ahokas, J.T. (2000). Binding of aflatoxin B1 by probiotic bacteria. J.of the Sci. of Food and Agric. 80, 1942-1945.
- Pham, A.Q., Doan, A., and Andersen, M. (2014). Pyrazinamide-induced hyperuricemia. Pharmacy and Therapeutics 39, 695.
- Piard, J., and Desmazeaud, M. (1991). Inhibiting factors produced by lactic acid bacteria. 1. Oxygen metabolites and catabolism end-products. Le lait 71, 525-541.
- Pier, A.C., and Heddleston, K.L. (1970). The effect of aflatoxin on immunity in turkeys.I. Impairment of actively acquired resistance to bacterial challenge. Avian diseases 14, 797-809.
- Pimpukdee, K., Kubena, L., Bailey, C., Huebner, H., Afriyie-Gyawu, E., and Phillips, T. (2004). Aflatoxin-induced toxicity and depletion of hepatic vitamin A in young broiler chicks: Protection of chicks in the presence of low levels of NovaSil PLUS in the diet. Poult. Sci. 83, 737-744.
- Quezada, T., Cuellar, H., Jaramillo-Juarez, F., Valdivia, A., and Reyes, J. (2000). Effects of aflatoxin B1 on the liver and kidney of broiler chickens during development. Comparative Biochemistry and Physiology Part C: Pharmacology, Toxicology and Endocrinology 125, 265-272.
- Rawal, S., Kim, J.E., and Coulombe Jr, R. (2010). Aflatoxin B1 in poultry: Toxicology, metabolism and prevention. Res. in vet. Sci. 89, 325-331.
- Reitman, S., and Frankel, S. (1957). A colorimetric method for the determination of serum glutamic oxalacetic and glutamic pyruvic transaminases. Amer. J. of Clin. Pathol. 28, 56-63.
- Richard, J.L. (2007). Some major mycotoxins and their mycotoxicoses—An overview. Int. j. of food microbiol. 119, 3-10.
- Rizvi, S.A.-u.-R., and Shakoori, A. (2000). Effects of aflatoxin B1 feeding on the liver function of broiler chicken. Pakis. J. Agric. Res .Vol *16*.
- Rock, K.L., Kataoka, H., and Lai, J.-J. (2013). Uric acid as a danger signal in gout and its comorbidities. Nature Rev. Rheuma. 9, 13.
- Roilides, E., Dimitriadou-Georgiadou, A., Sein, T., Kadiltsoglou, I., and Walsh, T.J. (1998). Tumor necrosis factor alpha enhances antifungal activities of polymorphonuclear and mononuclear phagocytes againstAspergillus fumigatus. Infec. And Immu. 66, 5999-6003.
- Rosa, C., Miazzo, R., Magnoli, C., Salvano, M., Chiacchiera, S., Ferrero, S., Saenz, M., Carvalho, E., and Dalcero, A. (2001). Evaluation of the efficacy of bentonite from the south of Argentina to ameliorate the toxic effects of aflatoxin in broilers. Poult. Sci. 80, 139-144.
- Roto, S.M., Rubinelli, P.M., and Ricke, S.C. (2015). An introduction to the avian gut microbiota and the effects of yeast-based prebiotic-type compounds as potential feed additives. Front.In Vet. Sci. 2, 28.

- RR, I.M.a.R. (1997). Hematological values and coagulation profile often old broiler chickens affected by aflatoxicosis. Egypt. Comp. Path., and Clin. Path. 2, 161-168.
- SARMA, M., Sapcota, D., Sarma, S., and Gohain, A. (2003). Herbal growth promoters on haemato-biochemical constituents in broilers. Ind. Vet. J. 80, 946-948.
- Smith, J.W., Prince, W.R., and Hamilton, P.B. (1969). Relationship of Aflatoxicosis to Salmonella gallinarum Infections of Chickens. Appl. Microb. 18, 946-947.
- Soliman, E., El-Din, A.T., and Abeer, S. (2008). Effect of hydrated sodium calcium aluminosilicate on egg quality and serum biochemical parameters in table-egg Layers fed on aflatoxin contaminated ration. Egypt. J. of Comp. Pathol. and Clin.Pathol Vol. 21 No. 4 (December); 258 - 282.
- Sova, Z., Pohunková, H., Reisnerová, H., Slámová, A., and Haisl, K. (1991). Hematological and histological response to the diet containing aflatoxin B 1 and zeolite in broilers of domestic fowl. Acta Veterinaria Brno 60, 31-40.
- Sweeney, M.J., and Dobson, A.D. (1998). Mycotoxin production by Aspergillus, Fusarium and Penicillium species. Int. J. Of Food Microb. 43, 141-158.
- Swennen, Q., Janssens, G., Millet, S., Vansant, G., Decuypere, E., and Buyse, J. (2005). Effects of substitution between fat and protein on feed intake and its regulatory mechanisms in broiler chickens: Endocrine functioning and intermediary metabolism. Poult. Sci. 84, 1051-1057.
- Tessari, E.N., Kobashigawa, E., Cardoso, A.L.S., Ledoux, D.R., Rottinghaus, G.E., and Oliveira, C.A. (2010). Effects of aflatoxin B1 and fumonisin B1 on blood biochemical parameters in broilers. Toxins 2, 453-460.
- Tracey, K.J., and Cerami, A. (1990). Metabolic responses to cachectin/TNF: a brief review. Ann. of The New York Acad. Of Sci. 587, 325-331.
- Tung, H.-T., Cook, F., Wyatt, R., and Hamilton, P. (1975). The anemia caused by aflatoxin. Poult. Sci. 54, 1962-1969.
- Uriyanghai, S. (2016). Effect of inclusion zeolite as grit in commercial pelleted diet on caged broiler's growth performance, gizzard parameters and excreta size distributions (Norwegian University of Life Sciences, Ås).
- Vaamonde, G., Patriarca, A., Pinto, V.F., Comerio, R., and Degrossi, C. (2003). Variability of aflatoxin and cyclopiazonic acid production by Aspergillus section flavi from different substrates in Argentina. Int. J. Of Food Microb. 88, 79-84.
- Van Vleet, J.F., and Ferrans, V.J. (1992). Etiologic factors and pathologic alterations in selenium-vitamin E deficiency and excess in animals and humans. Biolog. Trace Element Res. 33, 1-21.
- Vekiru, E., Fruhauf, S., Rodrigues, I., Ottner, F., Krska, R., Schatzmayr, G., Ledoux, D., Rottinghaus, G., and Bermudez, A. (2015). In vitro binding assessment and in vivo efficacy of several adsorbents against aflatoxin B1. World Mycotoxin Journal 8, 477-488.
- Verma, R. (2004). Aflatoxin cause DNA damage. Int. J. of Human Genetics 4, 231-236.
- Wajant, H., Pfizenmaier, K., and Scheurich, P. (2003). Tumor necrosis factor signaling. Cell death and differentiation 10, 45-65.
- Yaman, K., Yaklslk, M., and Ciz, F. (1988). Haematological studies on aflatoxin treated and normal chicks. Vet. Fakult Der. Univ. 7, 19-23.
- Yang, J., Bai, F., Zhang, K., Bai, S., Peng, X., Ding, X., Li, Y., Zhang, J., and Zhao, L. (2012). Effects of feeding corn naturally contaminated with aflatoxin B1 and B2 on hepatic functions of broilers. Poult. Sci. 91, 2792-2801.

- YAsUDA, K., and Taga, N. (1980). A mass culture method for Artemia salina using bacteria as food. Mer 18, 62.
- Yunus, A.W., Razzazi-Fazeli, E., and Bohm, J. (2011). Aflatoxin B1 in affecting broiler's performance, immunity, and gastrointestinal tract: A review of history and contemporary issues. Toxins 3, 566-590.
- Zhao, J., Shirley, R., Dibner, J., Uraizee, F., Officer, M., Kitchell, M., Vazquez-Anon, M., and Knight, C. (2010). Comparison of hydrated sodium calcium aluminosilicate and yeast cell wall on counteracting aflatoxicosis in broiler chicks. Poult. Sci. 89, 2147-2156.