Provided for non-commercial research and education use. Not for reproduction, distribution or commercial use.



The journal of Toxicology and pest control is one of the series issued twice by the Egyptian Academic Journal of Biological Sciences, and is devoted to publication of original papers related to the interaction between insects and their environment.

The goal of the journal is to advance the scientific understanding of mechanisms of toxicity. Emphasis will be placed on toxic effects observed at relevant exposures, which have direct impact on safety evaluation and risk assessment. The journal therefore welcomes papers on biology ranging from molecular and cell biology, biochemistry and physiology to ecology and environment, also systematics, microbiology, toxicology, hydrobiology, radiobiology and biotechnology.

www.eajbs.eg.net





Study of the Role of the Antioxidants;Silymarin and Vitamin C in Treatment of the Indomethacin-Induced Gastric Ulcer in Rats

Hassan Helaly A.A. Abu Rahma, Ali Abdelsalam Ahmed Attia and Walid Nasr El-deinBadawyHammam

Pharmacology Department, Faculty of Medicine, Al-Azhar University (Assiut)

ARTICLE INFO

Article History Received:28/2/2017 Accepted: 1/4/2017

Key words: Larvicidal Antifeedant Lantanacamara Musca domestica.

ABSTRACT

Gastric ulcer represents a serious medical problem largely due to its frequency and high economic cost. Its incidence amounts up to 10% of the population in developed countries. Severe stress, Helicobacter pylori infection, ingestion of alcohol, aspirin and other NSAIDs are predisposing factors. Some studies have implicated the involvement of oxygen-derived free radicals in the pathogenesis of gastric ulcers and showed that antioxidants protect against gastro-duodenal injury. The present work was designed to evaluate the potential healing properties of the known antioxidants; silymarin and vitamin C as compared with omeprazole in the indomethacin-induced gastric ulcer in male albino rats. The present study showed that i.p administration of indomethacin (20m/kg) for two successive days produced several necro-hemorrhagic lesions in the gastric mucosa associated with decrease of the antioxidant parameters; Glutathione and Superoxide and increase of the gastric juice and total acid output. Treatment with silvmarin (50 mg/kg/day), vitamin C (200 mg/kg/ day) and omeprazole (3.6 mg/kg/day) for 5 days reduced the mean ulcer index, the oxidant parameter, malondialdehyde, the total gastric volume, the titratable acidity and total acid output and increased the antioxidant parameters; glutathione and superoxide dismutase.

In conclusion, silymarin and vitamin-c produced a significant healing effect in the indomethacin-induced gastric ulceration in male albino rats.

INTRODUCTION

Gastric ulcer represents a serious medical problem largely due to its frequency and high economic costs. Its incidence amounts up to 10% of the population in developed countries (Akimoto *et al.*, 1998).Free oxygen radicals and lipid peroxidation play an important role in the pathogenesis of ischemia induced gastric mucosal injury by destruction of endothelial and epithelial cell components (Salim, 1992; Whittle, 2002 and Jimenez *et al.*, 2004).

Antioxidants play a key role in these defense mechanisms. Many antioxidant agents; melatonin, Nigella sativa seed, Cucumismeloseeds and some vegetable oils have been reported to protect gastric mucosa against indomethacin ulcer (Rifat-uz-Zaman *et al.*, 2005).Silymarin has been used for centuries to treat liver, spleen and gall bladder disorders (Shaker *et al.*, 2010). It is known to possess hepatoprotective, antioxidant (Morazzoni and Bombardelli, 1995), anticancer (Zi*et al.*, 1997) and anti-diabetic (Maghrani*et al.*, 2004) properties.

Vitamin C, also known as Lascorbic acid, is a water-soluble vitamin that is naturally present in some foods, added to others, and available as a dietary supplement. Human, unlike most animals, are unable to synthesize vitamin C endogenously, so it is an essential dietary component (Li and Schellhorn, 2007).Due to its function as an antioxidant and its role in immune function, vitamin C has been promoted as a mean to help prevention and/or treatment of numerous health conditions as cancer(Carr and Frei, 1999; Li and Schellhorn. 2007), cardiovascular disease(Ye and Song, 2008; Willcoxet age-related 2008). al., macular degeneration (AMD)(Van Leeuwen et al., 2005), and common cold(Douglas and Hemila, 2005).

Omeprazole is a selective and irreversible proton pump inhibitor. It suppresses stomach acid secretion by specific inhibition of the H^+/K^+ -ATPase system found at the secretory surface of gastric parietal cells. Because this enzyme system is regarded as the acid (proton, or H⁺) pump within the gastric mucosa, omeprazole inhibits the final step of acid production. Omeprazole also inhibits both basal and stimulated acid irrespective secretion of the stimulus(Shin,et al.,2008). Omeprazole be used in the treatment can of gastroesophageal reflux disease (GERD), peptic ulcers, erosive and Zollinger-Ellison esophagitis, syndrome (Shamburek and Schubert 1993). Treatment of H. pylori infection can be completed by taking a triple combination therapy of omeprazole, amoxicillin, and clarithromycin for 7-14 days (Fuccio et al., 2007).

Several previous studies showed a potential protective effect of silymarin and vitamin C as compared with omeprazole against gastric ulcers and there is a little research information about their roles in ulcer healing, so the objective of the present study is to evaluate their possible role in gastric ulcer healing in the indomethacin induced gastric ulcer in male albino rats.

MATERIALS AND METHODS Materials

Apparatus:

1- PH meter. (PYE UNICAM-Pye model 292 PH meter).

2- Centrifuge. VEB MLW Zentrifugenbavengelsdorf type T52.1.

3- Thermostatically controlled water bath adjusted at 37° C.

 4- Spectrophotometer "Shimadzu, UVvisible recording spectrophotometer UV-160.

Drugs and chemicals:

- 1- Indomethacin: Indomethacin powder (Merck) was supplied in 50mg vials. It wasdissolved in 10ml distilled water to make a concentration of 5 mg/ ml.
- **2- lymarin powder** (Sigma Chemical Company) dissolved in distilled water.
- **3- Vitamin C powder:** Vitamin C (Ascorbic acid) powder (Elnasr PharmaceuticalCompany, Egypt) dissolved in distilled water.
- **4- Omeprazole:** from (Sigma Chemical Company)dissolvedinpropylene glycol.
- 5- Trichloroacetic acid crystals (Merck) for preparing 6% trichloroacetic acid sol.
- **6- Hydrochloric acid** (Merck) was used for preparing 0.1 HCL solution.
- 7- Sodium Hydroxide (Chemapole) crystals, was used for preparing 0.01 NaOHsols.
- 8- PhenolRed (Rhone- Poulenc) powder was used for preparing phenol red indicator.
- **9-Diethyl ether** (Merck) was used for anesthesia.

- **10- Phosphate buffered saline**, Himedia- Lab. Pvt. Inc., USA.
- 11-SOD kit: Biodiagnostic, Egypt.
- 12-Lipid peroxide kit: Biodiagnostic, Egypt.
- 13-Glutathione reducedkit: Biodiagnostic, Egypt.
- 14- Saline, El-Nasr Pharmaceuticals chemical company, Egypt.

Experimental Animals:

A total number of (80) male albino Westar rats weighing 150+30 gm were used. They were housed at ordinary room temperature, exposed to natural daily light-dark cycles, fed with standard laboratory diet pellets and given tap water.

II- Experimental protocol:

Forty eight hours before beginning of the experiments, animals were deprived of food to ensure complete gastric emptying (Cho and Ogle, 1979) but they were allowed free access to water (Martin *et al.*, 1992). During fasting, rats were housed each in a separate cage with a wide raised mesh bottom to prevent coprophagy (Candido and Gutierrez - Cabano, 1994).

80 male albino Westar rats used in the present work were divided into two main groups:

Group-A: To investigate possible healing promoting effect of silymarin& vitamin C compared with omeprazole on indomethacin induced gastric ulcer. Rats are subdivided into 5 subgroups of 8 rats each as follows:

Group-A1: control group received orally distilled water.

Group-A2: Indomethacin-induced ulcer rats, given i.p with indomethacin 20 mg/kg once per day for consecutive 2 days for induction of gastric ulcer, then distilled water for 15 days(Guidobono *et al.*, 1997; Alsaif, 2004; Jiang *et al.*, 2009).

Group-A3: Silymarin treated rats (50 mg/kg orally once per day for 15 days) after induction of gastric ulcer by indomethacin (ShobhaandJamadar2012).

Group- A4: Vitamin C treated rats (200 mg/kg orally once per day for 15 days) after induction of gastric ulcer by indomethacin(Murat *et al.*, 2008).

Group-A5: Omeprazole treated rats (3.6 mg/kg orally once per day orally for 15 days) after induction of gastric ulcer by indomethacin (Paget GE *et al.*,1994).

By the end of the treatment period for rats, blood samples were taken for determination of the following oxidants antioxidants parameters: Malon-& dialdehyde (MDA), Superoxide dismutase (SOD), Glutathione (GSH) activityand the animals were sacrificed by cervical dislocation, the abdomens were opened and the stomachs were exposed, excised and opened from greater curvature, the ulcer indices were assayed and calculated and the gastric walls prepared are for the histopathological examination by using suitable dyes.

Group-B: To investigate treatment withsilymarin& vitamin C compared with omeprazole on the volume and acidity of gastric secretion by pyloric ligation method. Rats were subdivided into 5 subgroups of 8 ratseach as follows:

Group-B1: (control group) received orally distilled water.

Group-B2: Ulcer induced rats, given i.p with indomethacin 20 mg / kg once per day for consecutive 2 days for induction of gastric ulcer, then distilled water for 15 days.

Group-B3: Silymarin treated rats (50 mg/kg orally once per day for 15 days) after induction of gastric ulcer by indomethacin then pyloric ligation were done for 3 hours after 48 hours fasted rats.

Group-B4: Vitamin C treated rats (200 mg/kg orally once per day for 15 days) after induction of gastric ulcer by indomethacin then pyloric ligation were done for 3 hours after 48 hours fasted rats.

Group-B5: Omeprazole treated rats (3.6

mg/kg orally once per day for 15 days) after induction of gastric ulcer by indomethacin then pyloric ligation were done for 3 hours after 48 hours fasted rats.

Three hours after ligation of the duodenum of all rats of group B, the rats are sacrificed by cervical dislocation, the abdominal walls are opened and stomachs are exposed and gastric collected, secretions are then the collected gastric juice is analyzed for determination of the volume of the collected juice, titratable acidity and total acid output.

The experimental procedures:

Administration of drugs: Indomethacin was injected intraperitoneally (i.p.) to animals at a dose of 20 mg/ kg/day. Vitamin C is administered orally; vitamin C powder was dissolved in distilled water and was given in a dose of 200 mg / kg / day.

-Silymarin also administered orally, silymarinpowder in 0.01% NaHCO3 was given in a dose of 50 mg /kg/ day.-Omeprazole also administered orally in propylene glycol and was given in a dose of 3.6 mg / kg / day. The drugs were administered by using a smooth stainless steel tube and connected to an ordinary 5 ml syringe. The tube was 5 cm long with a wide bore and a smooth beveled tip to avoid esophageal perforation. The tube was introduced into the esophagus before drug administration to ensure adequate drug delivery and to avoid regurgitation. Each individual animal was weighted before the start of therapy and was clearly marked by gentian violet to indicate its weight. The doses of drugs were accurately calculated according to the weight of each animal.

Method of induction of gastric ulcer by indomethacin in male albino rats: Induction of indomethacin gastric ulcer were done according to a method of (Basso *et al.*, 1983). The rats to be operated upon were kept fasting individually in separate cages with wide meshed wire bottom to prevent coprophagia for 48 hours before the experiment to insure emptying of the stomach.

One hour before the experiment, water was removed from the cages and rats were weighted and the doses of indomethacin, silymarin, vit C and omeprazole for each rat were determined according to experimental design Indomethacin was injected intraperitoneally (i.p.) to the rats at a dose of 20 mg kg/b.w/day for two consecutive days which is well known to cause significant stomach ulcer in rats (Guidobono et al., 1997;Alsaif, 2004and Jiang et al., 2009).

Assessment of Indomethacin-induced Gastric Ulcers:

Six hours after the second dose of indomethacin injection, rats were decapitated, abdomen was opened, and stomach removed. The stomach was opened along the greater curvature, rinsed with slowly running saline. The stomach was stretched by pins over a plate of cardboard and examined for ulcers. The ulcerated areas in each stomach appeared as streaks 1-2 mm wide. Their lengths were measured with a transparent millimeter scale with the help of a magnifying lens. Results of each group were calculated and expressed as ulcer index (UI) which indicates the mean length of ulcers in mm ± standard error "SE "(Scepovic and Radmanovic, 1984).

The preventive index (PI) of the drug was calculated according to the formula used by (Yarno*et al.*,1976):

$$PI = \frac{(UI \ indomethacin) - (UI \ indomethacin + drug)}{UI \ indomethacin} \times 100$$

Curative ratio = (Control ulcer index – Test ulcer index) / (Control ulcer index) x 100(Akhtar and Ahamed, 1995). **Histopathological examination:**

After gross examination of the opened stomach for ulceration, pieces of the stomach $1 \times \frac{1}{2}$ cm were excised and fixed in 10% formalin solution. Paraffin sections were prepared and stained withhematoxylin, eosin and PAS stains for histopathological examination.

Determination of glutathione reductase (mg/dl) activity:

Principle: The method based on the reduction of 5, 5' dithiobis2-nitrobenzoic acid (DTNB) with glutathione (GSH) to produce a yellow compound. The reduced chromogen directly proportional to GSH concentration and its absorbance can be measured at 405 nm.

Mix well, allow standing for 5 min. at R.T. centrifuge at 3000 rpm for 15 min. then taking the following aliquots:

Reagents:

1-	Trichloroacetic acid (TCA)	500 mmol/ L
2-	Buffer	100 mmol/L
3-	DTNB	1 mmol/L

P	roced	lure:	
			1

Reagent 3

		Blood	Ml		Blank Ml	
Sample	0.1			-		
Distil. Water	0.5			0.5		
Reagent 1	0.5			0.5		
Supernatant		0.5 m	1 0.	5 ml		
Reagent 2		1.0 ml	1.	0 ml		

0.1

ml

ml

Mix well. Measure the absorbance after 5-10 min. at 405 nm of sample (A_{sample}) against the blank. Linearityup to 120 mg/dl (4 mmol/L).

0.1

Calculation: GSH concentration =Asample x 66.66 mg/dl= Asample x 2.22 mmol/L

Determination of superoxide dismutase (Uint/ml) activity:Superoxide dismutases(SODs) are metalloenzymes that catalyze the dismutation of the superoxide anion to molecular oxygen and hydrogen peroxide and thus form crucial part of the cellular а antioxidant defense mechanism. 20_2 $+2H^+ + SOD \rightarrow H_2 0_2 + 0_2$ Three types of SODs have been characterized according to their metal content: copper zinc (Cu/Zn),manganese (Mn),and iron (Fe). SOD is widely distributed in both plants and

animals. It high occurs in concentrations in brain, liver, heart, erythrocytes, and kidney. In humans there are three forms of SOD: cytosolic Cu/Zn-SOD, mitochondrial Mn-SOD, and extracellular SOD. Extracellular SOD is found in the interstitial spaces of tissues and also extracellular, accounting for the majority of the SOD activity in plasma, lymph, and synovial fluid. The amount of SOD present in cellular and extracellular environments is crucial for the prevention of diseases linked to oxidative stress (Nishikimiet al., 1972).

Principle:This assay relies on the ability of the enzyme to inhibit the phenazinem-ethosulphate-mediated reduction of nitrobluetetrazolium dye.

Reagents:

1	Phosphate Buffer pH 8.5	50 mmol/L
2	Nitroblue tetrazolium (NBT)	1 mmol/L
3	NADH	1 mmol/L
4	Phenazinemethosulphate (PMS)	0.1mmol/L

Preparation of Solutions:-Reagent 1, ready for use.

-Reagent 2, reconstitute in 5 ml d. Water. -Reagent3, reconstitute in 5 ml buffer **Procedure:**R4 should be diluted 100 times immediately before use (0.1 ml + 9.9 ml dis. Water).Working reagent: mix R1+ R2+ R3 in ratio of (10+1+1 ml), immediately before use.

-Reagent 4, reconstitute in 5 ml d. Water.

	Control (Ml)	Sample (Ml)
Buffer (R1)	1.0	1.0
NBT (R2)	0.1	0.1
Sample	-	0.05
D. water	0.05	-
	Mix well initiate the react	ion by addition of:
PMS (R4)	0.01	0.01

Measure the increase in absorbance at 560 nm for 5 min for control

 $(\Delta A_{control})$ and for sample (ΔA_{sample}) at 25 ^oc.

Calculation:

Percent inhibition = $\frac{\triangle \text{Acontrol} - \triangle \text{Asample}}{\triangle \text{Acontrol}} \times 100$

Where

 Δ A_{control} = the change in absorbance at 560 nm over 5 min.

Following the addition of PMS to the reaction mixture in the absence of sample.

 ΔA_{sample} = the change in absorbance at 560 nm over 5 min. following the addition of PMS to the reaction mixture in the presence of sample.

C. Determination of Malondia-

ldehyde (MDA):

Principle:The method based on the thiobarbituric acid (TBA) reacts with malondialdehyde (MDA) in acidic medium at temperature of 95°C for 30 min to form thiobarbituric acid reactive product the absorbance of resultant pink product can be measured at 534 nm.

Mix well,cover the test tube with glass bead, heat in boiling water bath for 30 min,cool,then add:

Reagents:

1.	Standard	10 nmol/ml
2.	Chromogen (Thiobarbituric acid detergent stabilizer)	25 mmol/L

Procedure:-

	Sam	ole(ml)	Stander	d (Ml)	Blank (ml)	
Sample	(0.2	-		-	
Standard	-		0.2		-	
Chromogen	1	1.0	1.0)	1.0	

Mix well; read the absorbance of sample (A_{sample}) against the blank and standard against d.water at 534 nm color **Calculation:**

Serum= A sample A standard x 10nmol/ml

(B) Methods of collection of gastric juice:64 male albinowister rats were used tostudy gastric secretion

A-Preparation of the animal for collecting gastric secretions:-

Rats were prepared in the same way as in induction of ulceration. Pyloric ligation was made according to (Shay et al., 1954) as follows:Under light ether anesthesia, hair of the abdominal skin was shaved, and a midline incision was made extending from the xiphoid process downwards for 2 cm. The duodenum was exposed and the pyloroduodenal junction was picked up gently by a curved probe.A pyloric ligature was made by silk suture, care being taken to avoid damage of blood vessels or traction on the stomach. The abdominal wound was closed by then suturing, cleaned thoroughly with saline, dried and covered with colloid solution. The anesthesia was discontinued and the rats were left to recover for 10 min.

B- Collection and analysis of gastric secretions:

Indomethacin, silymarin, vit C, omeprazole are given for each rat

Titratable acidity =

stable for 6 hours linearity up to 100 nmol/ml.

according to experimental design. Three hours after the ligation operation, rats were killed by ether over dosage (Satoh *et al.*,1983). The abdomen was rapidly opened, the esophagus was ligated, the stomach was removed and washed with saline, then wipe-dried. The stomach was then opened at the greater curvature. The gastric contents were drained into a graduated centrifuge tube and centrifuged at 600 g for 15 minutes.

The clear supernatant was collected and analyzed for: The volume of collected centrifuged gastric juice was measured using graduated centrifuge tube (ml).

The titratable acidity: This was measured by determining the number of milliliters of 0.01 N NaOH required to neutralize 100 ml of gastric juice. A given volume of gastric juice (0.2 ml) was titrated to pH 7.0 against 0.01 N NaOH using phenol red as an indicator (Grossman, 1963; and Davenport, 1977). It was expressed as milliequivalent per liter (mEq / L).

Thevolumeof 0.01N NaOHwhichnutralizedoneml of gastricjuice)	\sim	100
	\sim	100

10

(Davenport, 1977)The Total Acid Output in 3 hours

Total titratable acid output was calculated by multiplying the volume of gastric juice (in ml) by the titratable The total titratable acid output in 3 hours = acidity value (in mEq/L) divided by 1000 (Brodie, 1966, Brodie & Hook, 1971 and Okabe *et al.*, 1975).It was expressed as mEq/3 hours.

$$\frac{(Volume of gastric juice in ml) \times (titratable acidity in meq/L)}{1000}$$

Statistical analysis: Statistical analysis of the difference between groups was performed by using *student t test*. The data were presented in the form of mean \pm standard error A value of P< 0.05 were used as the limit for statistical significance.

RESULTS

Induction of gastric ulcer by indomethacin (20mg/kg)in male albino rats:

Macroscopically: The mucosa of the corpus showed ulcers spread all over. The ulcers were present in linear streaks as A-Effect of treatment with silymarin& vitamin C compared with omeprazole on indomethacin-induced gastric ulceration in male albino rats.

Effect of treatment with silymarin:

Macroscopically:The mucosa of the corpus showed moderate hyperemia shown in Fig. (5).The ulcer index(mm) showed significant decrease (P <0.05) in **Microscopically:**Histopathological

examination revealed that edges of healthy mucosaapproximated by healing with narrowing of ulcer gapes with Effect of treatment with vit C (200 mg/kg):

Macroscopically:The mucosa of the corpus showed mild hyperemia as shown in Fig. (7), the ulcer index (mm) showed

blood clots on a necrotic base. The mucosa in between ulcers appeared normal or hyperemic. The ulcer index(mm) showed significant increase (P <0.001) in indomethacin treated rats (6.6 ± 0.11) as compared to their control vehicle rats (0.00 ± 0.00) as shown in Table (1) and Figs. (1&2).

Microscopically: Histopathological

examination revealed that there were cone shaped ulcer with mucosal loss and hemorrhage. The base of ulcer showed granulation tissue. The submucosal layer and serosa showed inflammatory reactions as shown in Figs. (3&4).

silymarin (50 mg/kg) treated rats (5.31 ± 0.13) as compared to their indomethacin treated rats (6.6 ± 0.11).The curative index was 18%.as shown in Table (1) approximated by healing with narrowing of ulcer gapes with decreasing of the inflammatory reaction in submucosa, musculosa, serosa and decreasing of granulation tissue as shown in Fig. (5).

decreasing of the inflammatory reaction in submucosa, musculosa, serosa and decreasingofgranulation tissue as shown in Fig. (6).

significant decrease (P <0.01)invit C (200 mg/kg) treated rats (4.01 ± 0.12) as compared to their indomethacin treated rats (6.6 ± 0.11). The curative index was 38.2% as shown in Table (1).

Experimental Groups	Group-1 Control Vehicle	Group-2 Indomethacin (20mg/kg)	Group-3 Indomethacin treated	Group-4 Indomethacin treated vit c	Group-5 indomethacin treated
Tested			silymarin	(200 mg/kg)	omeprazole
Parameters			(50 mg/kg)		(3.6mg/kg)
Ulcer index	$0.0{\pm}0.00$	6.6 ± 0.11	5.31 ± 0.13	4.01 ± 0.12	0.96±0.19
(mm)		P < 0. 001***	P < 0.05*	P < 0. 01**	P < 0. 001***
Preventive index(%)	_				
Curative index(%)	_	_	18%	38.2%	85.2%

Table 1: Effect of treatment with silymarin& vitamin C compared withomeprazole on indomethacininduced gastric ulceration in male albino rats.

- Values given are mean of ulcer indices \pm S.E.

- Group B2 were compared to group B1 (control vehicle).

- Groups, B3, B4 and B5 were compared to group B2 (Indomethacin Treated).

Microscopically:Histopathological examination revealed that the ulcer gap

is completely disappeared byhealing. There are minimal inflammatory reactions. The vasculatures of submucosal layer are within normal with regression of granulation tissue. There is minimal inflammatory reactions in submucosa, musculosa and serosa as shown in Fig. (8).

Effect of treatment with omeprazole:

Macroscopically:The mucosa of the corpus was free of hyperemia as shown in fig (9).The ulcer index (mm) showed significant decrease (P <0.001) in omeprazole (3.6 mg/kg) pretreated rats (0.96 ± 0.19) as compared to their indomethacin treated rats (6.6 ± 0.11). The preventive index was 85.2%.as show in Table (1).

Microscopically: Histopathological

examination revealed that the mucosa appeared as normal but showed minimal inflammatory reactions in mucosa, submucosa, musculosa and serosa as showin in Fig. (10). **B-Effect of treatment with silymarin** (50mg/kg) & vitamin C (200mg/kg) compared with omeprazole (3.6mg/kg) on indomethacin-induced changes in oxidants and antioxidants parameters Effect of treatment with silvmarin50 mg/kg (Table2): The value of the glutathione (mg/dl) showed significant increase (P < 0.05) in silymarin (50 mg/kg) treated rats (3.1 ± 0.23) as compared to their indomethacin treated rats (2.8 ± 0.16) . The value of the superoxide dismutase (U/ml) showed increase (P <0.05) significant in silymarin (50 mg/kg) treated rats (75.2 \pm (0.83) as compared to their indomethacin treated rats (70.5 \pm 0.85). The value of the malondialdehyde (nmol/ml) showed significant decrease (P <0.01) in silymarin (50 mg/kg) treated rats (64.2± 0.43) as compared to their indomethacin treated rats (80.5 ± 1.1) .

Table 2: Effect of treatment with silymarin (50mg/kg) & vitamin C (200mg/kg) compared with omeprazole (3.6mg/kg) on indomethacin-induced changes in oxidants and antioxidants parameters:

Experimental Groups	Group-1 Control Vehicle	Group-2 Indomethacin (20mg/kg)	Group-3 Indomethacin treated	Group-4 Indomethacin treated vit c	Group-5 indomethacin treated
Tested			silymarin	(200 mg/kg)	omeprazole
Parameters			(50 mg/kg)		(3.6mg/kg)
Glutathione	5.53±0.24	2.8 ± 0.16	3.1 ± 0.23	3.2 ± 0.33	5.08 ± 0.24
(mg/dl)		P < 0. 001***	P < 0.05*	P < 0. 05*	P < 0.001***
Superoxide dismutase	117 ± 0.89	70.5 ± 0.85	75.2 ± 0.83	78.6 ± 0.28	90.48 ± 0.36
(U/ml)		P < 0. 001***	P < 0.05*	P < 0. 05*	P < 0.001***
Malondialdehyde	43.8 ± 0.7	80.5 ± 1.1	64.2 ± 0.43	59.2 ± 0.17	56.1 ± 0.26
(nmol/ml)		P < 0. 001***	P < 0.01**	P < 0. 001***	P < 0.001***

- Values represents mean of oxidants & antioxidants \pm S.E.

- Group -2 were compared to group-1 (control vehicle).

- Groups,3,4 and 5 were compared to group 2 (Indomethacin Treated).

Effect of treatment with vitaminC, 200mg/kg (Table2):The value of the glutathione (mg/dl) showed significant increase (P < 0.05) in vitamin C (200mg/kg) treated rats (3.2 ± 0.33) as compared to their indomethacin treated rats (2.8 ± 0.16).The value of the superoxide dismutase (U/ml) showed significant increase (P <0.05) in vitamin C (200mg/kg) treated rats(78.6 ± 0.28)as compared to their indomethacin treated rats (70.5 ± 0.85). The Value of the

malondialdehyde (nmol/ml) showed significant decrease (P <0.001) in vitamin c (200mg/kg)treated rats (59.2 ± 0.17) as compared to their indomethacin treated rats (80.5 ± 1.1).

Effect of treatment with omeprazole, 3.6 mg/kg (Table 2): The value of the glutathione (mg/dl) showed significant increase (P < 0.001) in omeprazole (3.6 mg/kg) treated rats (5.08 ± 0.24) as compared to their indomethacin treated rats (2.8 ± 0.16).

The value of the superoxide dismutase (U/ml) showed significant increase (P <0.001) in omeprazole (3.6 mg/kg) treated rats (90.48 \pm 0.36) as compared to their indomethacin treated rats(70.5 \pm 0.85).

The Value of the malondialdehyde (nmol/ml) showed significant decrease (P <0.001) in omeprazole (3.6 mg/kg) treated rats (56.1 \pm 0.26) as compared to their indomethacin treated rats (80.5 \pm 1.1).

Effect of indomethacin (20mg/kg) on gastric secretions in pyloric ligated rats.Table (3):

The volume of the gastric juice (ml) showed significant increase (P <0.001) in indomethacin treated rats (3.7 ± 0.04) as compared to their control vehicle rats (2.2 ± 0.06) . The titritable acidity (mEq/L) showed significant increase (P <0.001) in indomethacin treated rats (85.4 ± 0.3) as compared to their control vehicle rats (73.3 ± 0.4). The total acid output (mEq/3hours) showed significant increase (P <0.001) in indomethacin treated rats (0.305± 0.01) as compared to their control vehicle rats (0.305± 0.01) as compared to their control vehicle rats (0.16 ±0.004).

Table 3: Effect of treatment with silymarin (50mg/kg) & vitamin C (200mg/kg) compared with omeprazole (3.6mg/kg) on indomethacin induced changes in gastric secretion in male albino rats.

Experimental Groups Tested Parameters	Group-1 Control Vehicle	Group-2 Indomethacin Treated (20mg/kg)	Group-3 Indomethacin treated silymarin (50 mg/kg)	Group-4 Indomethacin treated vitC (200 mg/kg)	Group-5 Omeprazole (3.6mg/kg) Treated Indomethacin
Volume of juice (ml)	2.2± 0.06	3.7 ± 0.04 P < 0. 001***	3.68 ± 0.06 P > 0.05 #	3.5±0.07 P>0.05 #	2.9±0.06 P <0.01**
Titratable	73.3 ± 0.4	$\frac{1 < 0.001}{85.4 \pm 0.3}$ P < 0.01***	$\frac{1 > 0.05 \#}{69.1 \pm 0.36}$ P < 0.05*	1 > 0.03 # 60.3 ± 0.36 P < 0.05*	$\frac{1}{50.1 \pm 0.53}$ P < 0. 01**
Acidity(mEq/L) Total acid output (mEq/3hours)	0.160±0.004	$\frac{P < 0.01^{+1.1}}{0.305 \pm 0.001}$ $P < 0.001^{***}$	$\frac{P < 0.03}{0.247 \pm 0.01}$ P < 0.05*	$\frac{P < 0.03^{\circ}}{0.191 \pm 0.008}$ $P < 0.01^{**}$	$\frac{P < 0.01^{++}}{0.137 \pm 0.005}$ $P < 0.001^{***}$

- Values represents mean of gastric secretions \pm S.E.

- Group -2 were compared to group-1 (control vehicle).

- Groups-3, 4 and 5 were compared to group 2 (Indomethacin Treated).

Effect of treatment with silymarin (50mg/kg) & vitamin C (200mg/kg) compared with omeprazole(3.6mg/kg) on indomethacin induced changes in gastric secretion in male albino rats:

Effect of treatment with silymarin50 mg/kg(Table 3):

The volume of the gastric juice (ml) showed a nonsignificant decrease (P >0.05) in treated rats (3.7 ± 0.04). The titritable acidity (mEq/L)showed significant decrease(P < 0.05) in silymarin (50 mg/kg) treated rats (69.1 ± 0.36) as compared to their indomethacin treated rats (85.4 ± 0.3) .- The total acid output (mEq/3hours) showed significant decrease(P < 0.05) in silymarin (50 mg/kg) treated rats (0.247 ± 0.01) as compared to

their indomethacin treated rats (0.305 ± 0.01) .

Effect of treatment with vitamin-C 200 mg/kg(Table3):

The volume of the gastric juice (ml) showed non-significant decrease (P >0.05) in vit c (200 mg/kg) treated rats (3.5 ± 0.07) as compared to their indomethacin treated rats (3.7 ± 0.04) .-The titritable acidity (mEq/L) showed significant decrease (P < 0.05) in vit c (200 mg/kg) treated rats (60.3 ± 0.36) as compared to their indomethacin treated rats (85.4 ± 0.3) .- The total acid output (mEq/3hours) showed significant decrease (P < 0.01) in vit c (200 mg/kg) treated rats (0.191 ± 0.008) as compared to their indomethacin treated rats $(0.305\pm$ 0.01.

Effect of treatment with omeprazole 3.6 mg/kg(Table3):

The volume of the gastric juice (ml) showed significant decrease (P < 0.01) in omeprazole (3.6 mg/kg) treated rats (2.9 0.06)compared to their \pm as indomethacin treated (3.7)rats \pm acidity 0.04).The titritable (mEq/L)showed significant decrease (P < 0.01) in omeprazole (3.6 mg/kg) treated rats (50.1 compared \pm 0.53)as to their indomethacin treated rats (85.4 ± 0.3) .

The total acid output (mEq/3hours) showed significant decrease (P < 0.001) in omeprazole (3.6 mg/kg) treated rats (0.137 \pm 0.005) as compared to their indomethacin treated rats (0.305 \pm 0.01).

DISCUSSION

Gastric ulcer represents a serious medical problem largely due to its frequency and high economic costs. Its incidence amounts up to 10% of the developed population in countries (Akimoto et al., 1998). Some studies have implicated the involvement of oxygen-derived free radicals in the pathogenesis of gastric ulcers and showed that antioxidants protect against gastroduodenal injury (Yoshikawa et al., 1990; Naito et al., 1995). It is thought that free oxygen radicals and lipid peroxidation play a role in the pathogenesis of ischemia induced gastric mucosal injury destruction of endothelial by and epithelial cell components (Salim. 1992; Whittle, 2002; Jimenez et al., 2004).Some investigators suggest that superoxide and active O₂ particles lead to contractions in vascular smooth muscles by either a direct effect or interaction with nitric oxide. Ischemia induced by these contractions leads to gastroduodenal necrosis and injury. In severe ischemia, xanthine dehvdrogenase turns into xanthine oxidase, which is the first documented biological source of superoxide radicals and is considered to be an important source of oxygen radicals (Salim, 1992). In the present work, we

investigated the effect of treatment withsilymarin (50mg/kg), vitamin С (200mg/kg) and omeprazole (3.6mg/kg) on the indomethacin induced gastric ulcer.The present data showed that, Intraperitoneal injection of indomethacin showed that the mucosa of the corpus contain ulcers spread all over. The ulcers were present in linear streaks as blood clots on a necrotic base. The mucosa in between ulcers appeared normal or macroscopically. Also hyperemic microscopic examination revealed that There were cone shaped ulcer with mucosal lose and hemorrhage, the base of ulcer show granulation tissue. submucosal layer and serosa showed reactions.The inflammatory present results are in agreement with the results obtained by (Takeuchi et al. 1989, Abd El-Kader et al. 2011, (Nygard et al. 1994; Anthony, et al., 1996) who reported that NSAID (indomethacin 20mg/kg) induced corpus and antrum mucosal injury and neutrophil infiltration of the superficial corpus mucosa. Whittle. 1981, Scarpignato and Hunt, 2010&. Whittle, reported (2002)that indomethacin led to acute formation of gastric mucosal erosions within 3hours and added that the inhibition of PG biosynthesis has been implicated in the pathogenesis of these gastric lesions. The studies carried out by (Sato et al., 1986) demonstrated indomethacin that decreases the gastric arterial blood flow, particularly mucosal blood flow. Alteration in the mucosal microcirculation can result in decreased mucosal blood flow with consequent decrease in mucosal oxygenation, a factor that triggers hemorrhage and ulcer formation. Cheung and Ashley, 1987, claimed that gastric mucosal ischemia is the primary factor that leads to ulceration. Ueki et al., (1988, claimed that stimulated gastric hypermotility is an important pathogenesis factor in the of indomethacin induced gastric mucosal lesions in rats. The present data showed

Intraperitoneal injection that. of indomethacin lead to decreased gastric glutathione reduced (GSH) level, superoxide dismutase (SOD) level and increase Malondialdehyde (MDA) level. These results are in agreement with of the studies Dengiz et al.,2007 and Bilici et al., 2009 where they found lower concentrations of GSH in indomethacin ulcerated gastric tissues. Basivireddy et al., (2003) reported that decreased SOD activity and release of ROS produce gastric damage in indomethacin ulcerated gastric tissues, and Demircan et al., 2005; Bayir et al., 2006 and Dengiz et al., 2007 reported that MDA levels in stomach tissue increase in indomethacin- induced gastric damage. This decrease in glutathione (GSH) level because of its consumption in removal of oxygen radicals. Our results were further supported by the data obtained from Morsy and Fouad,2008 who reported depletion in glutathione contents tissues in gastric of indomethacin-treated rats The free radicals produced from infiltration of neutrophils induce lipid peroxidation and changes in membrane lipid composition that further aggravates gastric damage Sandhya and Varalakshmi, 1997. This view is supported by increased lipid peroxidation products in stomach tissues of indomethacin-treated rats Tamura et al., 2001. Consistent with this finding, we found elevated lipid peroxide levels in the indomethacin-treated group associated with necrosis of gastric mucosa and hypertrophy in muscularis. The scavenging of superoxide radicals is achieved through superoxide dismutase enzyme, which catalyses the dismutation of superoxide to H_2O_2 . The reduction in superoxide dismutase activity after indomethacin treatment has been previously recorded Motawiet al., 2007 suggesting that oxidative stress is one of the causes of indomethacin-induced gastropathy. The present data showed that intraperitoneal injection of indomethacin

leads to increased the mean gastric juice volume, mean titratable acidity, mean total acid output. These results are in agreement with the studies done by Feldman and Colturi (1984);Rifat-uz-Zaman *et al.*, (2005);Ajeigbe *et* al., 2008) were observed that indomethacin increased the gastric juice volume, mean titratable acidity and total acid output. On the other hand, these results are in contrast with the findings of Nicoloff, (1967) who found that indomethacin induced a decrease in gastric acid output. Another group, however, found that indomethacin at the ulcerogenic dose had no effect on gastric acid output (Ueki et al., 1988 and Takeuchi et al., 1989). These gastric changes have been reported its lipid due to peroxidation/apoptosis activity (Smith and Marnett, 1991). Also due to the inhibitory effects of indomethacin on prostaglandin production (Yokotaniet al., 1996). The present data showed that treatment with silymarin (50mg/kg),vit C (200 mg/kg)andOmeprazole (3.6mg/kg)significantly reduced the ulcer index in Indomethacin induced gastric ulcer in rats. These results are in agreement withthe study done byNishikawa et al., (2005). They reported that pretreatment with vitamin C prevents gastric ulceration in stressed rats and this was explained by its antioxidant effect. Furthermore, the present data are in agreement with the previous study recorded by Murat et al., (2008). They investigatedthe gastro protectiveand antioxidant properties of ascorbic acid on indomethacin- induced gastric injuryin rats. Furthermore, the present data are in agreement with the previous study recorded by S. Samini et al., (2013). They investigated antiulcer effects of coenzyme Q10 and vitamin C on indomethacin induced gastric ulcer in rats. The present data are in agreement with the study done withShobha and Jamadar, (2012). They found that silymarin has significant antiulcer

activity. It perhaps acts by decreasing hydrochloric acid output and increasing buffering power. The present data are in agreement with the study of Samaret al. (2013) whofound a preventive effect of omeprazole against indomethacininduced gastric ulcer in rats.Vitamin C is the most important water soluble biological antioxidant, it can scavenge the reactive oxygen species (ROS) e.g. hydrogen peroxide (H2O2) and the superoxide radical, which shown to play a critical role in the gastric ulceration process (Ozdil S., et al. 2004). Also, ascorbic acid attenuates the deleterious effect of indomethacin on ulcer healing due to its anti-oxidant activity bv mechanism involving preservation of gastric microcirculation, attenuation of lipid peroxidation and release of proinflammatory cytokines (Konturek PC, et al., 2006). Administration of both indomethacin and vitamin c produced less gastric mucosal damage due to the increase in expression and activity of hemeoxygenase-1(HO-1). HO-1 plays an important role in gastric protection against indomethacin, by making cells more resistant to apoptotic death (Zhu 2000).The GH. et al., possible mechanism is that silvmarin stimulates RNA DNA-dependent polymerase, leading to increased protein synthesis and thus promoting healing and reparative processes as explained by Alarcon de la lastraet al., (1992). A recent study showed antioxidant and antiapoptotic role of omeprazole to block gastric ulcer through scavenging of endogenous hydroxyl radical associated lipid peroxidation and protein oxidation, indicating that its antioxidant role plays a major part in preventing oxidative damage. omeprazole prevents loss of membrane permeability and dysfunction of the cellular proteins, leading to survival of the functionally active cells. Moreover, it offers an antiapoptotic effect by blocking DNA fragmentation during ulceration (Biswas K, et al.,2003). The present data showed

that treatment with silymarin (50mg/kg), vit C (200mg/kg) and Omeprazole (3.6mg/kg) significantly increase gastric glutathione (GSH) reduced level, superoxidedismutase (SOD) level and dencrease Malondialdehyde (MDA) in indomethacin induced gastric ulcer in rats. The present data are in agreement with the study done by Murat et al., (2008) where they found administration of indomethacin caused a significant decrease in the levels of superoxide dismutase. glutathione peroxidase. glutathione S -transferase and glutathione, and an increase in the lipid peroxidation level the administration of ascorbic acid reversed the trend. The present data are in agreement with the studv done by Shobha and Jamadar, (2012) where they found that cytoprotective action of silymarin could by prevention of peroxidative be processes by increasing superoxide dismutase (SOD) and glutathione levels, increases the endogenous levels of antioxidants. The present data are in agreement with the study done by Goksel et al. (2001)where they found thatacetyls-alicylic acid treatment decreased significantly the gastric GSH levels, and pretreatment with omeprazole, famotidine, or melatonin increased it significantly. The present data are in agreement with the study done by Nermin andAnaam, (2014) where they found that both omeprazole and L-carnitine significantly increased gastric total antioxidant capacity and SOD activity. Glutathione is an important intracellular antioxidant that also plays a role in the detoxification and elimination of potential carcinogens and toxins. Studies in animals have found that glutathione synthesis and tissue glutathione levels are significantly lower in aged animals than in younger animals, leading to decreased ability of aged animals to respond to oxidative stress or toxin exposure (Hagen et al., 2000). Superoxide dismutase plays an important role in eliminating gastric

damage by partially preventing oxidative damage and it destroys the highly reactive radical $O^{\bullet}G_2$ by converting it into the less reactive H_2O_2 that can be destroyed by CAT. Furthermore, the relation between SOD activity and prostaglandin synthesis may be a possible mechanism to explain indomethacininduced (El-Missiry et ulcer al., 2001). The possible mechanism might be silymarin being lipid soluble diffuses into the biological membrane, as acute stress depletes glutathione levels, pretreatment with silymarin replenishes glutathione and superoxide dismutase (SOD) levels. and alkoxyl radicals The peroxyl generated during oxidative stress are scavenged thus preventing peroxidation mediated injury. Thus it can be proposed that silymarin protects gastric mucosa against stress injury by its antioxidant and scavenging activity (Alarcon de la lastra C., et al., 1992). The present data showed that treatment with silymarin (50mg/kg), vitamin C (200mg/kg) andOmeprazole (3.6mg/kg)significantly decrease the mean acid concentration and total acid output. The present data are in agreement with the study done by Nitin Mahurkaret $al_{..}(2014)$ who found that the parameters like free acidity, total acidity, volume of gastric juice, pH,and ulcer index have shown significant reduction in their values when given vitamin c. The present data are in agreement with the study done by Shobha and Jamadar.,(2012) who found that silvmarin significantly reduced free and total acidity, gastric juice volume, total acid output, and combined acid content. The possible mechanismof the antiulcer effect of silvmarinmight be its ability to decrease the HCl secreted by gastric glands in pylorus-ligated rats. The possible mechanism of the antiulcer effect of vitamin C may be the antioxidant activity which neutralizes all the free radicals, nitrates, nitrites that cause cellular damage. An oral supplement of vitamin C is sufficient to maintain the gastric blood flow.

intragastric vitamin C levels, antioxidant enzyme activities, which is impaired due to peptic ulcer disease. Further it translates HO-1 mRNA into activeprotein, which then may exert gastro protection by its antioxidant and vasodilator properties. The present data are in agreement with the study done byOsamu Yamamoto et al.,(1984)who found that omeprazole has a potent and long-lasting activity on gastric secretion in rats and the possible mechanism of antisecretory activity of omeprazole might be by inhibiting gastric secretion in humans and experimental animals through a specific inhibition of the proton pump in parietal cells.In conclusion.treatment with silvmarin, vitamin C and omeprazole reduced the index. oxidant mean ulcer the parameter;malondialdehyde,the total gastric volume, titratable acidity and total acid output and increase of antioxidants parameters; glutathione and superoxide dismutase and produced a significant effectin the indomethacinhealing induced gastric ulceration in male albino rats.

REFERENCES

- Abd El-Kader., M.Ar, Ali., M.M, El-Sammad., N.M, and El-Shaer., M.A, (2011):Antiulcer Effects of Alpha Lipoic Acid on Gastric Acid Secretion and MucosalDefense Factors in Rats. Asian Journal of Biochemistry, 6: 426-438.
- Ajeigbe, K.O., Nwobodo E.O., Oyesola T.O., Ofusori D.A.andOlaleye S.B., (2008): Chloroquine phosphate potentiates indomethacin and HCl/Ethanol-induced gastric mucosa injury in rats. Int. J. Pharmacol., 4: 482-486.
- Akhtar., A., and Ahamed., K.U., (1995): Anti- ulcerogenic evaluation of some endogenous medicinal plants in Pakistan in aspirin-ulcerated rats. J. Ethanopharmacol., 46: 1-6.

- Akimoto, M., Hashimoto, H., Shigemoto, M. and Yokoyama, I., (1998): Relationship between recurrence of gastric ulcer and themicrocirculation.J.Cardiovasc.Phar macol., 31(Suppl.1):S507-S508.
- Alarcon de la lastra C, Martin MJ.andMaruenda E.(1992): Gastric antiulcer activity of silymarin, a lipoxyge-nase inhibitor in rats; Journ Pharm Pharmacol; 44(11): 929-31.
- Alsaif, M.A.(2004):Inhibition of gastric mucosal damage by boric acid pretrea-tment in rats. J. Med. Sci., 4:102-109.
- Anthony A; Sim R; ShillonAp; Pounder; RE. and Wakefield, AJ.(1996): Gastric contraction mucosal and induced vascular injury bv indomthacin precede neutrophil infltration in the rat. Gut.Sep., 39(3): 363-8.
- Basivireddy, J., Jacob; Μ P, Ramamoorthy, Pulimood A.B; and Balasubramanian K.A., (2003): Indomethacin-induced free radical-mediated changes in the intestinal brush border membranes. Biochem.Pharmacol., 65: 683-695.
- Basso, N.; Materia. A. and Jaffe, B.M., (1983): Effect of mucous formation in the pathogenesis of stress ulcers. Textbook of surgery, 94-104.
- Bayir, Y., F. Odabasoglu, A. Cakir, A. Aslan, H. Svleyman, M. Halici and C. Kazaz, (2006): The inhibition of gastric mucosal lesion, oxidative stress and neutrophil-infiltration in rats by the lichen constituent diffractaic acid. Phytomedicine, 13: 584-590.
- Bilici, M., C. Ozturk, H. Dursun, F. Albayrak and M.B. Saglam *et al.*, (2009): Protective effect of mirtazapine on indomethacin-induced ulcer in rats and its relationship with oxidant and antioxidant parameters. Dig. Dis. Sci., 54: 1868-1875.
- Biswas K, Bandyopadhyay U and Chattopadhyay I.(2003): A Novel Antioxidant and Antiapoptotic Role of

Omeprazole to Block Gastric Ulcer through Scavenging of Hydroxyl Radical; The Journal of Biological Chemistry by The American Society for Biochemistry and Molecular Biology, Inc., 278(13): 10993-11001.

- Brodie, D.A and Hook, K.F., (1971): The effect of vasoactive agents on stressinduced gastric haemorrhage in the rat. Digestion, 4: 193–204.
- Brodie, D.A., (1966): The mechanism of gastric hyperacidity produced by pyloric ligation in the rats. Amr. J. Dig. Dis. 11(3): 231 241.
- Carr AC, Frei B.(1999): Toward a new recommended dietary allowance for vitamin C based on antioxidant and health effects in humans. Am J ClinNutr., 69:1086-107.
- Cheung, L.Y. and Ashley, S,W. (1987): Gastric blood flow and mucosal defense mechanisms. Clin.Inves. Med., 10-201.
- Cho CH, and Ogle CW (1979): Cholinergic-mediated mast cell degranulation with subsequent histamine (H1 & H2 receptors) activation in stress ulceration in rats. Eur. J. pharmacol., 55: 23-33.
- Davenport, H.W. (1977): Physiolgy of the digestive tract, 4thed, chap.8 gastric secretion U.S.A., year Book, medical publishers incorporated PP. 42-56.
- Demircan, B., G. Celik, H. Suleyman and F. Akay, (2005): Effects of indomethacin, celecoxib, and meloxican on glutathione, malondialdehydeand myeloperoxidase in rat gastric tissue. Pain Clin., 17: 383-388.
- Dengiz, O.G., F. Odabasoglu, Z. Halici, H. Suleyman, E. Cadirci and Y. Bayir, (2007): Gastroprotective and antioxidant effects of amiodarone on indomethacin-induced gastric ulcers in rats. Arch. Pharm. Res., 30: 1426-1434.
- Douglas R.M., and Hemilä H. (2005): Vitamin C for preventing and treating

the common cold. PLoS Med., 2 (6):168-217.

- El-Missiry., A.M., El-Sayed H.I. and Othman I.A. (2001). Protection by metal complexes with SOD-mimetic activity against oxidative gastric injury induced by indometacin and ethanol in rats. Ann. Clin. Biochem., 38: 694-700.
- Feldman, M. and Colturi, T. (1984):Effect of indomethacin on gastric acid and bicarbonate secretion in humans. Gastroenterology, 87: 1339 1343.
- Fuccio, L; Minardi, M. E.; Zagari, R. M.;
 Grilli, D; Magrini, N; and Bazzoli, F (2007): "Meta-analysis: Duration of first-line proton-pump inhibitor based triple therapy for Helicobacter pylori eradication". Annals of Internal Medicine, 147(8): 62-553.
- Grossman; M.I., (1963): "Gastric secretion" In physiology for the physicians. A monthly publication of American physiological society volume, 1 (7) 1-15.
- Guidobono, F., Pagani F., Ticozzi C., Sibilia V., A. Pecile and Netti C., (1997): Protection by amylin of gastric erosions induced by indomethacin or ethanol in rats. Br. J. Pharmacol., 120: 581-586.
- Jiang, G.L., W.B. Im, Y. Donde and L.A. Wheeler, (2009):EP4 agonist alleviates indomethacin induced and promotes chronic gastric ulcer healing. World J. Gastroenterol., 15: 5149-5156.
- Jimènez, M.D., *et al.* (2004):Role of Larginine in ibuprofen-induced oxidative stress and neutrophil infiltration in gastric mucosa. Free Radic Res.,38(9): 903–911.
- Konturek PC, Kania J, Hahn EG, and Konturek JW. (2006): Ascorbic acid attenuates aspirin induced gastric damage PhysiolPharmacol., 5: 125-136.

- Li Y., Schellhorn H.E., (2007): New developments and novel therapeutic perspectives for vitamin C, 137:2171-84.
- Maghrani, M., Zeggwagh, N.A., Lemhadri, A., EI Amraoui, M., Michael, J.B., and Eddouks, M. (2004): Study of the hypoglycaemic activity of Fraxinus excelsior and Silybummarianumin an animal model of type 1 diabetes mellitus. Journal of Ethnopharmacology, 91: 309-316.
- Martin L., Ogletree-Eugene H., O'Keefe.,Stepheu K., Durham and Gunnar A., (1992):Gastroprotective effect of thromboxane receptor antagonists. J. Pharmacol. Exp.Ther;263(1):374-380.
- Morazzoni, P. and Bombardelli, E. (1995):SilybummarianumFitote-rapia, 66:3-42.
- Morsy, M.Aand Fouad A.A.(2008):Mechanisms of gastro protective effect of eugenol in indomethacin-induced ulcer in rats. PhytotherRes., (22):1361–1366.
- Motawi T.K., AbdElgawad H.M., and Shahin N.N.(2007): Modulation of indomethacin-induced gastric injury by spermine and taurine in rats. J.Biochem. Mol. Toxicol., (21):280–288.
- Murat, K., Halit, I. and Fehmi, O (2008):Gastroprotective and Antioxidative Properties of Ascorbic Acid on Indomethacin-induced Gastric Injuries in Rats. Biol Trace Elem Res., 126: 222-236.
- Naito, Y.; Yoshikawa, T.; Matsuyama, K.; Nishimura, S.; Yagi, N. and Kondo, M. (1995): Effect of free radical scavengers on indomethacininduced aggravation of gastric ulcer in rats. Dig. Dis. Sci., 40 (9):2019 – 21.
- Nermin M., Madi and Anaam S., Abd al-Barr.(2014): Comparative Evaluation of the Gastroprotective Effect of L-Carnitine and Omeprazole on Ethanol-Induced Gastric Ulcer in Male Albino Wister Rats.Bull. Egypt. Soc. Physiol. Sci., 34 (3): 293-309.

- Nicoloff, D. (1967):Theeffect of indomethacin on gastric secretion in the dog. Gastroenterology, 52: 111.
- Nishikawa Y., Minenaka Y., and Ichimura M., *et al.*,(2005): Effects of astaxanthin and vitamin C on the prevention of gastric ulceration in stressed rats. J.Nutr. Sci. Vitaminology (Tokyo);51:135-41.
- Nishikimi. M., Roa, NA, and Yogi,(1972): NGF restores decrease in catalase activity and increases superoxide dismutase and glutathione peroxidase activity in the brain of aged rats. Free RadicBiol Med 12: 177-181.
- Nitin Mahurkar, S.M., Sayeed U.I., Hasan.andArati A., Malpani., (2014): Gastroprotective Influence of Vitamin C and its Combination with
- Nygard, G.; Anthony, A.; Piasecki, C.; and Trvethick, MA. (1994): Acute indomethacin-induced jejunal injury in the early morphological and biochemical changes. Gastroenterology. Mar, 106 (3): 567-575.
- Okabe, S.; Honda, K.; Takeuchi, K. and Takagi, K. (1975): Inhibitory effect of L- glutamine on gastric irritation and back diffusion of gastric acid on response to aspirin in rat. Jap. J. Pharmacol,24: 169-171.
- Osamu Yamamoto., M.A., Yukikokada., B.S., and Susumu Okabe.,(1984): Effects of a proton pump inhibitor omeprazole, on gastric secretion and gastric and duodenal ulcers or erosi rats. Digestive Diseases and Sci.,29: 394-401.
- Ozdil S., Yanardag R., Koyuturk M., Bolkent S. and Arbak S. (2004): Protective effects of ascorbic acid, D1-alph-tocopherol acetate and sodium selenate on ethanol-induced gastric mucosal injury of rats. Biol Trace Element Res. (99): 173-189.
- Rifat-uz-Zaman, Akhtar M.S.,and Khan M.S.,(2005): Protective effects of *Polygonumviviparum* L. root and its extracts against lipid-peroxidation

induced by Indomethacin in rats. Int. J. Pharmacol., 1: 324-328.

- Samini S.andShafaroodi H., (2012):Effects of coenzyme Q10 and vitamin C on the indomethacin– induced gastric ulcer in rat Research in Pharmaceutical Sci.,7(5).
- Salim A.S., (1992):Sulphydryl containing agents: A new approach to the problem of refractory peptic ulceration. Pharmacology; 45: 301-306.
- Samar M., Shaza A.A.and Rana A., (2013):Gastroprotective Efficacy of Folic Acid and Omeprazole in Indomethacin-Induced Gastropathy in Rats,International J. Pharmacognosy and Phytochemical Res., 5(2):113-119.
- Sandhya P.and Varalakshmi P.(1997): Effect of lipoic acid administration on gentamicininduced lipid peroxidation in rats. J Appl
- Sato, M.; Kawano, S.; Kamada, T, and Takad, M. (1986): Haemodynamics of the gastric mucosa and gastric ulceration in rats and in patients with gastric ulcer. Dig. Dis. Sci., 31(2): 355-415.
- Satoh, H.; Guth, P.H. and Grossman, M.I. (1983): Role of bacteria in gastric ulceration produced by indomethacin in the rat: cytoprotective action of antibiotics. Gastroenterology, 84: 483-489.
- Scarpignato, C. and Hunt, R.H. (2010): Nonsteroidal anti-inflammatory drugrelated injury to the gastrointestinal tract: clinical picture, pathogenesis, and prevention.*GastroenterolClin North Am*, 39(3): 433-464.
- Scepovic, Z., and Radmanovic., BZ., (1984): Interaction between reserpine and non-steroidal anti-inflammatory agents in producing gastric ulcers in rats. European-J.Pharmacol., 48: 445-448.
- Shaker, E., Mahmoud, H., and Mnaa,S. (2010):Silymarin, the antioxidant component and Silybummarianum

extracts prevents liver damage. Food and Chemical Toxicology. Biological Research Association, 48(3):803-806.

- Shamburek R.D. and Schubert M.L. (1993): Pharmacology of gastric acid inhibition. Balilliere's Clin Gastroenterol., 7:23-54.
- Shay, H.; Sun, D.C.H. and Gruenstein, M (1954): Aquantitve method for measuring spontaneous gastric secretion in the rat Gastroenterology 26: 906 – 913.
- Shin, Jai Moo; Munson, Keith; Vagin, Olga; Sachs, and George (2008):"The gastric H⁺/K⁺ATPase: Structure, function& inhibition". PflügersArchiv-European J.Physiology.,457(3): 609–22.
- Shobha V. Huilgol and M. G. Jamadar.(2012): Silymarin, an antioxidant bioflavonoid, inhibits experimentally-induced peptic ulcers in rats by dual mechanismsInt. J. Appl. Basic. Med. Res., 2(1):63-66.
- Smith, W.L. and Marnett L.J.(1991): Prostaglandin endoperoxide synthase: Structure and catalysis.Biochim.Biophys.Acta, 1083: 1-17.
- Takeuchi, K.; Nishiwaki, H.; Okada, M.; Niida, H. and Okabem S. (1989): Bilateral adrenalectomy worsens gastric mucosal lesoions induced by indomethacin in the rat: Role of inhanced gastric motility. Gastroenterology, 97: 284-293.
- Tamura T., Yokoyama T.and Ohmori K. (2001): Effects of diacerein on indomethacin-induced gastric ulceration. *Pharmacology*;63:228–33.
- Ueki, S.; Takeuchi, K. and Okabe, S. (1988): Gastric motility is an important factor in the pathogenesis of indomethacin induced gastric mucosal lesions in rats. Dig. Dis. Sci., 33(2): 209-216.
- Van Leeuwen R., Boekhoorn S., Vingerling J.R., Witteman J.C., Klaver C.C., and Hofman A., *et al.*,(2005): Dietary intake of

antioxidants and risk of age-related macular degeneration. JAMA;28;294(24):3101-3107.

- Whittle, B. J. R. (1981): Relationship between cyclo-oxygenase inhibition as measured by prostacyclin biosynthesis and the gastrointestinal damage induced by indomethacin in rat. Gastroenterology, 80: 94 – 98.
- Whittle, B.J. (2002): Gastrointestinal effects of nonsteroidal antiinflammatory drugs. *Fundam ClinPharmacol*, 17(3): 301–313.
- Willcox J.K., Ash S.L.andCatignani G.L.(2004): Antioxidants and prevention of chronic disease. Review. Crit. Rev. Food Sci.Nutr., 44:275-295.
- Ye Z and Song H.(2008): Antioxidant vitamins intake and the risk of coronary heart disease: meta-analysis of cohort studies. Eur J.CardiovascPrevRehabil, 15:26-34.
- Yokotani K., Okuma Y., and Osumi Y., (1996):Inhibition of vagally mediated gastric acid secretion by activation of central prostanoid EP3 receptors in urethane-anaesthetized rats. *Br J Pharmacol* (117): 653–6.
- Yoshikawa T., Naito Y., Ueda S., Oyamada H.andTakemura T., (1990): Role of oxygen derived free radicals in the pathogenesis of gastric mucosal lesions in rats. J. Clin.Gastroenterol.; 12: 65-71.
- Zhu G.H., Wong B.C., Slosberg E.D., Eggo M.C., Ching C.K., Yuen S.T., Lai K.C., Soh J.W., and Weinstein I.B., Lam S.K., (2000):Overexpression suppresses indomethacininduced apoptosis in gastric epithelial cells. Gastroenterology., 118: 507-514.
- Zi, X., Mukhtar, H., Agarwal R. (1997):Novel cancer of chemopreventative effects а flavonoid constituent silvmarin: inhibition of mRNA expression of an endogenous tumor promoter TNF alpha. Bioch.Biophy.Res. Communications, 239: 334–339.

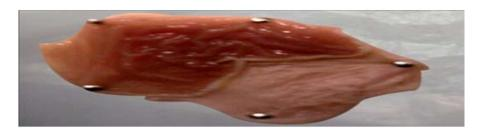

Fig.1: Naked eye appearance of gastric mucosa in control vehicle rats.

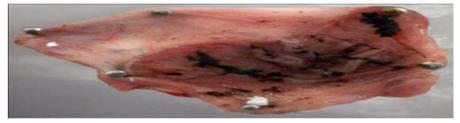

Fig. 2: Naked -eye appearance of the effect of 20 mg/kg indomethacin I.P on gastric mucosa.

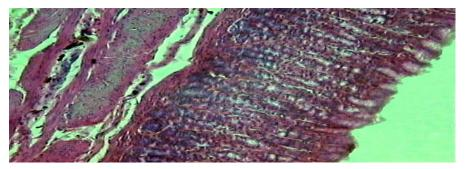

Fig. 3:Photomicrograph of rat gastric mucosa of control vehicle rats.

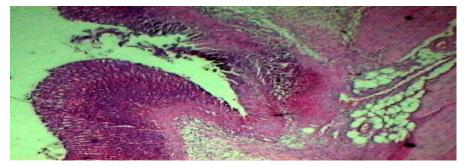

Fig. 4:Photomicrograph of rat gastric mucosa given 20mg/kg indomethacin

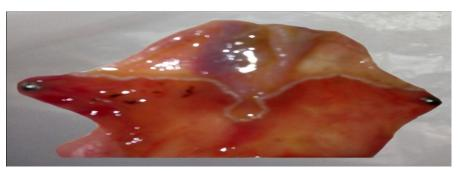

Fig. 5: Naked eye appearance of the effect of treatment with 50 mg/kg silymarinon indomethacin induced gastric ulcer in male albino rats.

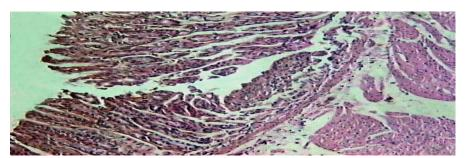

Fig. 6:Photomicrograph of rat gastric mucosa treated with 50 mg/kg silymarinonindomethacin induced gastric ulcer in male albino rats.

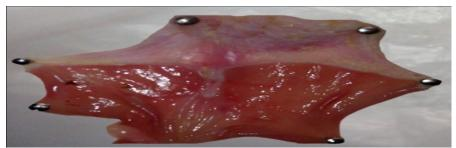

Fig. 7:Naked eye appearance of the effect of treatment with 200 mg/kg vit C on indomethacin induced gastric ulcer in male albino rats.

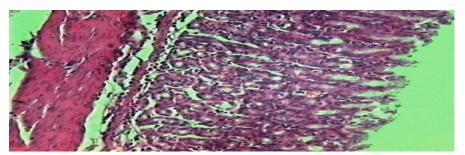

Fig. 8: Photomicrograph of rat gastric mucosa treated with 200 mg/kg vit C on indomethacin induced gastric ulcer in male albino rats.

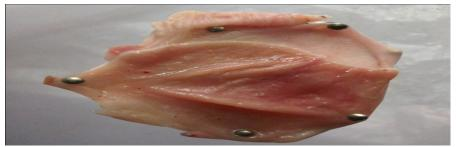

Fig. 9: Naked eye appearance of the effect of treatment with omeprazole (3.6 mg/kg)on indomethacin induced gastric ulcer in male albino rats.

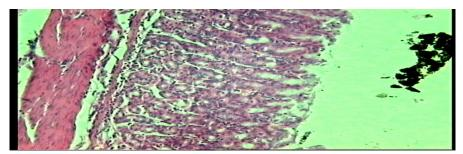

Fig. 10: Photomicrograph of rat gastric mucosa treated with 20mg/kg indomethacin then (3.6mg/kg)omeprazole.

در اسة دور مضادات الاكسده (السيليمارين وفيتامين ج) في علاج قرحة المعده المحدثه بالاندوميثاسين في ذكور الجرذان البيضاء

حسن هلالى على احمد ابو رحمه _على عبدالسلام احمد عطيه _وليد نصر الدين بدوى همام قسم الفار ماكولوجي كلية الطب- جامعة الأز هر (اسيوط)

تعتبر قرحة المعده من المشاكل الصحية ذات الخطورة وذلك يرجع الي تكرار معدل حدوثها و تكلفتها الماديه العالية و تمثل معدل انتشار يصل الي ١٠% من سكان الدول المتقدمه ويمثل التوتر الشديد، الاصابه بالبكتيريا الحلزونية، تناول الكحول او مضادات الالتهاب والمسكنات مثل الاسبرين والاندوميثاسين عوامل محفزه للاصبابة بقرحة المعدة وقد اثبتت بعض الدراسات دور الشوارد الجامحة النشطه (مدمر ات الخلايا) في الاصابة بقرحة المعده و ايضا دور مضادات الاكسدة في الحماية من الاصابة بقرحة المعده.

والهدفُ من اجراء هذا البحُّث دراسة تأثير عقار السليمارين وفيتامين ج مقارنة بعقار الاوميبرازول علي افراز المعده ومعدل الاكسدة ومضادات الاكسدة في نسيج المعده وكذلك قرحة المعده التجريبية المحدثه بعقار الاند وميثاسين في ذكور الجرذان البيضاء لبيان دور ها المحتمل في علاج قرحة المعده المحدثه بالاندوميثاسين في ذكور الجرذان البيضاء

وفي هذه الدراسة تم استخدام جرذان التجارب البيضاء الذكور (لاستبعاد التأثير الهرموني على إحداث قرحة المعدة) جرذان المجموعة الاولى منعت من الطعام لمدة ٤٨ ساعة قبل التجربة، مع السماح لها بالماء ـ قسَّمَتُ الجرذان وعددها ٨٠ الى مجموعتين رئيسيتين كالتالي:

<u>مجموعة أ</u>:

خدمت لدراسة التأثير العلاجي لعقار السيليمارين وفيتامين ج مقارنـة بعقار الاوميبرازول على القرحة المعديّة المحدثـه بعقار الاندوميثاسين ومعدل الاكسده ومضادات الاكسده وقسمت المجموعه وعددها ٤٠ جرذ الى ٥ مجموعات فرعيه كل منها عددها ٨ جرذان كالتالى :المجموعة الاولى تعتبر كمجموعة ضابطة طبيعيه يتم اعطاؤها ماء مقطر لمدة خمسة ايام. الثانية مجموعة ضابطة ايجابية يتم اعطاؤها عقار الاندوميثاسين لمدة يومين، الثالثه والرابعة يتم اعطاؤها عقار الاندوميثاسين بجرعة (٢٠ مجم لكل كجم في اليوم) لمدة يومين على التوالي ثم يتم اعطاء عقار السيليمارين وفيتامين ج بجر عة (و٥٠ و٢٠٠ مجم لكل كيلوجرام في اليوم على التَّوالي) بالترتيب لمدة ٥ ايام الخامسه يتم اعطاؤها عقار الاندوميثاسين لمدة يومين بجرعة (٢٠ مجم لكل كجم في اليوم)ثم عقار الاوميبر ازول (بجر عة ٣.٦ مجم لكل كجم في اليوم) لمدة خمسة ايام.

مجموعة ب: استخدمت لدراسة تاثير السيليمارين وفيتامين ج مقارنة بعقار الاوميبرازول على إفراز المعدة . تمّ تقسيم هذه المجموعه المتخدمت الدراسة تاثير السيليمارين وفيتامين ج مقارنة بعقار الاوميبرازول على إفراز المعدة . تمّ تقسيم هذه المجموعه وعددها ٤٠ جرذ الى ٥ مجموعات فرعيه كل منها ٨ جرذان كالتالي المجموعةالاولى تعتبر كمجموعة ضابطة طبيعيه يتم اعطاؤها ماء مقطر لمدة خمسة ايام. الثانية مجموعة ضابطة ايجابية يتم اعطاؤها عقار الاندوميثاسين لمدة يومين، الثالثه والرابعة يتم اعطاؤها عقار الاندوميثاسين بجرعة (٢٠ مجم لكل كجم في اليوم) لمدة يومين ثم عقار السيليمارين وفيتامين ج بجرعة(و ٥٠و ٢٠٠ مجم لكل كيلوجرام في اليوم على التوالي) بالترتيب لمدة ٥ ايام ثم الخامسه يتم اعطاؤها عقار الاندوميثاسين بجرعة (٢٠ مجم لكل كجم في اليوم) لمدة يومين ثم عقار الاوميبرازول (بجرعة ٣.٦ مجم لكل كجم في اليوم) لمدة خمسة ايام.

وقد أدى الحقن الصفاقي (البريتوني) لعقار الاندوميثاسين بجرعة (٢٠مجم/كجم) لمدة يومين على التوالي إلى إحداث قرحة بالغشاء المخاطي للمعدة وزيادة معدلات الاكسدة ونقص مضادات الاكسده وزيادة في كل قياسات العصارة المعدية ويرجع هذا التأثير الى ان عقار الاندوميثاسين يودى الى نقص شديد في البروستاجلاندين الذي له تأثير وقائي على المعدة كما ان الاندوميثازين يودى الى زيادة الشوارد الجامحة النشطة (مدمرات الخلايا).

اثبتت نتائج الدراسه ان اعطاء السيليمارين وفيتامين ج والاوميبر ازول بعد الاندوميثاسين يؤدى الىنقص في معامل النقرح وكل قياسات العصارة المعدية وقد يعزى هذا التأثير على قرحة المعدة بواسطة عقار السيليمارين وفيتامين ج إلى زيادة إفراز البروستاجلاندين الذي يودي الى زيادة الإفراز القاعدي وزيادة إفراز المخاط مما يودي الى حماية المعدة من تأثير الاندوميثاسين .

واثبتت هذه الدراسه ان عقار السيليمارين وفيتامين ج من مضادات الاكسدة التي لها دور علاجي يساعد في التنام وشفاء قرحة المعدة المحدثه بالاندوميثاسين في ذكور الجرذان البيضاء.